CHAPTER 6 PART II

1



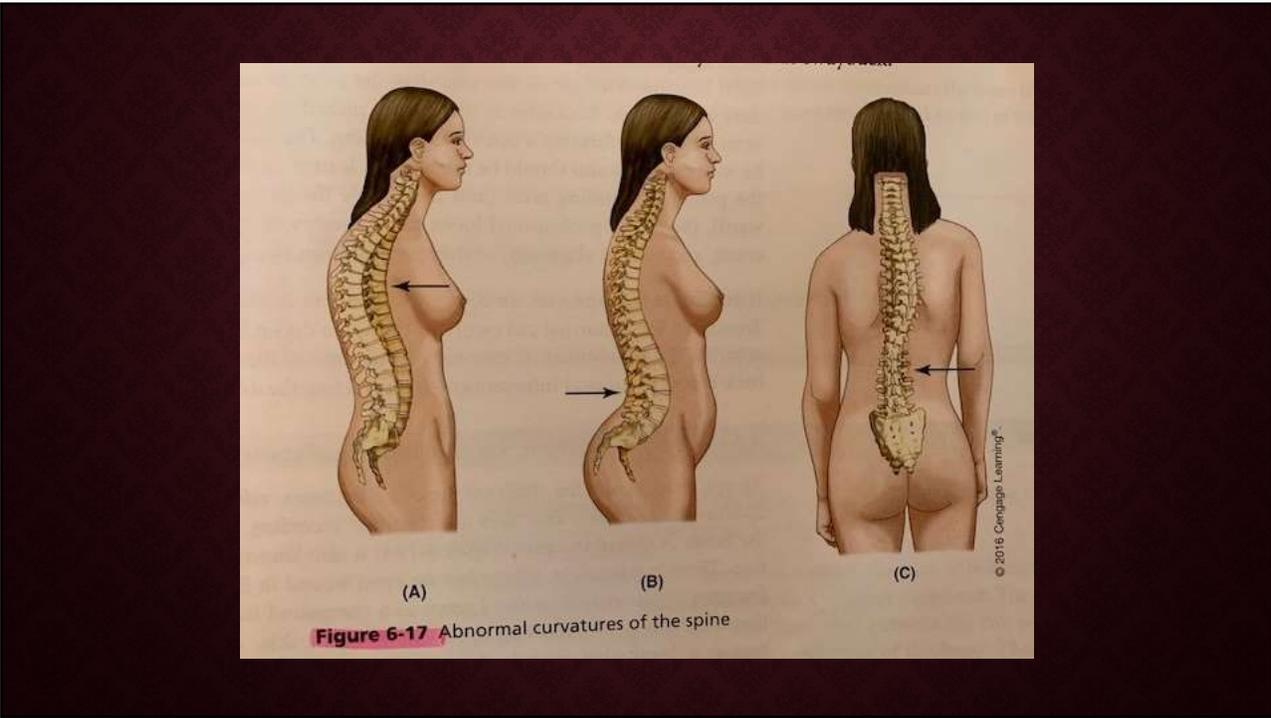

2



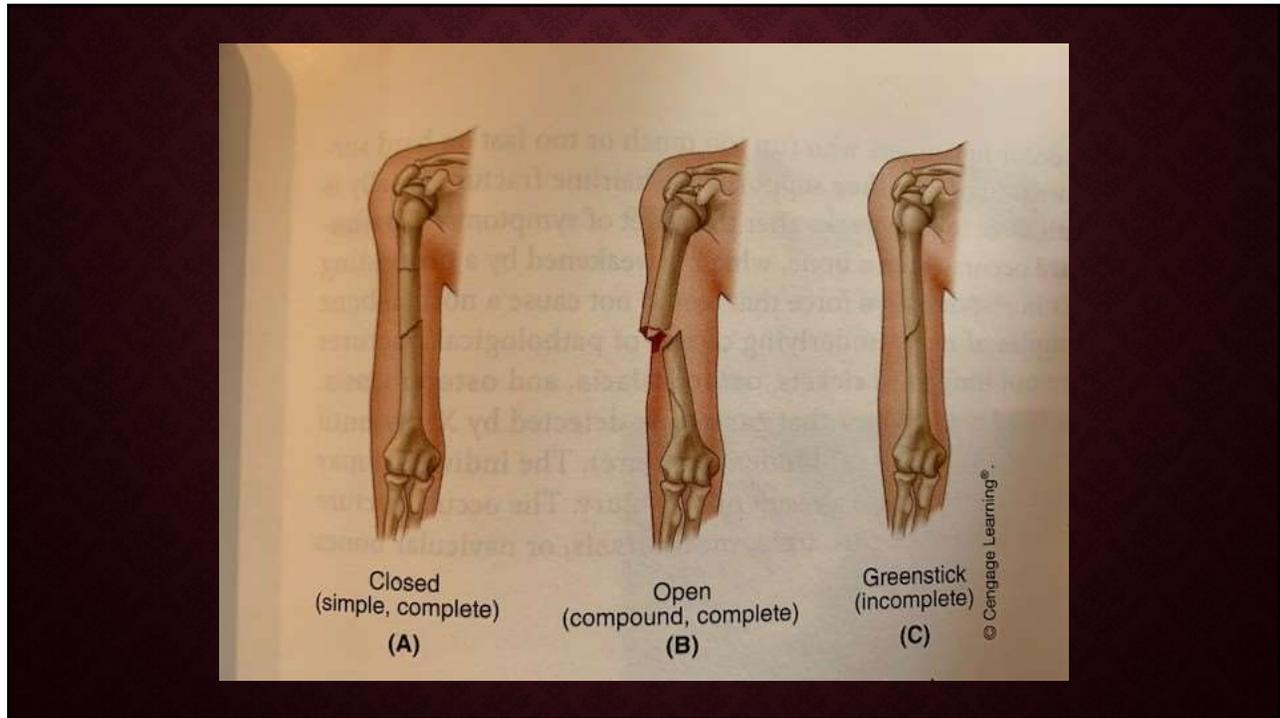

3

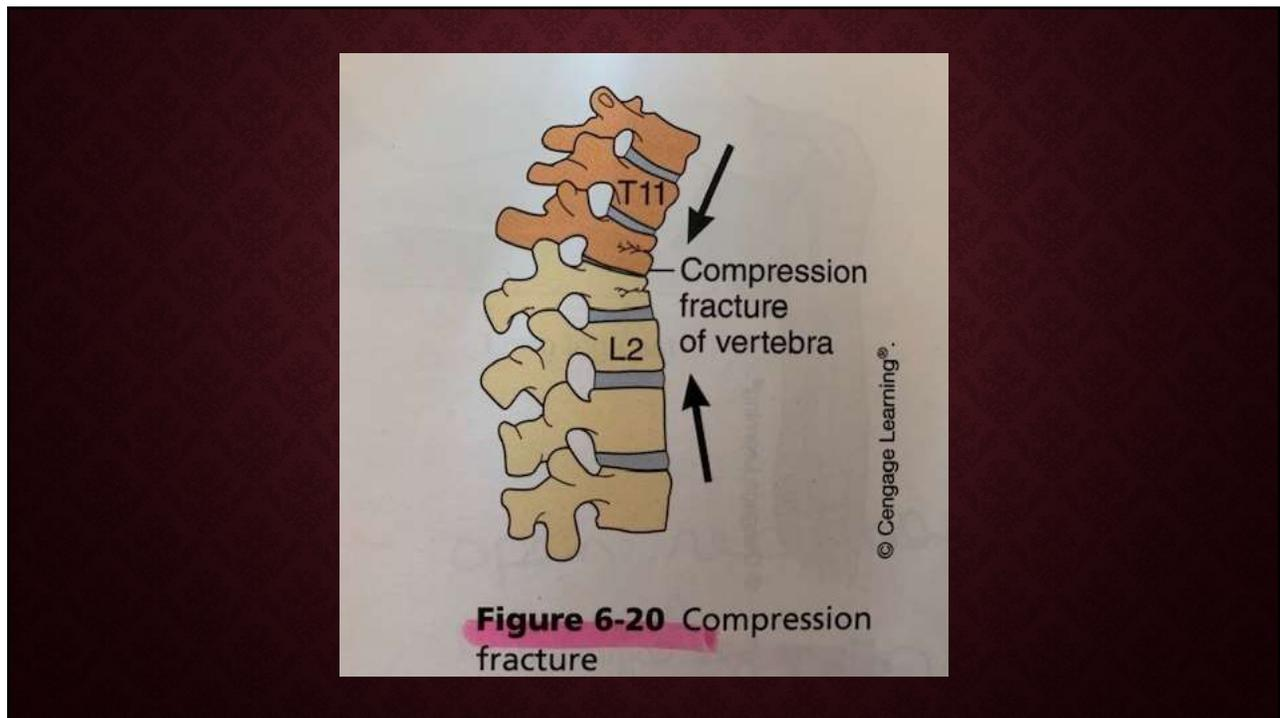

Figure 6-20 Compression fracture

4



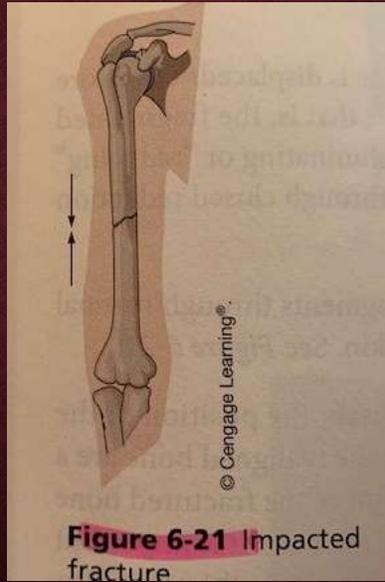

5



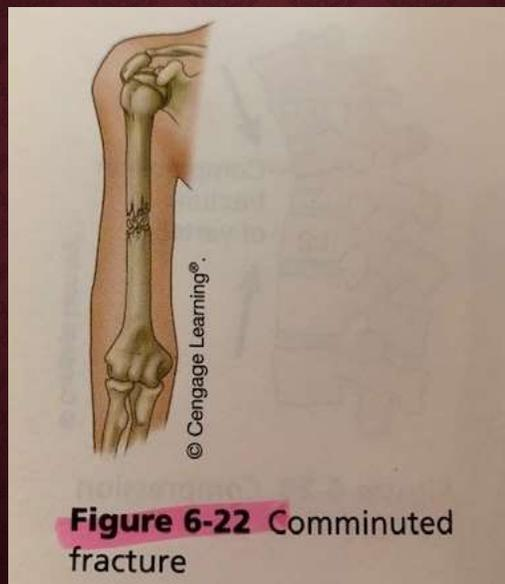

6



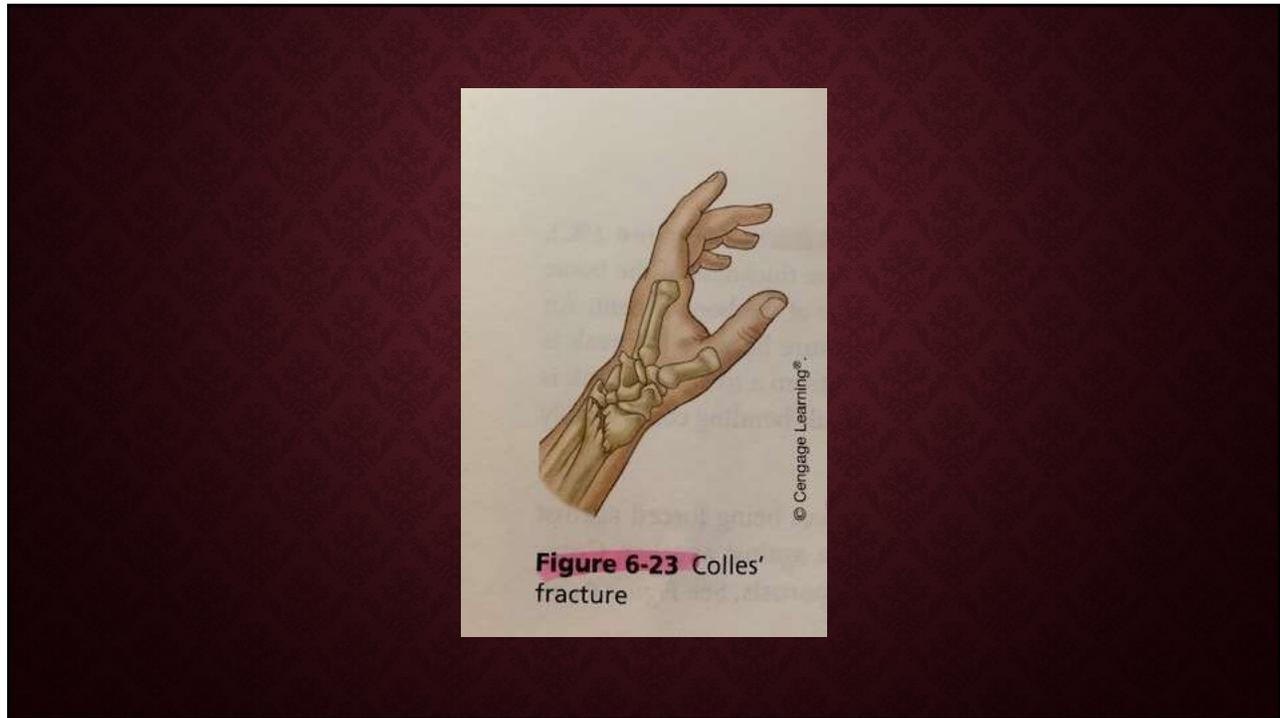

7



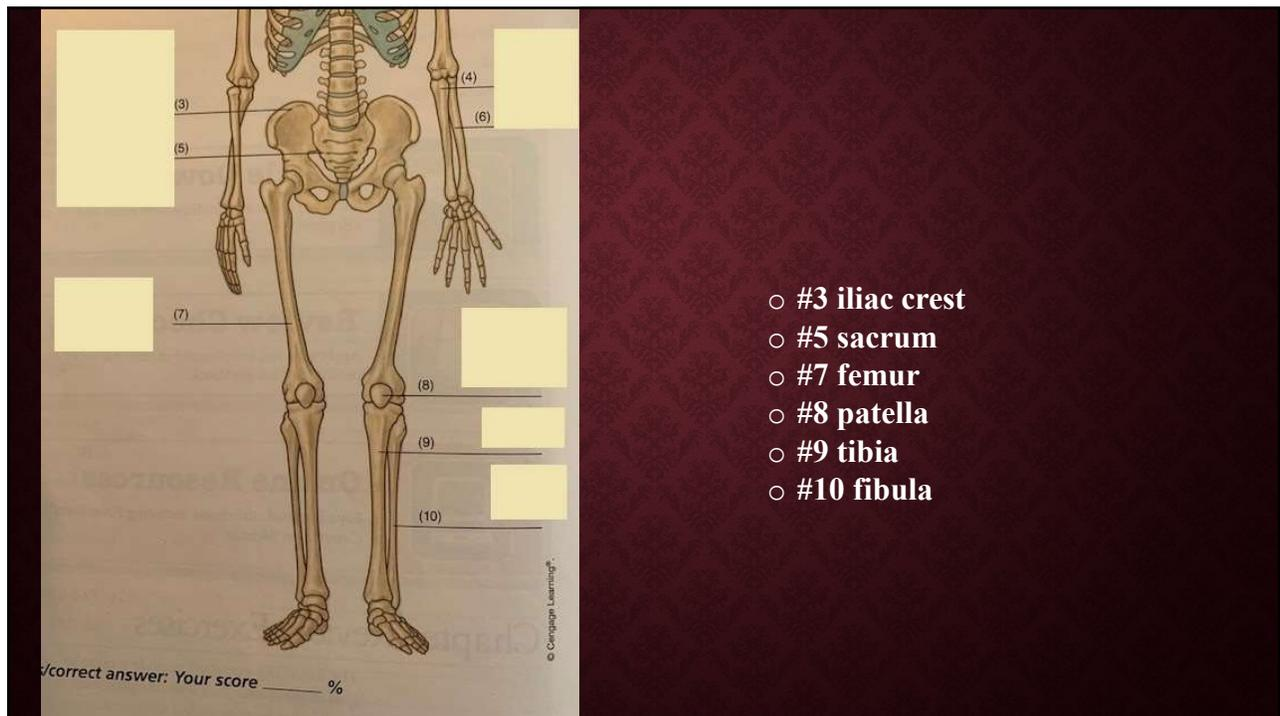

- #3 iliac crest
- #5 sacrum
- #7 femur
- #8 patella
- #9 tibia
- #10 fibula

8

ankylo	-blast, blast/o	calcane/o	carp/o	chondr/i, chondr/o	gen/o	ili/o
ischi/o	kyph/o	lamin/o	lord/o	lumb/o	-malacia	myel/o
orth/o	oste/o	-physis	-porosis	radi/o	sten/o	vertebr/o

WORD ELEMENTS

9

OSTEOPOROSIS



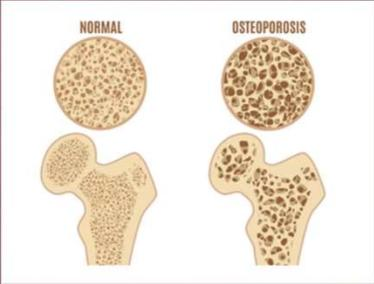

10



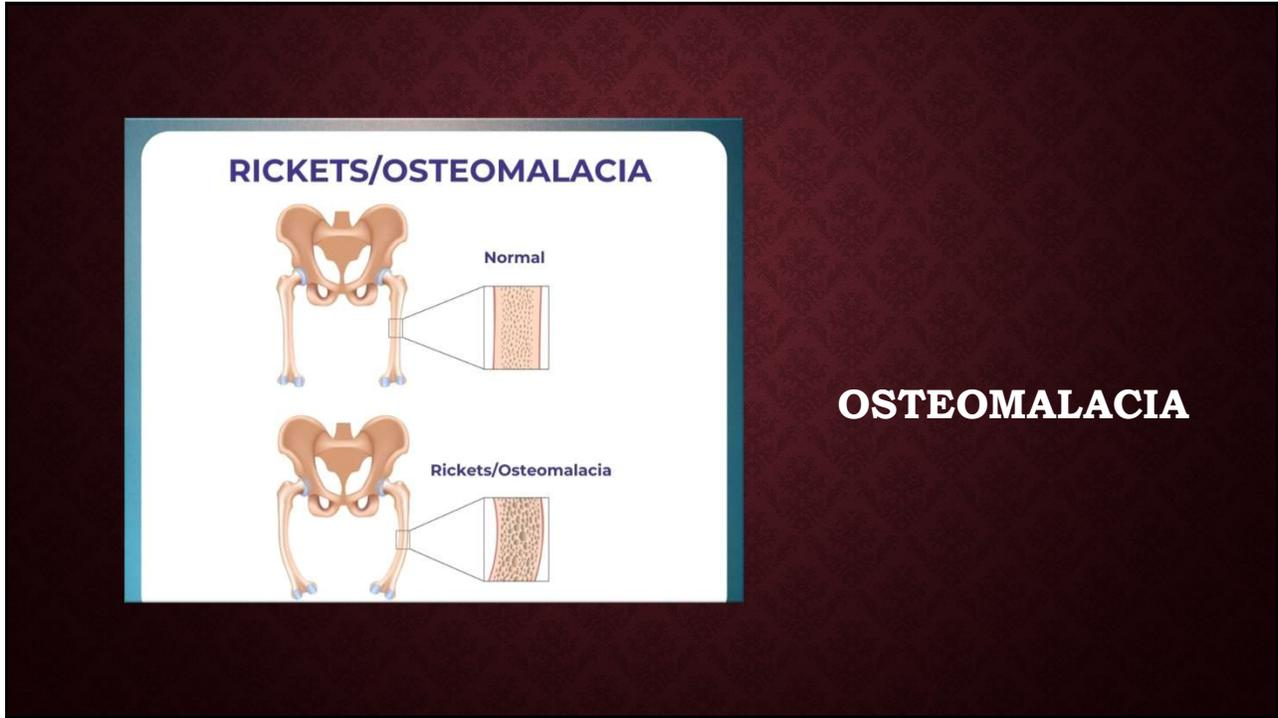

11



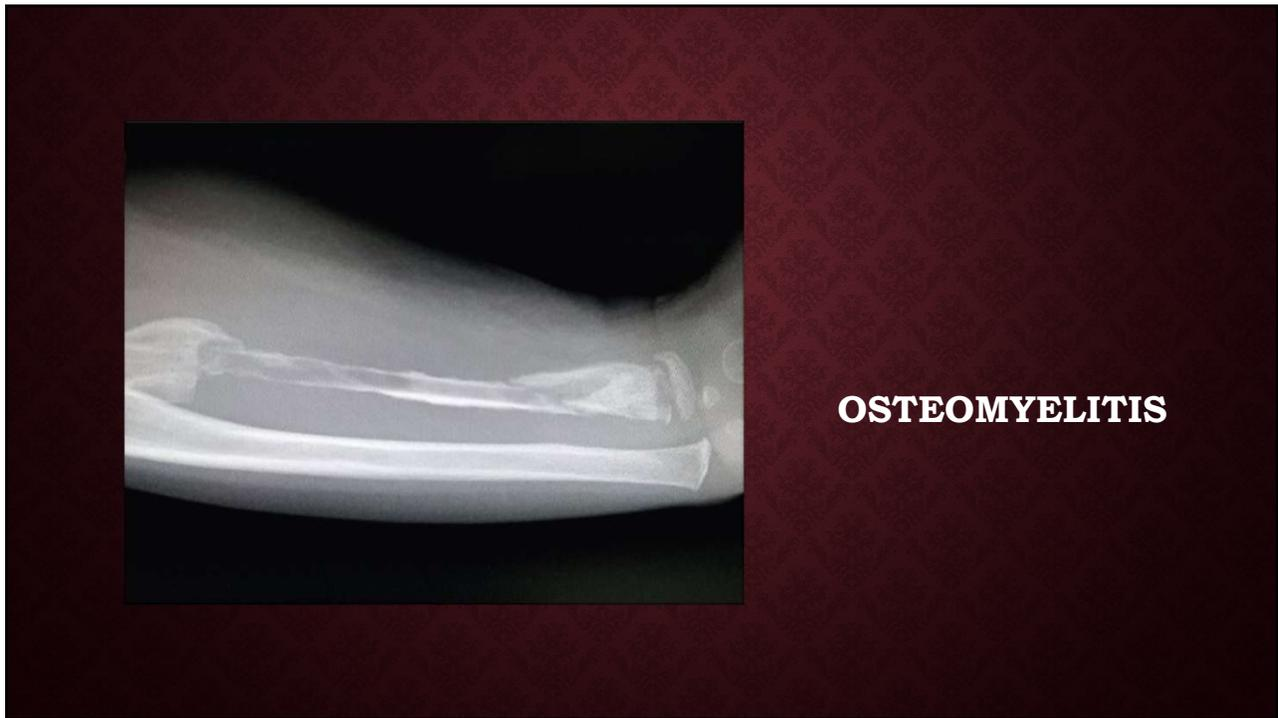

12

OSTEOGENIC SARCOMA



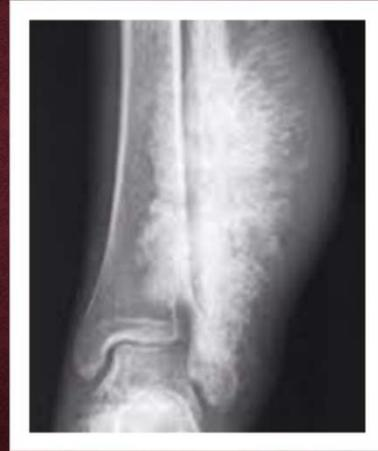

13

OSTEOCHONDROMA



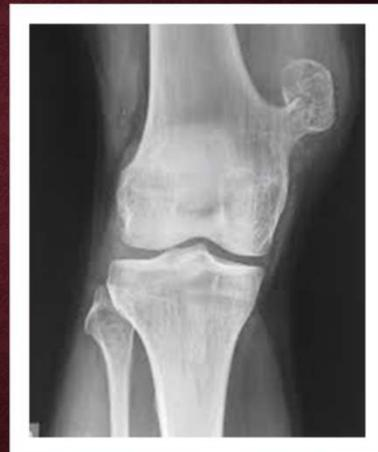

14



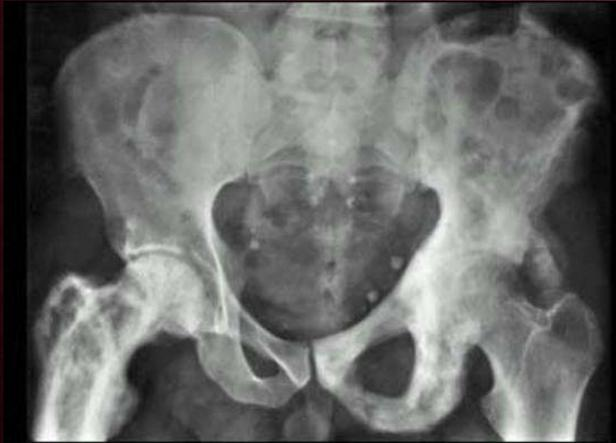

**PAGET'S
DISEASE**

15



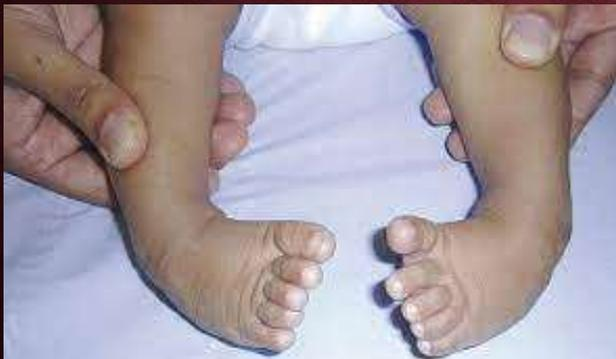

**TALIPES
EQUINOVARUS**

16

KYPHOSIS



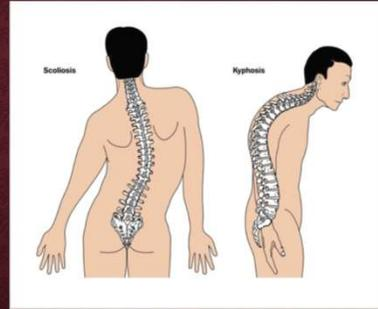

17

LORDOSIS



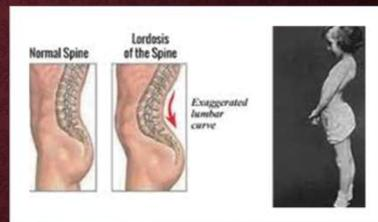

18

SCOLIOSIS

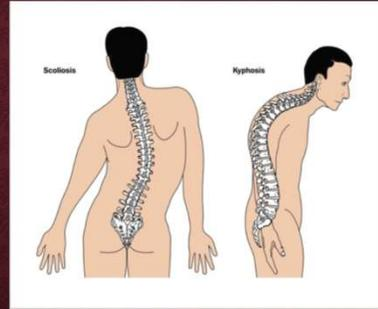

19

CLOSED FRACTURE



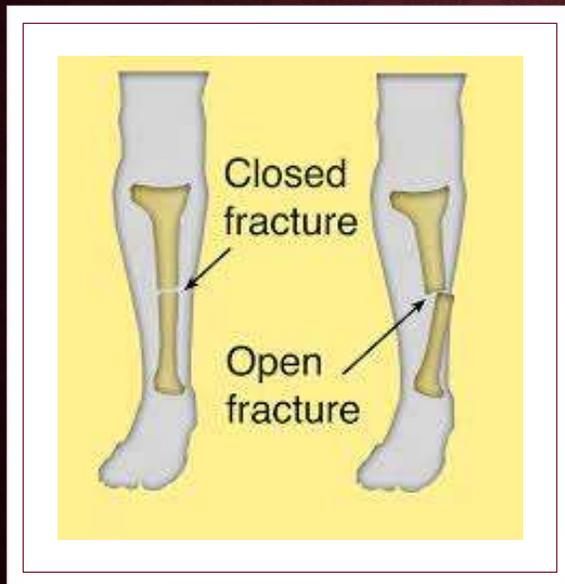

20



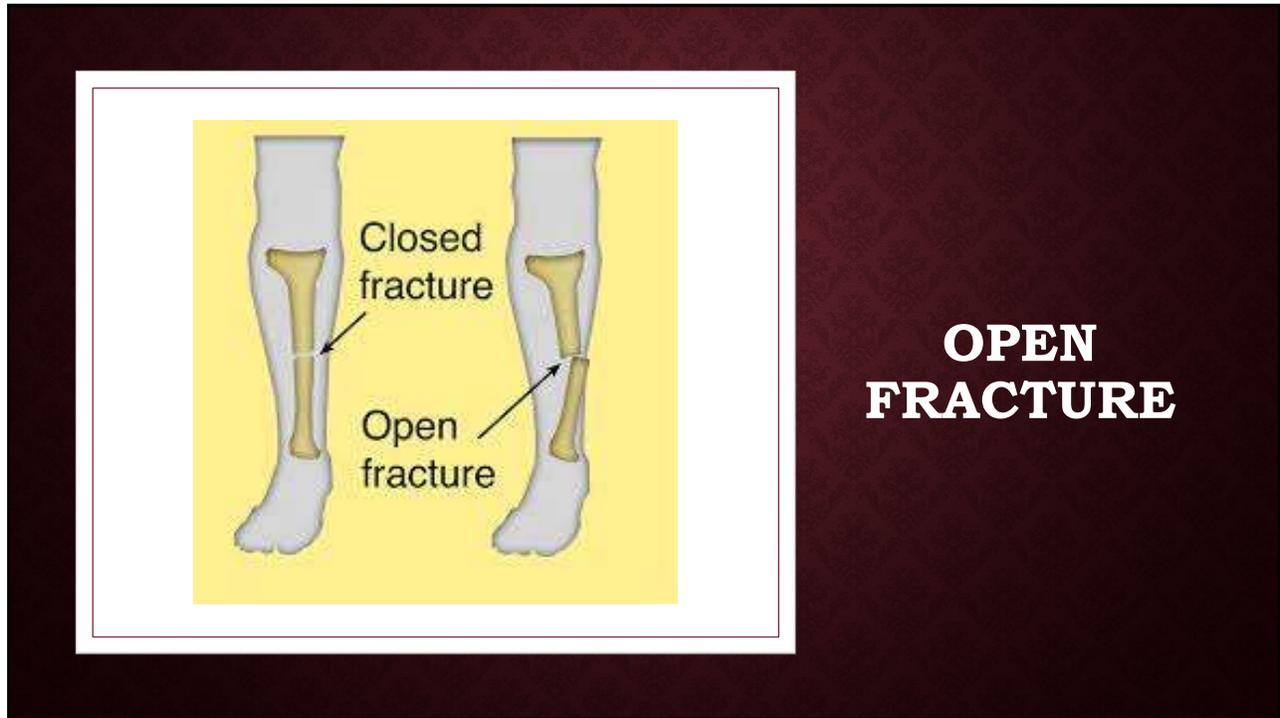

21

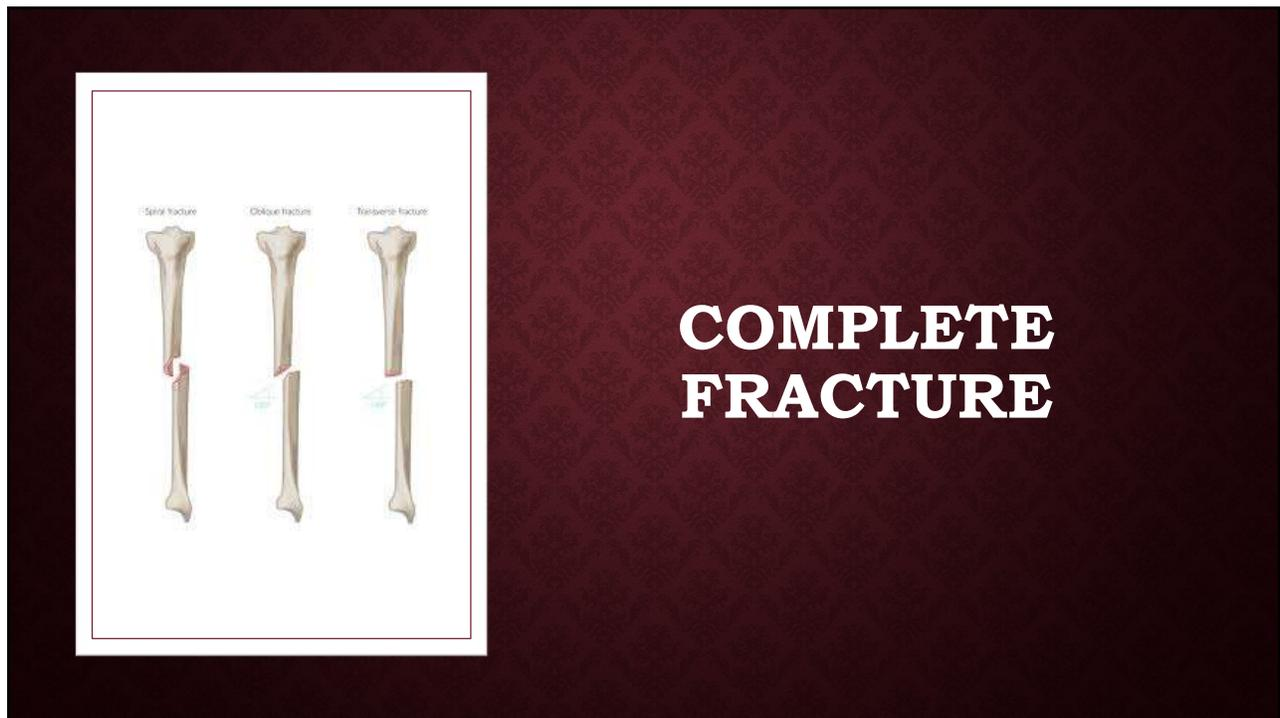

22



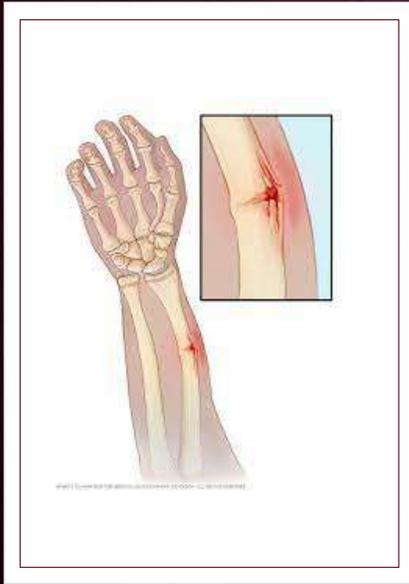

GREENSTICK FRACTURE

23



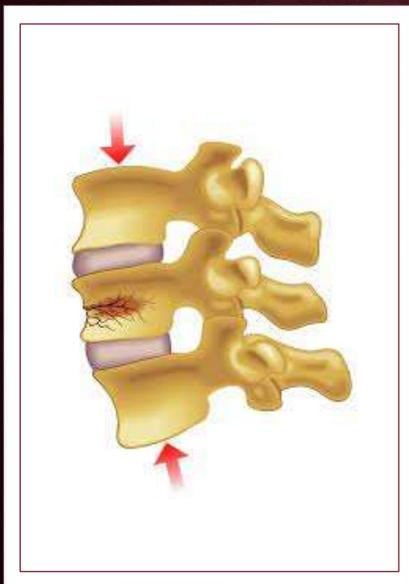

COMPRESSION FRACTURE

24



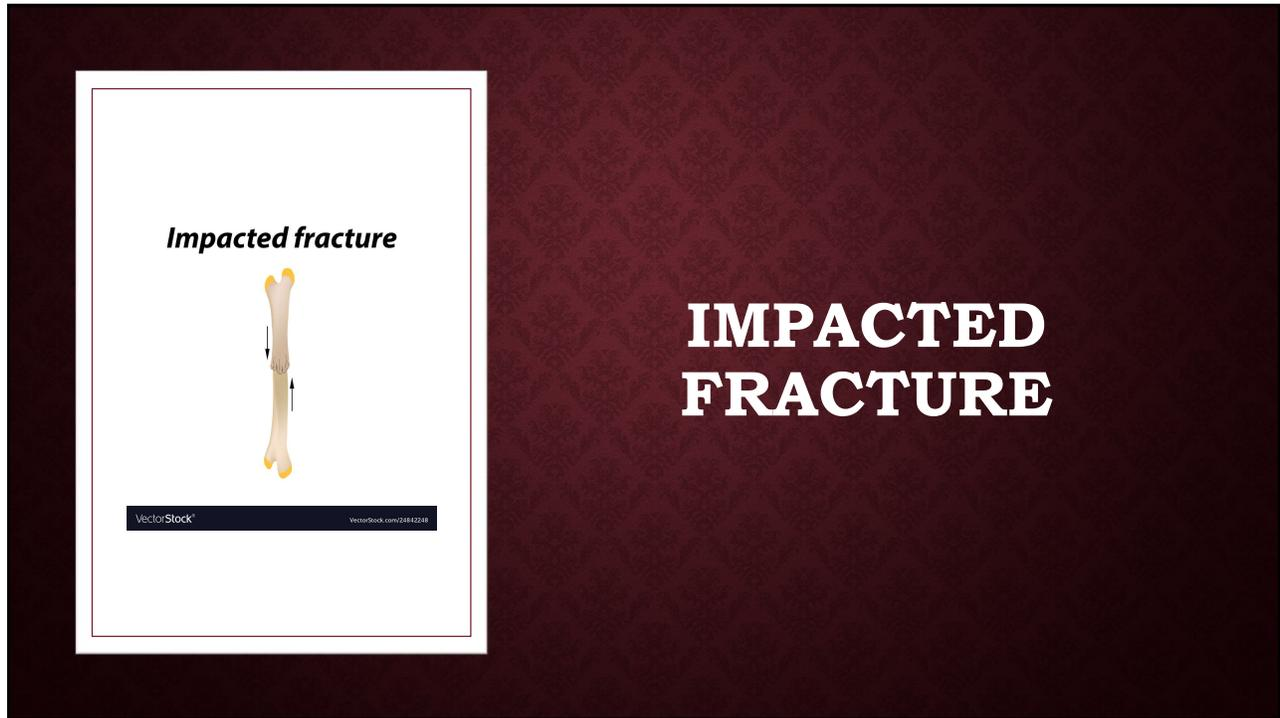

25



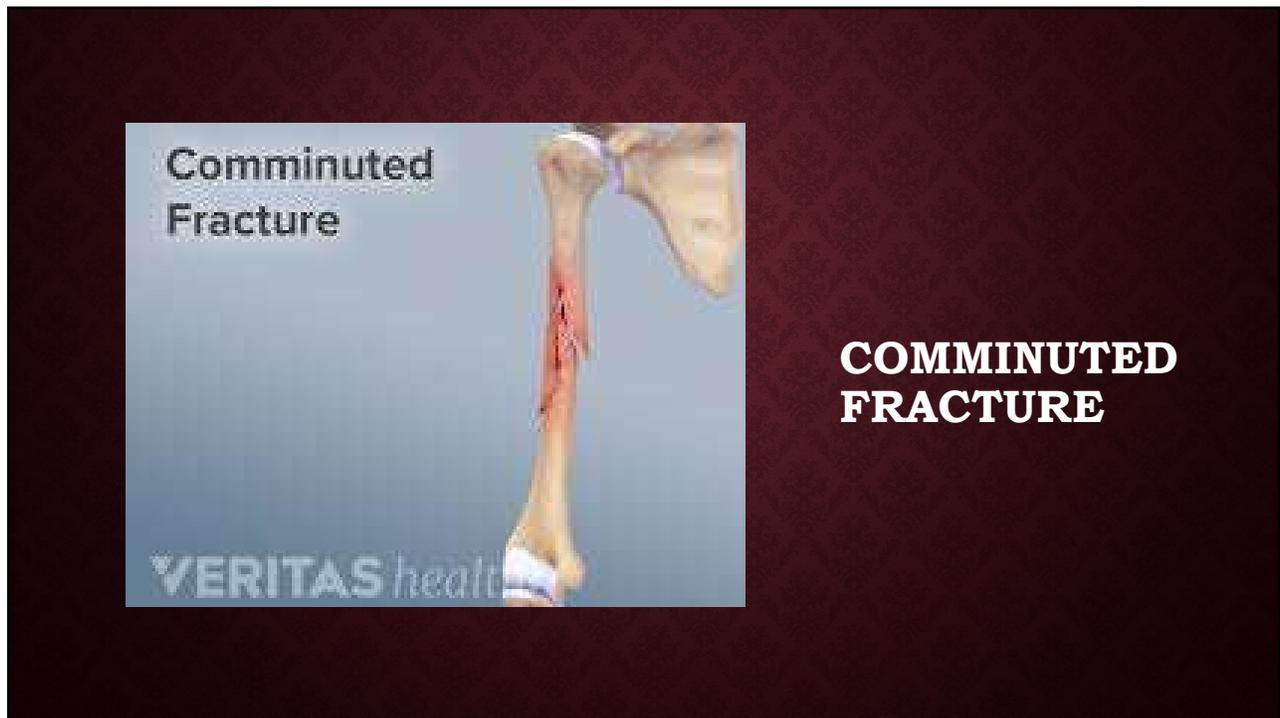

26



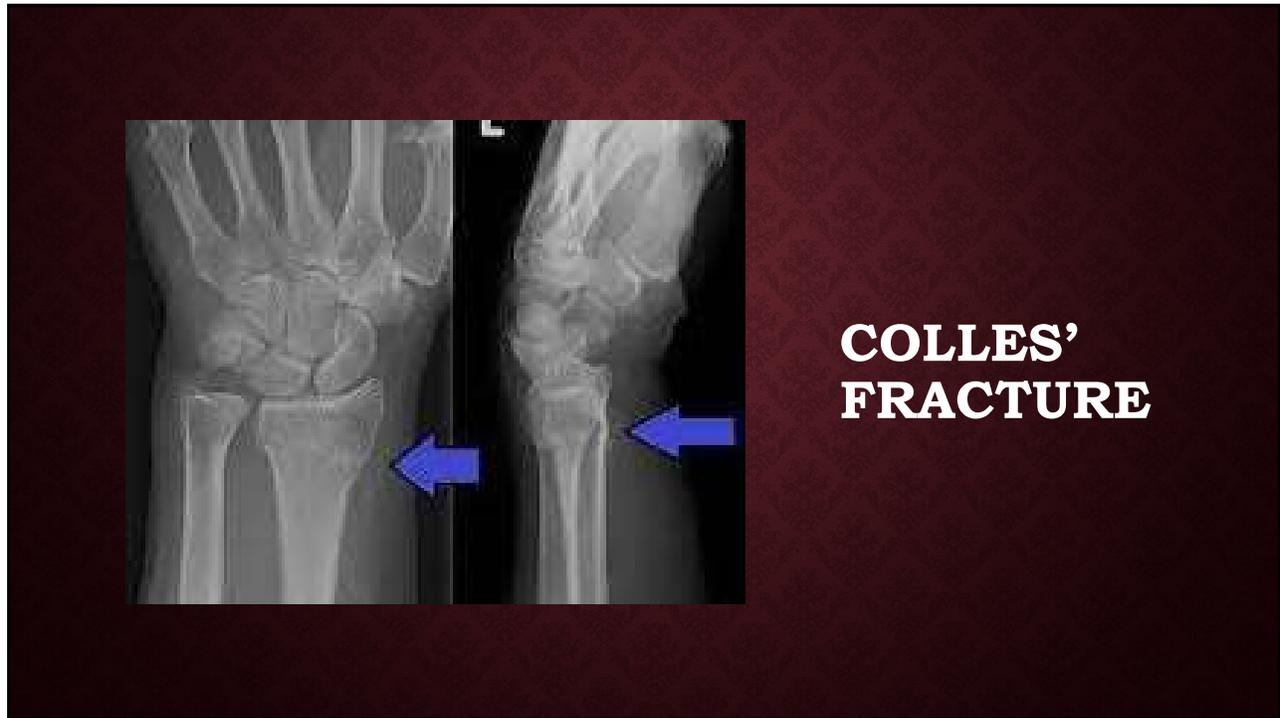

27



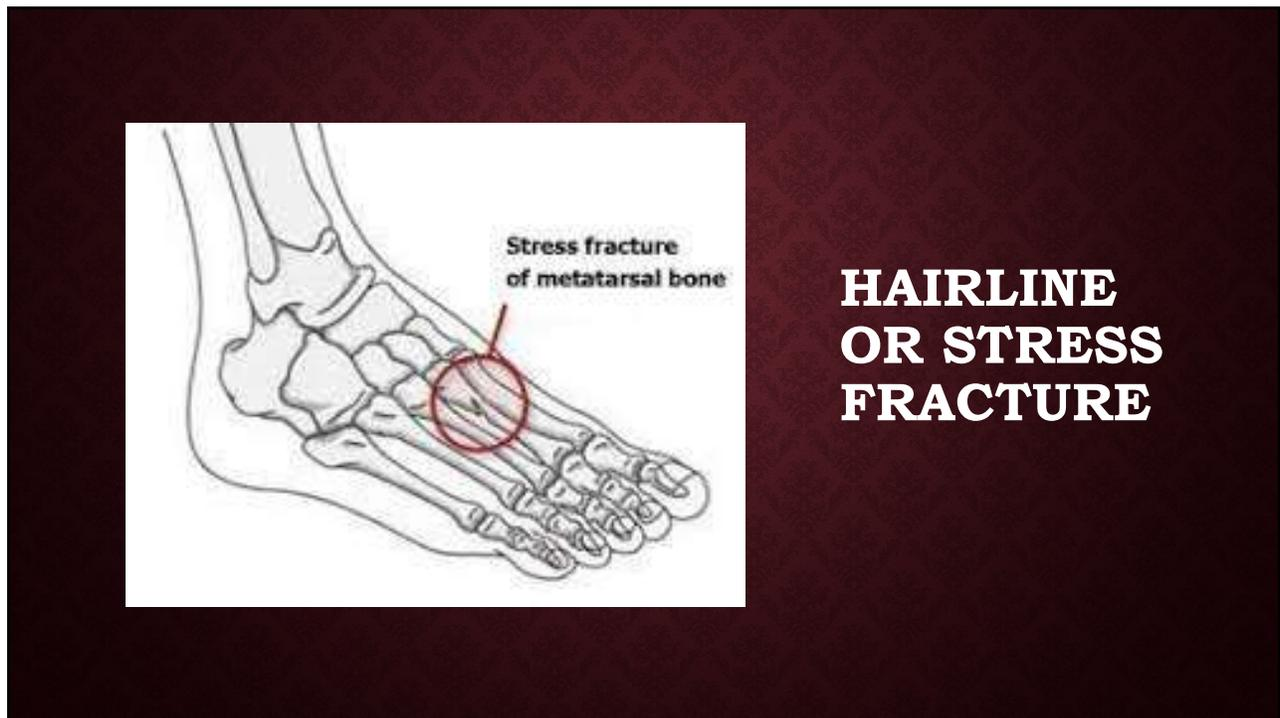

28



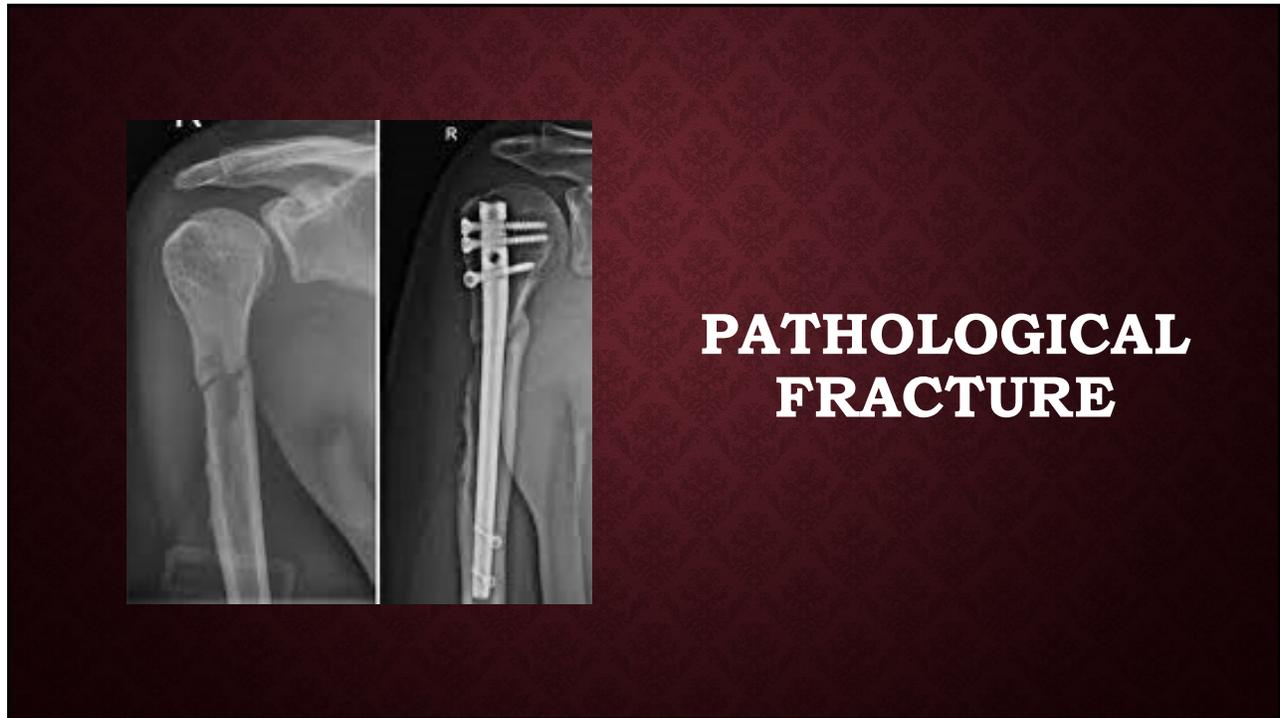

29



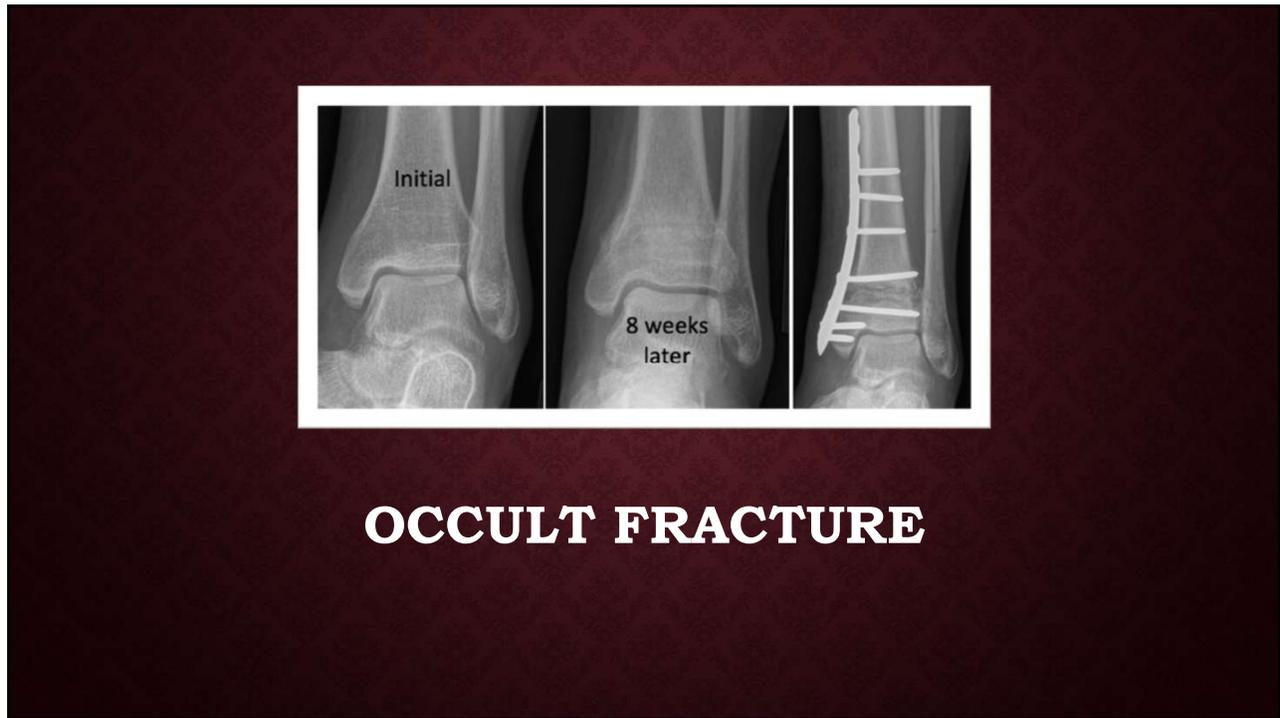

30



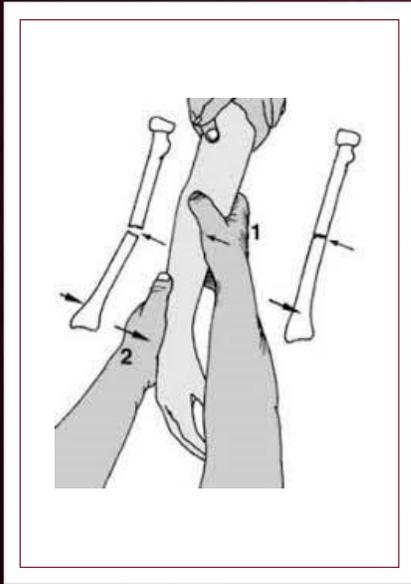

CLOSED REDUCTION

31

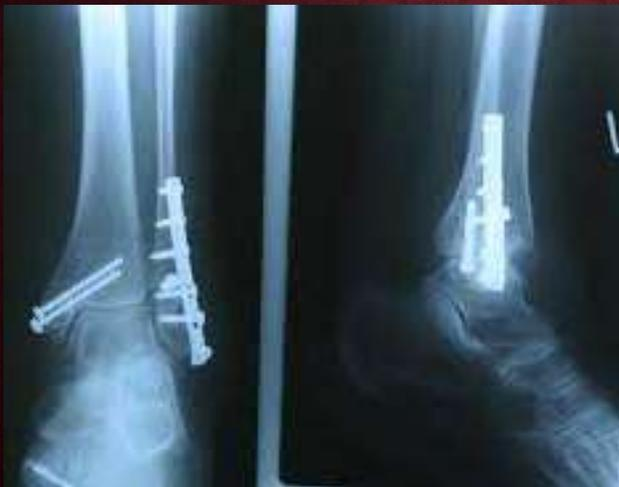

ORIF OPEN REDUCTION INTERNAL FIXATION

32



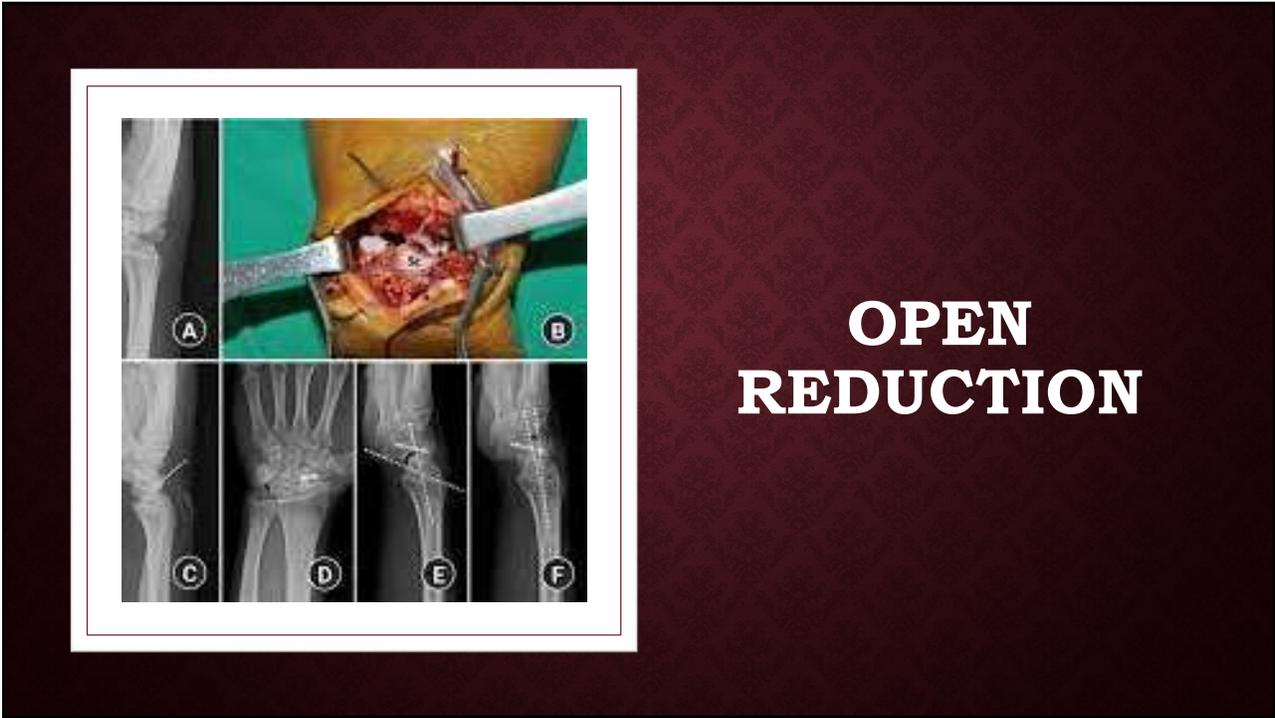

33



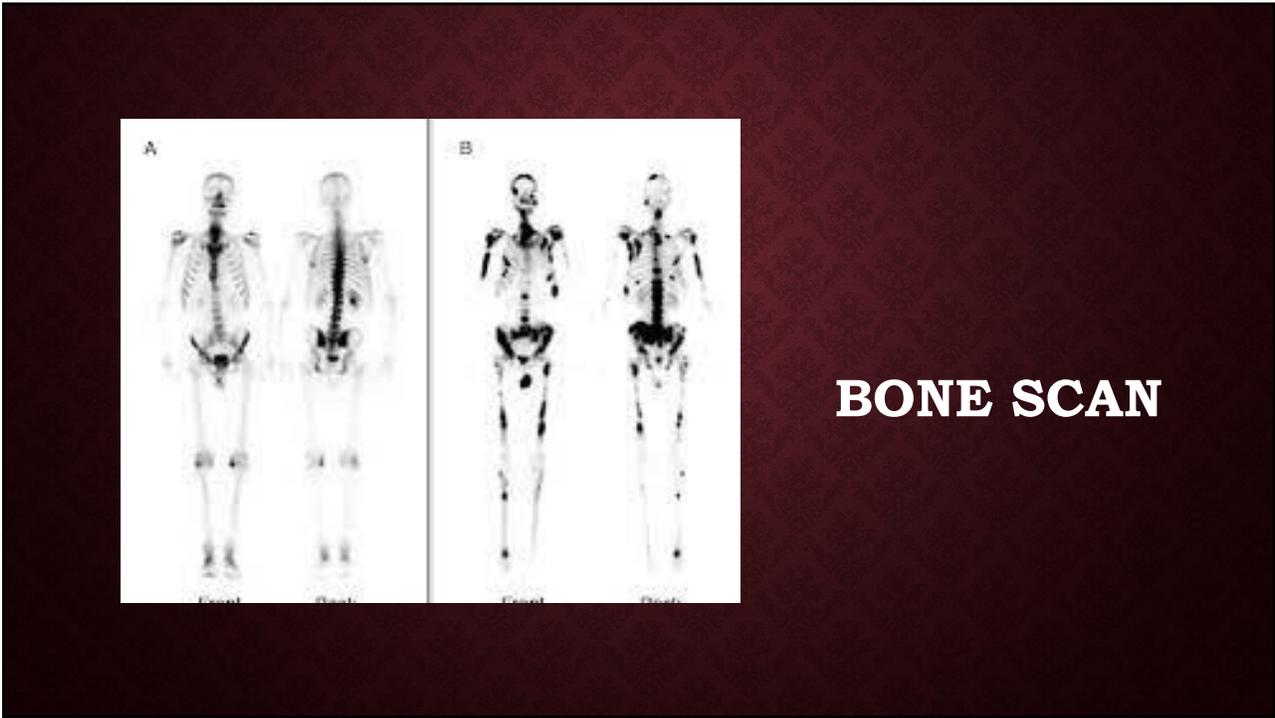

34



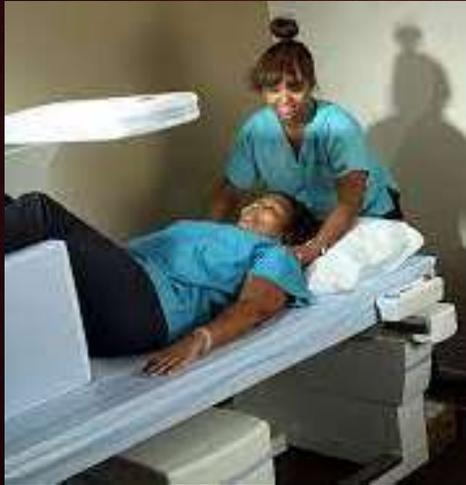

**DUAL ENERGY X-
RAY
ABSORPTIOMETRY
(DEXA)**

35

**ABBREVIATIONS
ON PG. 189
KNOW ALL**

36