Chapter 6 Part I

1



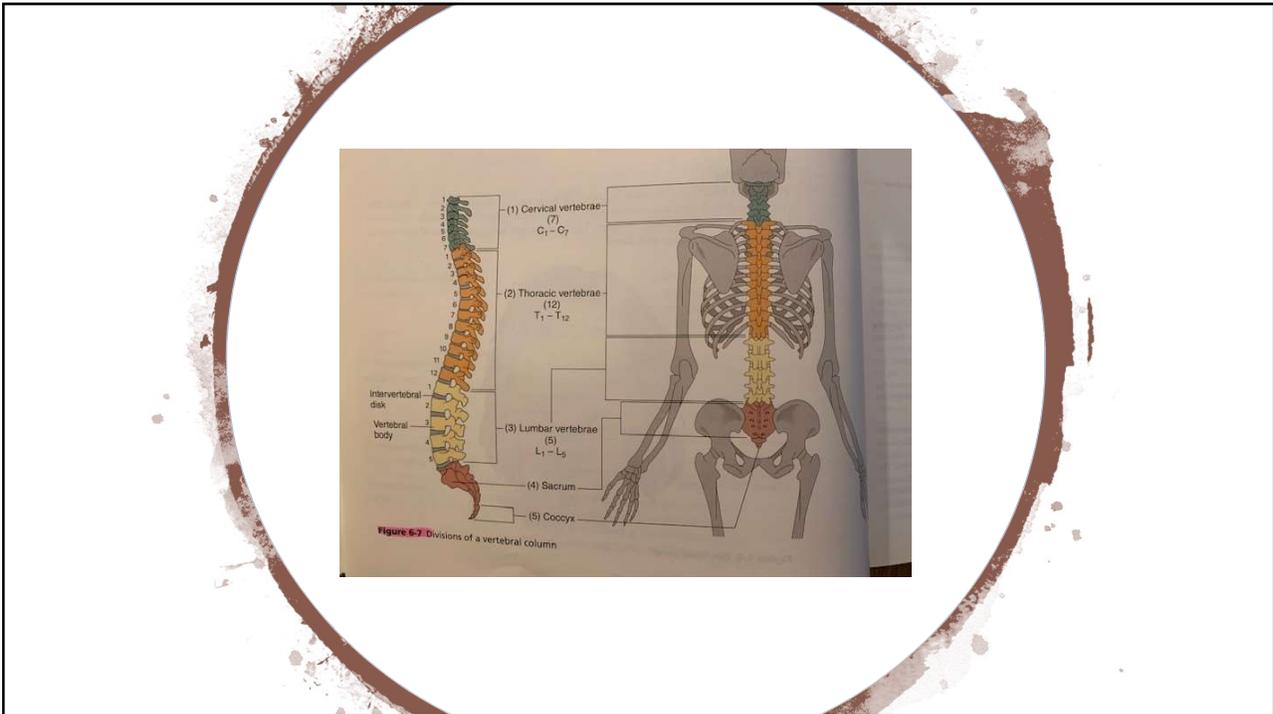

2

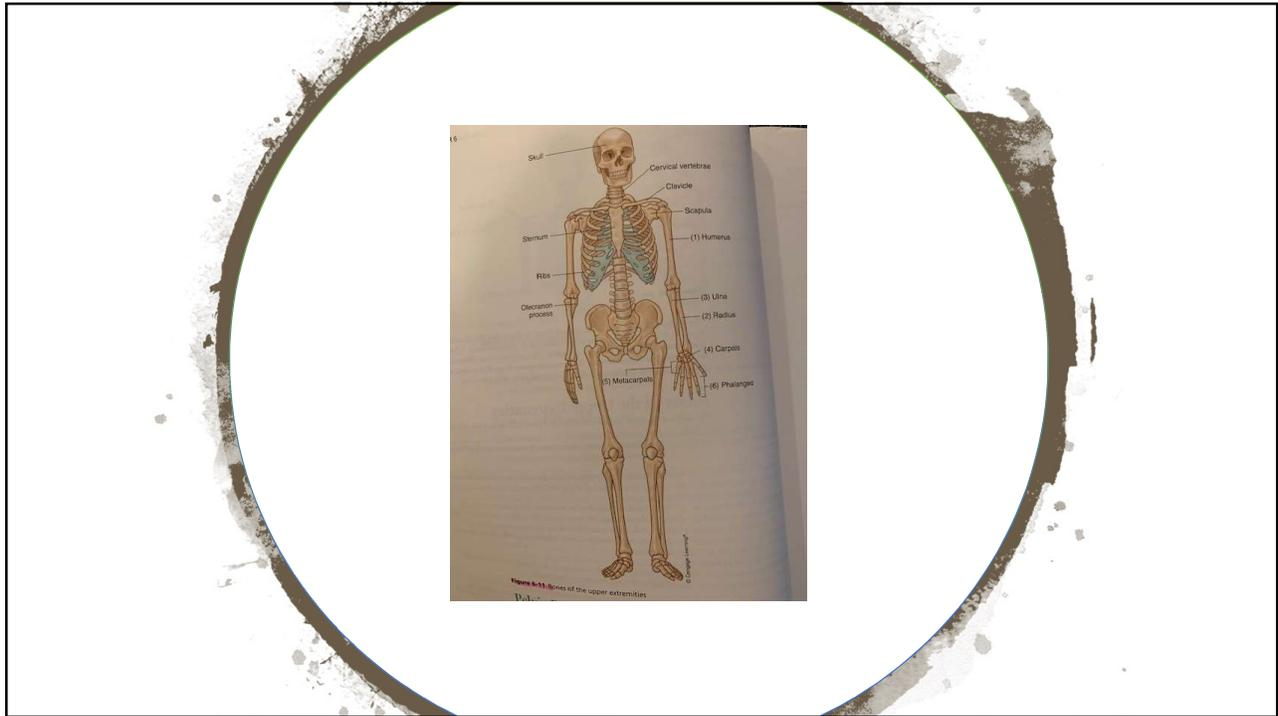

3

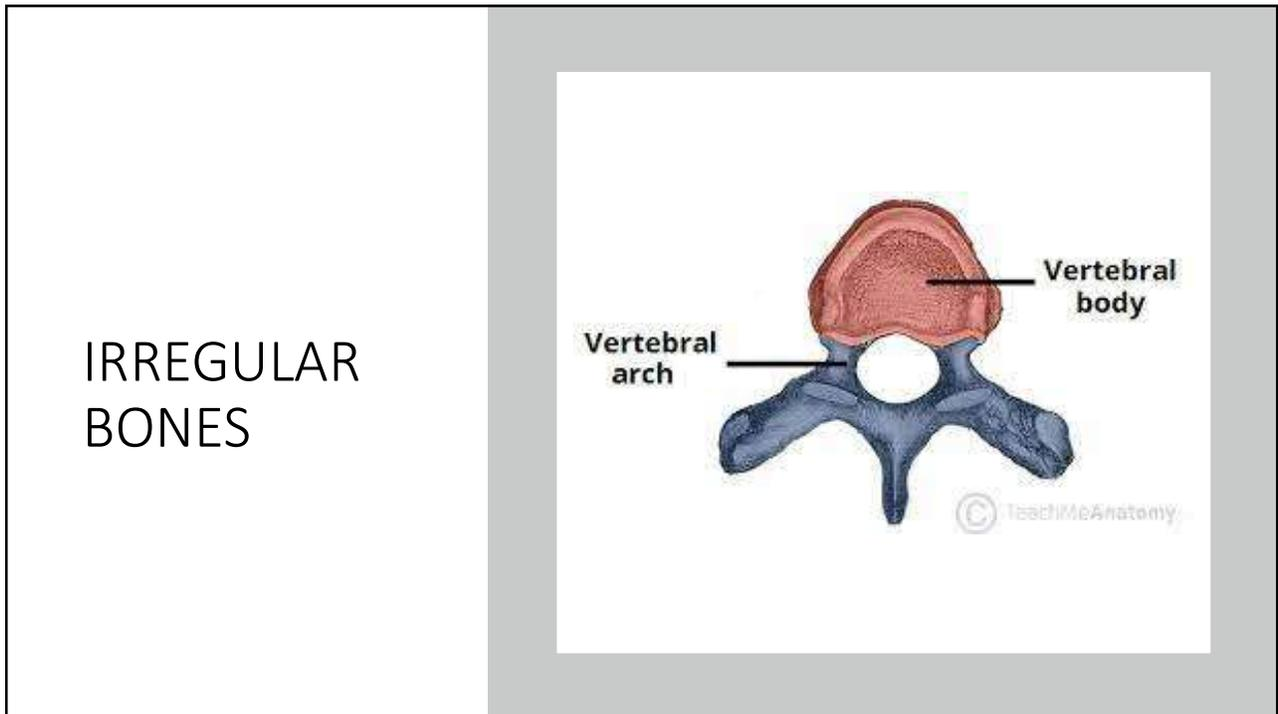

IRREGULAR
BONES

4

5



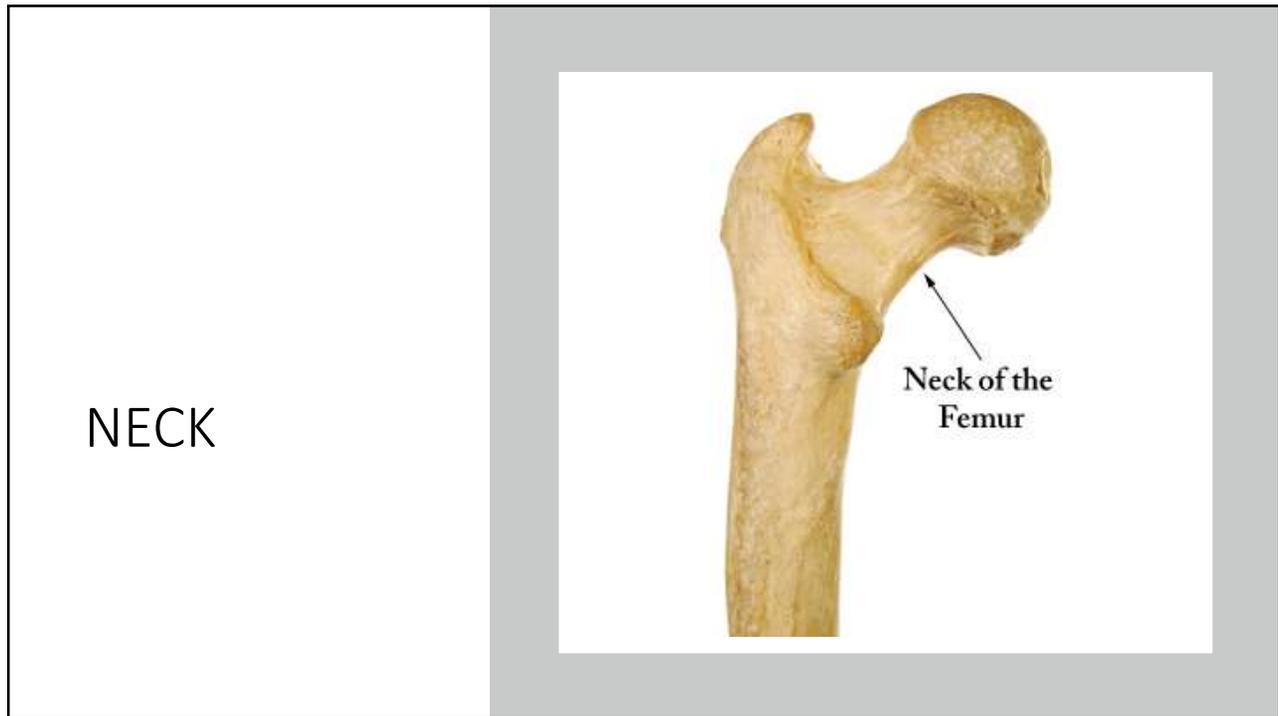

6

TUBEROSITY



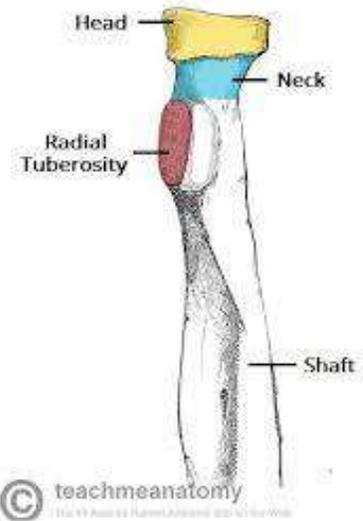

7

TROCHANTER



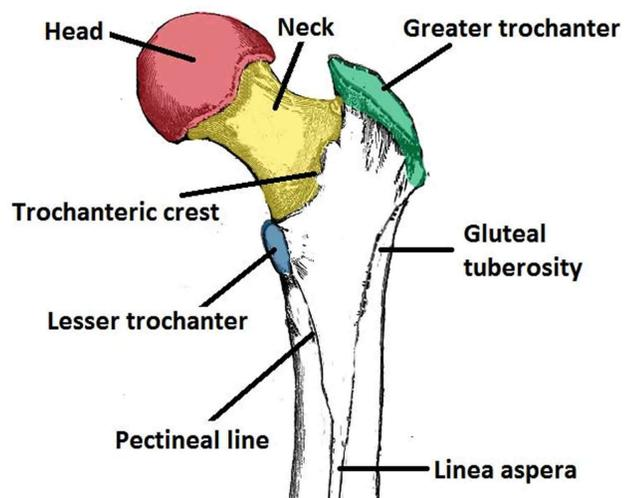

8

CONDYLE



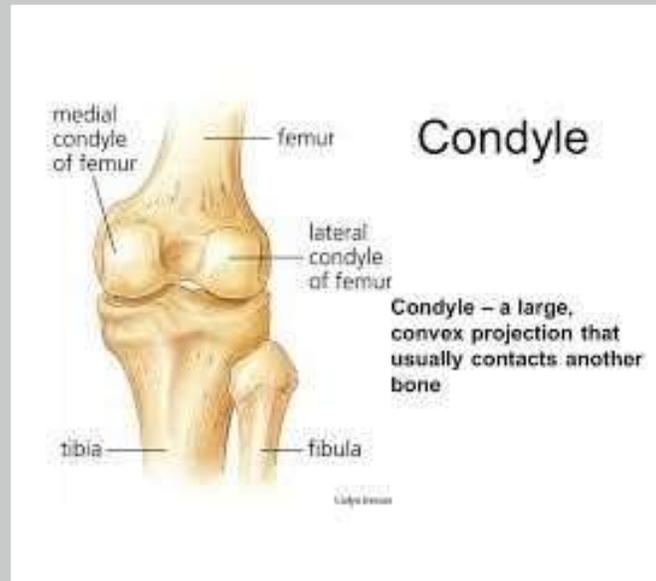

9

CREST



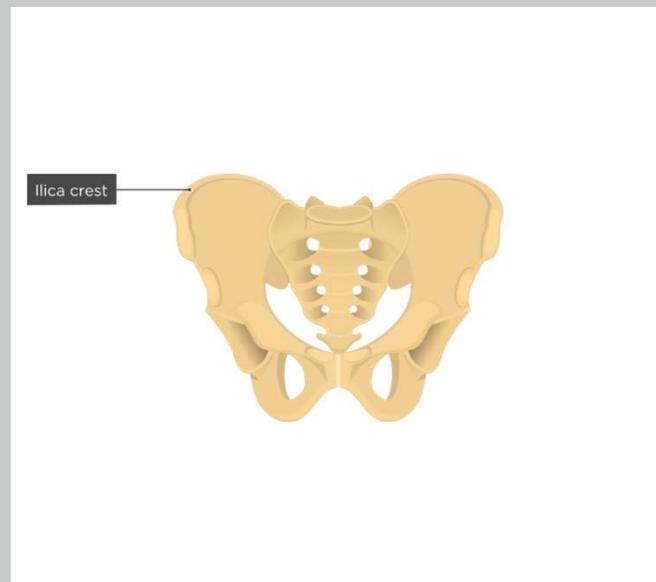

10



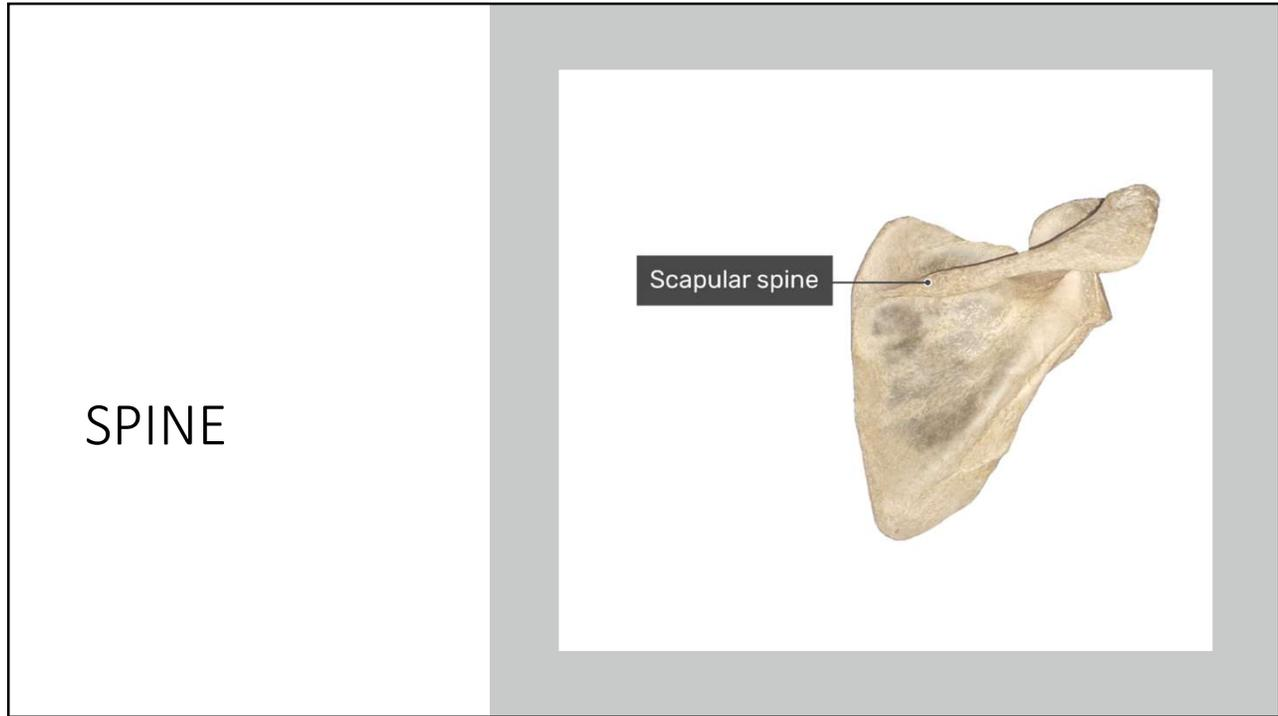

11



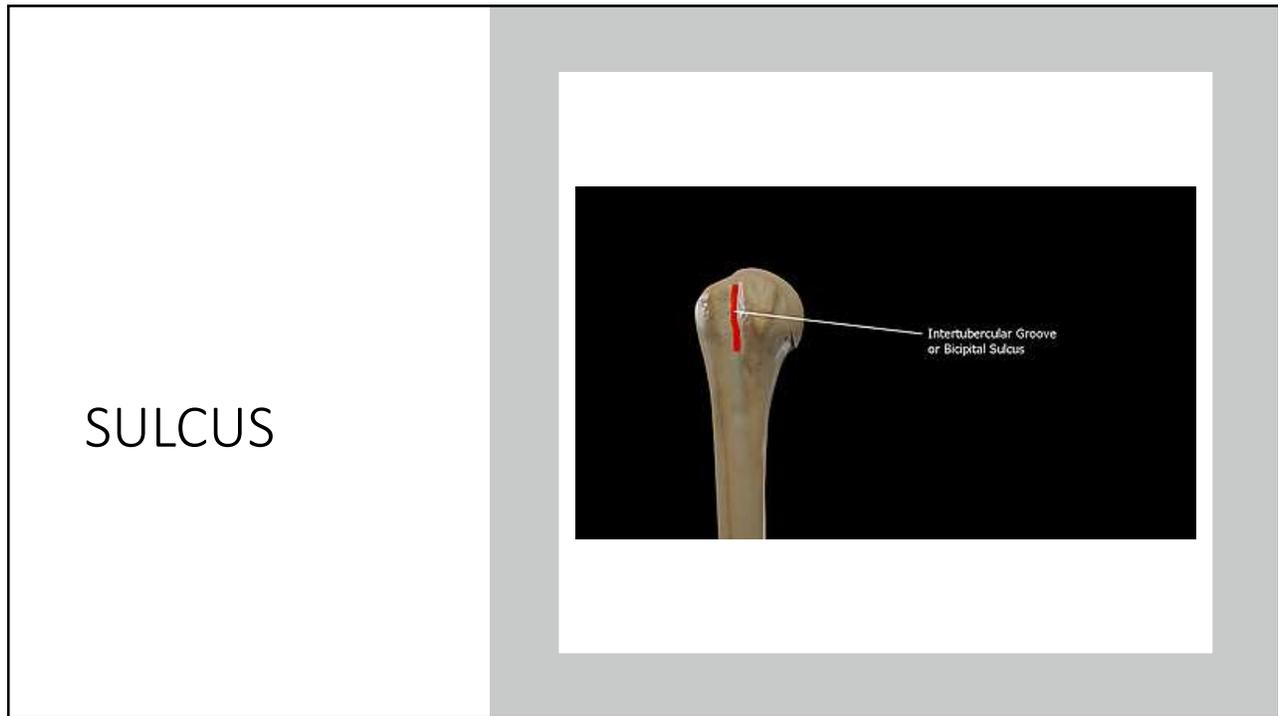

12

SINUS

13

FISSURE

14

FOSSA



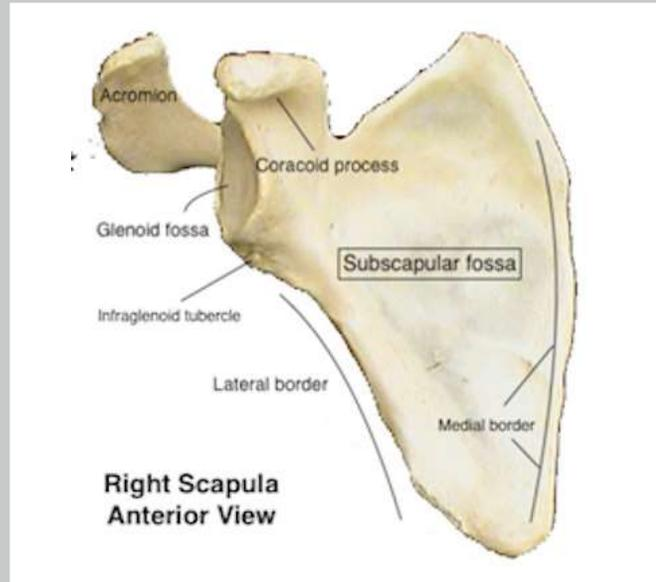

15

FORAMEN



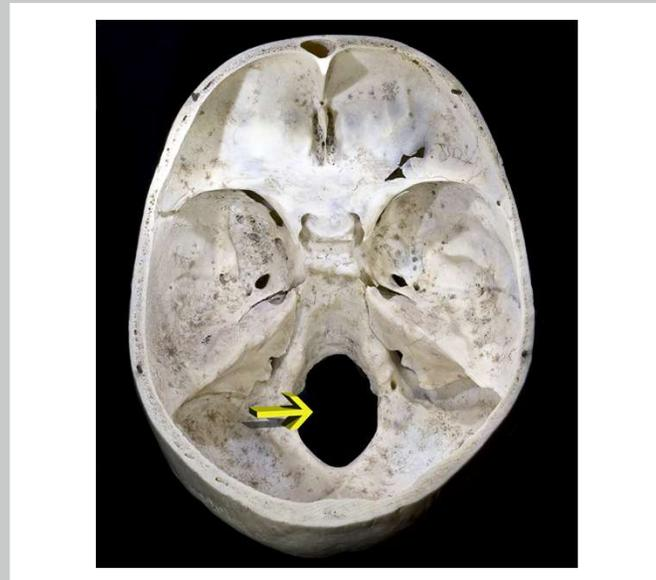

16

FRONTAL BONE



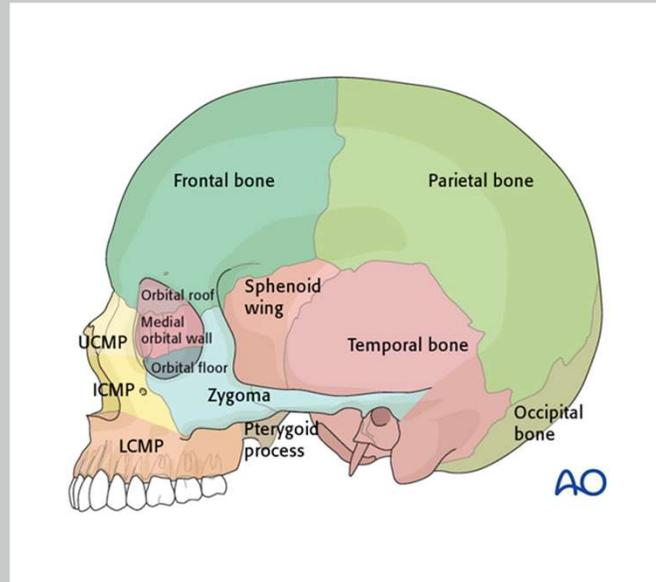

17

PARIETAL BONE



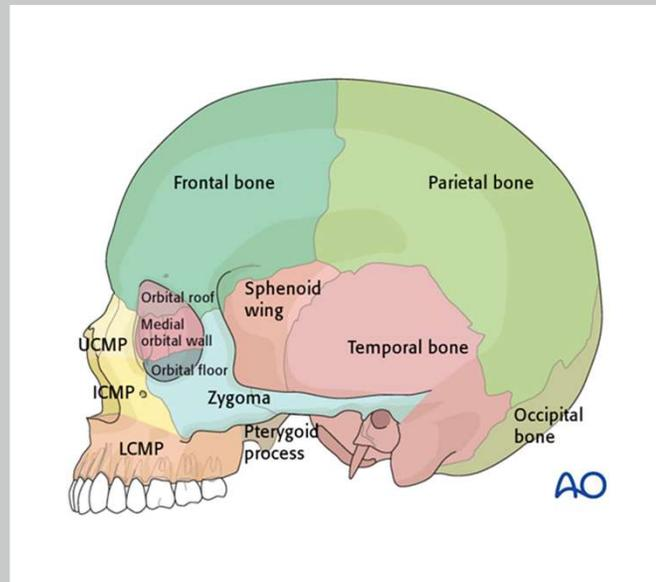

18

OCCIPITAL BONE



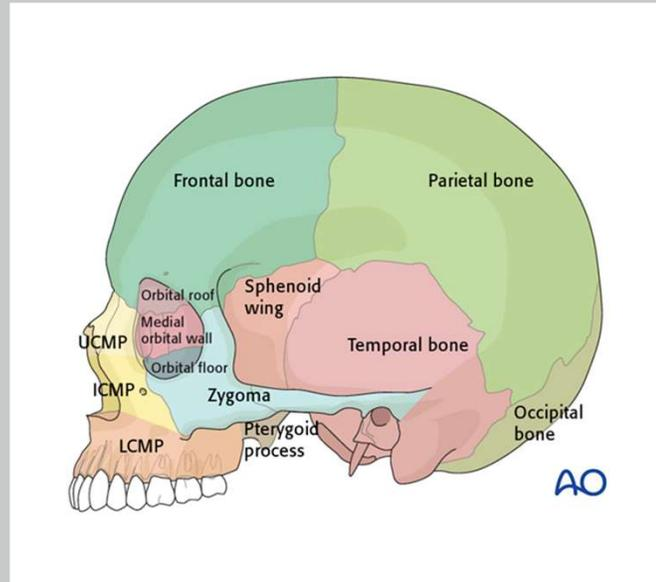

19

TEMPORAL BONE



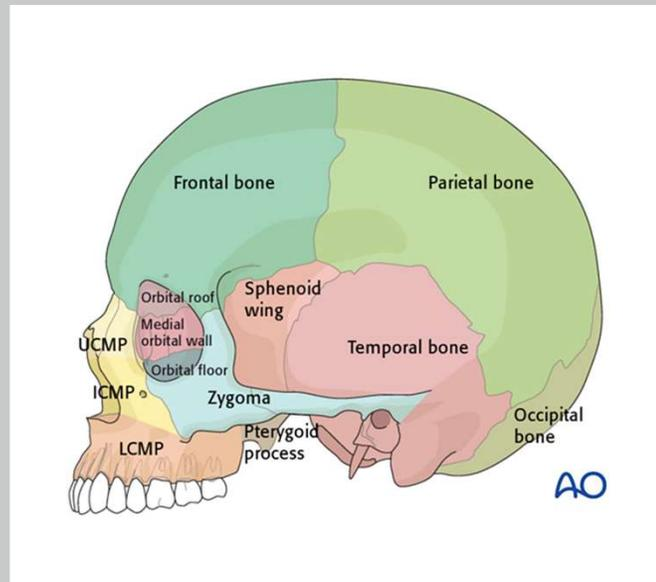

20

SPHENOID BONE



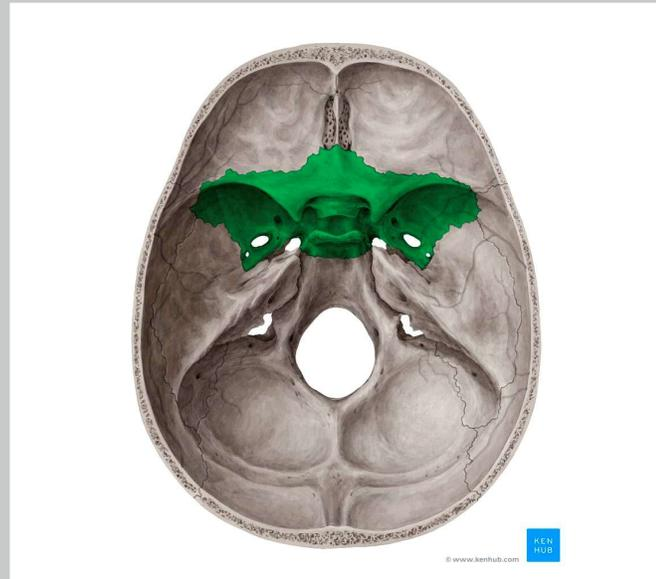

21

ETHMOID BONE



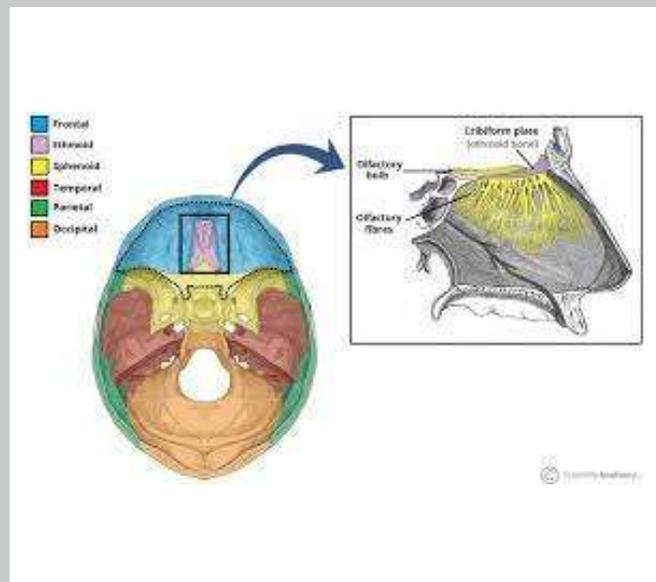

22

MANDIBULAR BONE



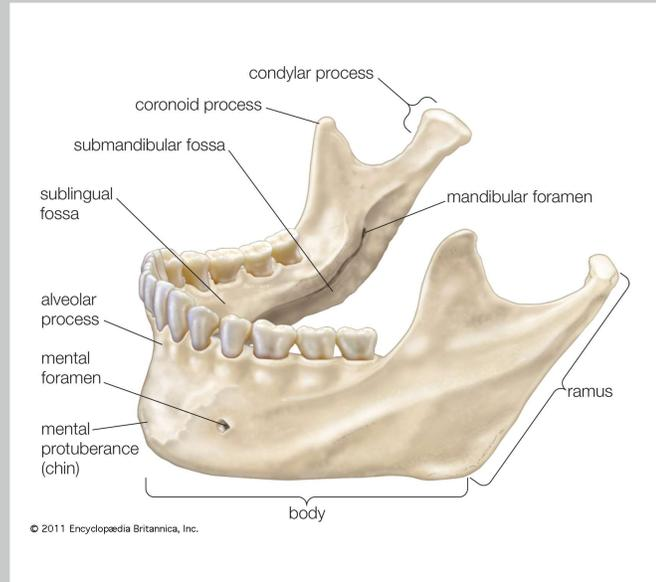

23

MAXILLARY BONE



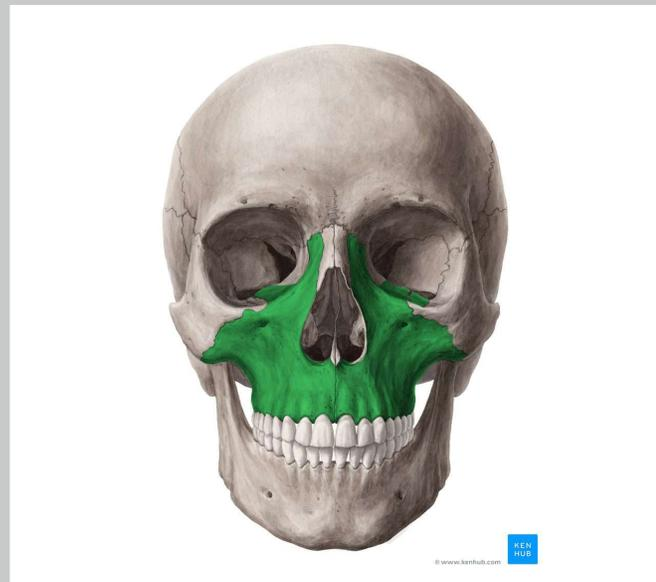

24

ZYGOMATIC BONE



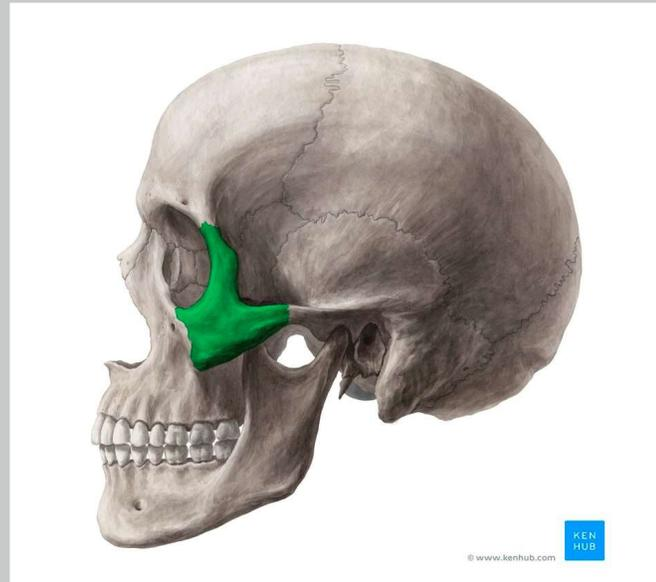

25

NASAL BONE



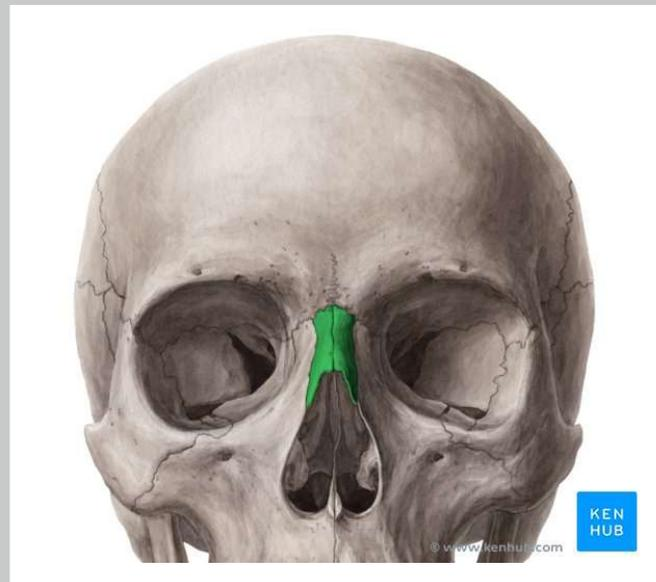

26

LACRIMAL BONE



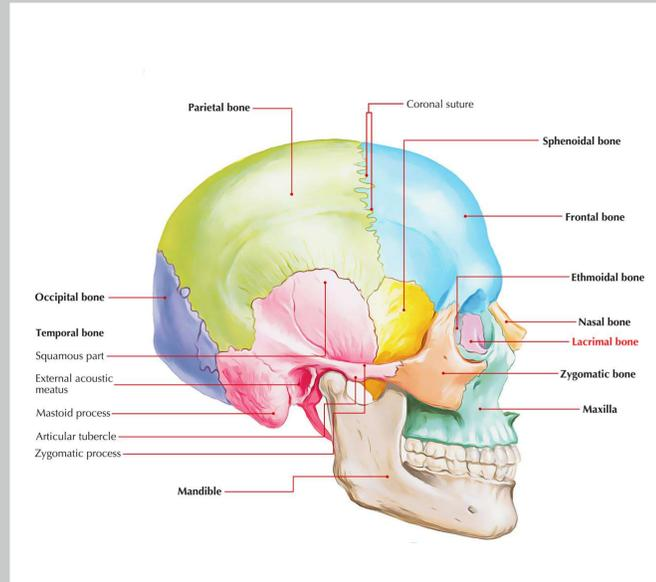

27

VOMER



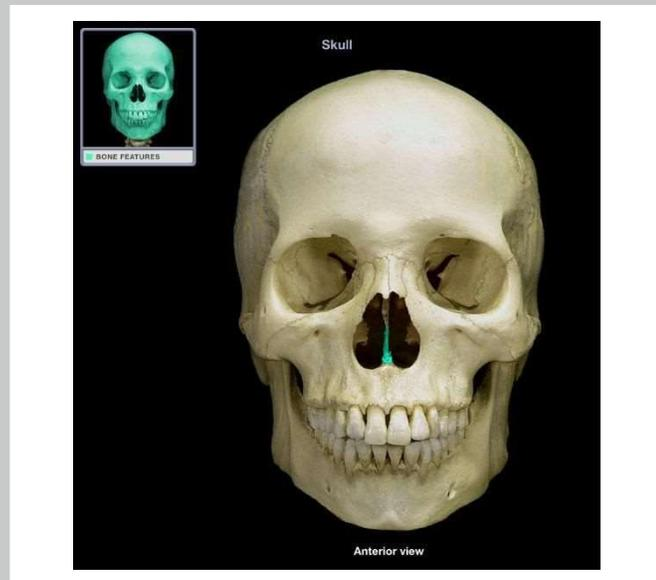

28

PALATINE BONE



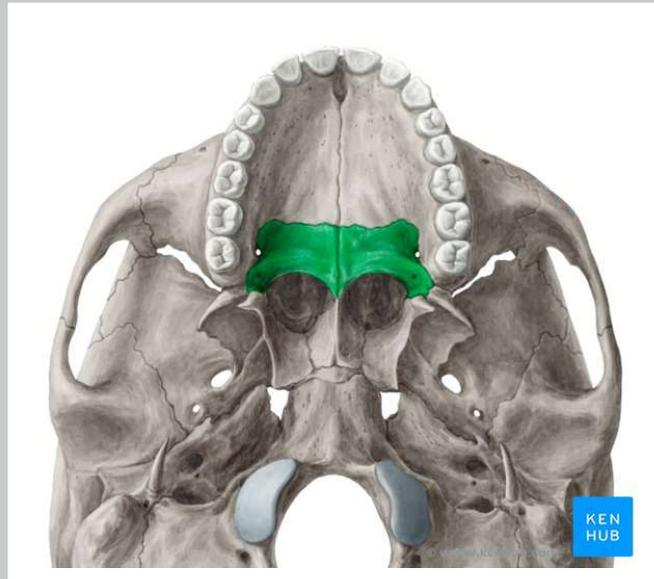

29

NASAL CONCHAE



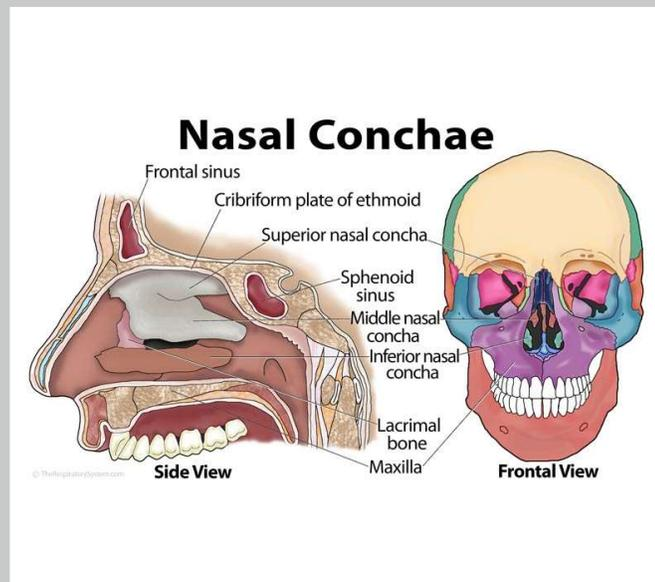

30

CERVICAL
VERTEBRAE



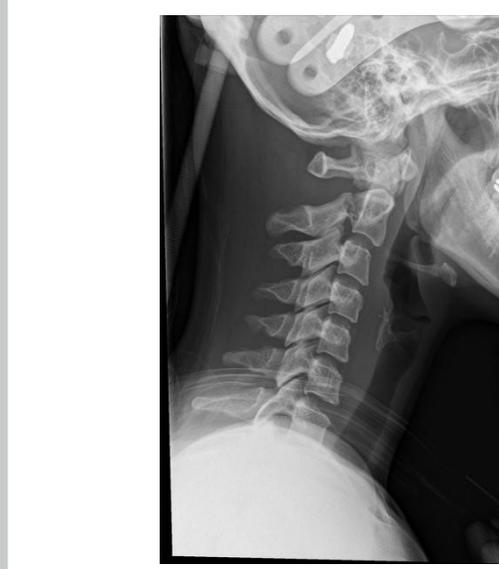

31

THORACIC
VERTEBRAE



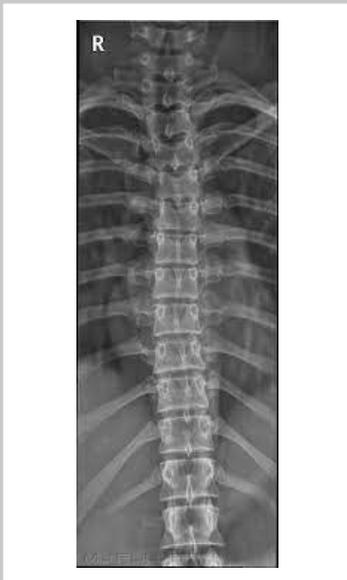

32

LUMBAR VERTEBRAE



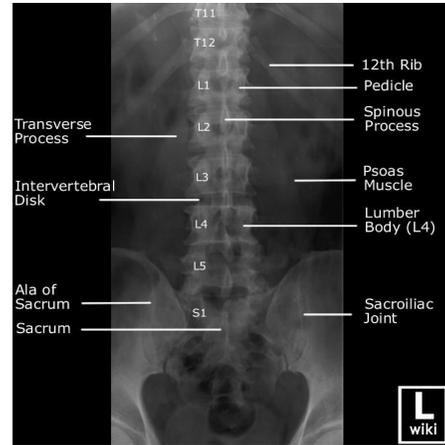

33

SACRUM



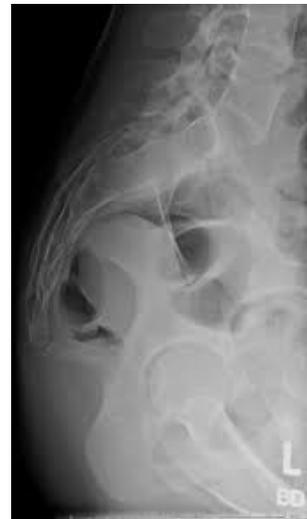

34

COCCYX



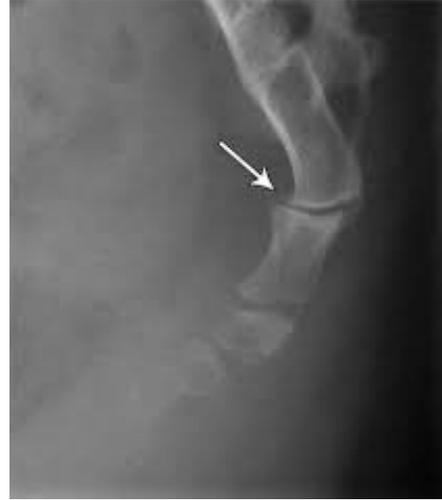

35

COSTAL CARTILAGE



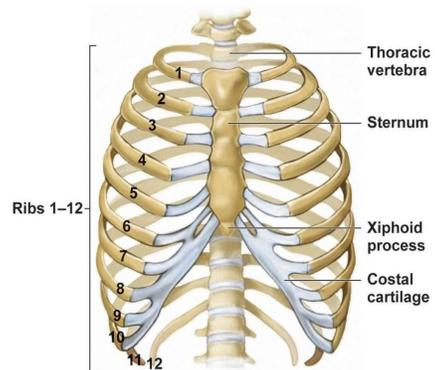

36

ANKYLOSING SPONDYLITIS



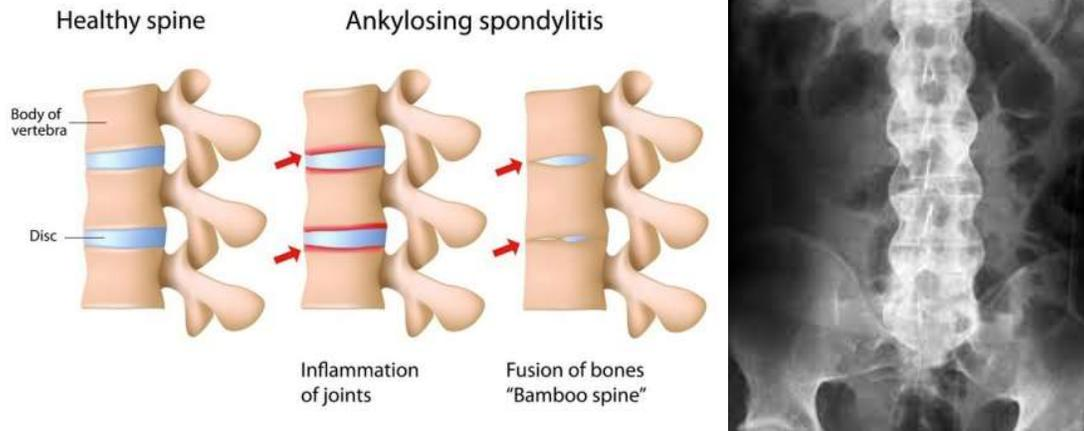

37

ARTHRODESIS



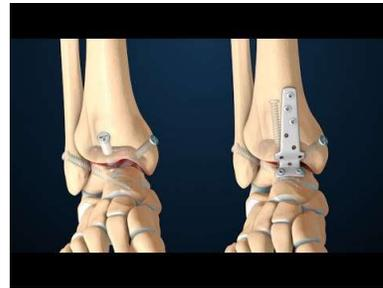

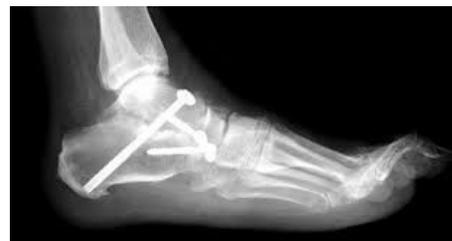

38

ARTICULAR CARTILAGE



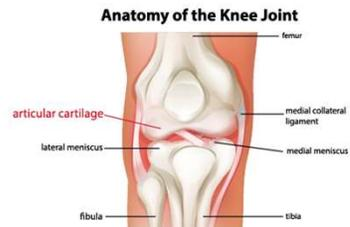

39

BONE PROCESSES



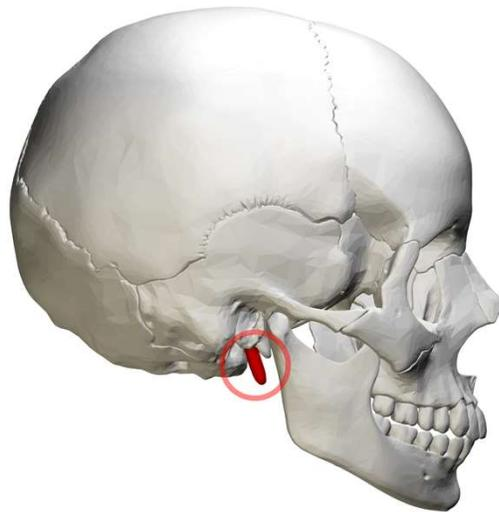

40

CANCELLOUS BONE



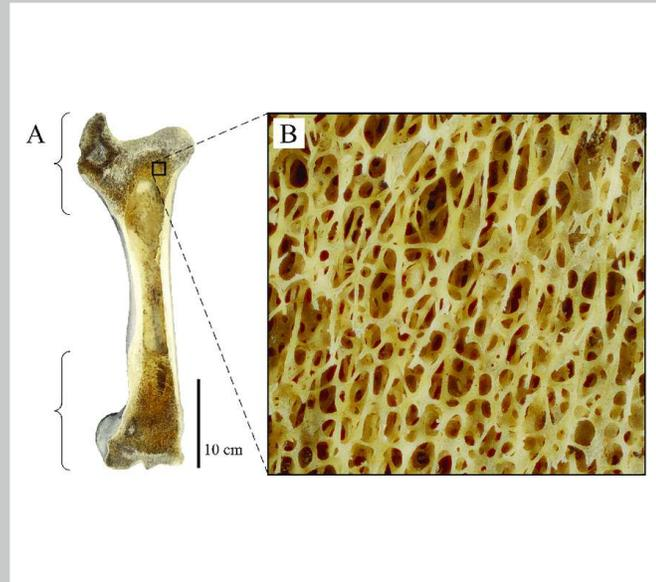

41

DIAPHYSIS



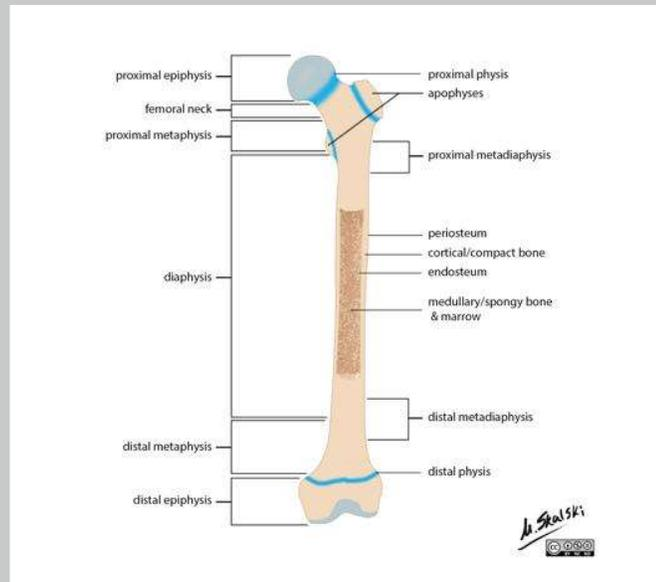

42

EPIPHYSEAL LINE



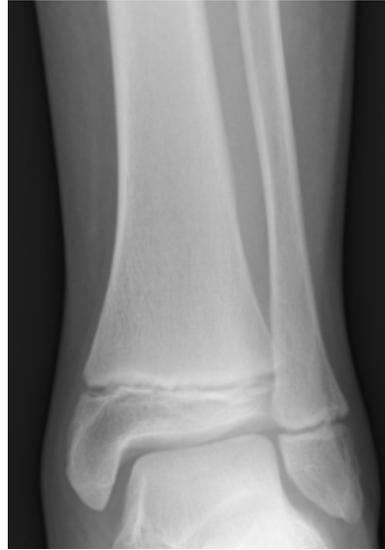

43

EPIPHYSIS



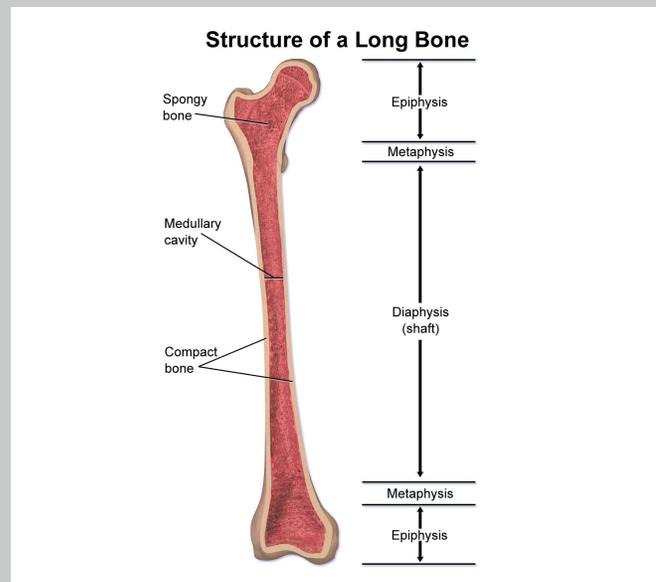

44

FALSE RIBS



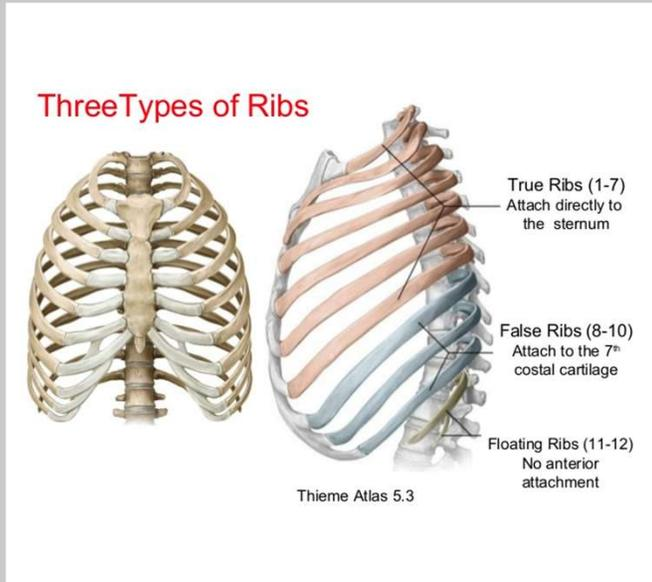

45

FLAT BONES



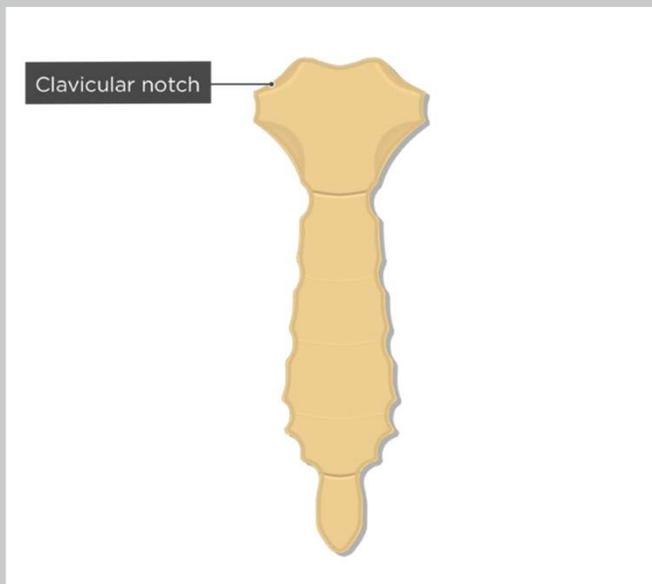

46

FLOATING RIBS



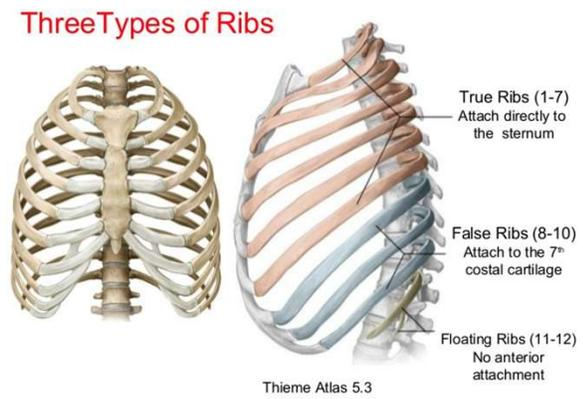

47

HEMATOPOIESIS



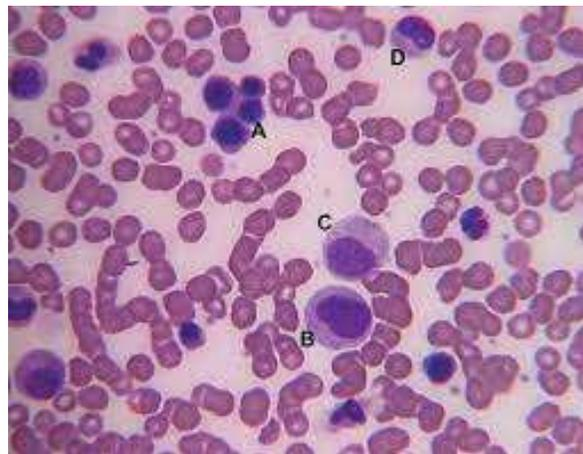

48



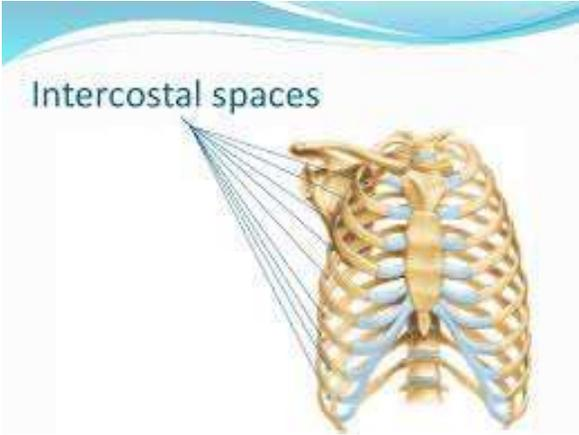

Intercostal spaces

INTERCOSTAL SPACES

49

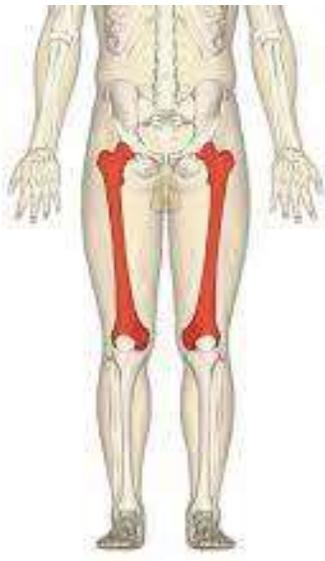

LONG BONES

50



MEDULLARY CAVITY

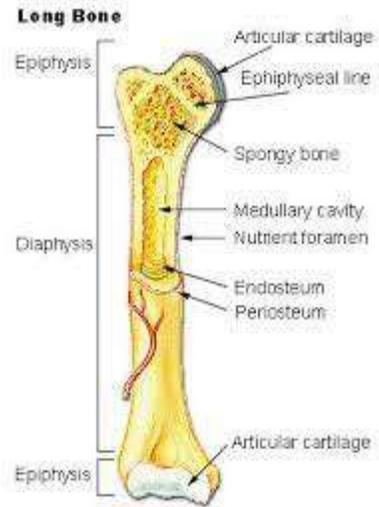

51



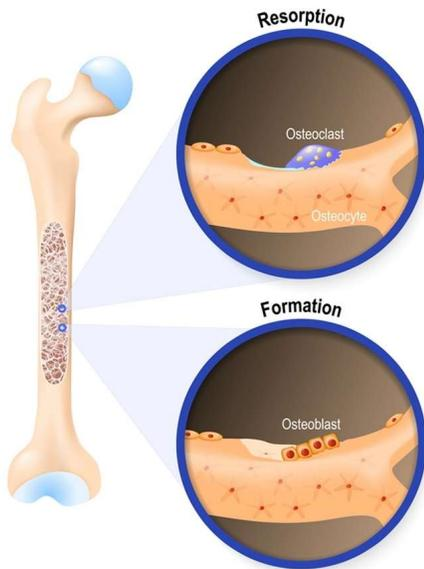

OSTEOBLASTS

52



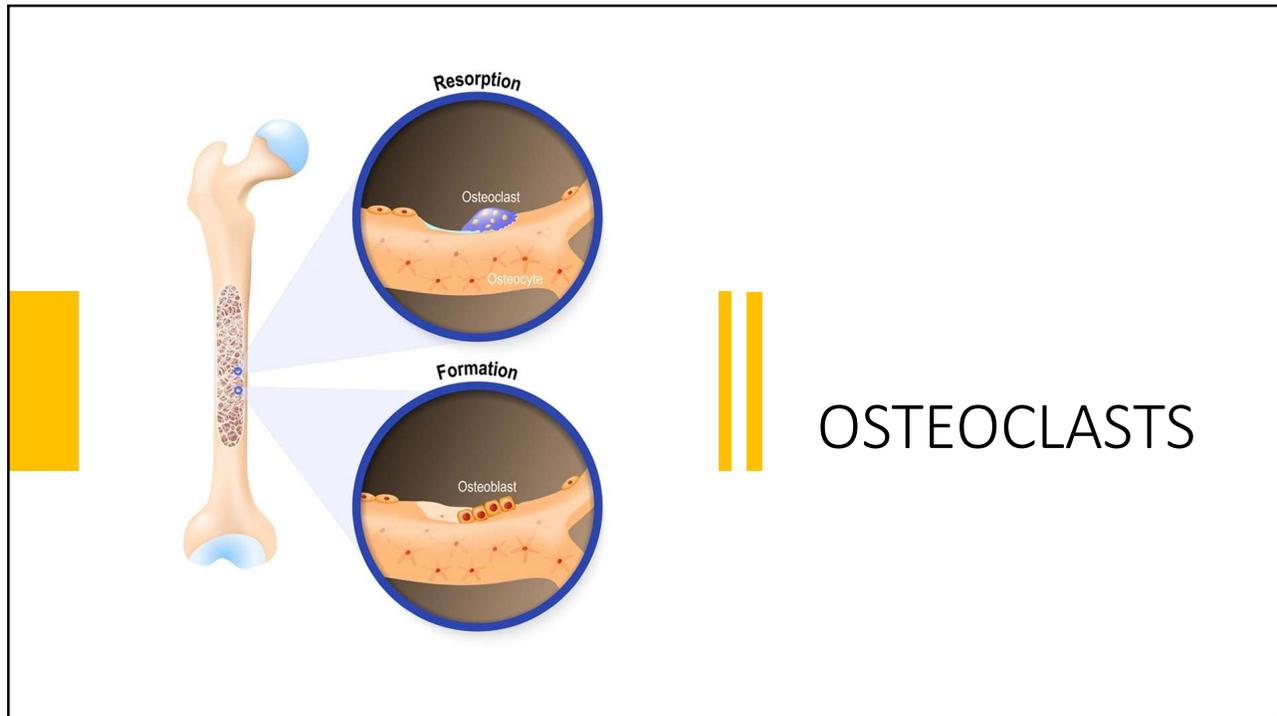

OSTEOCLASTS

53

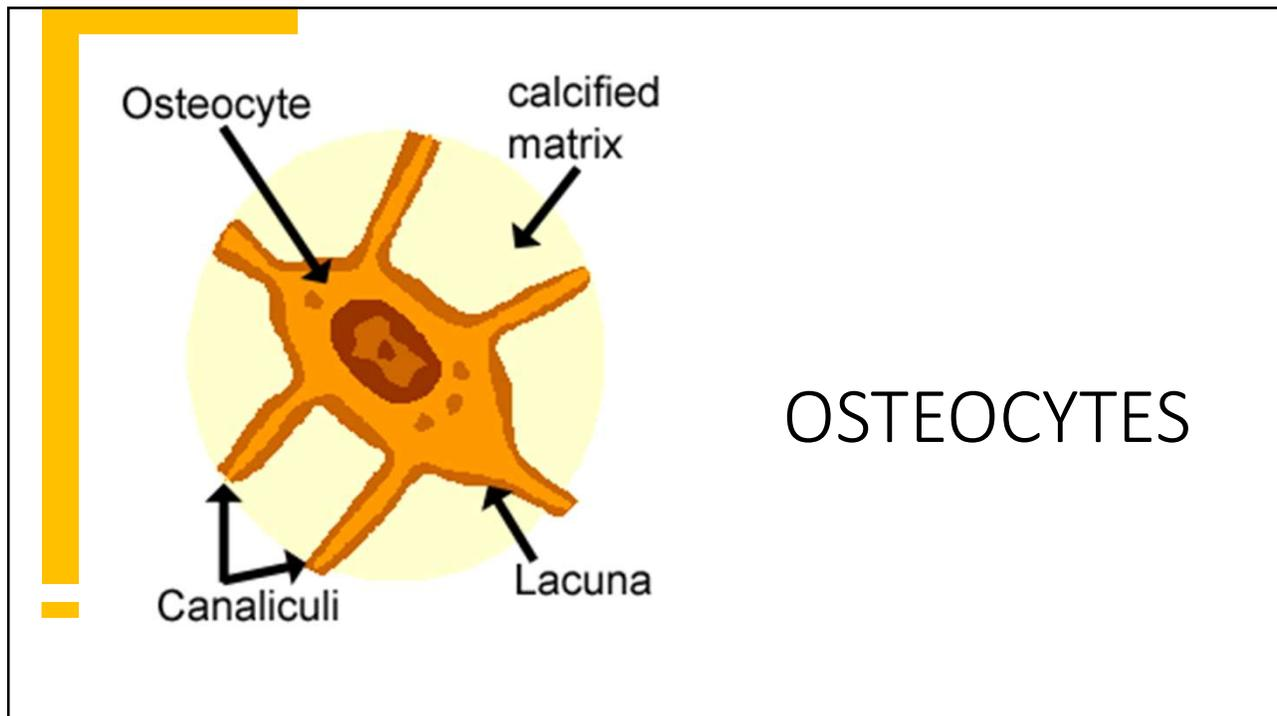

OSTEOCYTES

54



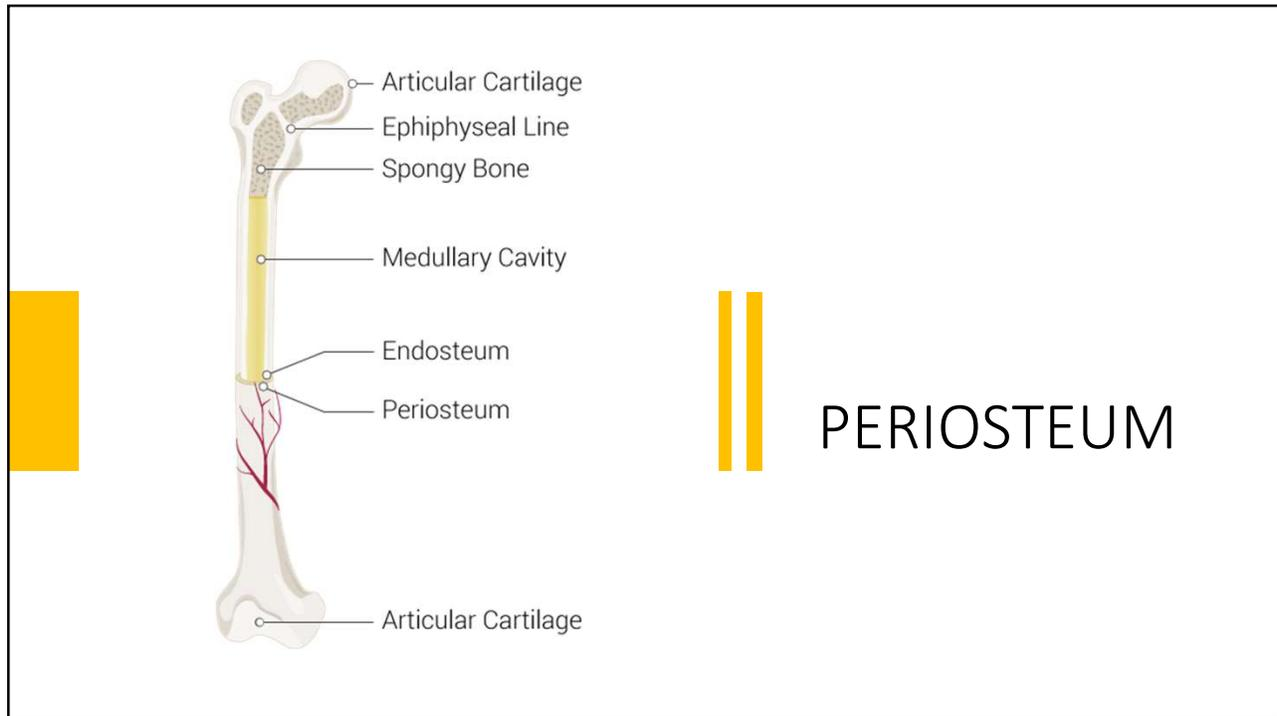

55



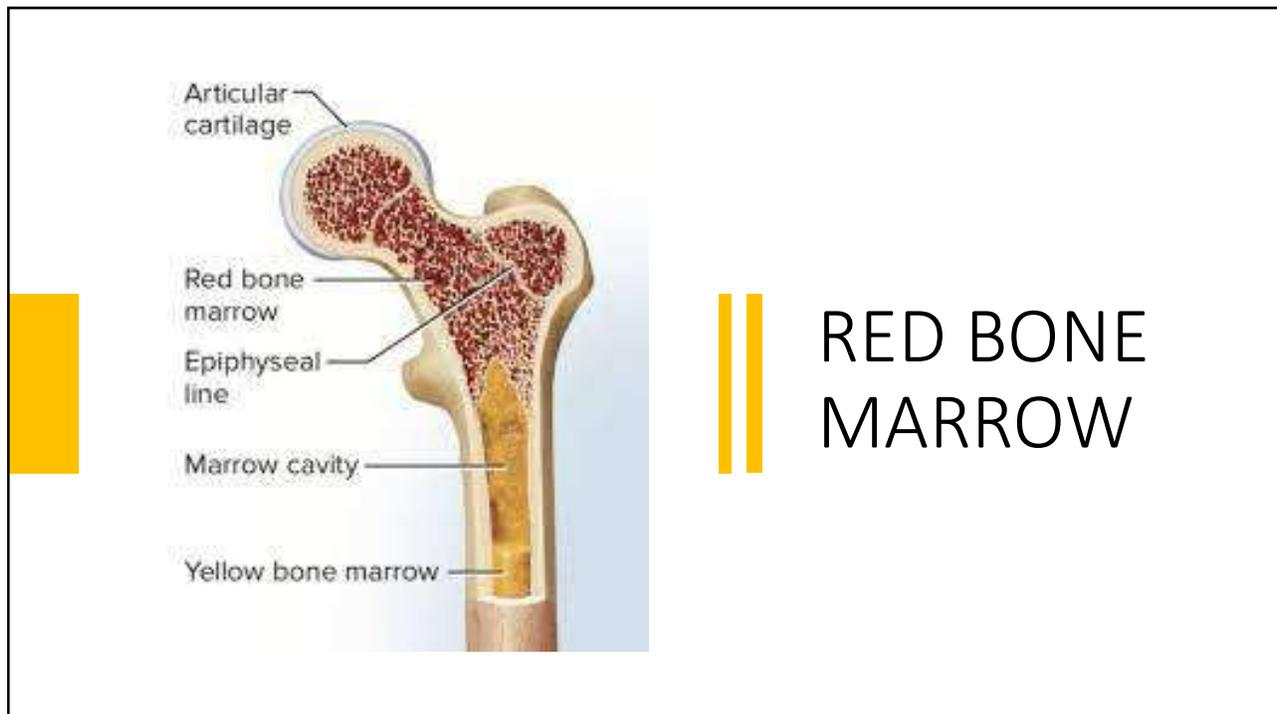

56



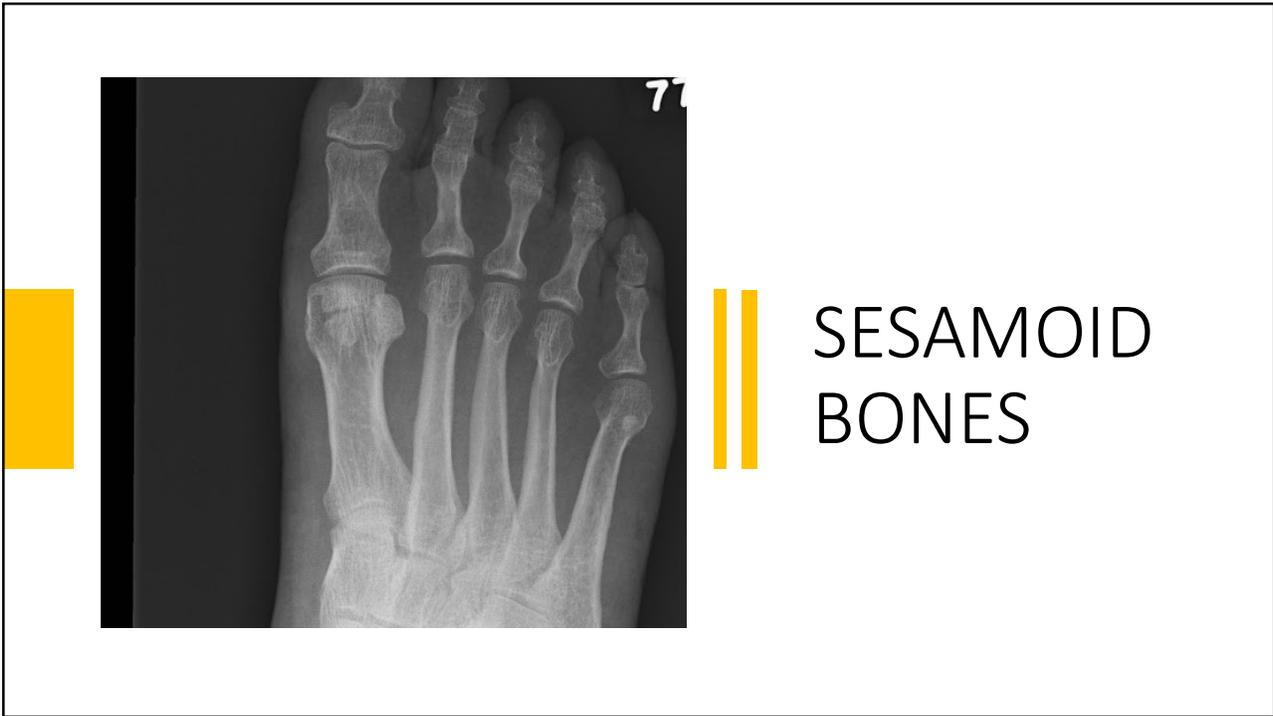

57



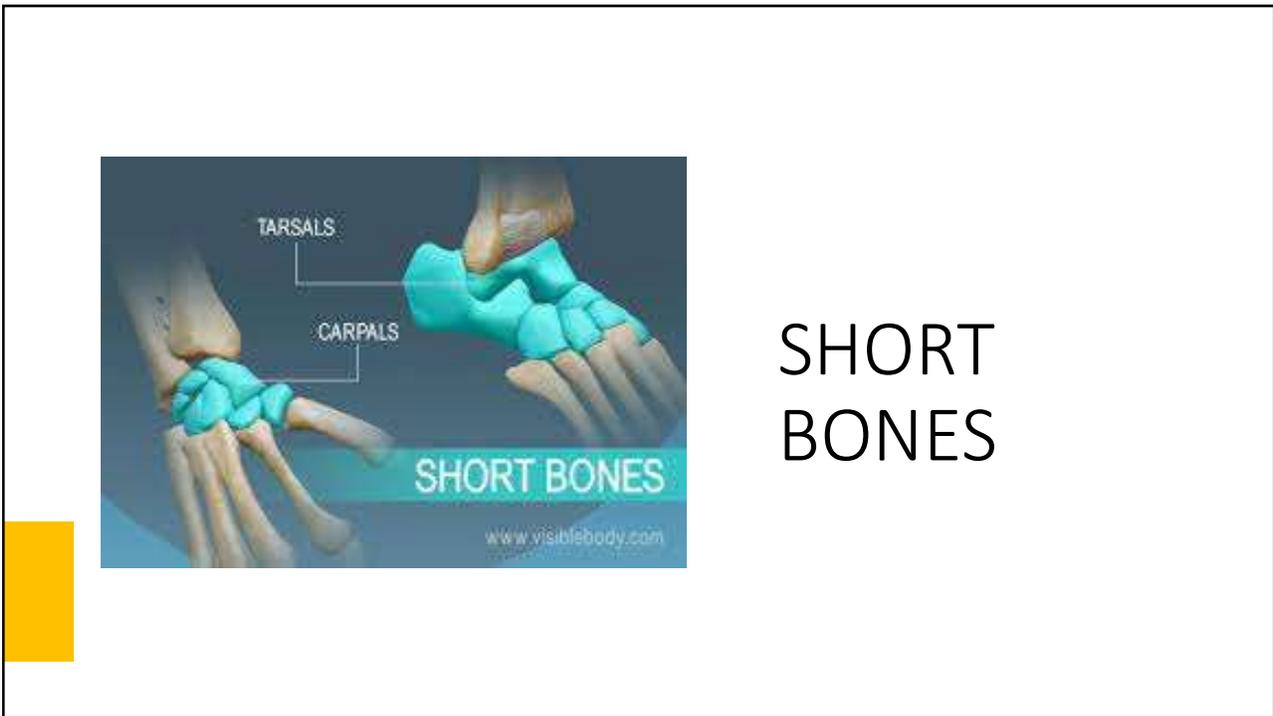

58



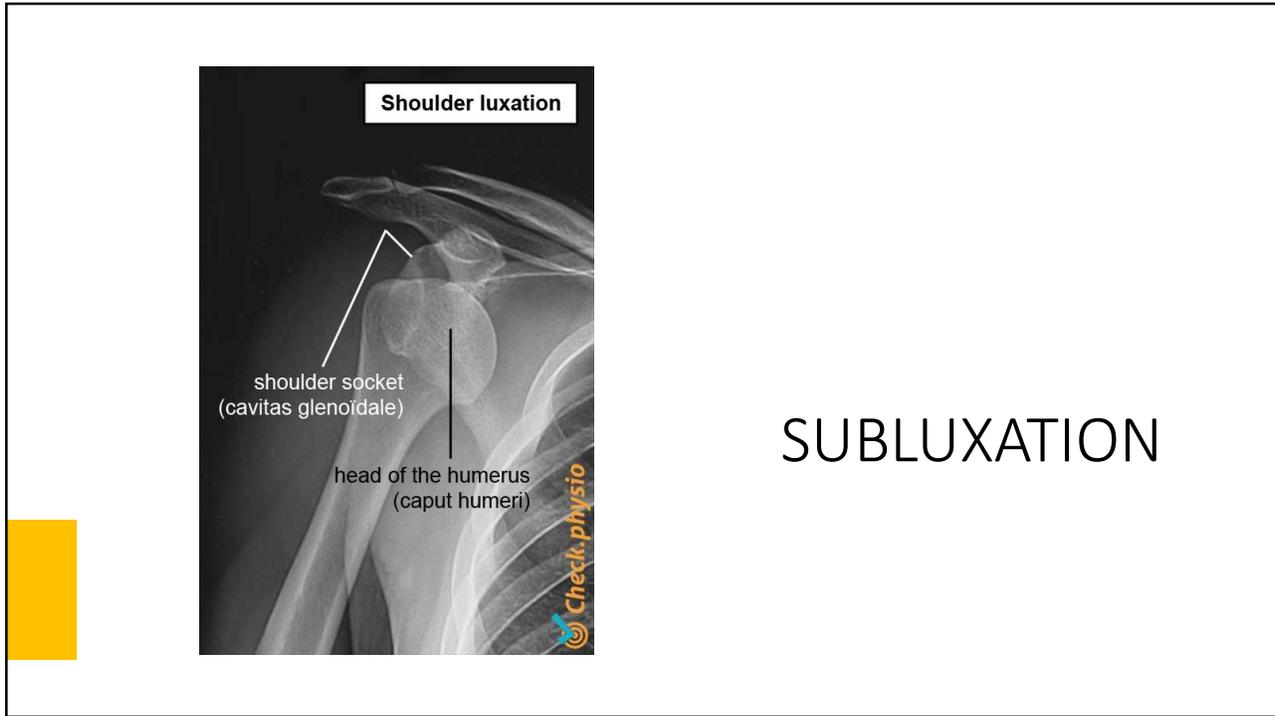

59



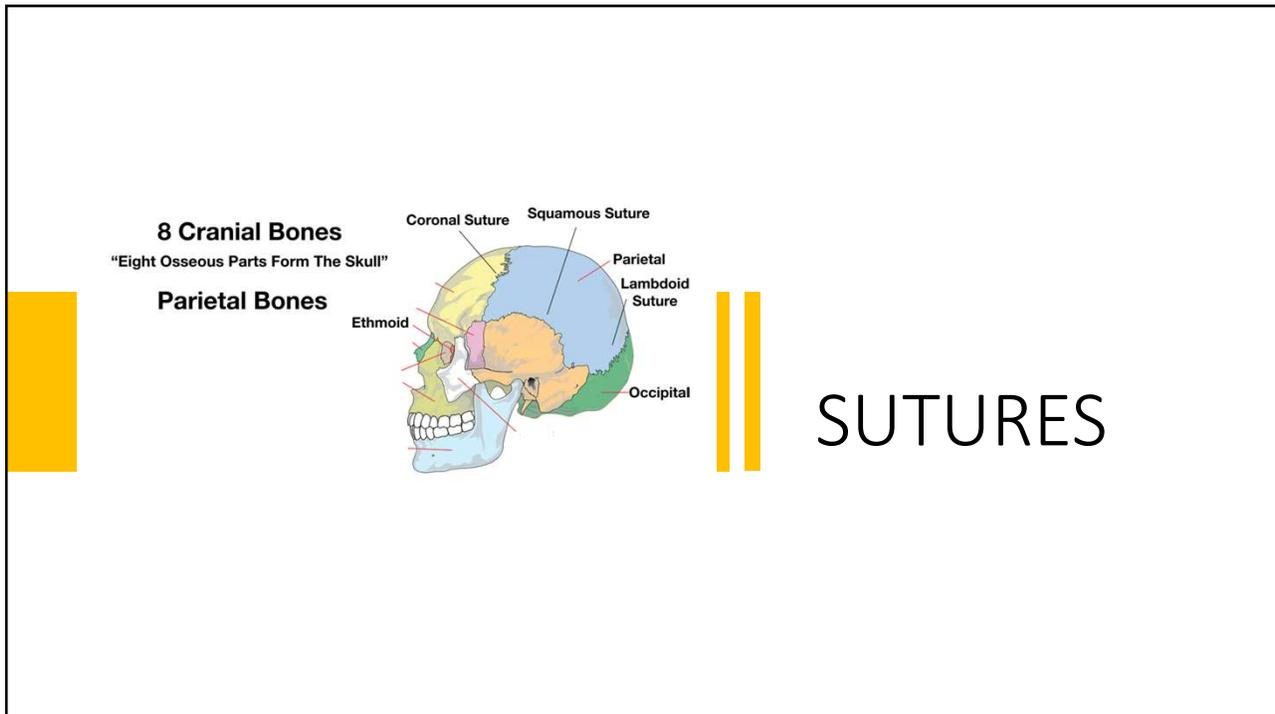

60



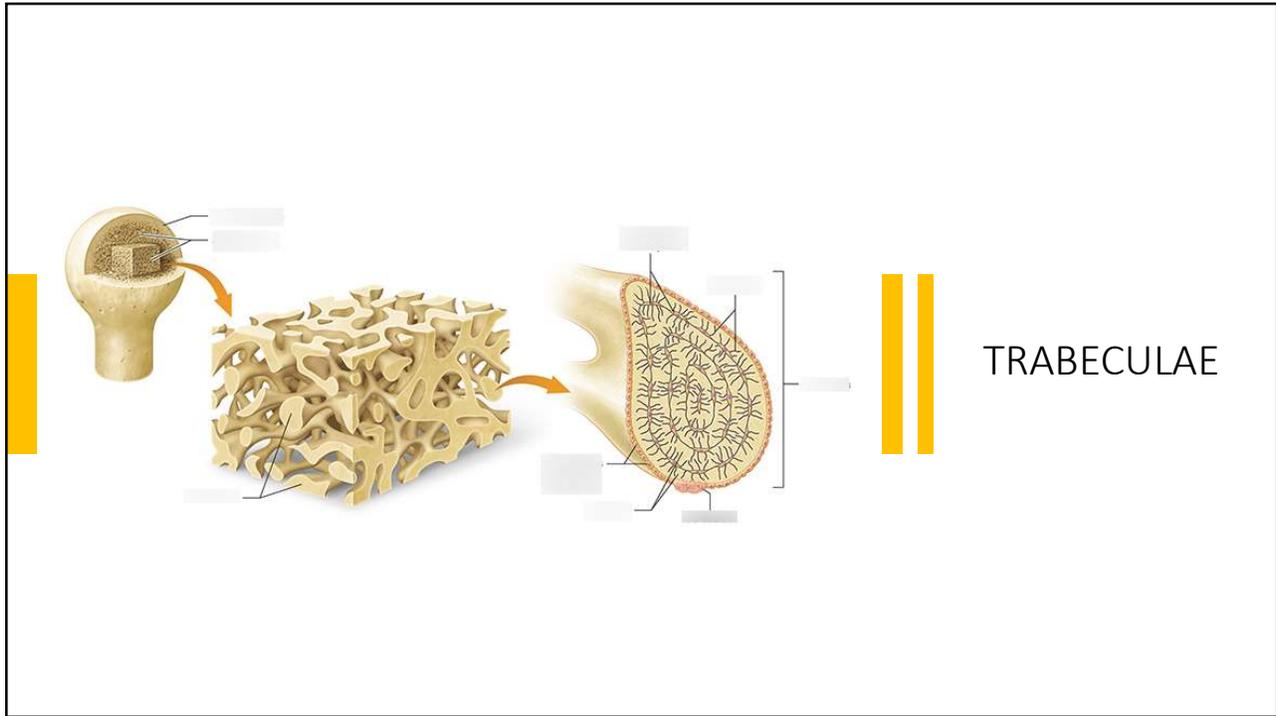

61



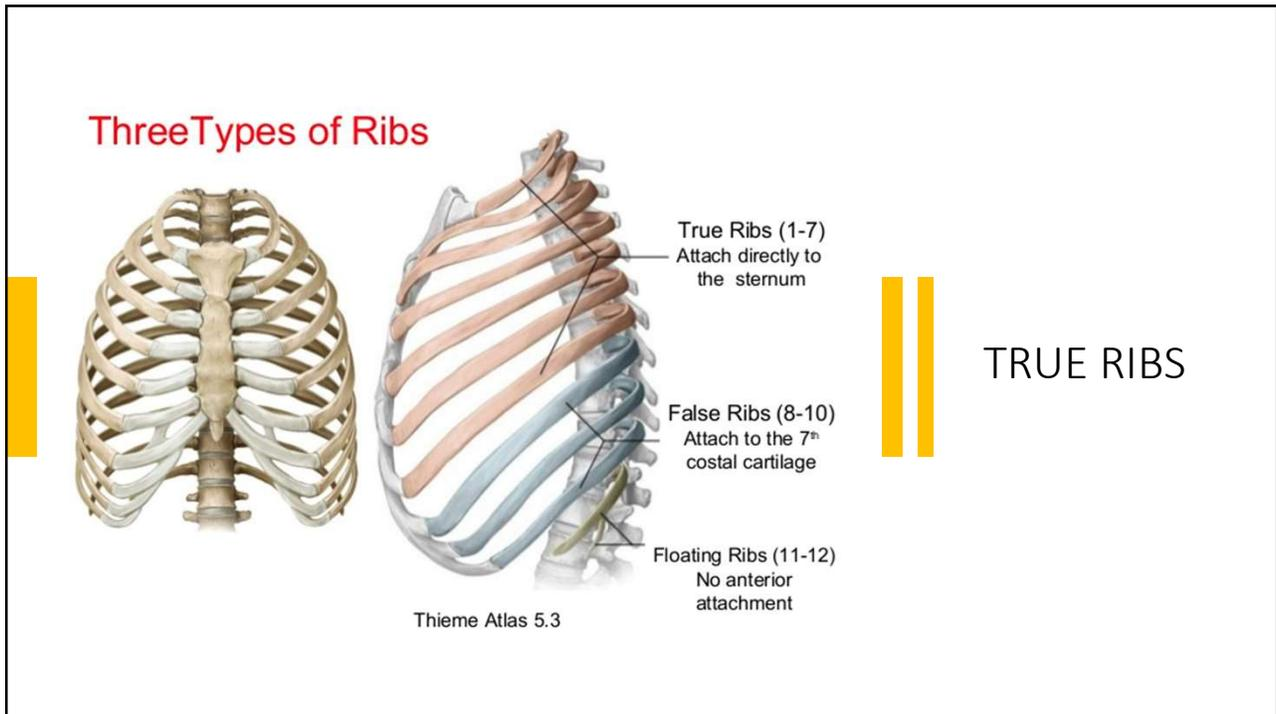

62



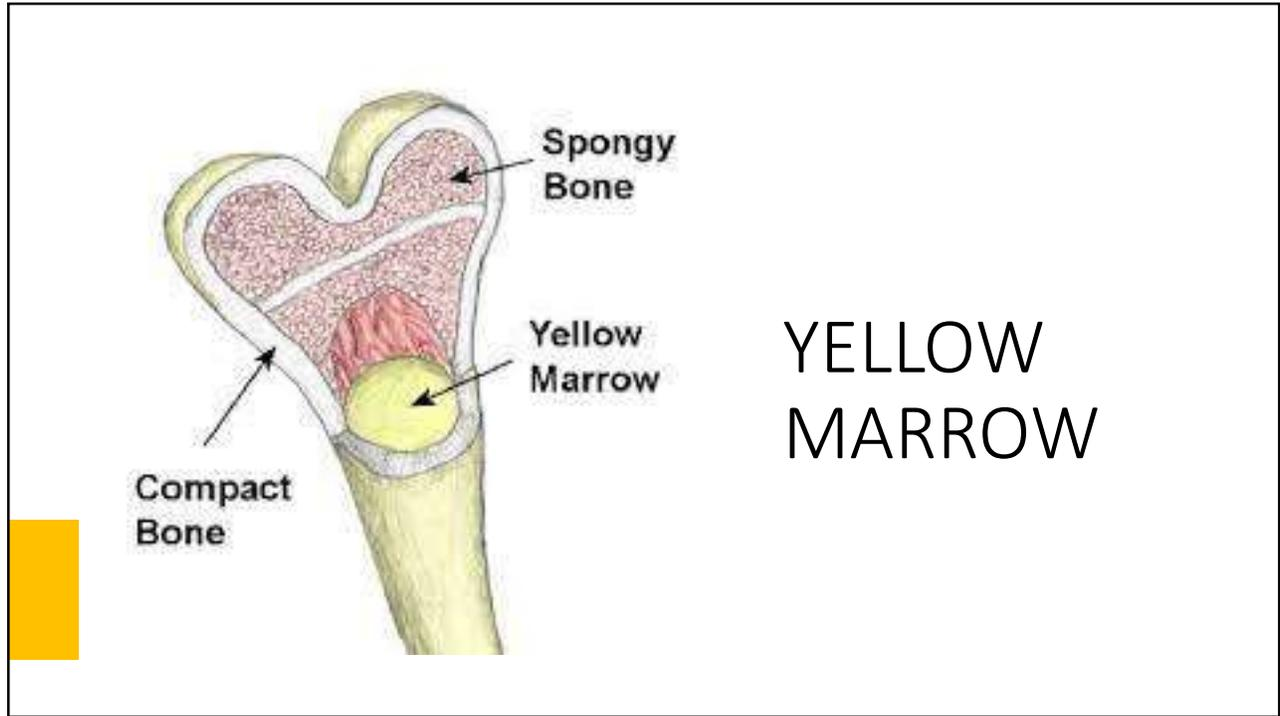

YELLOW MARROW