MI 238: Knee and Femur Radiography 2022

Merrill's Volume I
Chapter 7

Reading Hospital School of Health Sciences Medical Imaging Program

1



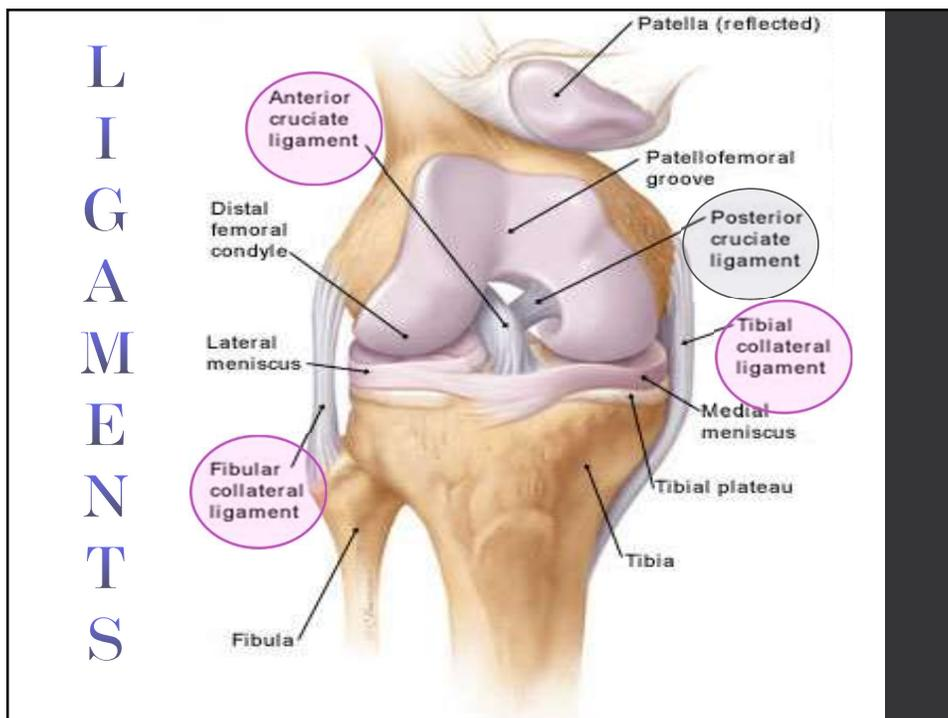

2



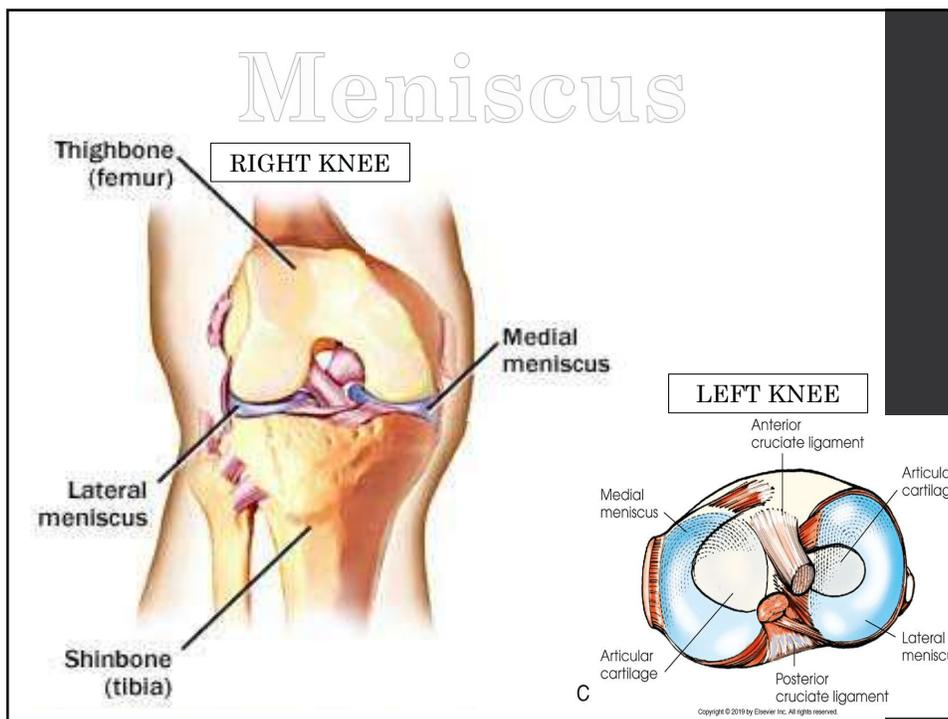

3



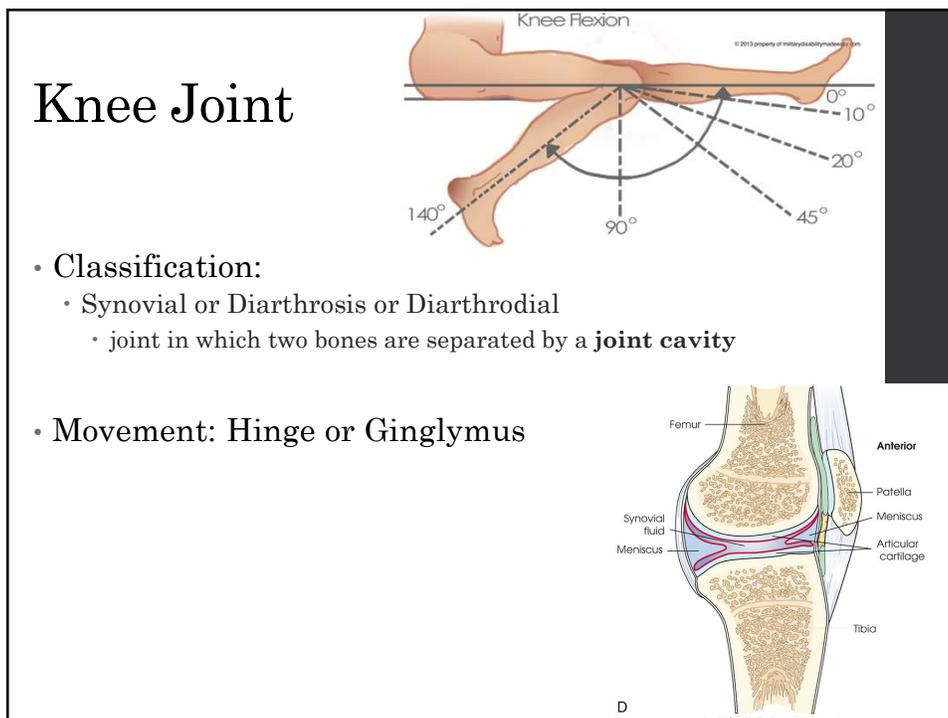

4



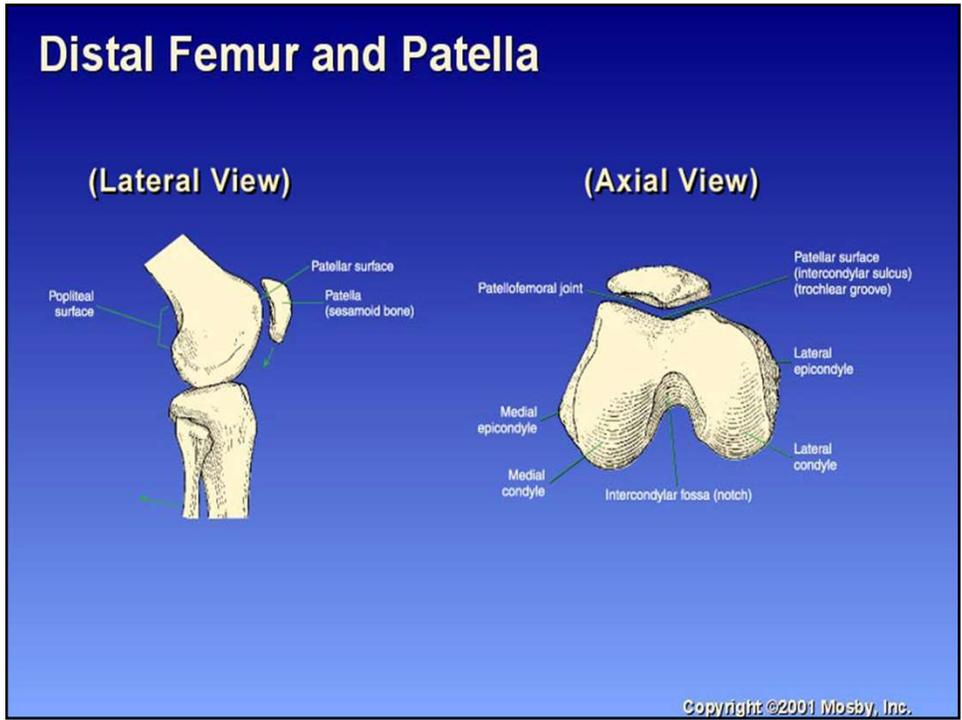

5



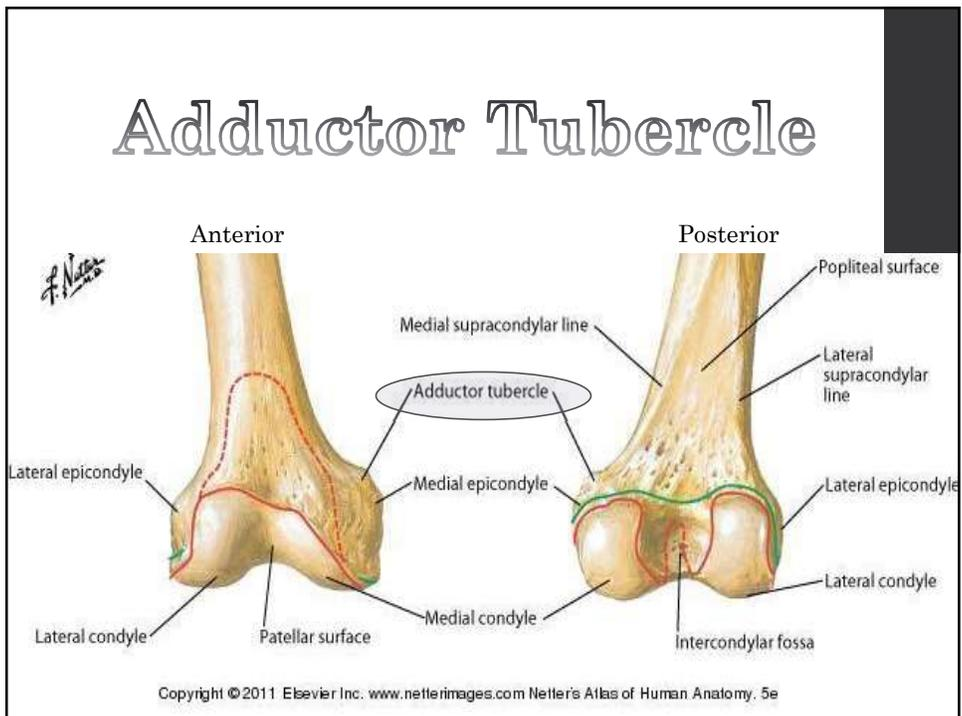

6



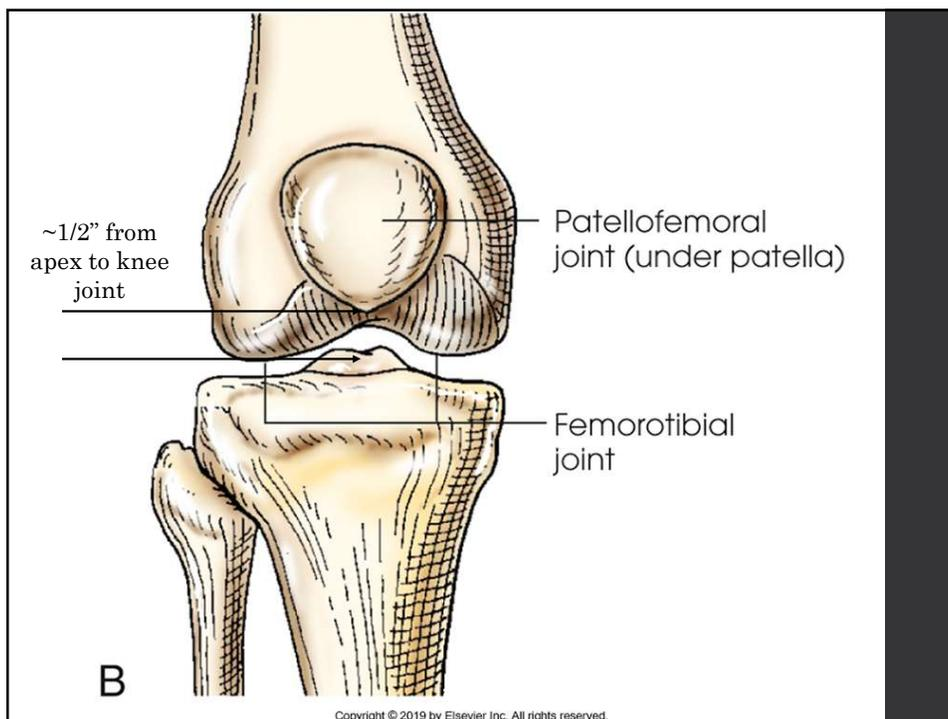

7



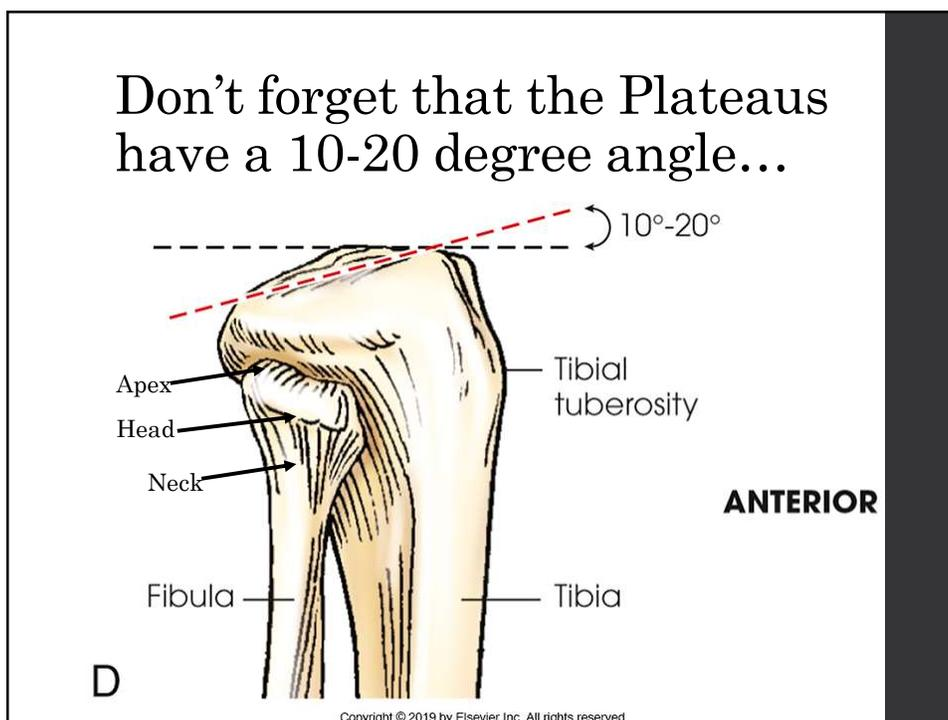

8



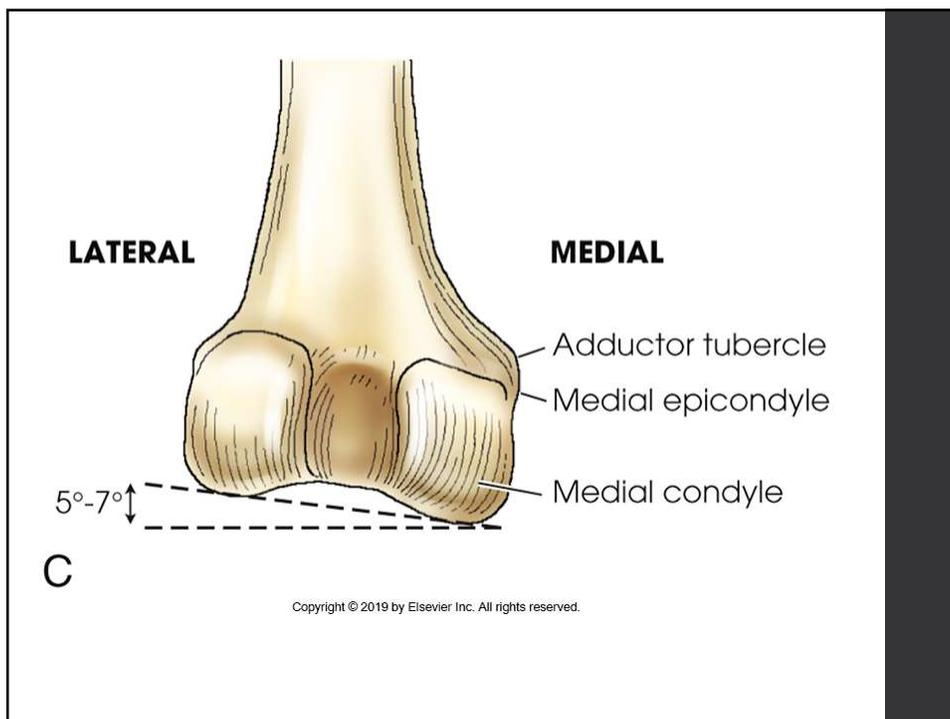

9



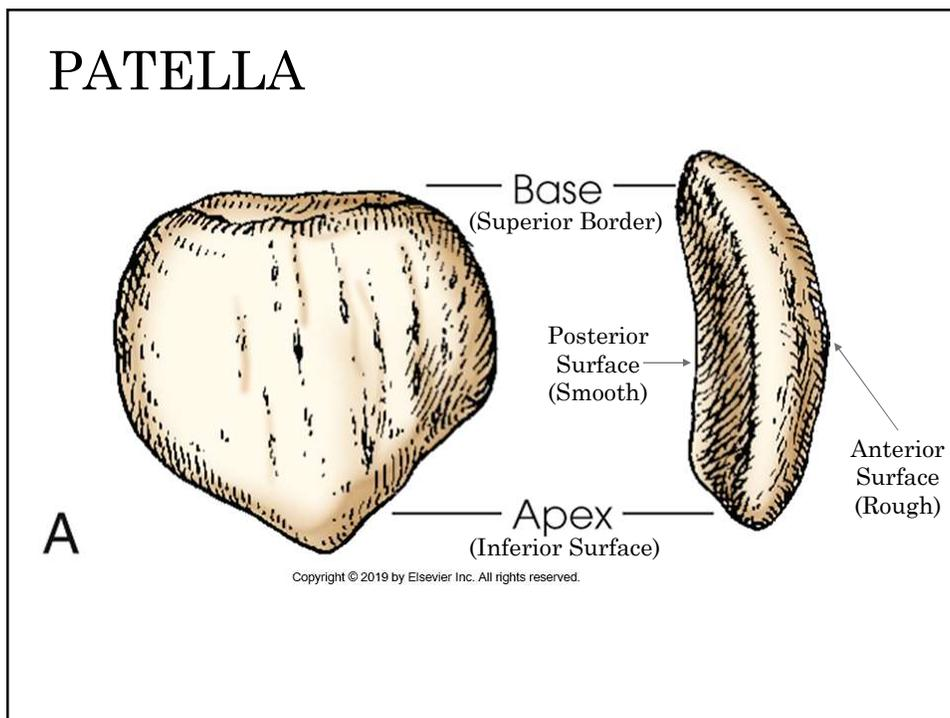

10

Femur/Hip Joint

- Classification:
 - Synovial or Diarthrosis or Diarthrodial
 - joint in which two bones are separated by a **joint cavity**
- Movement: Ball and Socket or Spheroidal

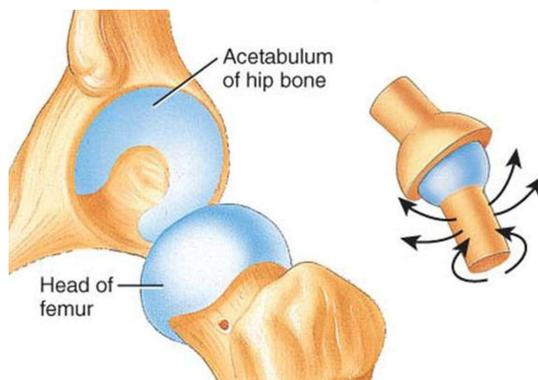

11

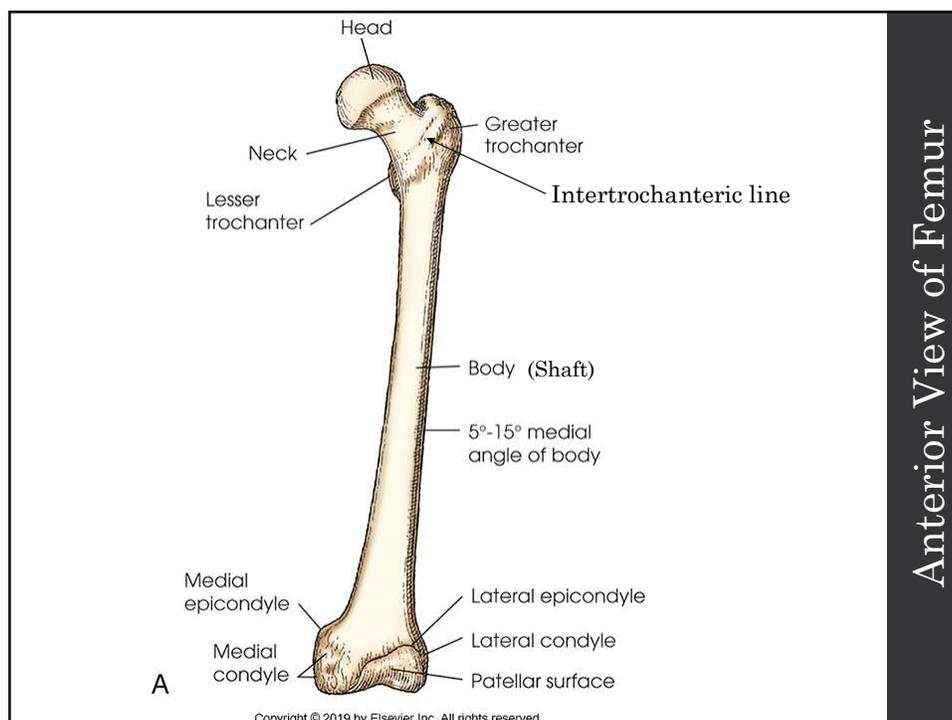

Anterior View of Femur

12



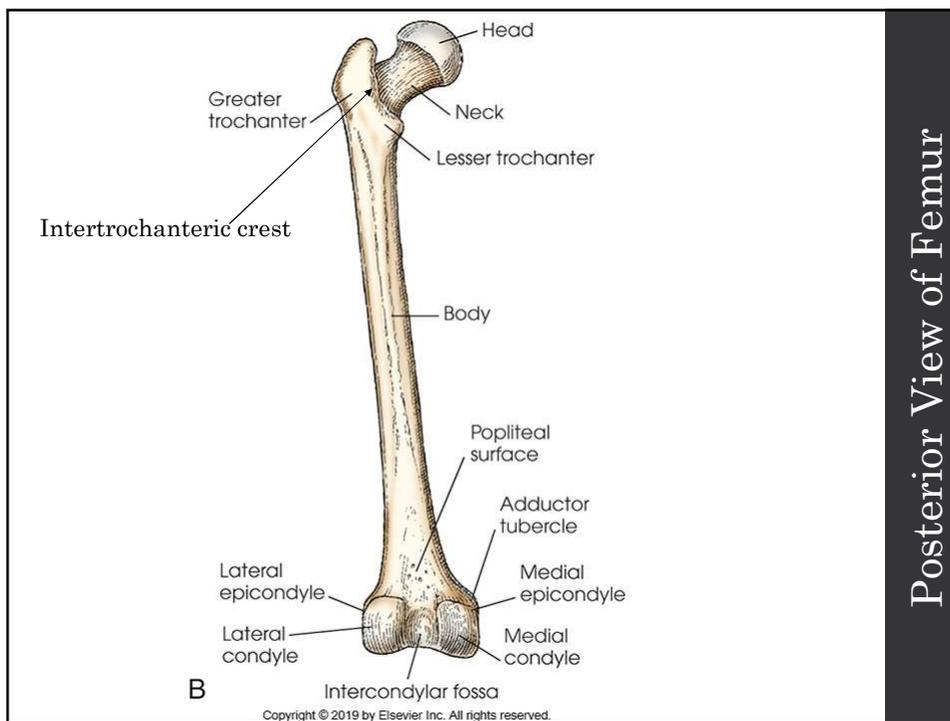

13



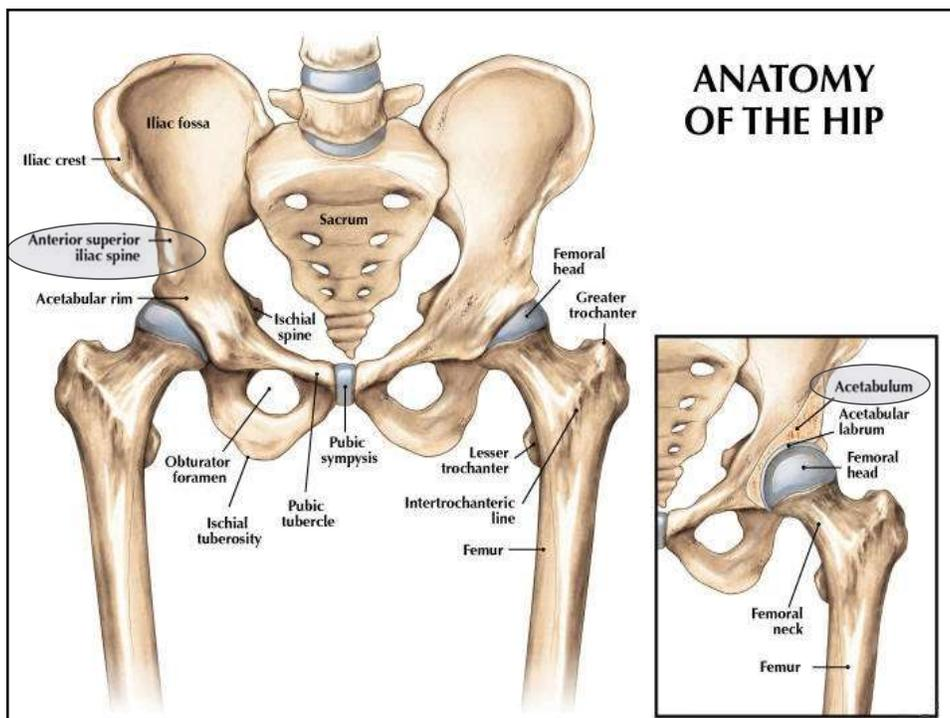

14



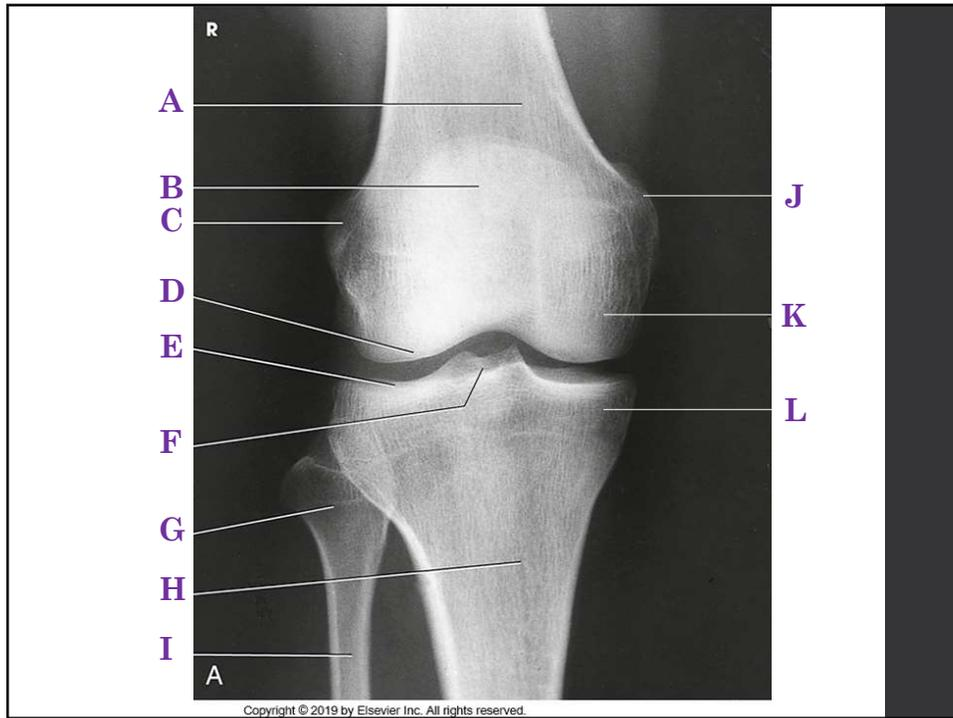

15



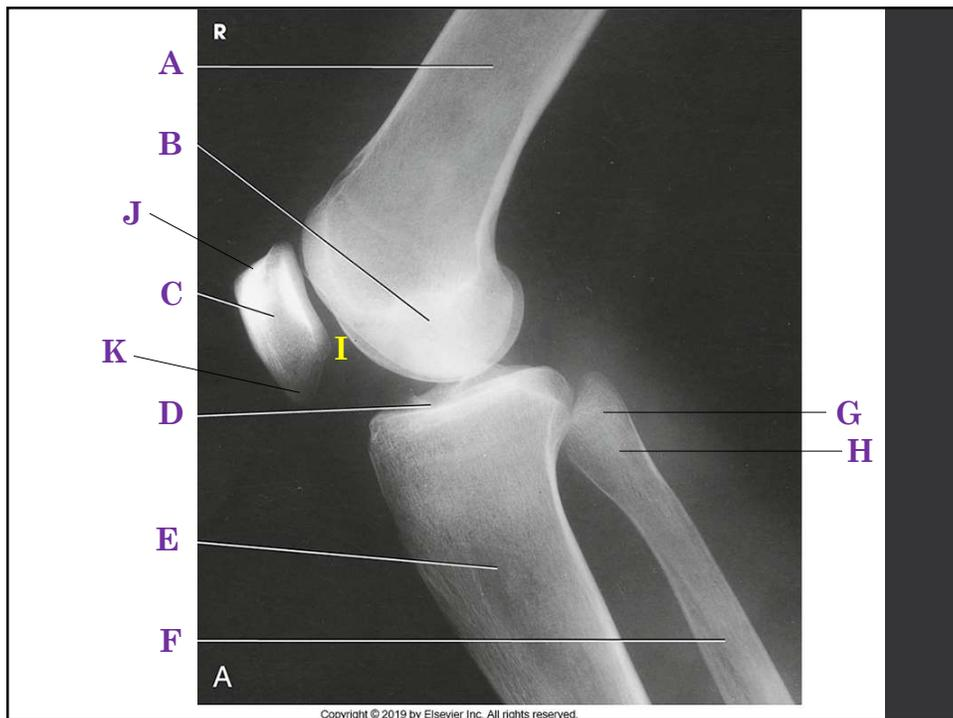

16



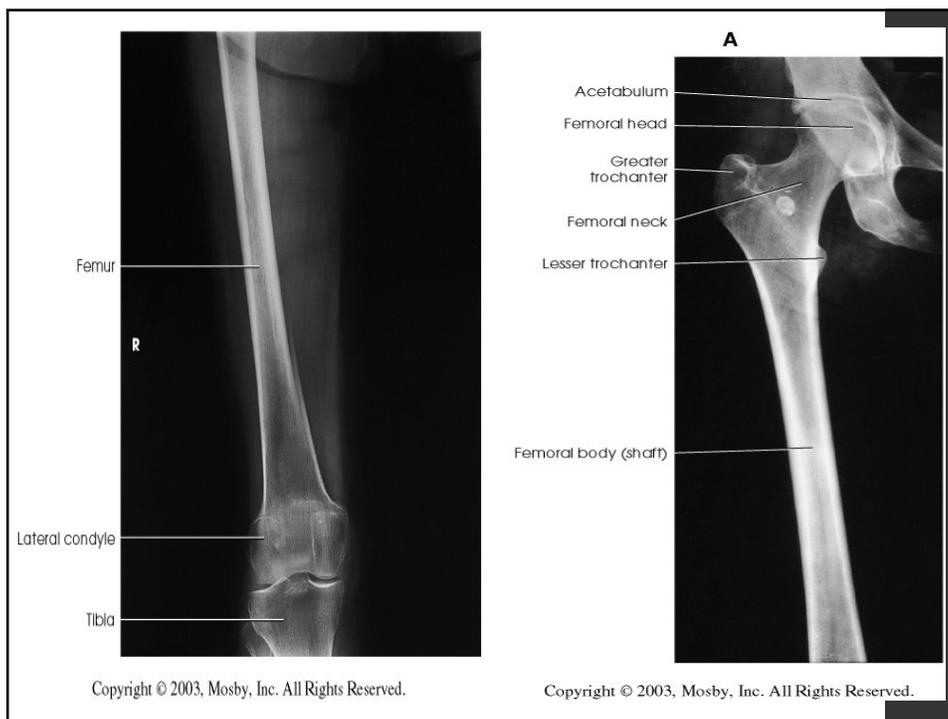

17



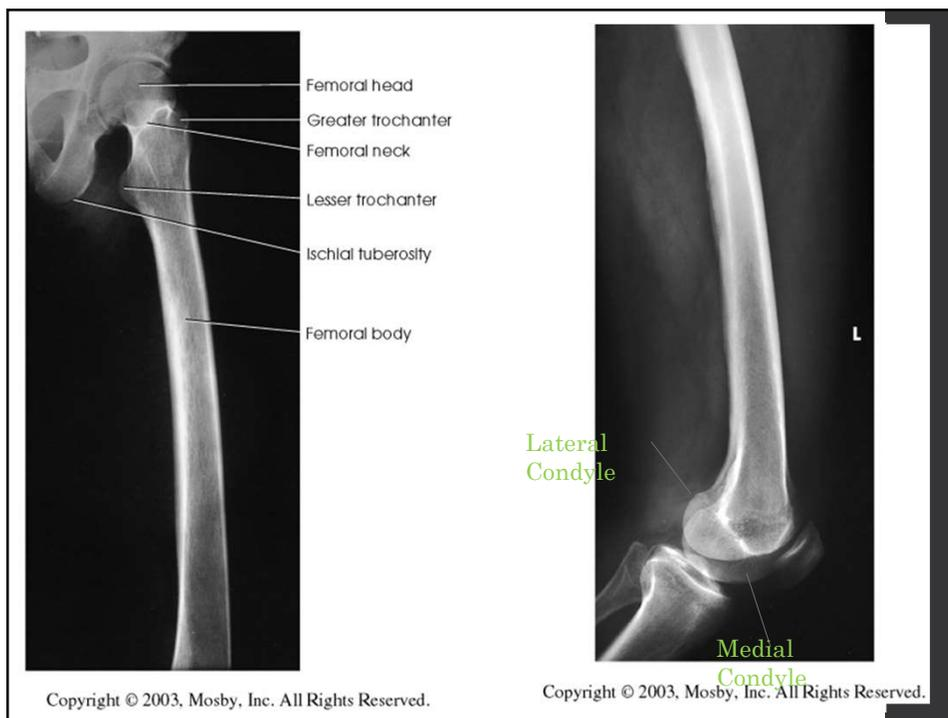

18