MI 133: Clinical Seminar II

Finger & Thumb Anatomy
Fall 2021

1



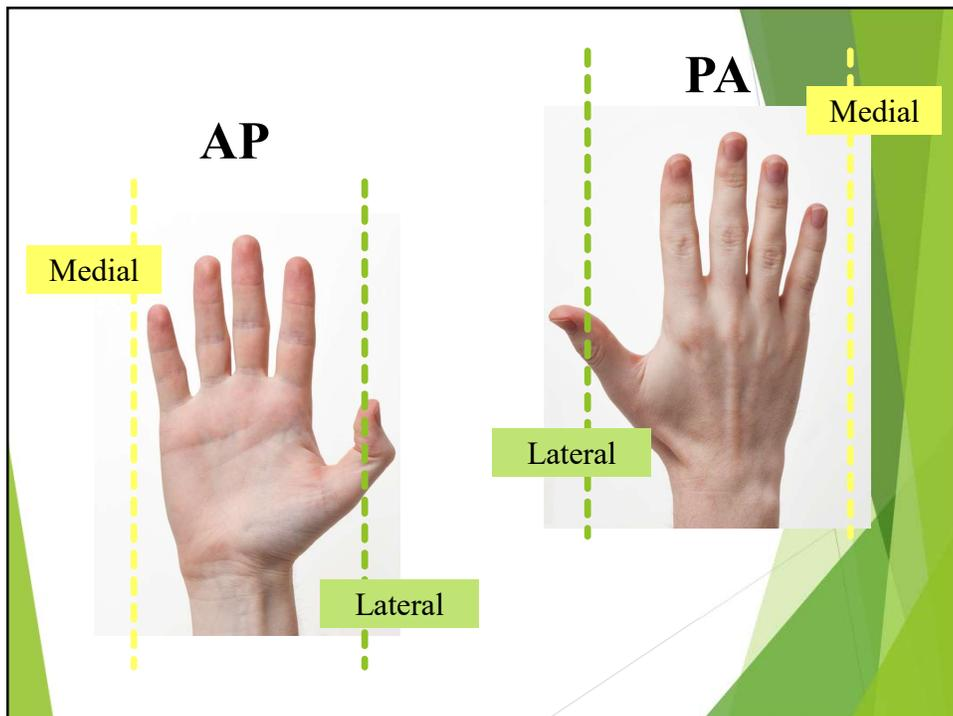

2

Bony Anatomy – Finger

Bone type: Long bone



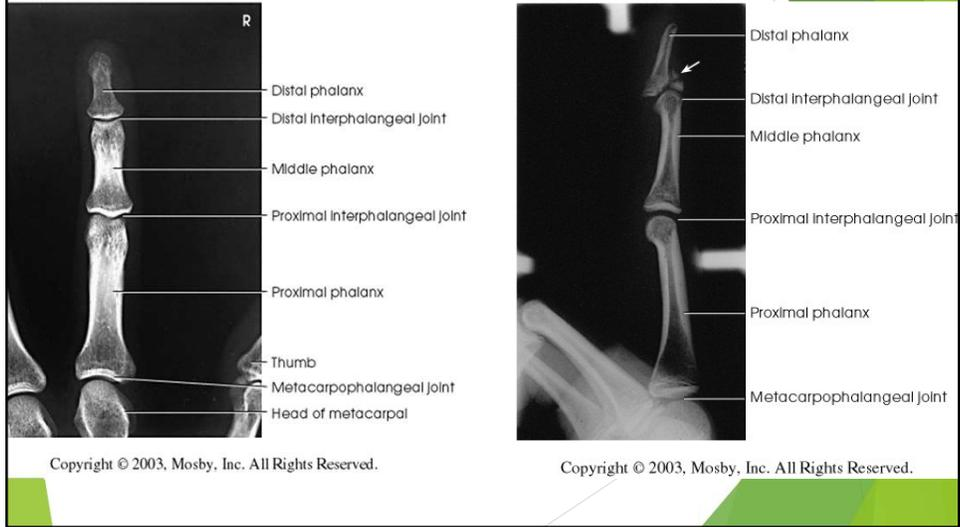

3



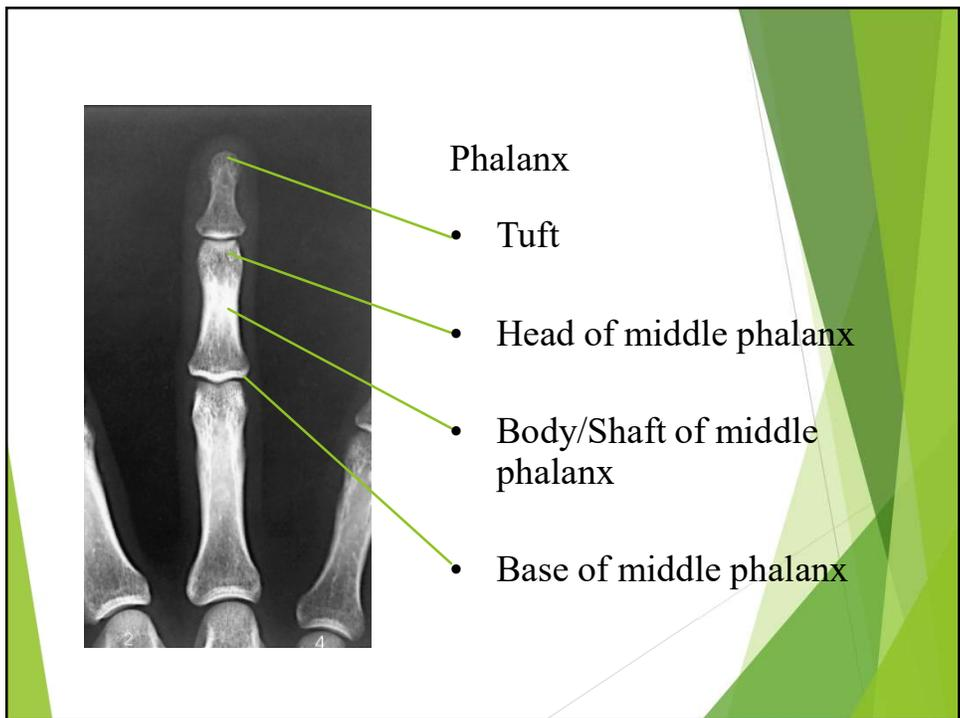

4

1st digit -

- No middle phalanx
- IP joint only (No DIP or PIP)



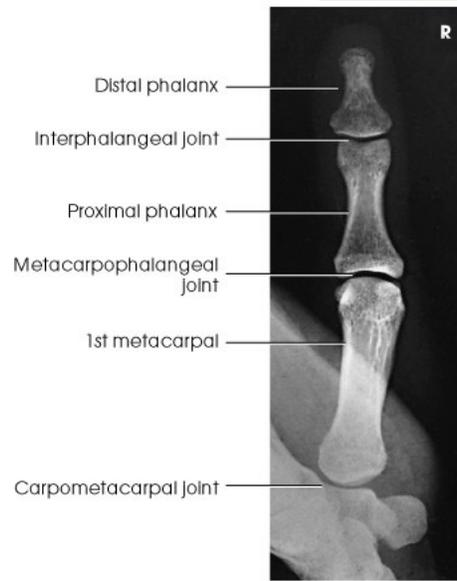

Copyright © 2003, Mosby, Inc. All Rights Reserved.

5

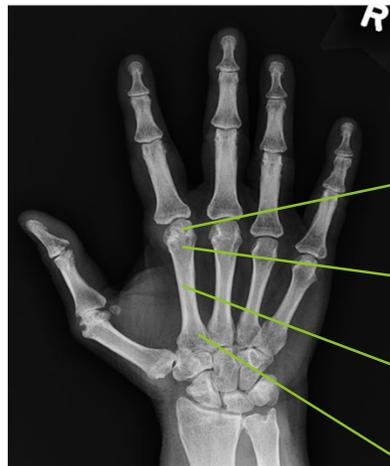

Metacarpal

- Head of metacarpal
- Neck of metacarpal
- Body/Shaft of metacarpal
- Base of metacarpal

6

Articulations



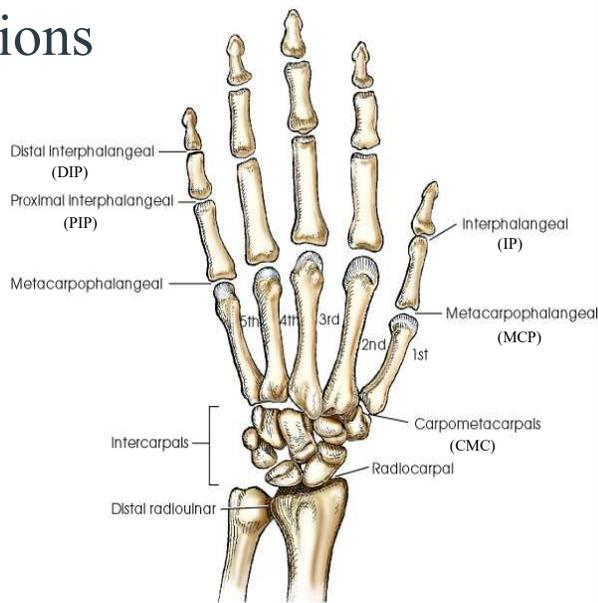

Copyright © 2003, Mosby, Inc. All Rights Reserved.

7

Joints of the Finger & Thumb

Joint	Tissue	Type	Movement
Interphalangeal (IP)	Synovial	Hinge	Freely Movable
Metacarpophalangeal (MCP)	Synovial	Ellipsoidal	Freely Movable

8

Movements

