

CHAPTER 10



BLOOD FLOW THROUGH THE HEART

**SUPERIOR & INFERIOR VENA CAVA → RIGHT ATRIUM →
TRICUSPID VALVE → RIGHT VENTRICLE → PULMONARY VALVE
→ RIGHT & LEFT PULMONARY ARTERIES → LUNGS
→ PULMONARY VEINS → LEFT ATRIUM → MITRAL (BICUSPID)
VALVE → LEFT VENTRICLE → AORTIC VALVE → AORTA → ALL
BODY PARTS**

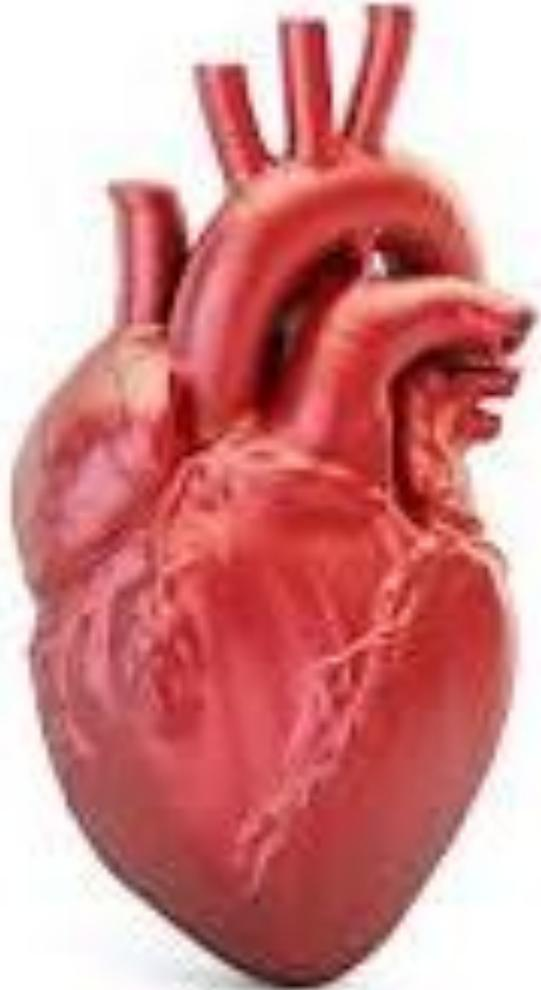

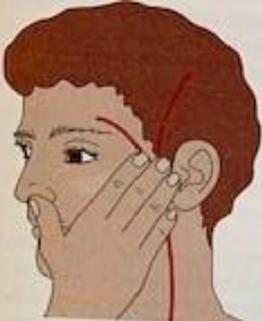

(A) Temporal



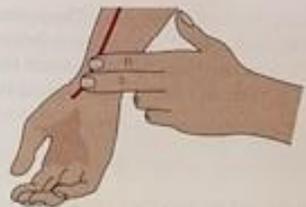

(D) Radial



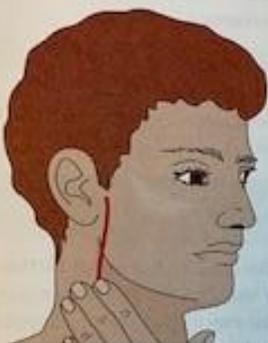

(B) Carotid



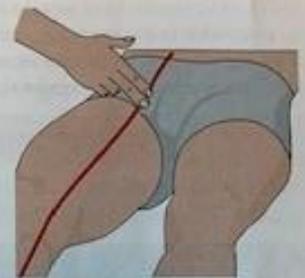

(E) Femoral



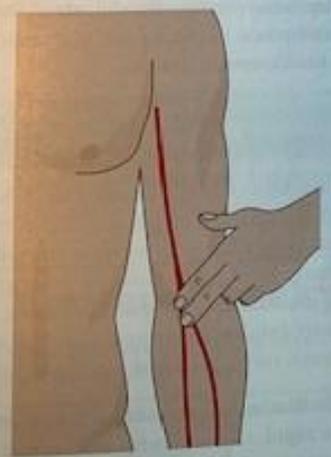

(C) Brachial



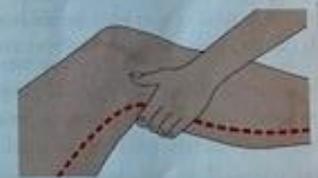

(F) Popliteal



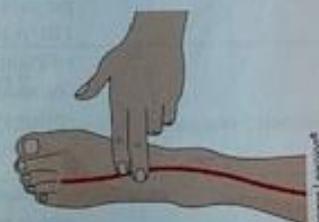

(G) Dorsalis pedis

© Cengage Learning®

Figure 10-18 Pulse points of the body

ANALGESIC

shutterstock.com - 396863362

ANSTOMOSIS



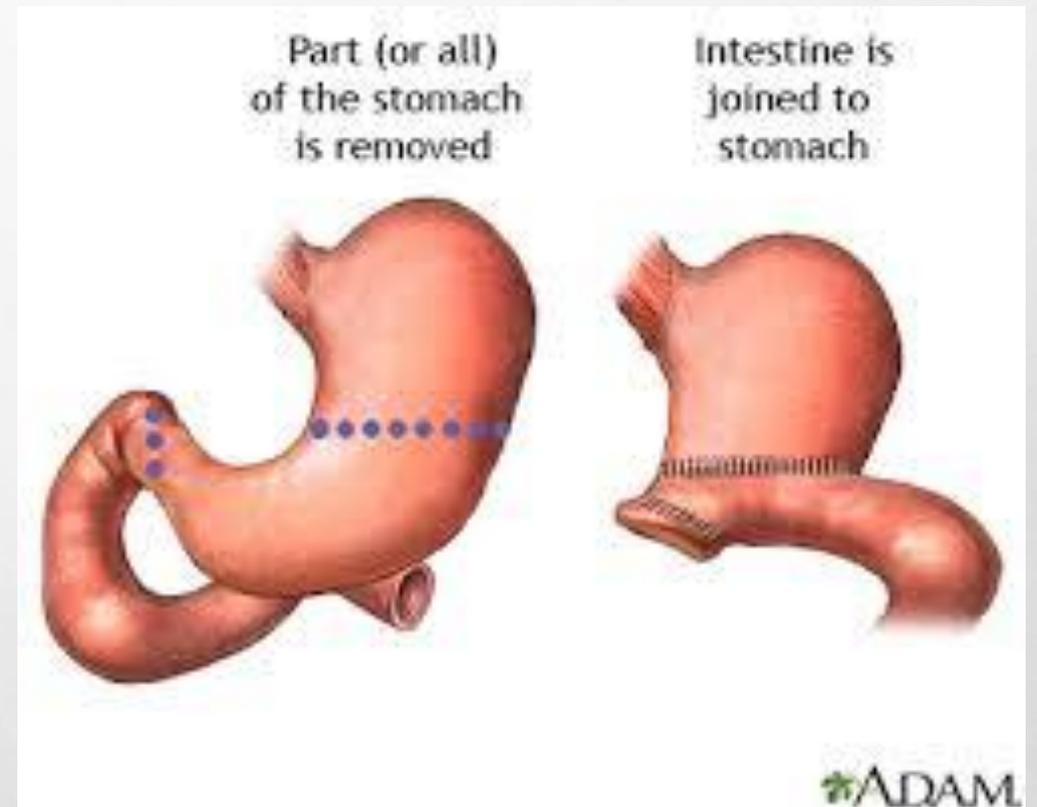

ANEURYSM

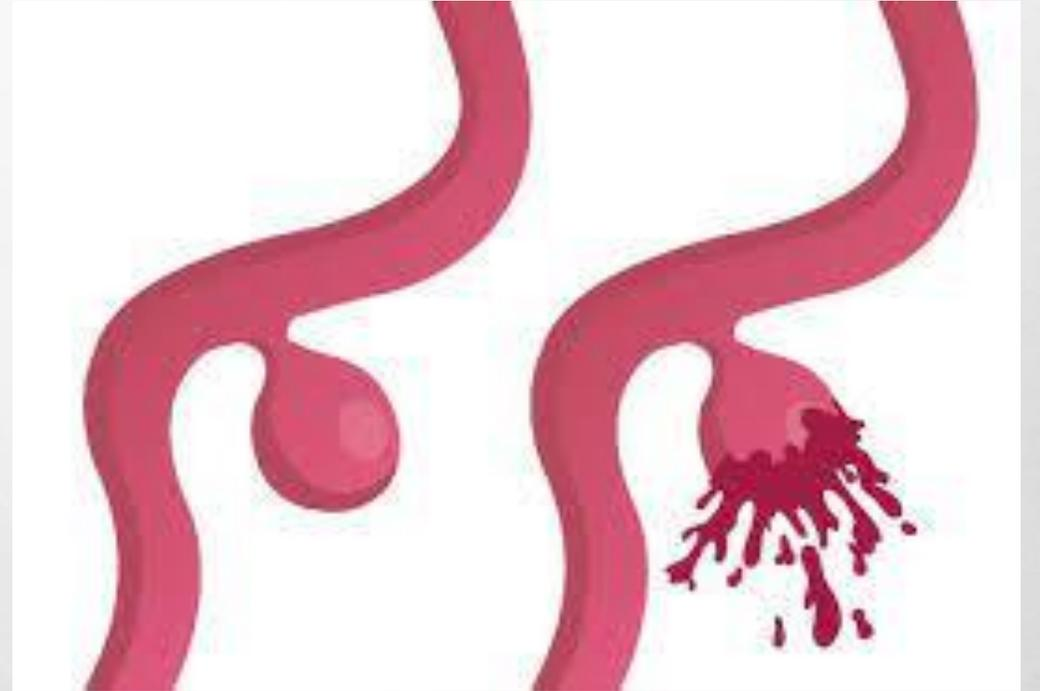

ANOMALY



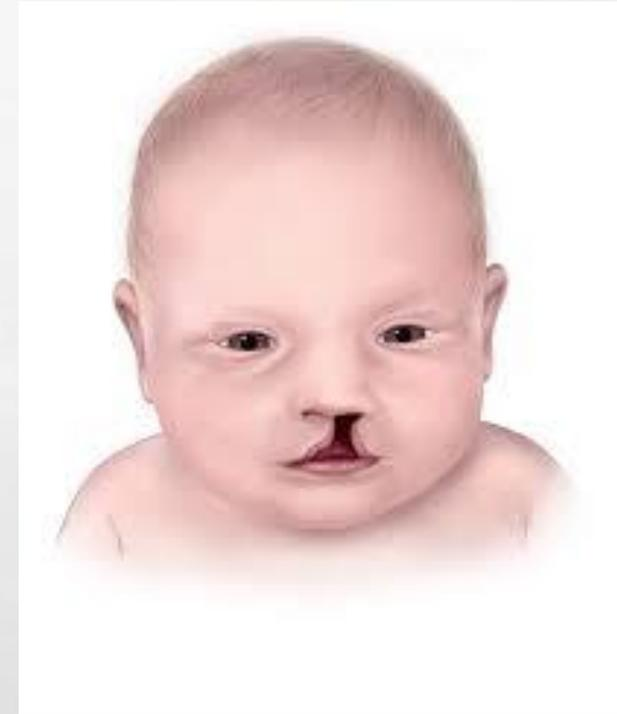

ASCITES





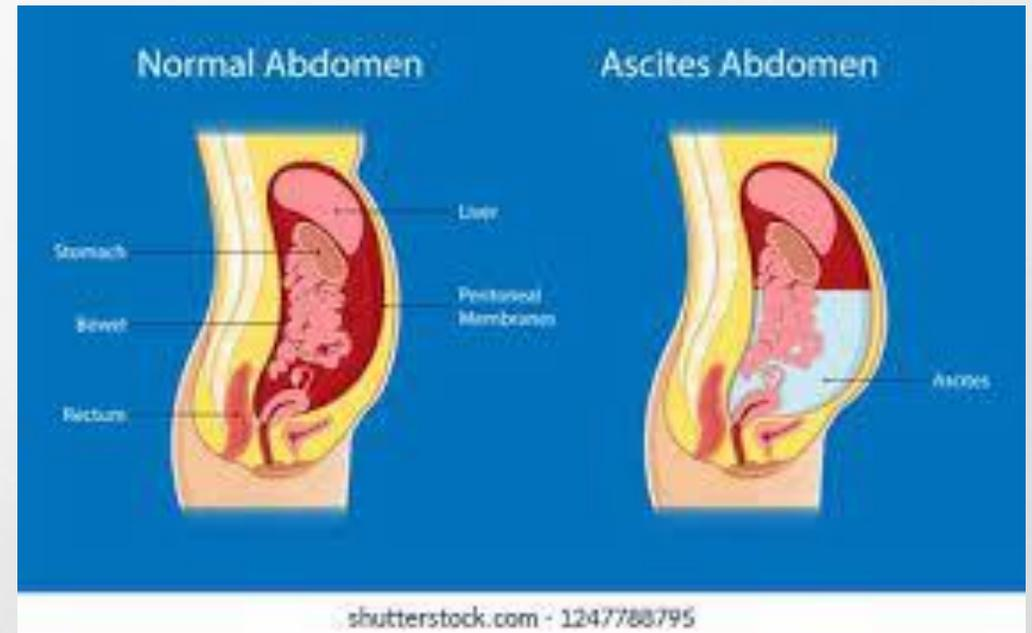

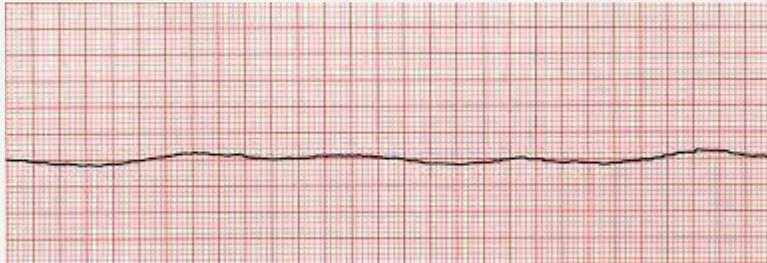

ASYSTOLE

BENIGN



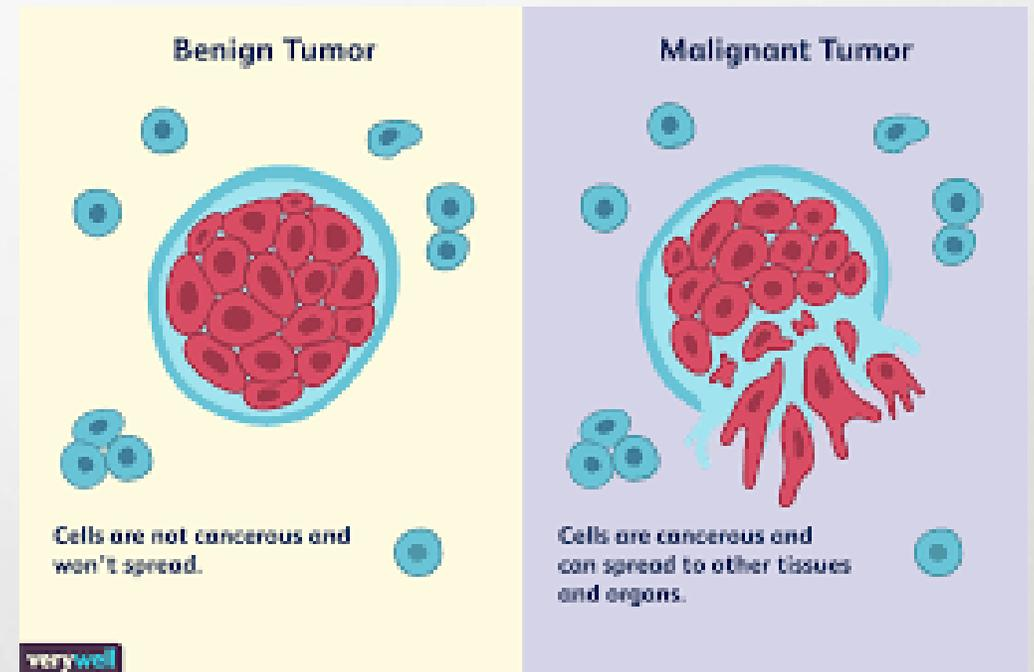

CARDIOLOGIST



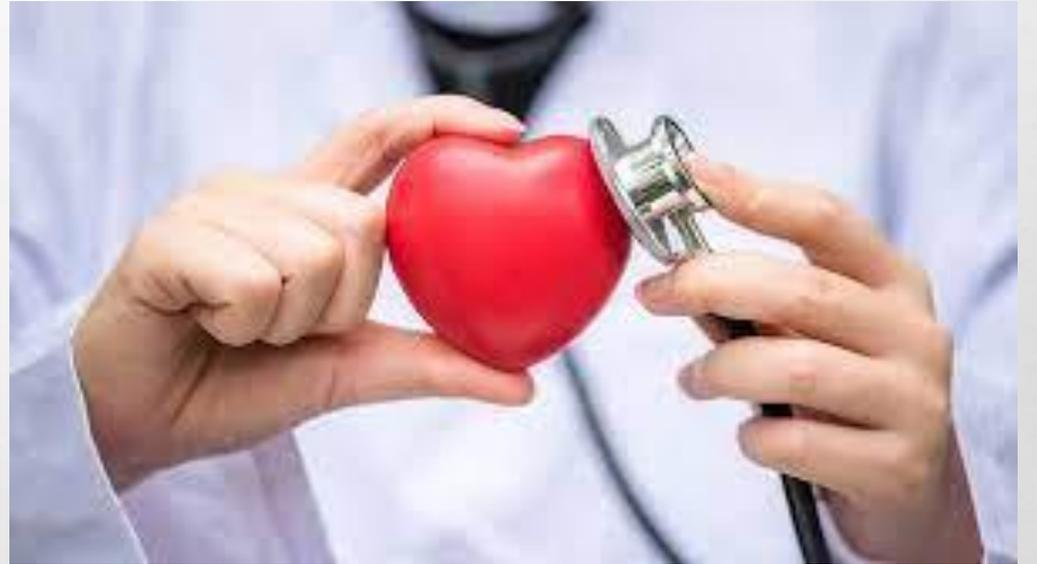

CARDITIS



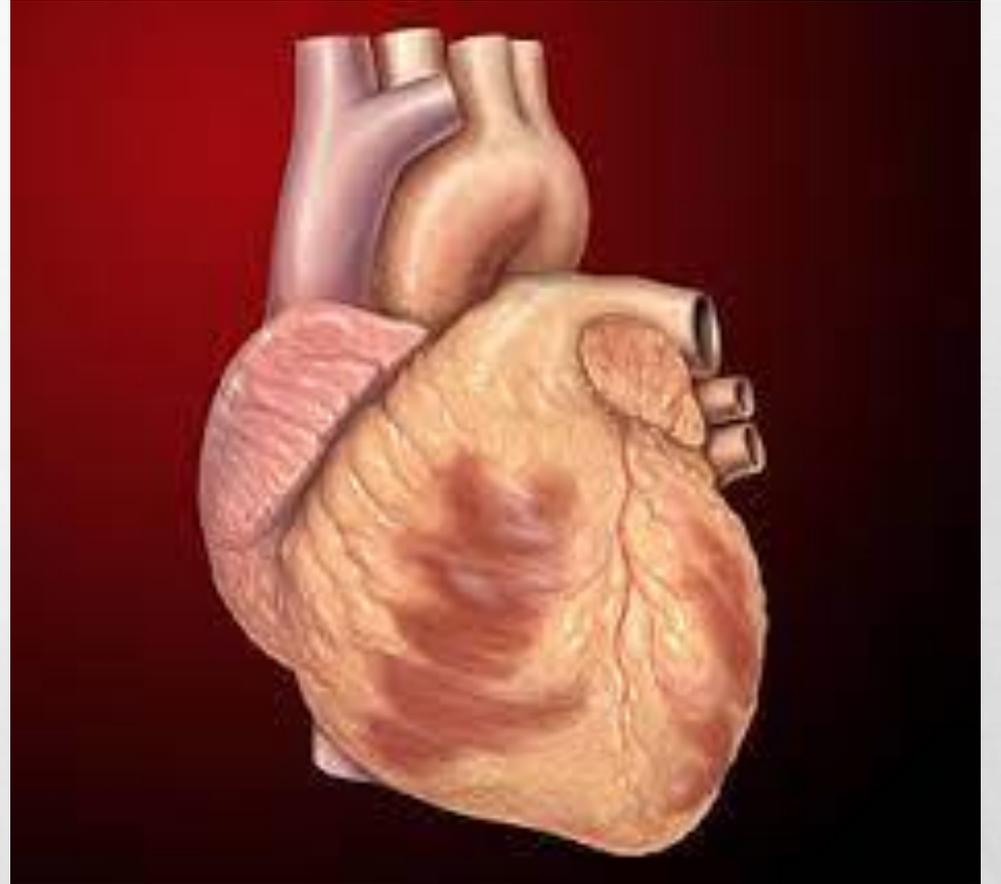

DIASTOLE



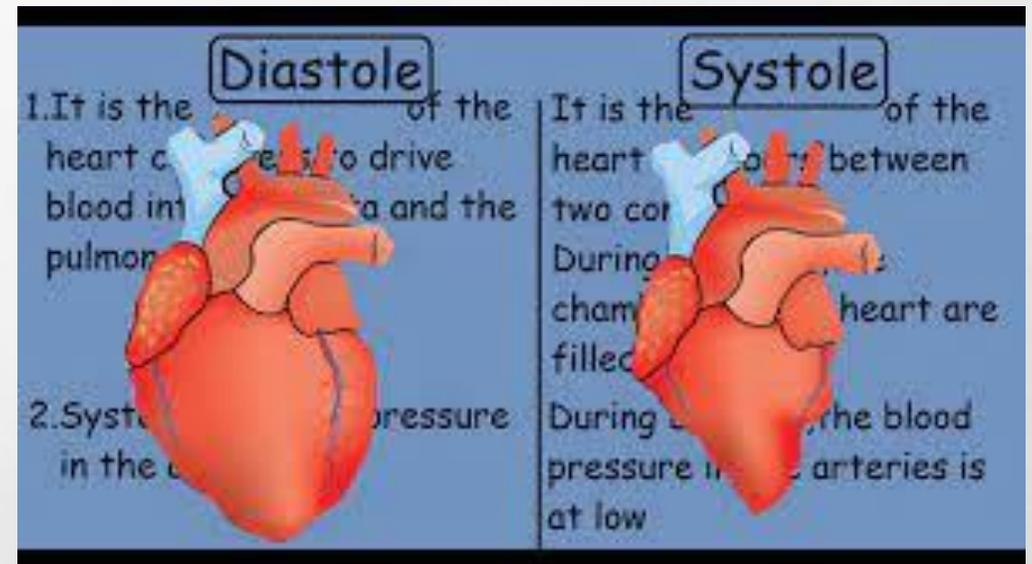

DYSRHYTHMIA



EDEMA



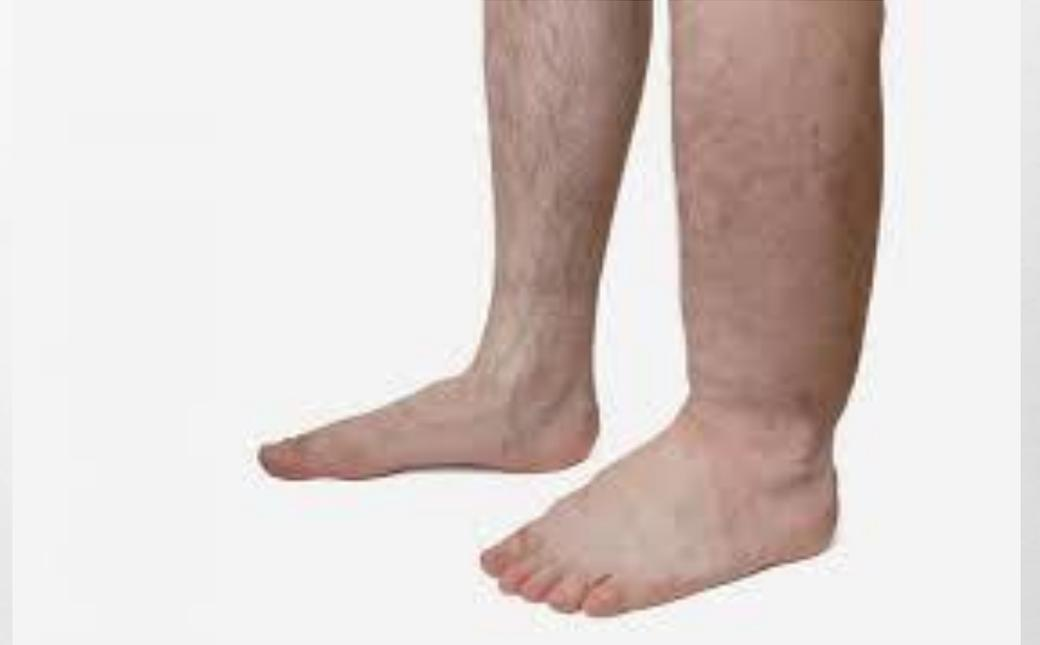

HEPATOMEGALY



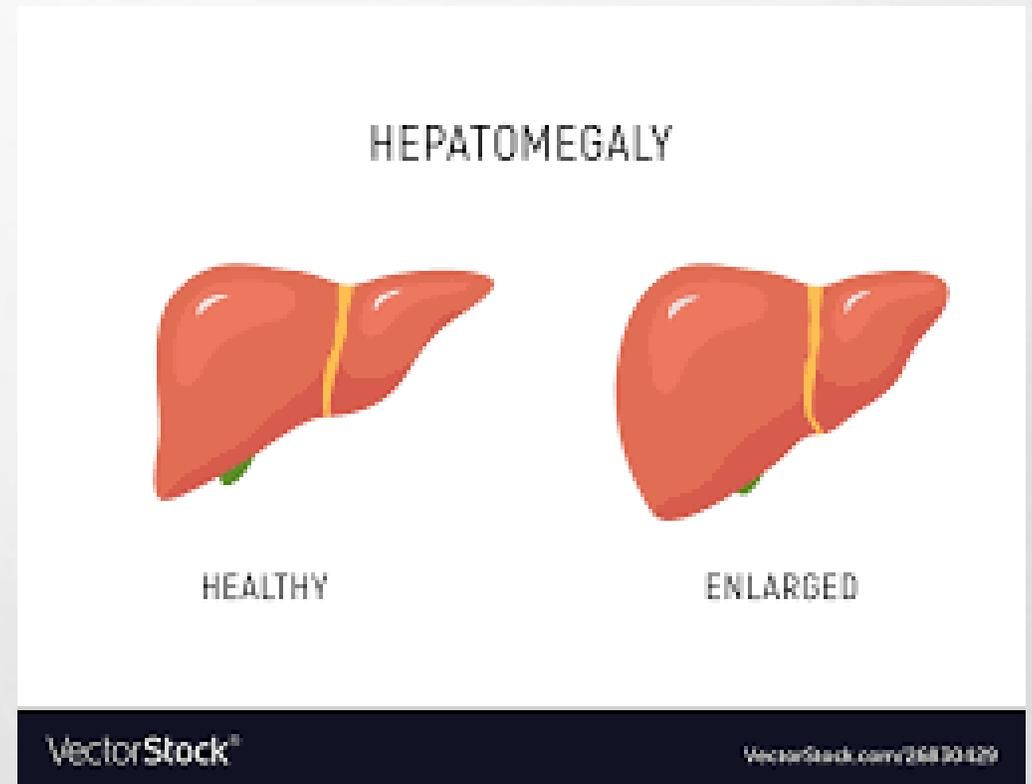

HYPERTENSION



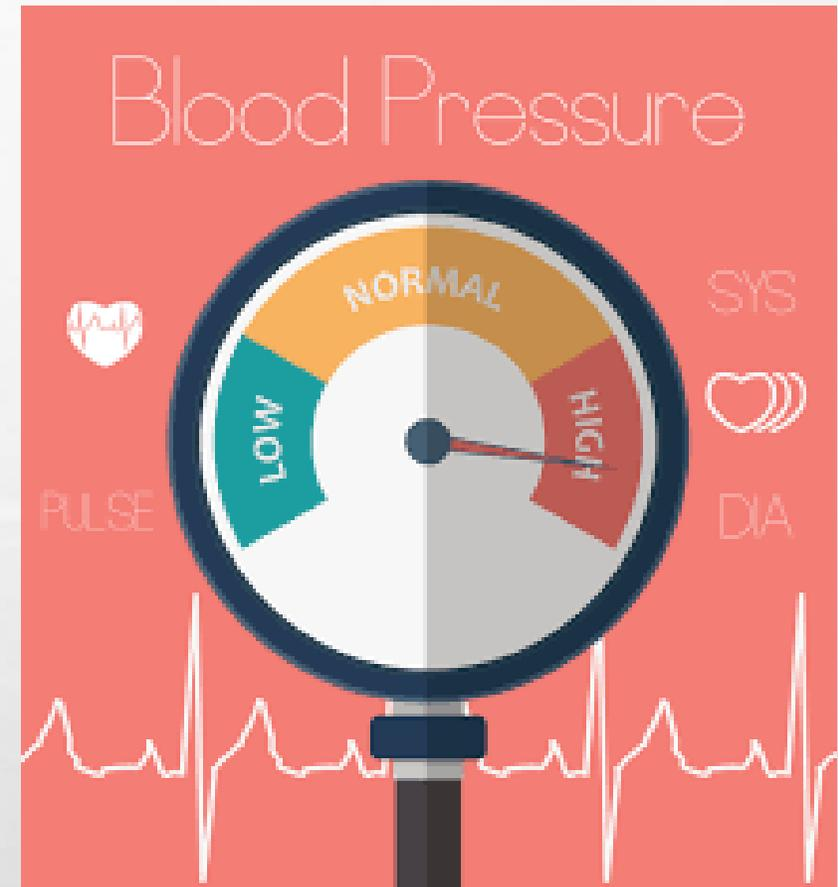

HYPOTENSION



HYPOTENSION

shutterstock.com · 1342348544

INFARCTION



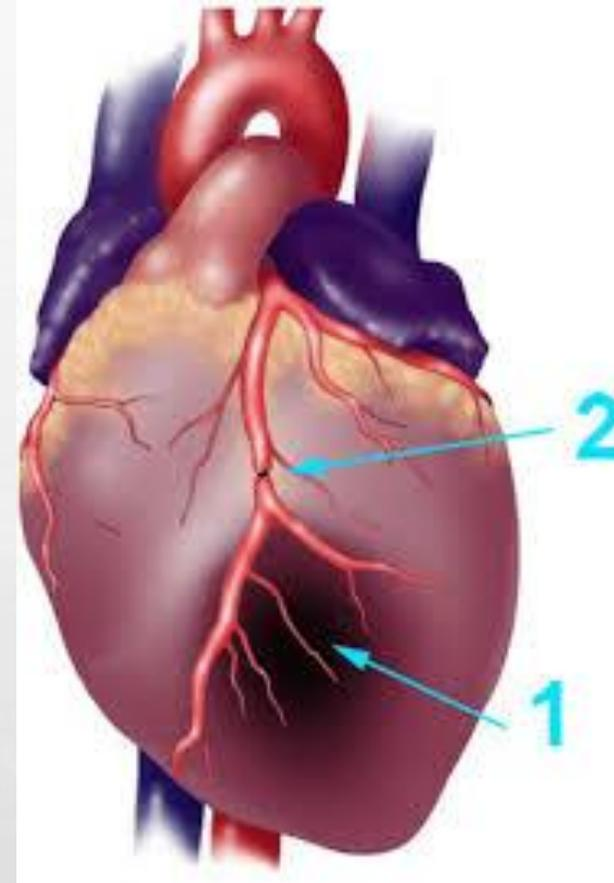

ISCHEMIA



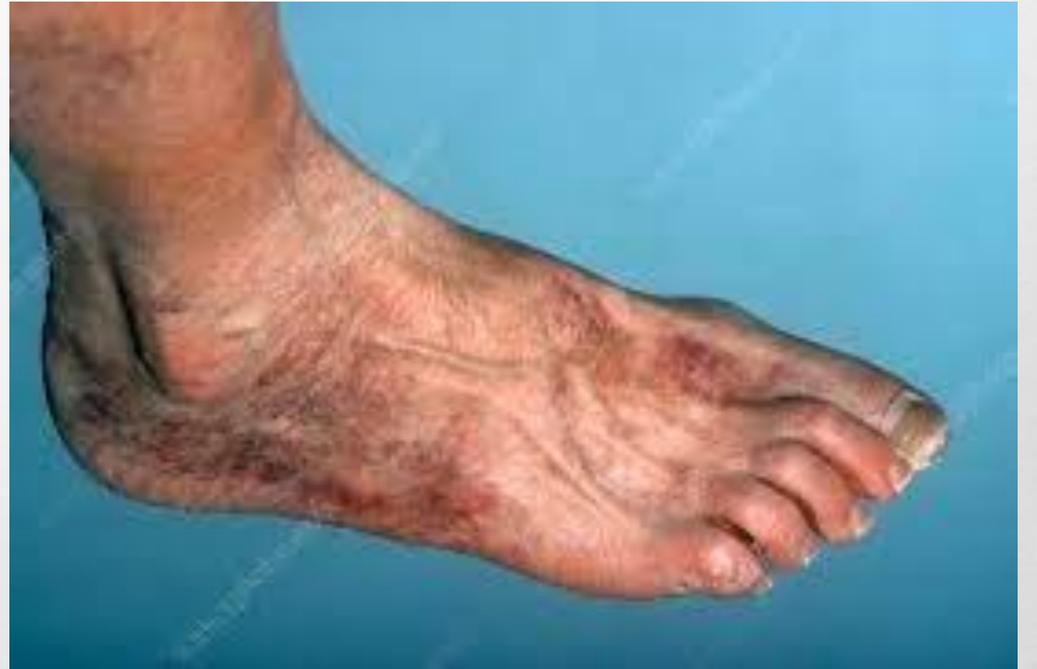

MURMUR



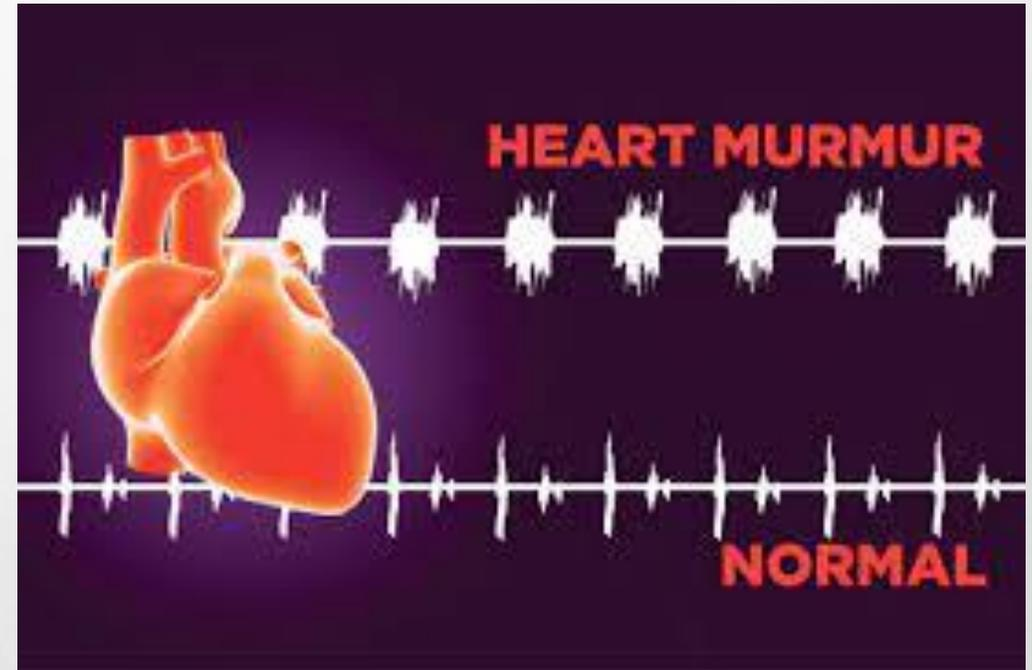

OCCLUSION



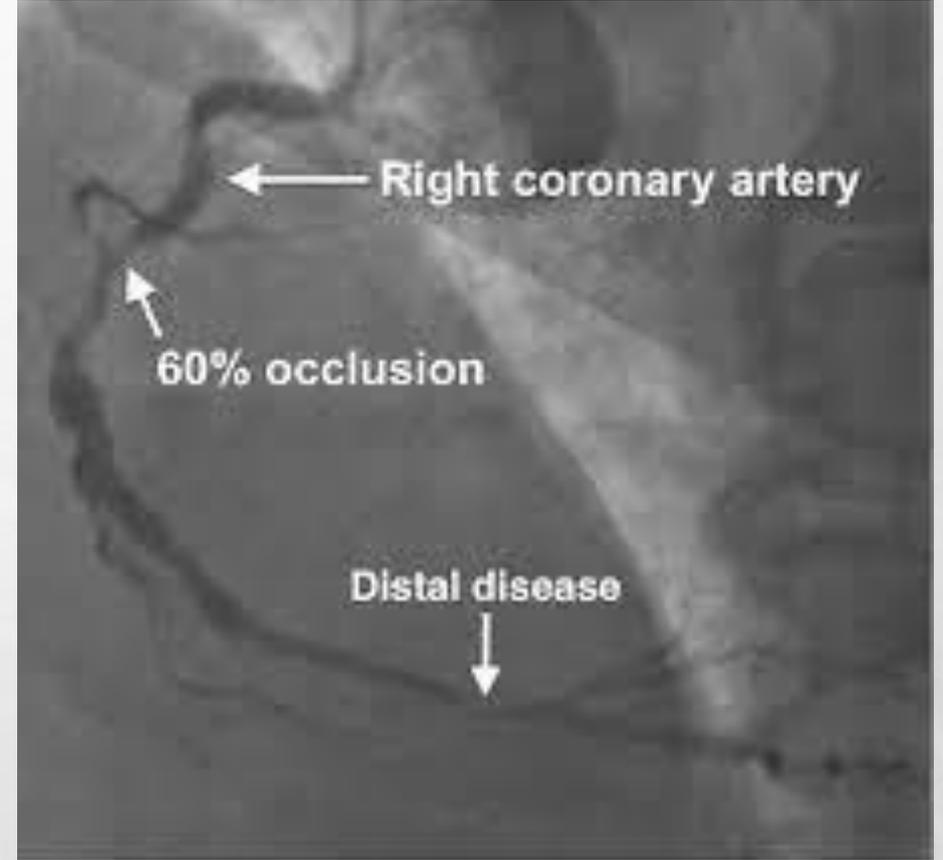

PACEMAKER



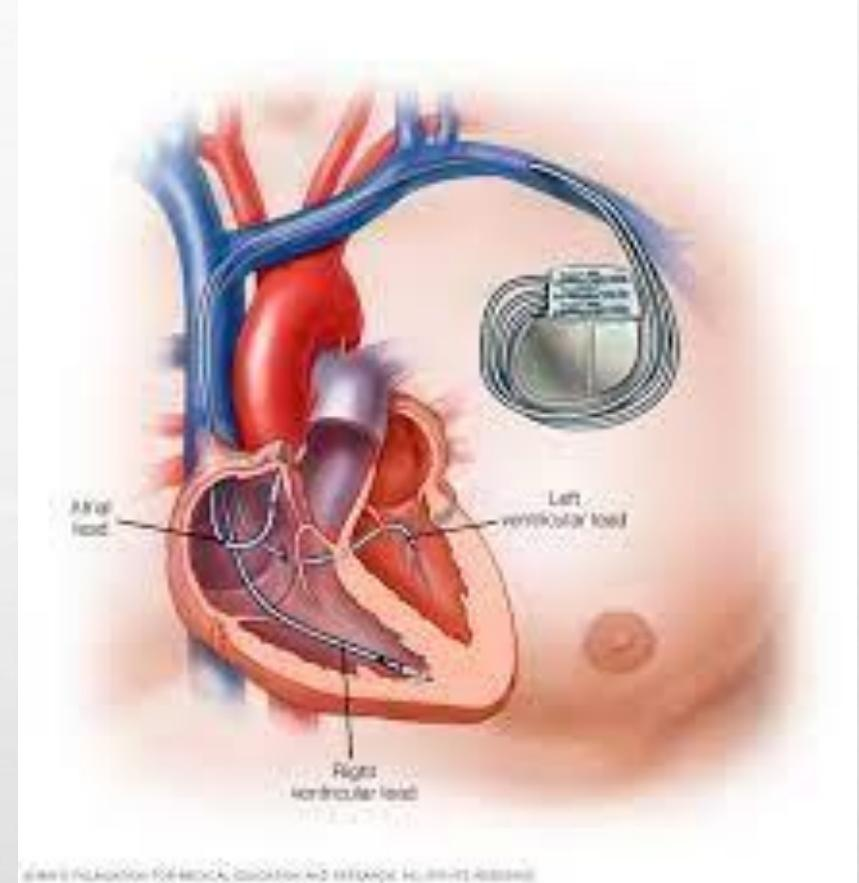

PALPABLE

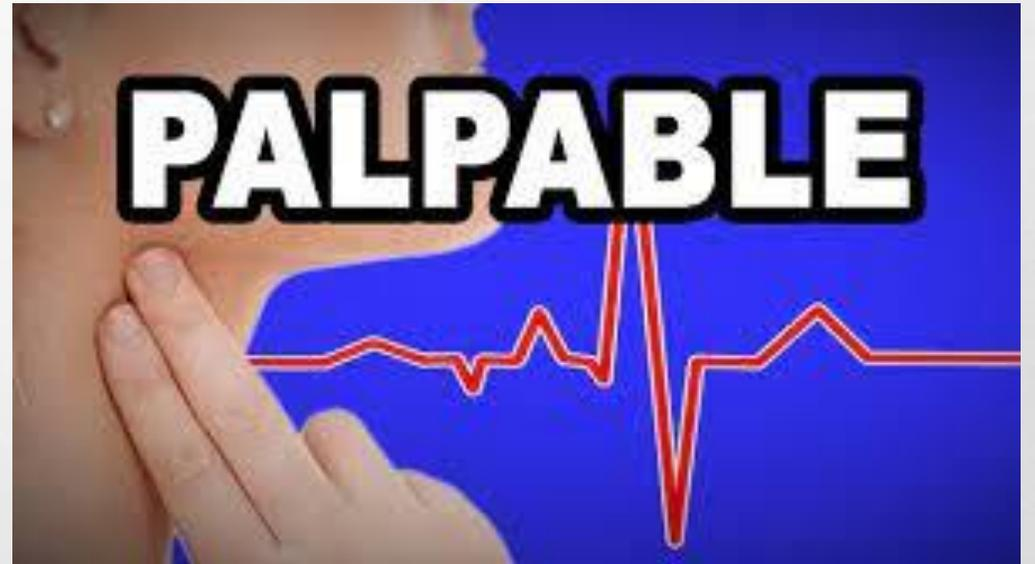

PETECHIAE



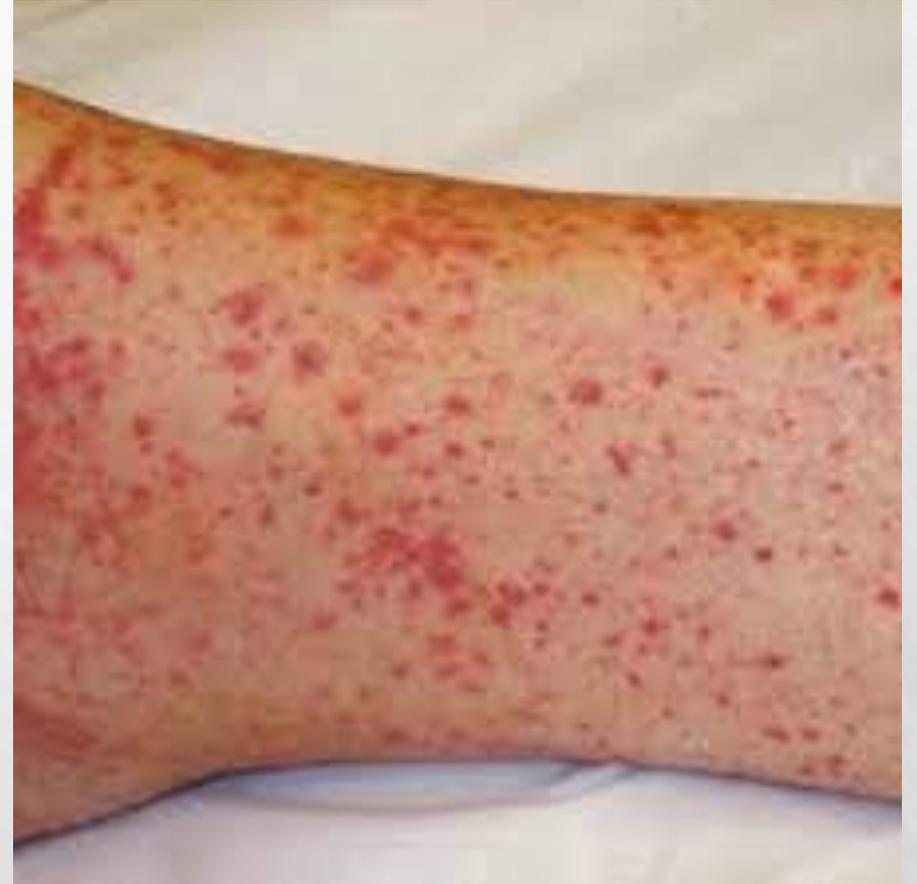

SYSTOLE





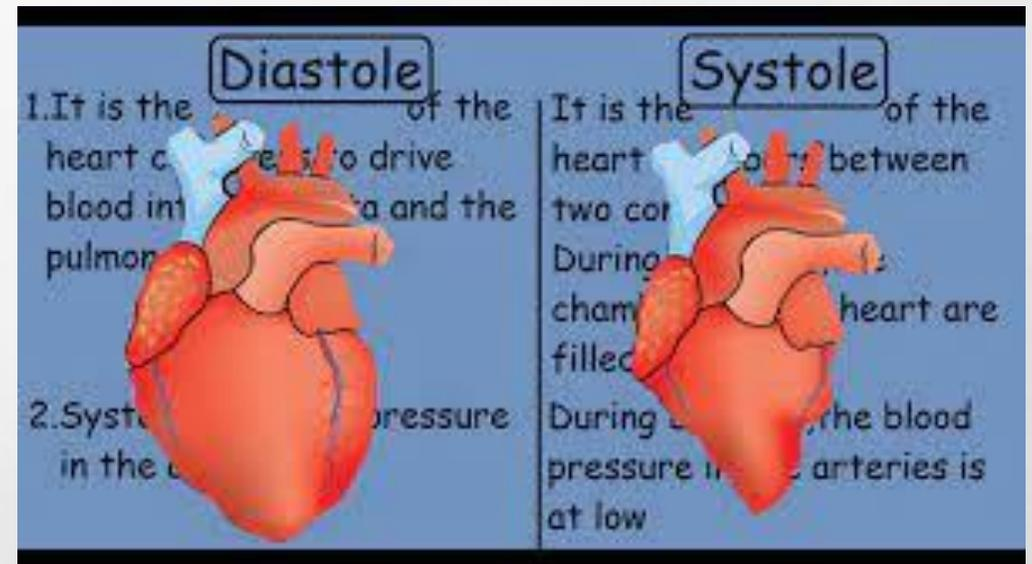

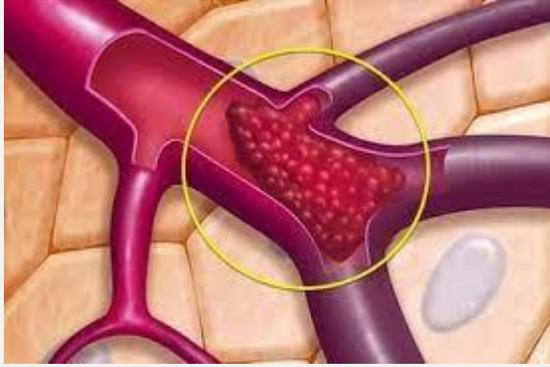

THROMBOSIS

VASOCONSTRICTION



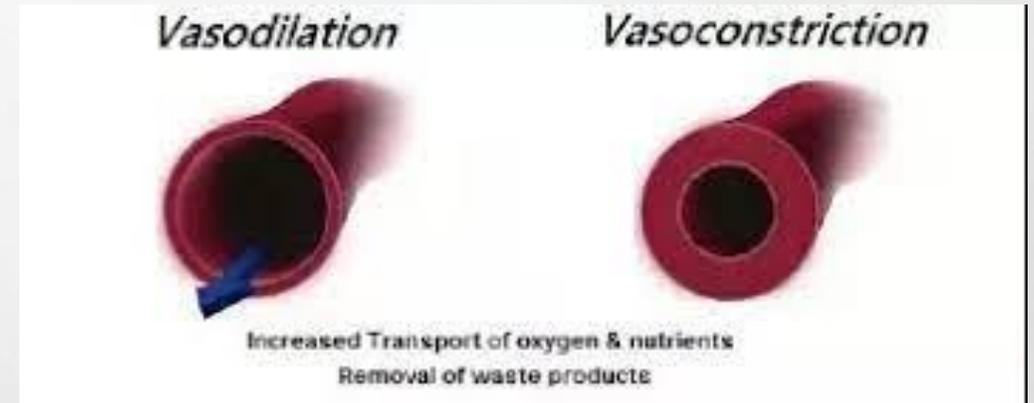

WORD ELEMENTS
KNOW ALL

BRADYCARDIA



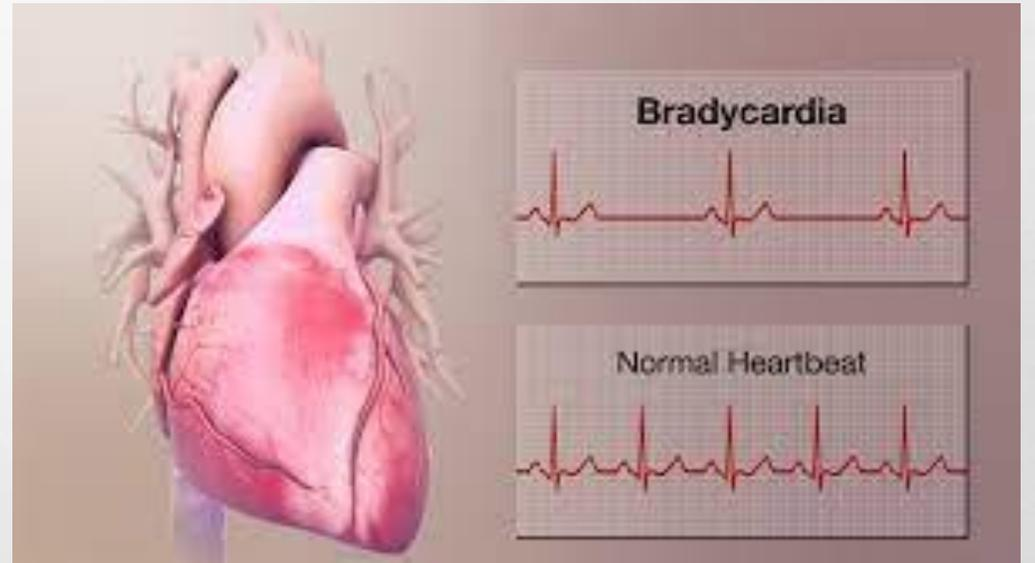

CYANOSIS

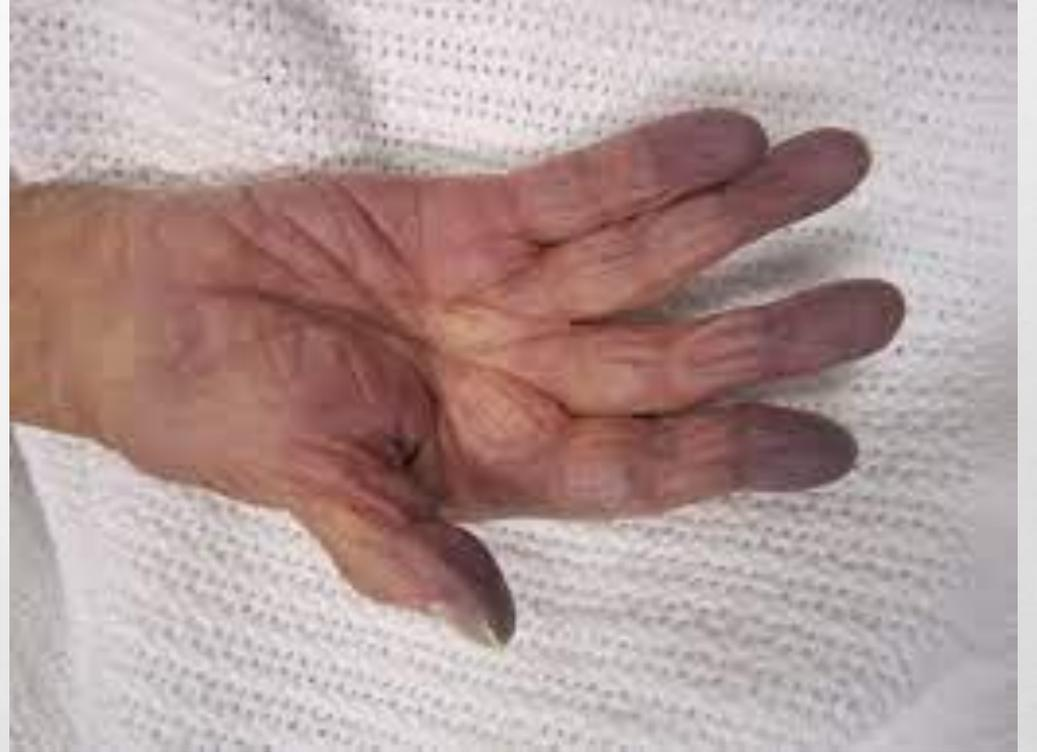

DYSPNEA

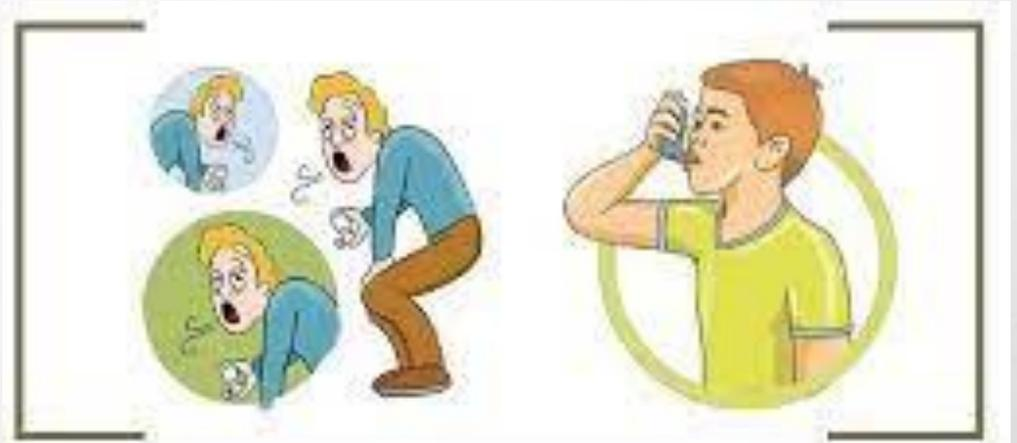

DYSPNEA

TACHYCARDIA



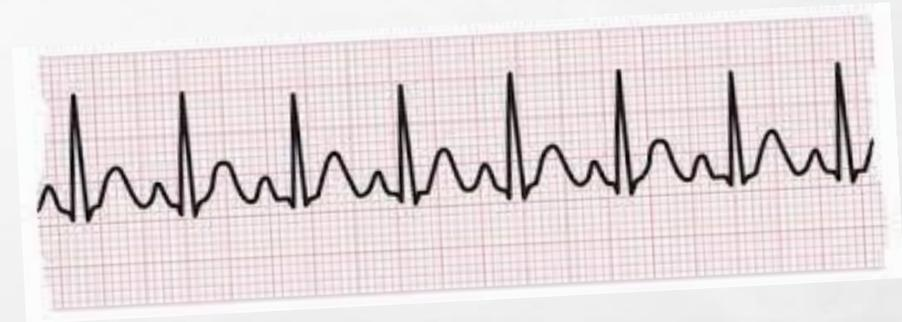

ANGINA PECTORIS



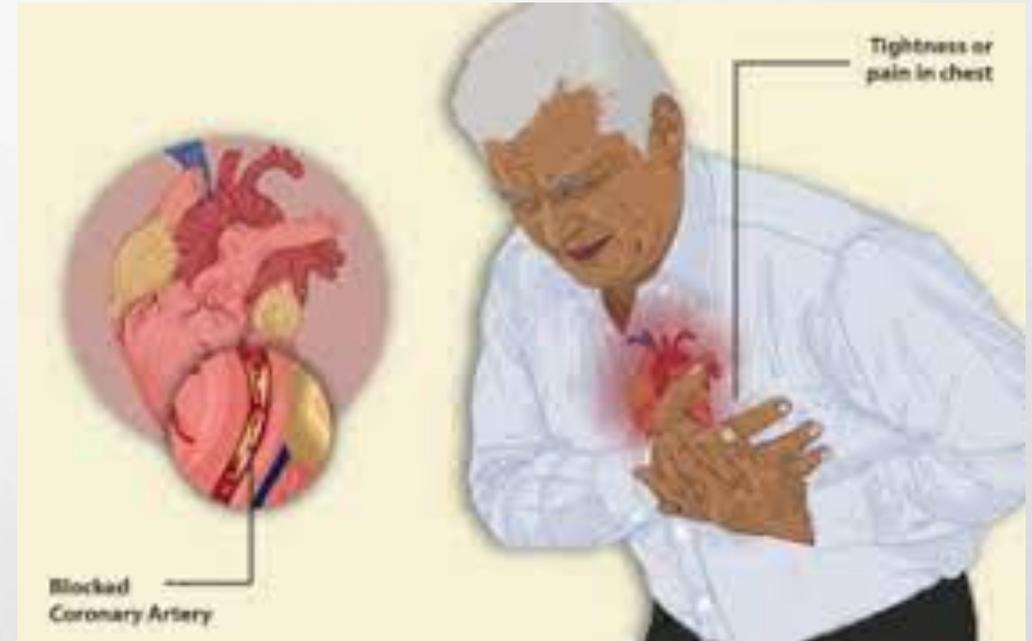

CONGESTIVE HEART FAILURE



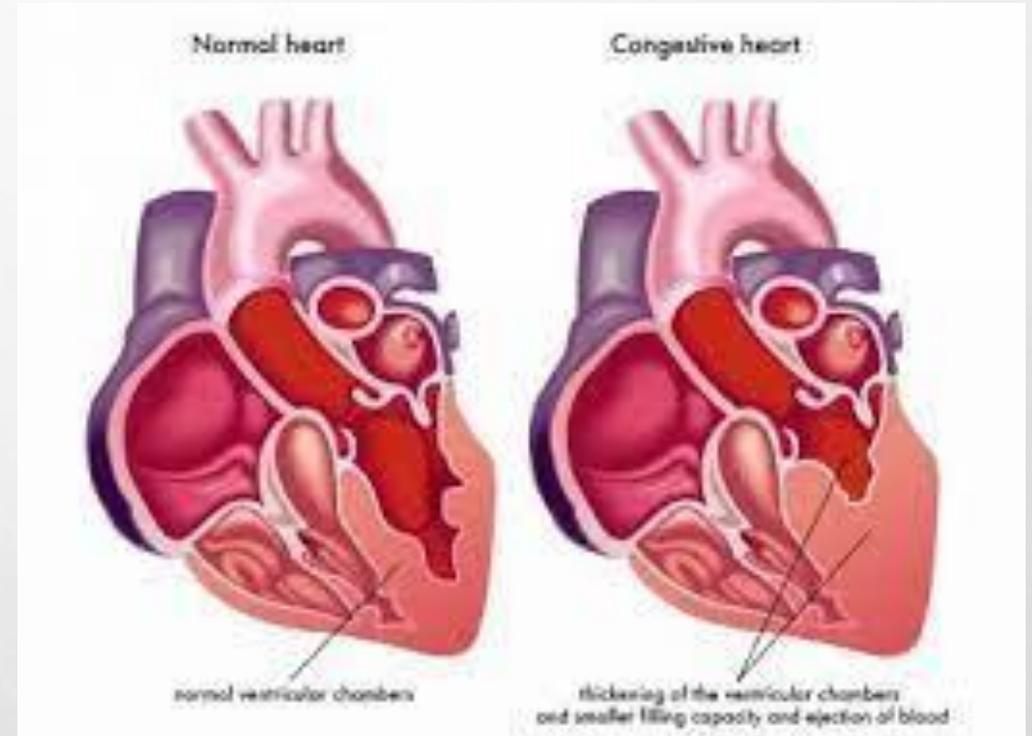

CORONARY ARTERY DISEASE



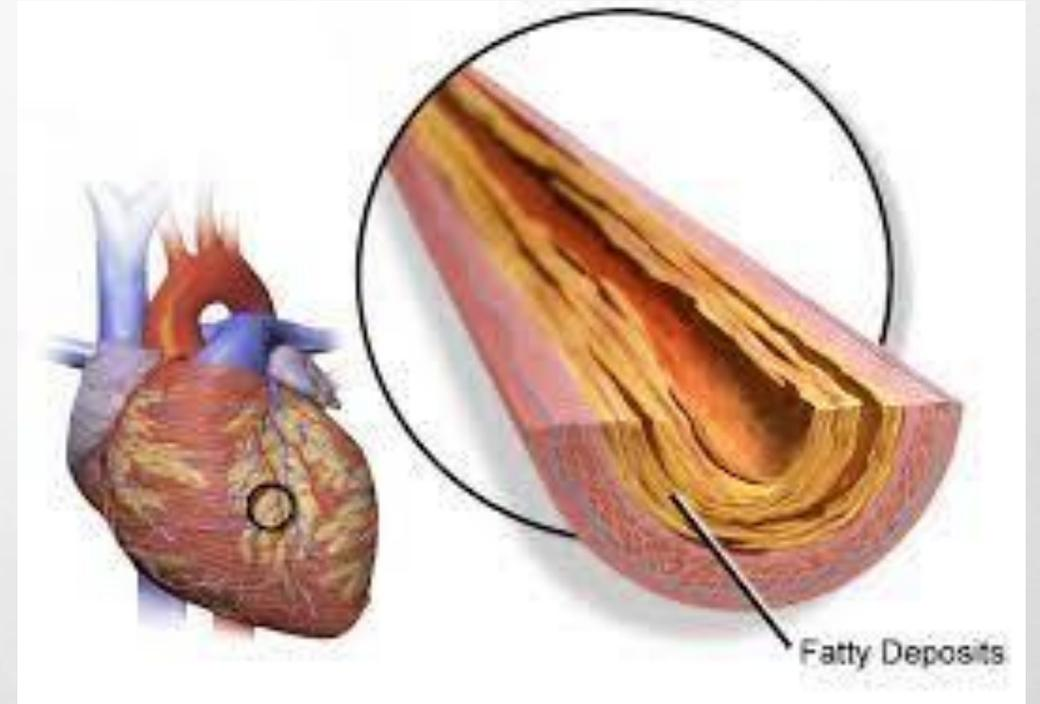

MYOCARDIAL INFARCTION



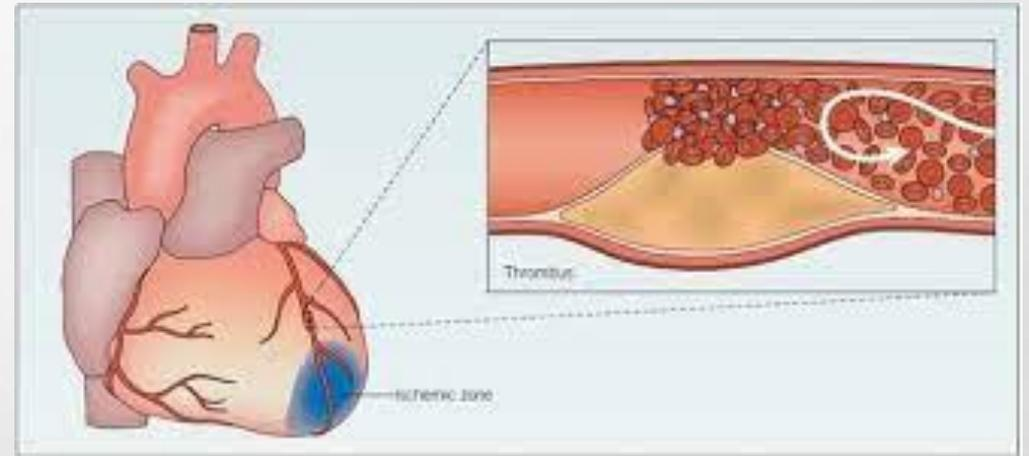

ARRHYTHMIAS



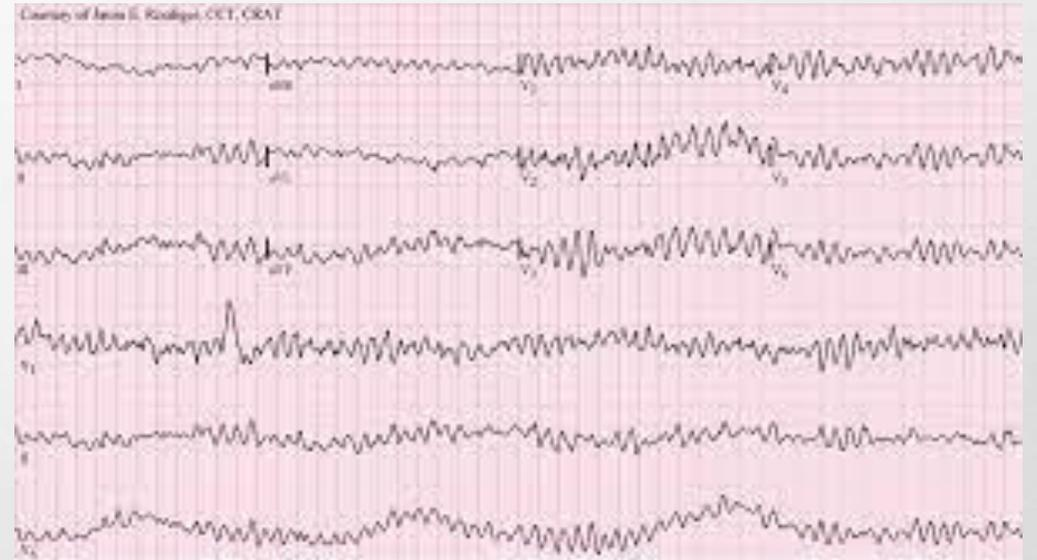

ATRIAL FLUTTER



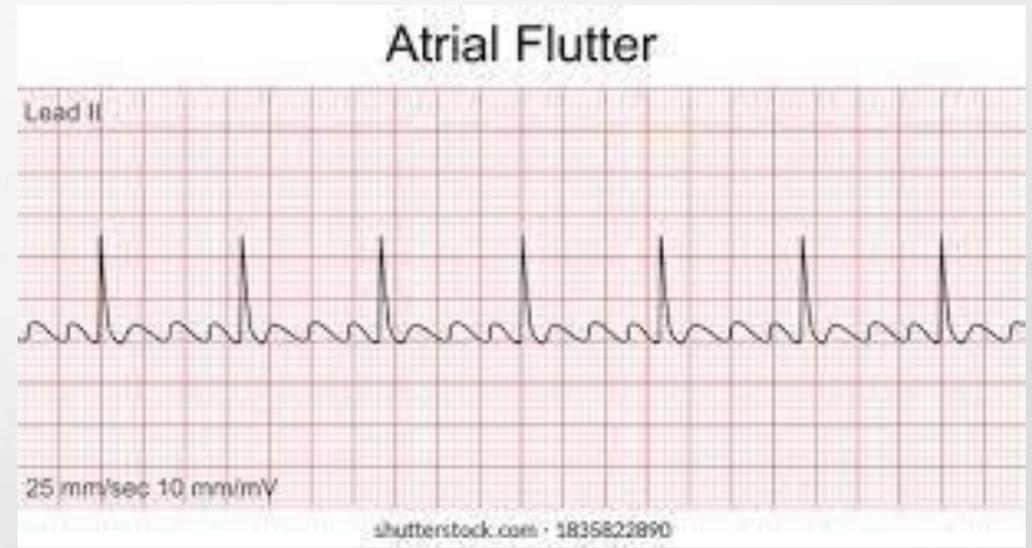

FIBRILLATION ATRIAL/ VENTRICULAR



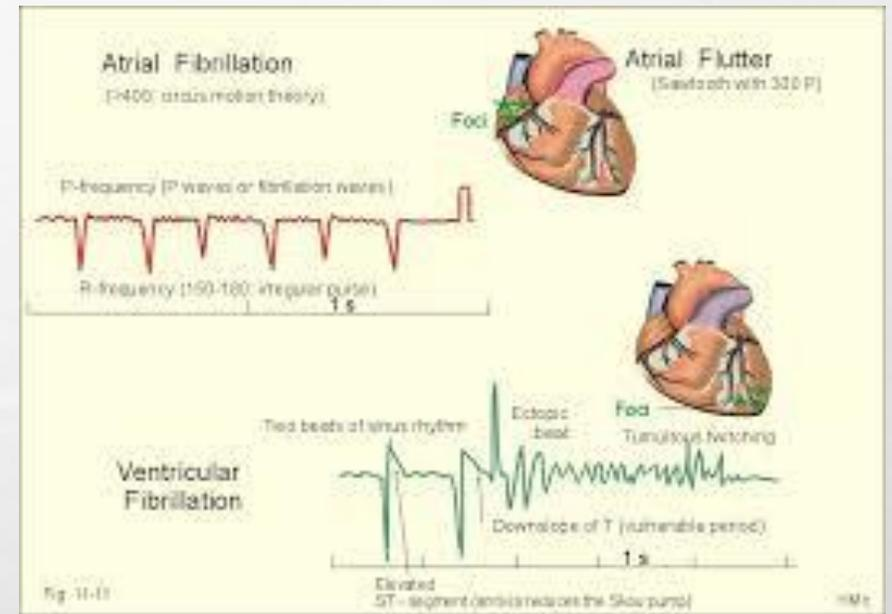

HEART BLOCK (AV)



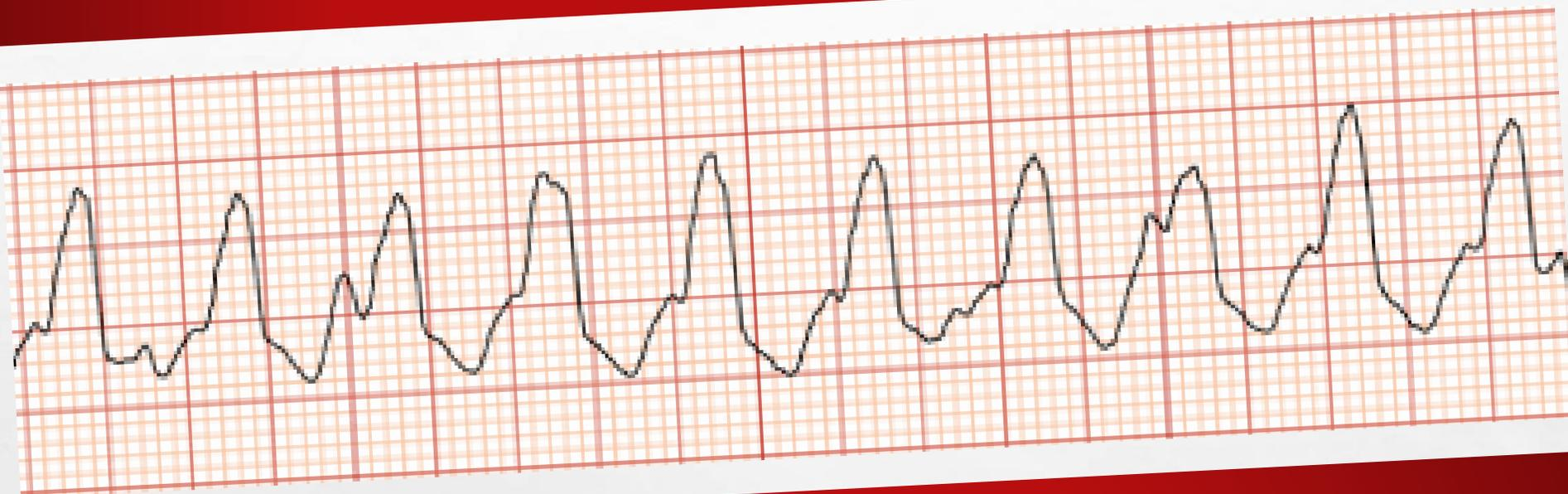

VENTRICULAR TACHYCARDIA



THALLIUM STRESS TEST



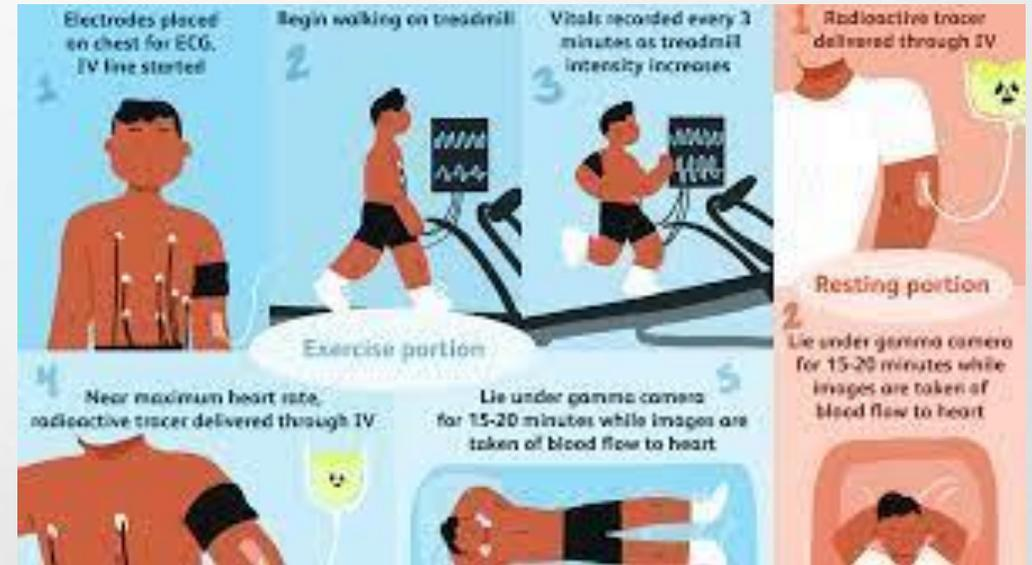

ABBREVIATIONS

A fib

AV

BP

CABG

CAD

Cath

CCU

CHD

CHF

CPR

DVT

MI