CHAPTER 6 PART II



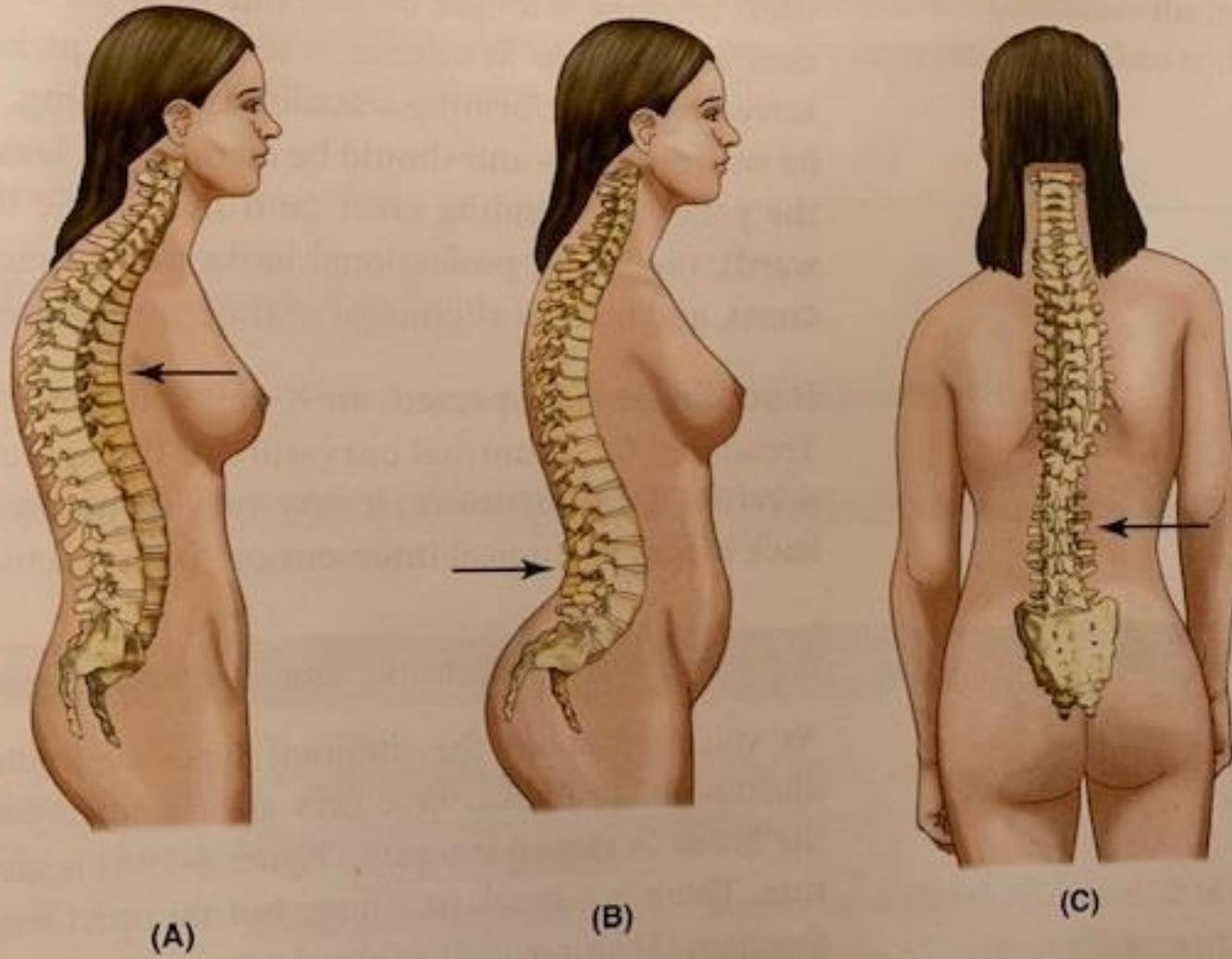

© 2016 Cengage Learning®.

Figure 6-17 Abnormal curvatures of the spine



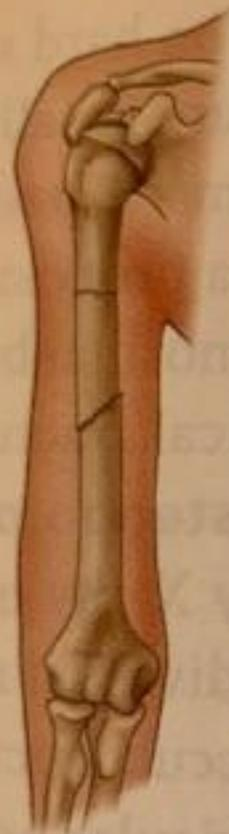

Closed
(simple, complete)

(A)



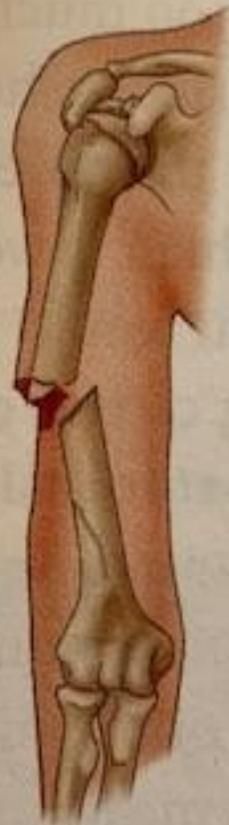

Open
(compound, complete)

(B)



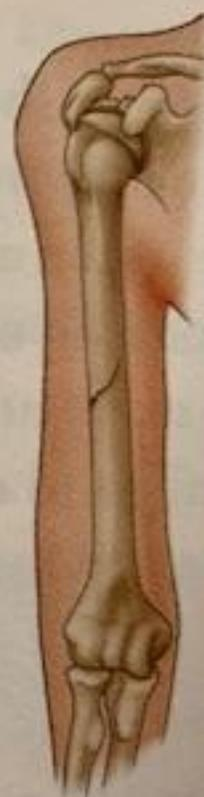

Greenstick
(incomplete)

(C)



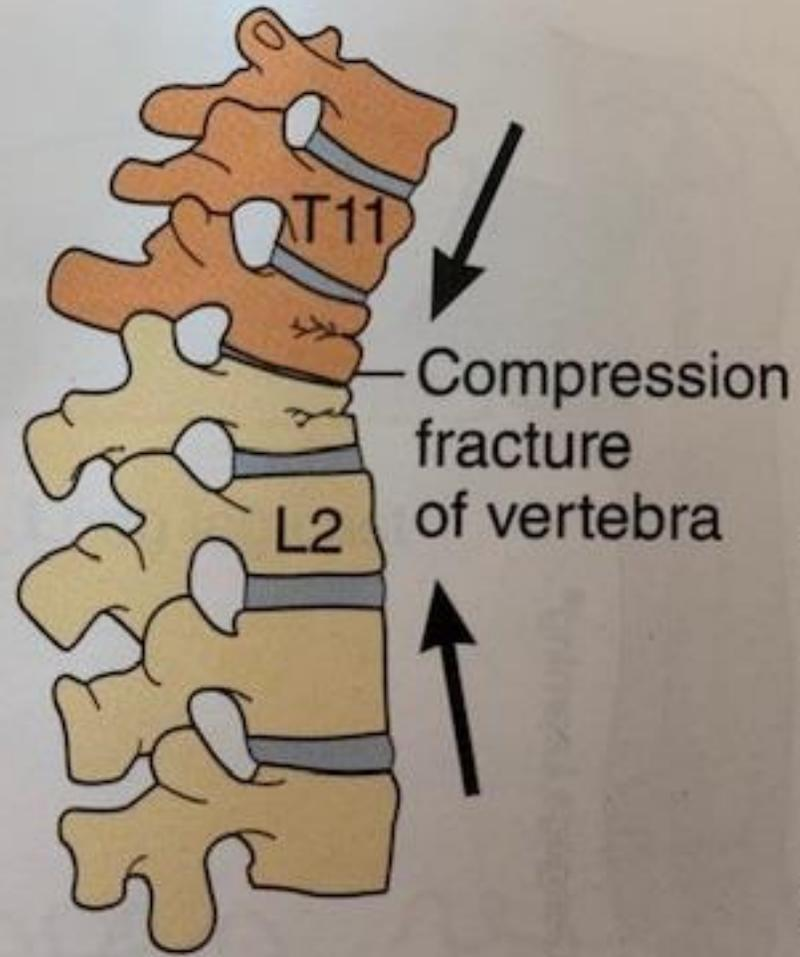

© Cengage Learning®.

Figure 6-20 Compression fracture

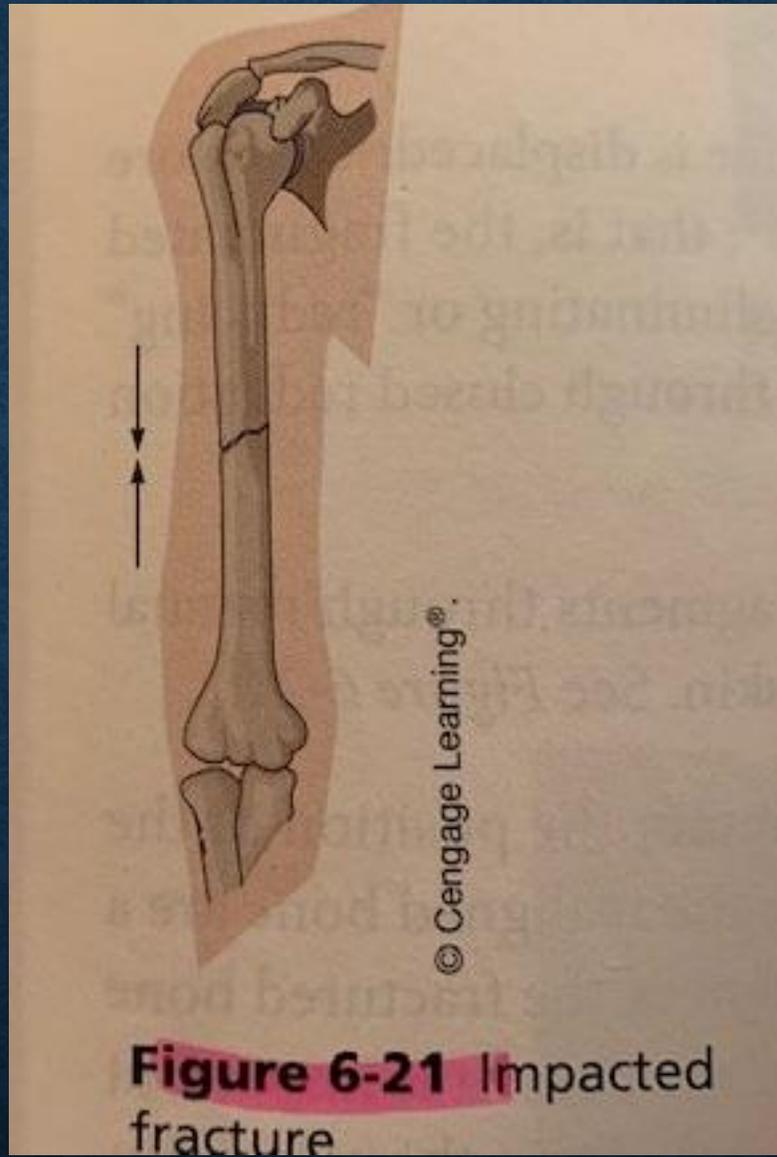

Figure 6-21 Impacted fracture



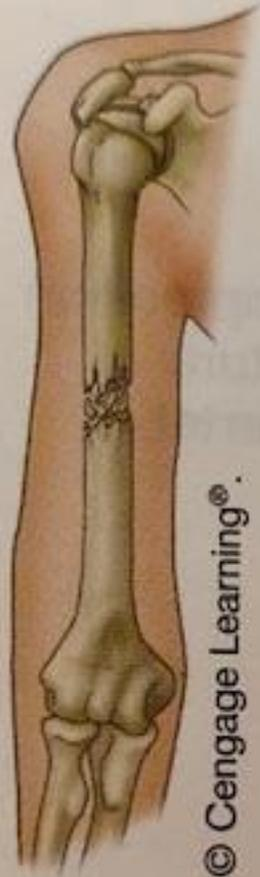

© Cengage Learning®.

Figure 6-22 Comminuted fracture



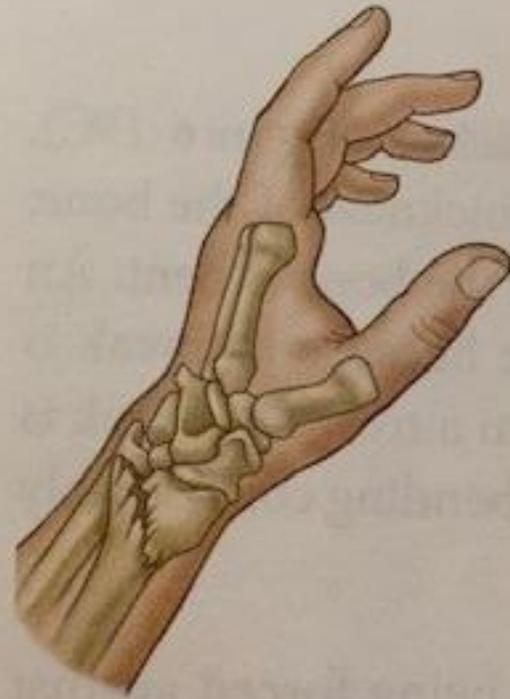

© Cengage Learning®.

Figure 6-23 Colles' fracture



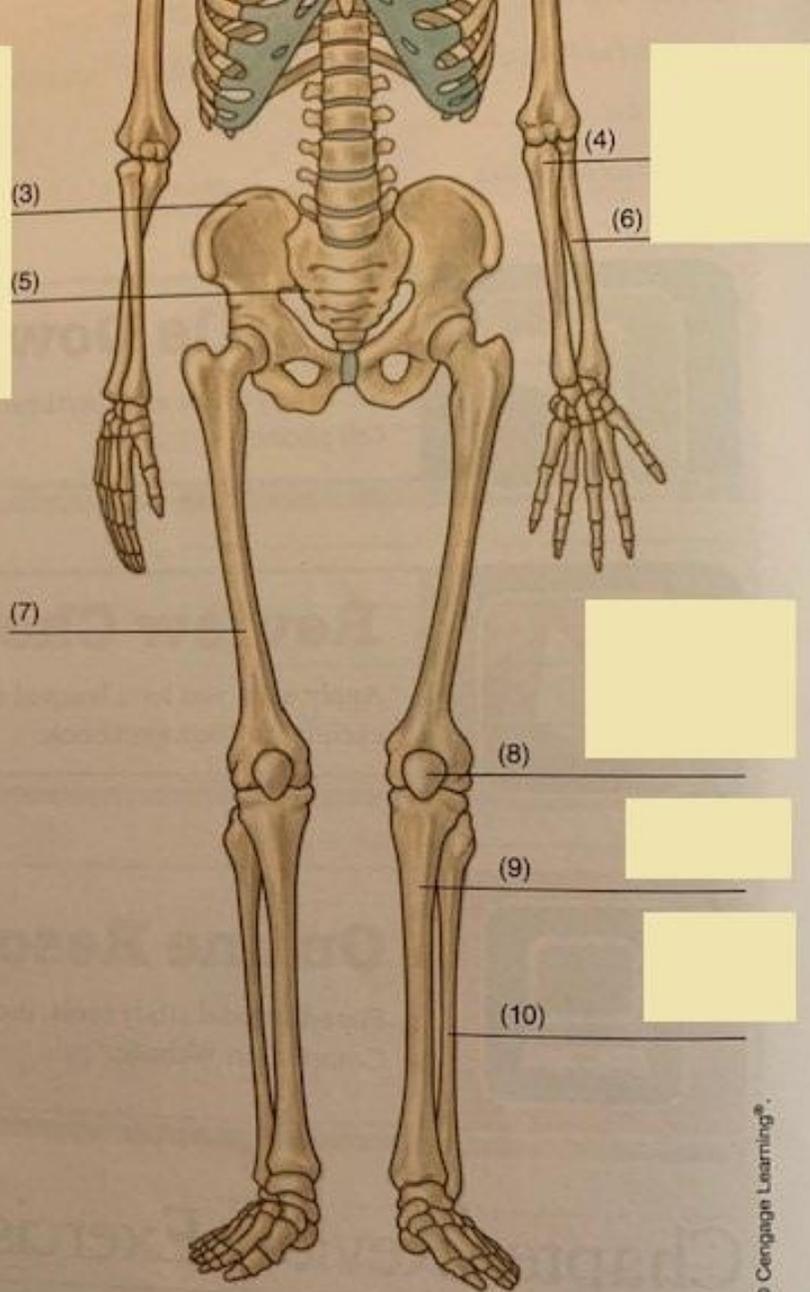

- #3 iliac crest
- #5 sacrum
- #7 femur
- #8 patella
- #9 tibia
- #10 fibula

© Cengage Learning®

/correct answer: Your score _____ %

ankyl/o	-blast, blast/o	calcane/o	carp/o	chondr/i, chondr/o	gen/o	ili/o
ischi/o	kyph/o	lamin/o	lord/o	lumb/o	-malacia	myel/o
orth/o	oste/o	-physis	-porosis	radi/o	sten/o	vertebr/o

WORD ELEMENTS

OSTEOPOROSIS

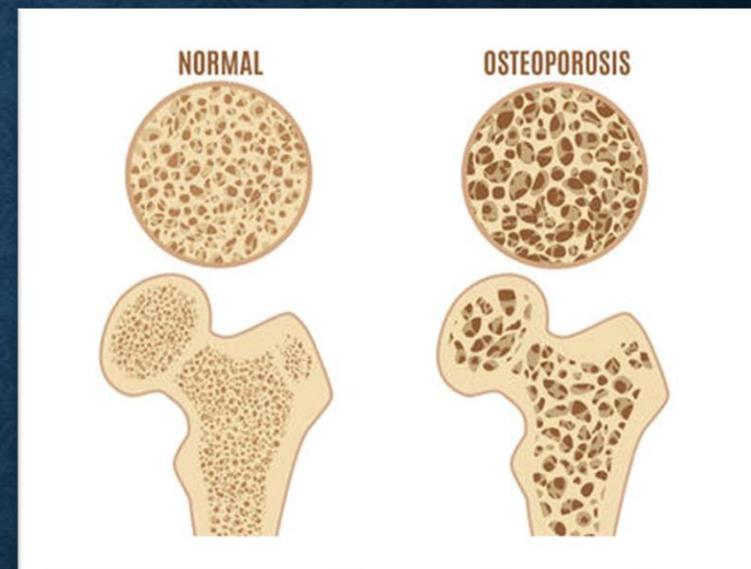

OSTEOMALACIA

RICKETS/OSTEOMALACIA



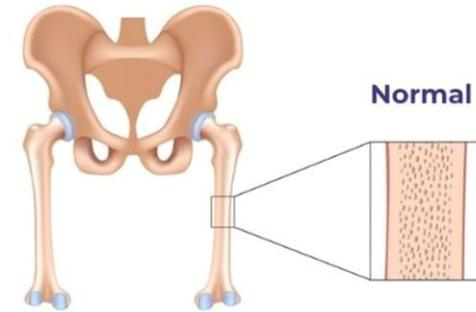

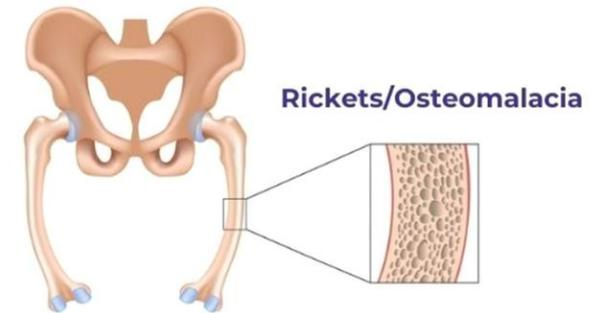

OSTEOMYELITIS



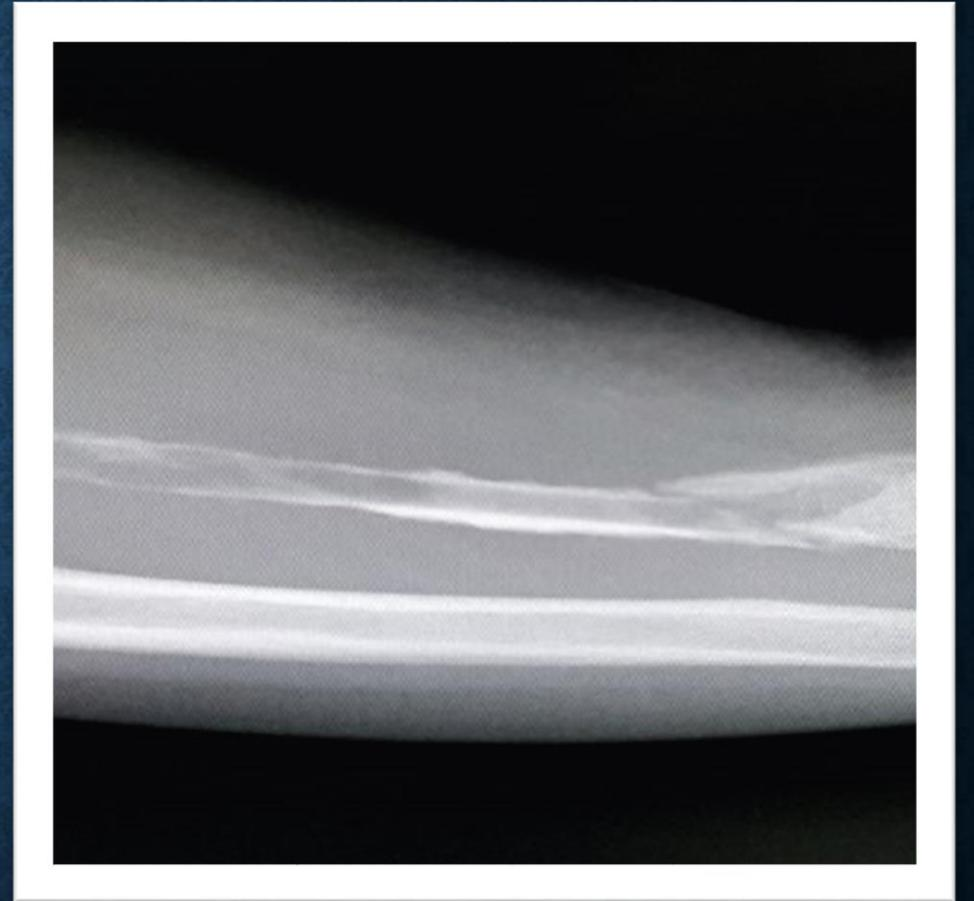

OSTEOGENIC SARCOMA



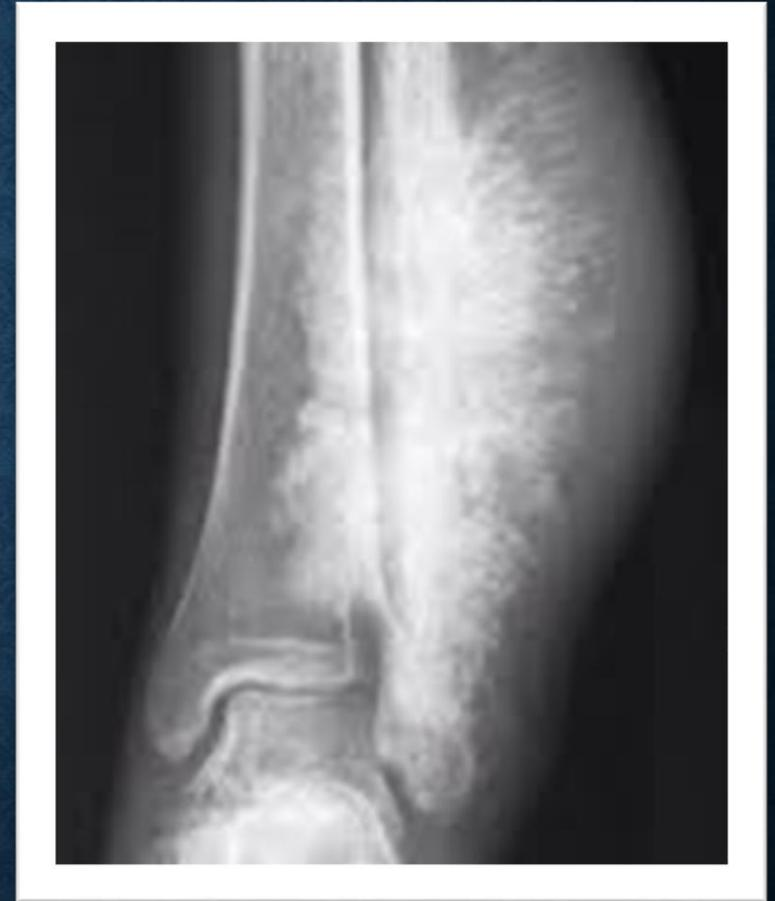

OSTEOCHONDROMA



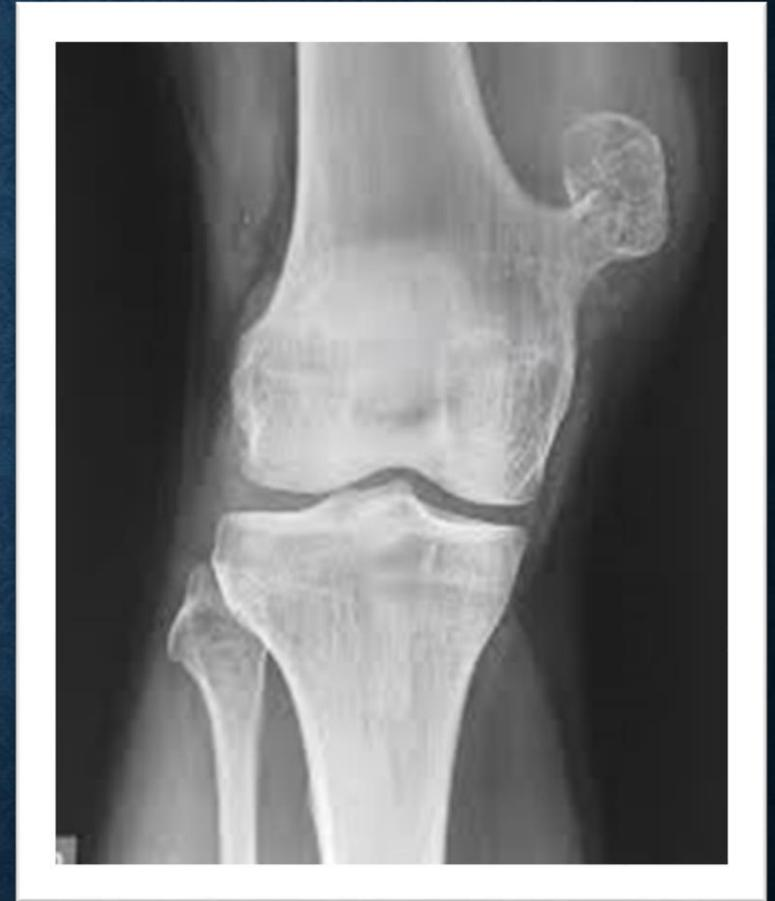

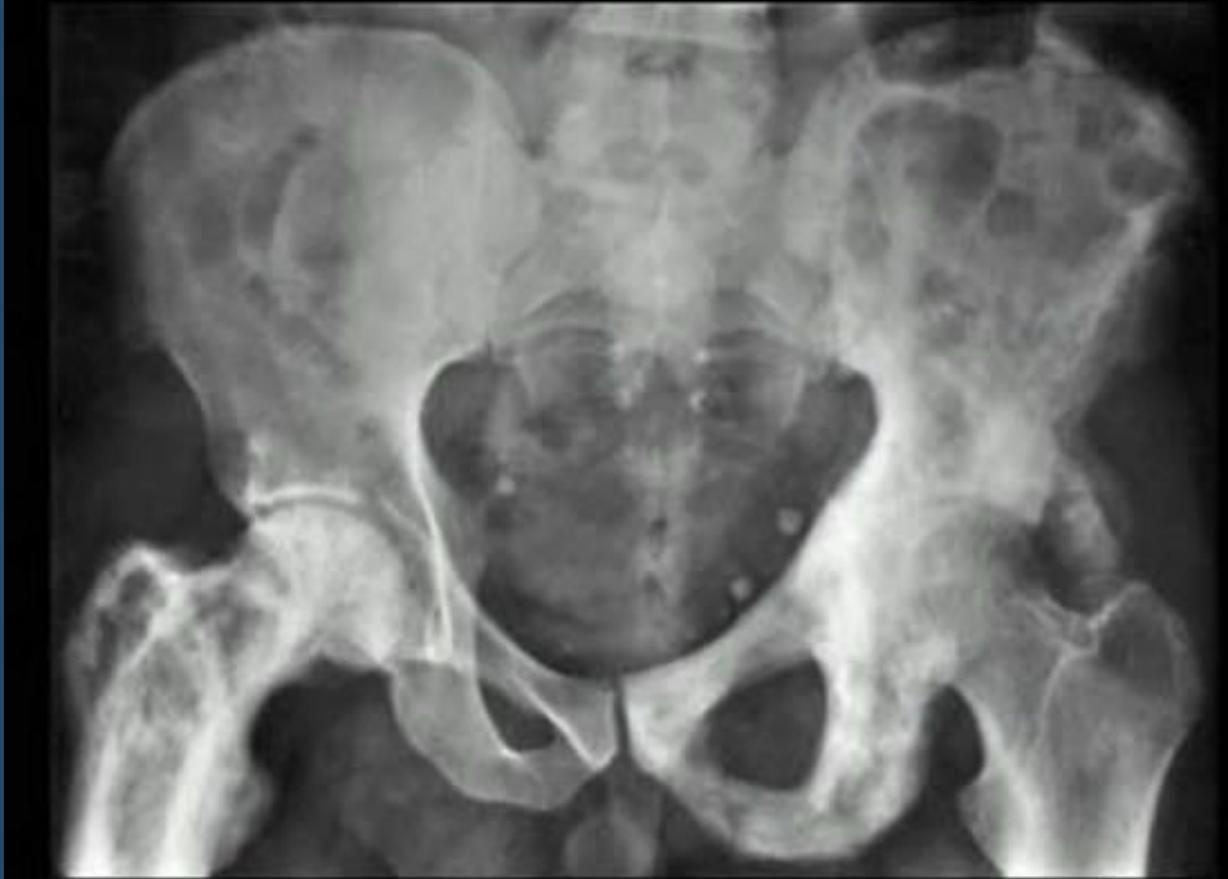

PAGET'S DISEASE

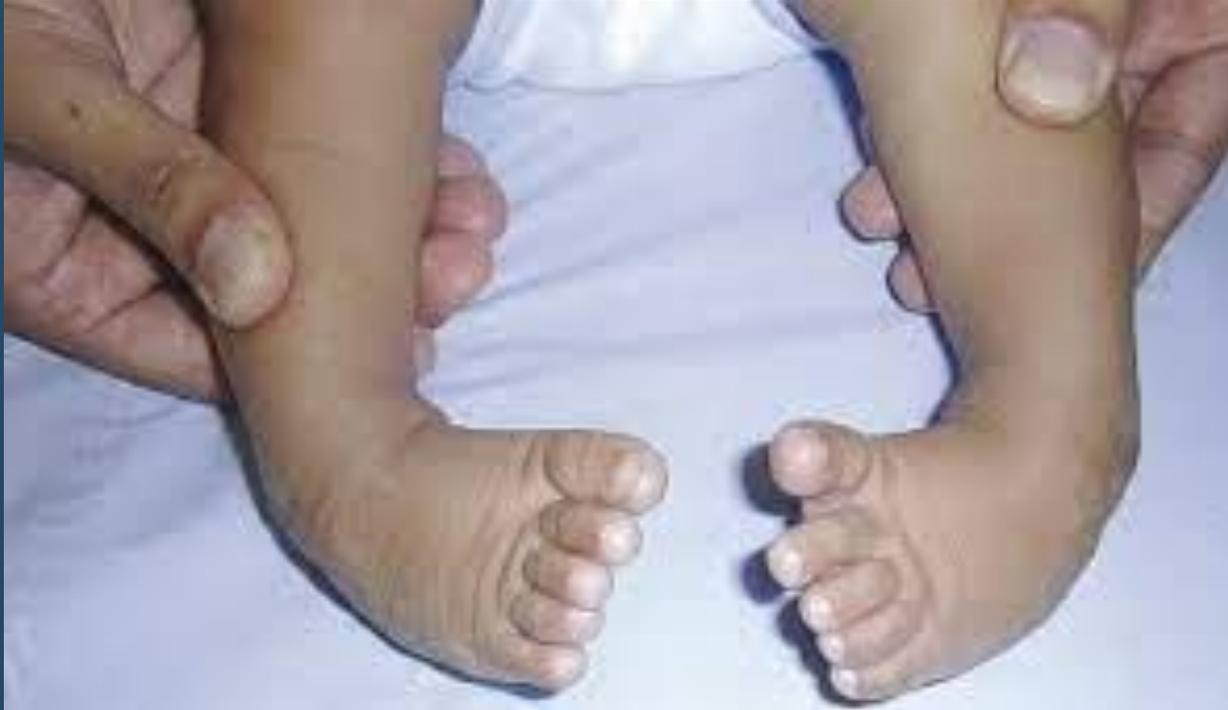

**TALIPES
EQUINOVARUS**

KYPHOSIS

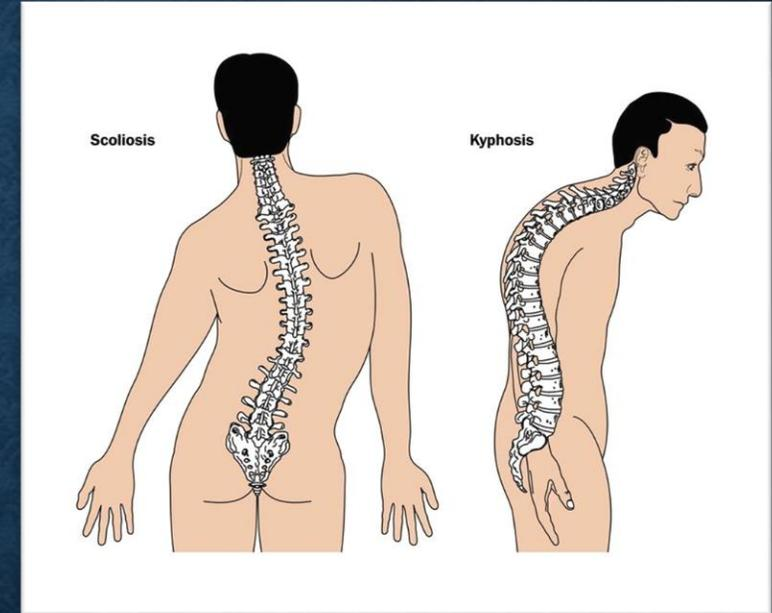

LORDOSIS

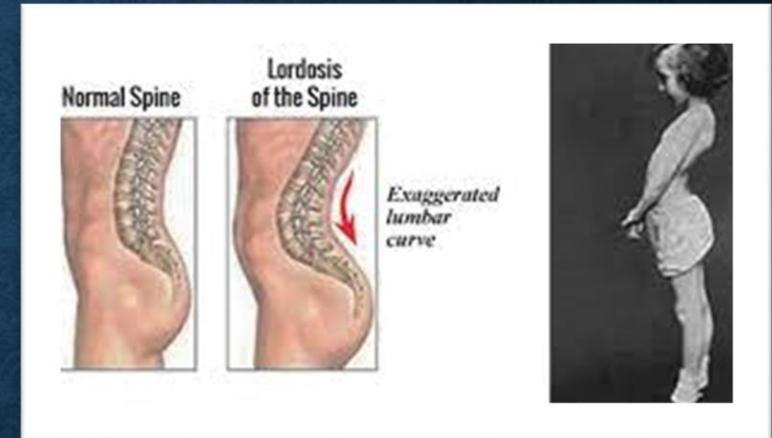

SCOLIOSIS





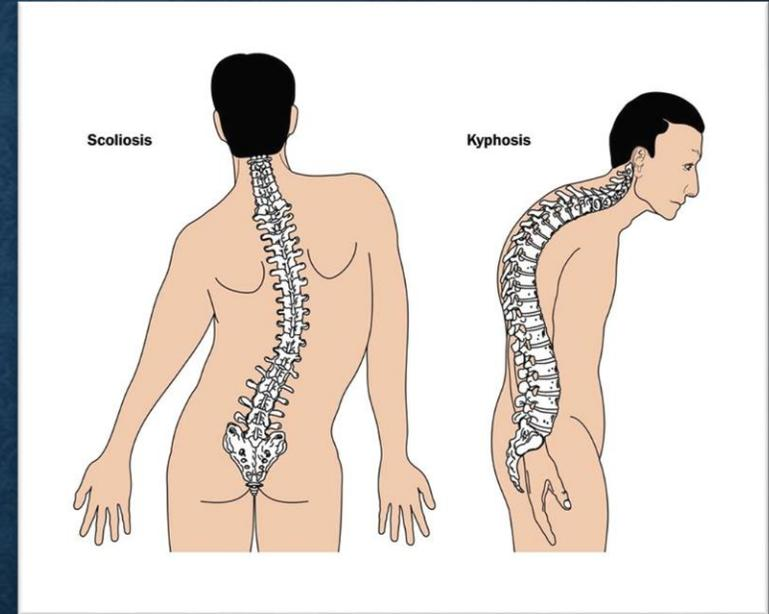

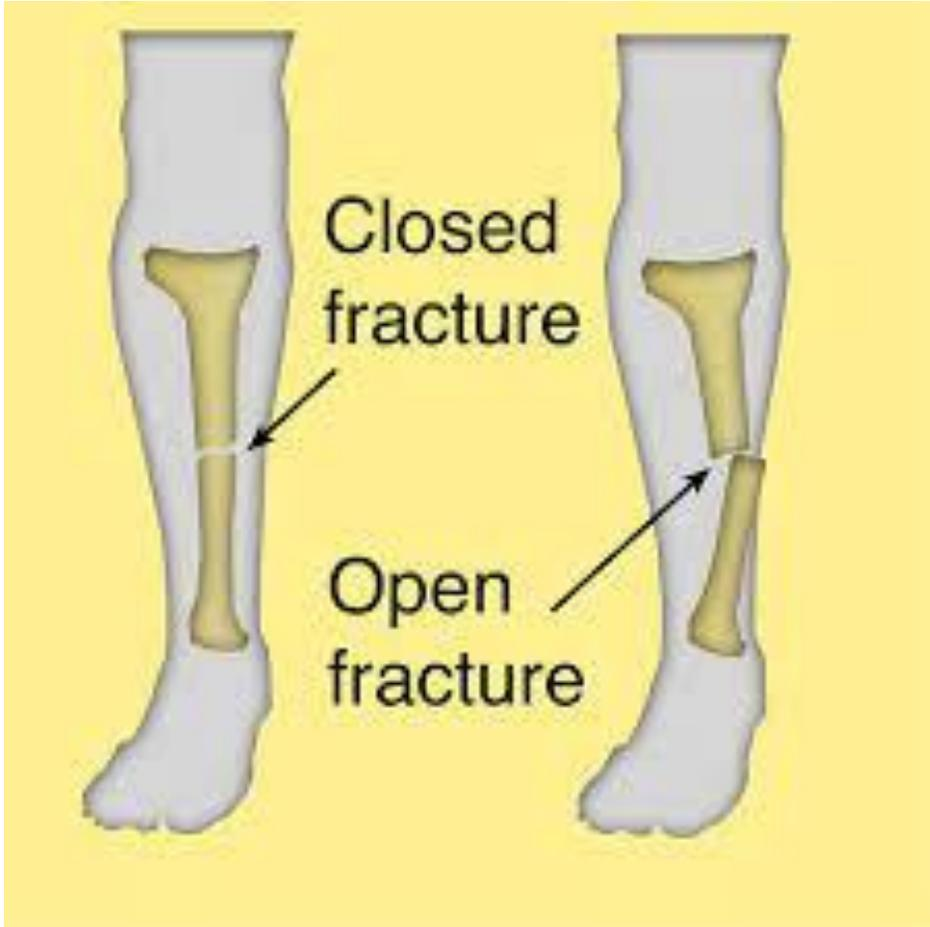

CLOSED FRACTURE



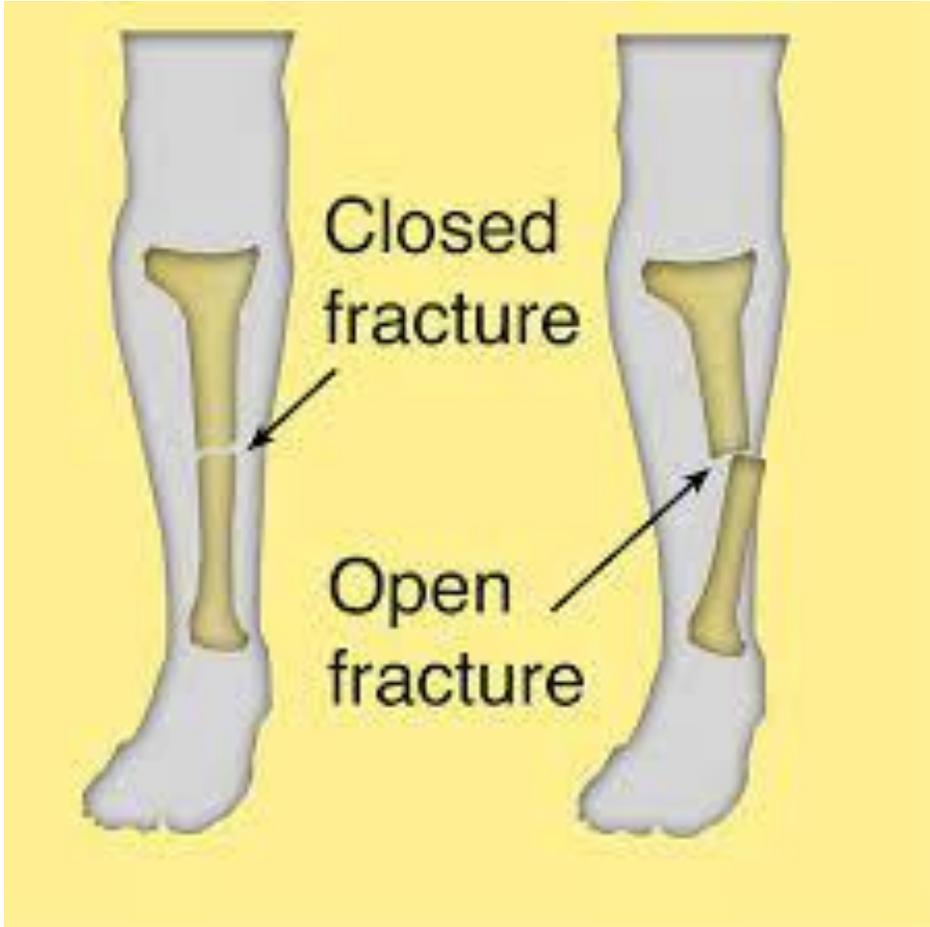

OPEN FRACTURE

COMPLETE FRACTURE



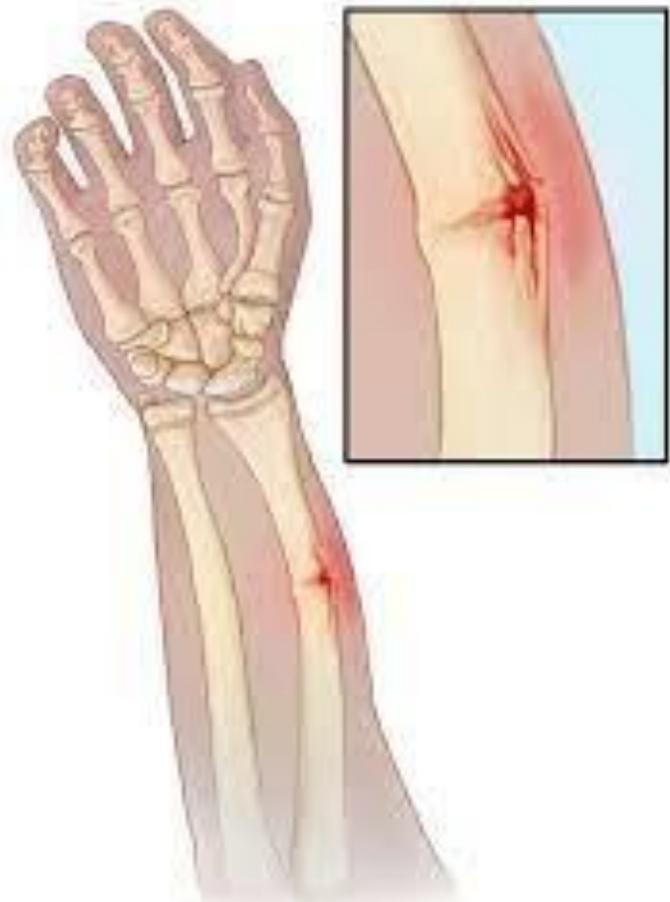

GREENSTICK FRACTURE



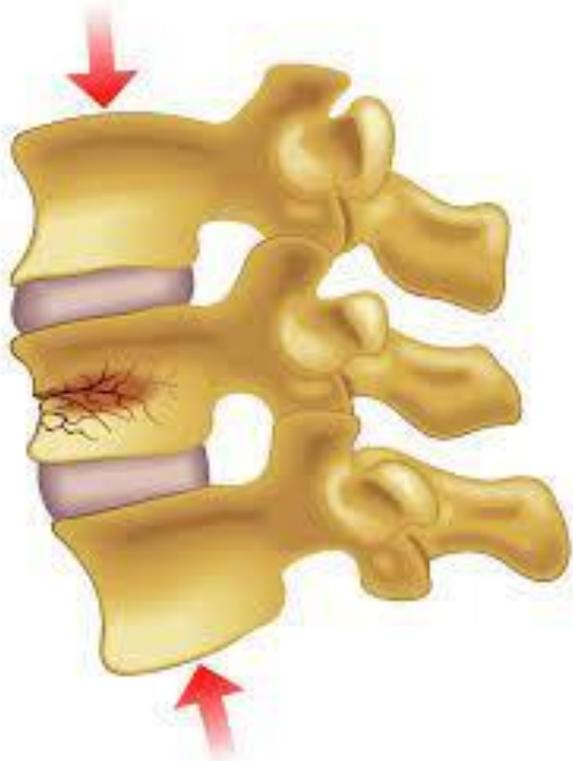

COMPRESSION FRACTURE

Impacted fracture



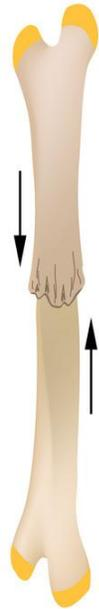

**IMPACTED
FRACTURE**

Comminuted
Fracture



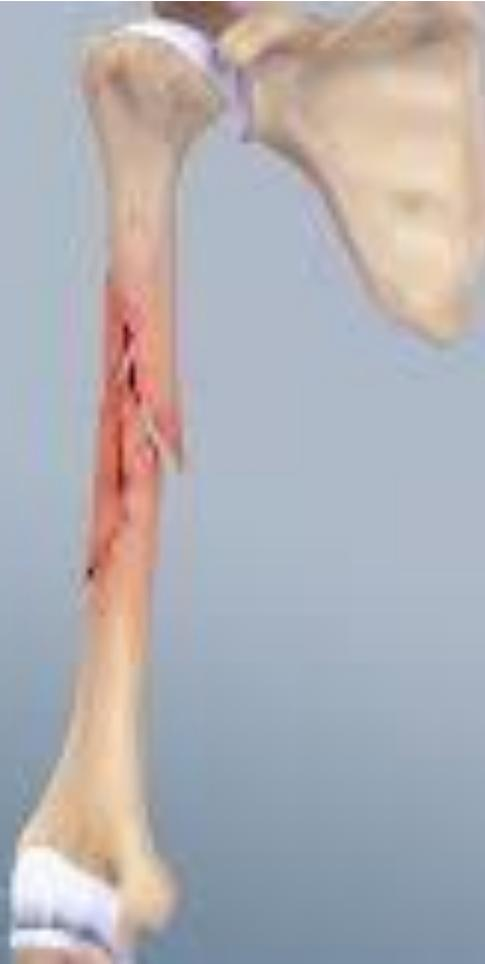

VERITAS health

**COMMINUTED
FRACTURE**



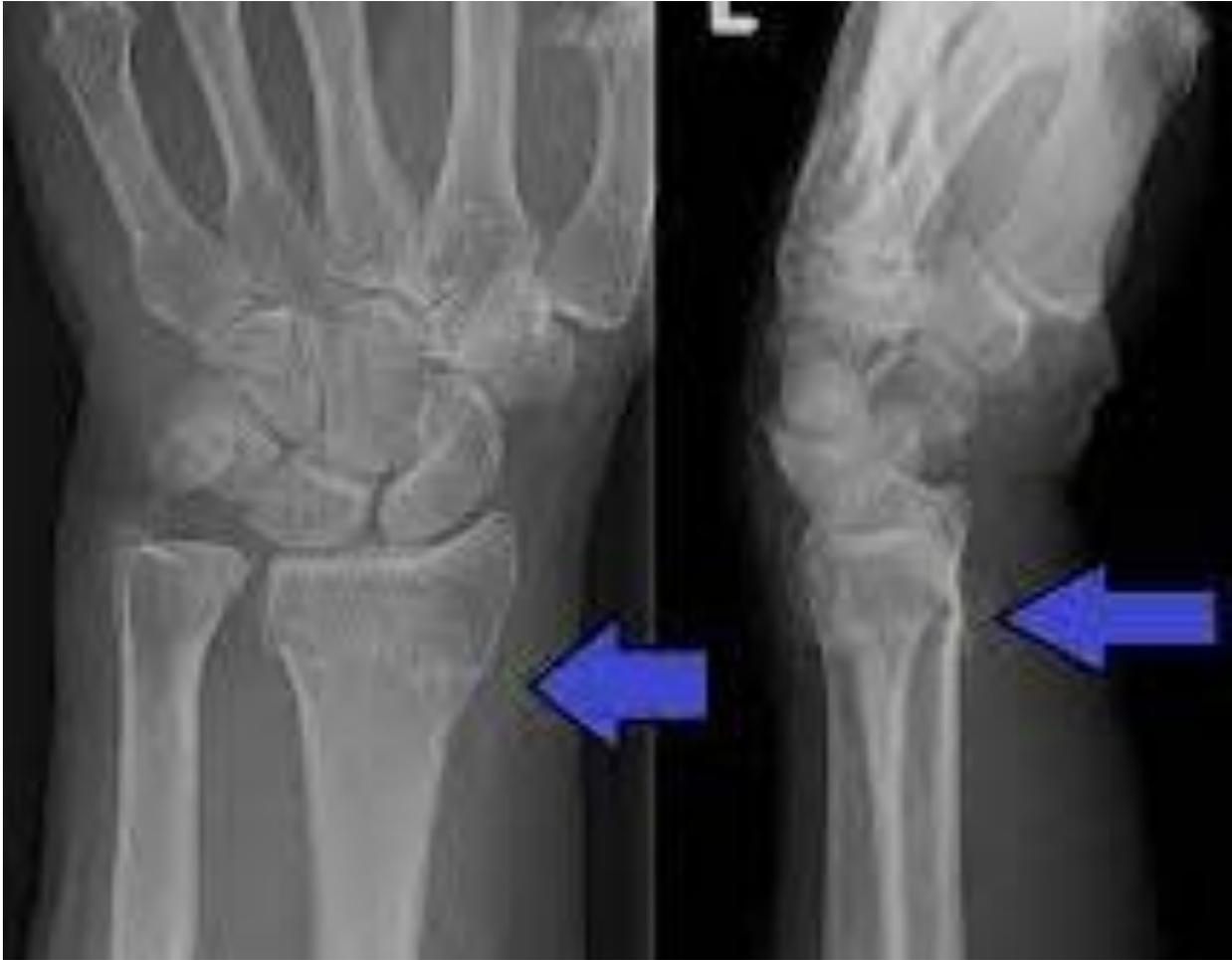

COLLES' FRACTURE



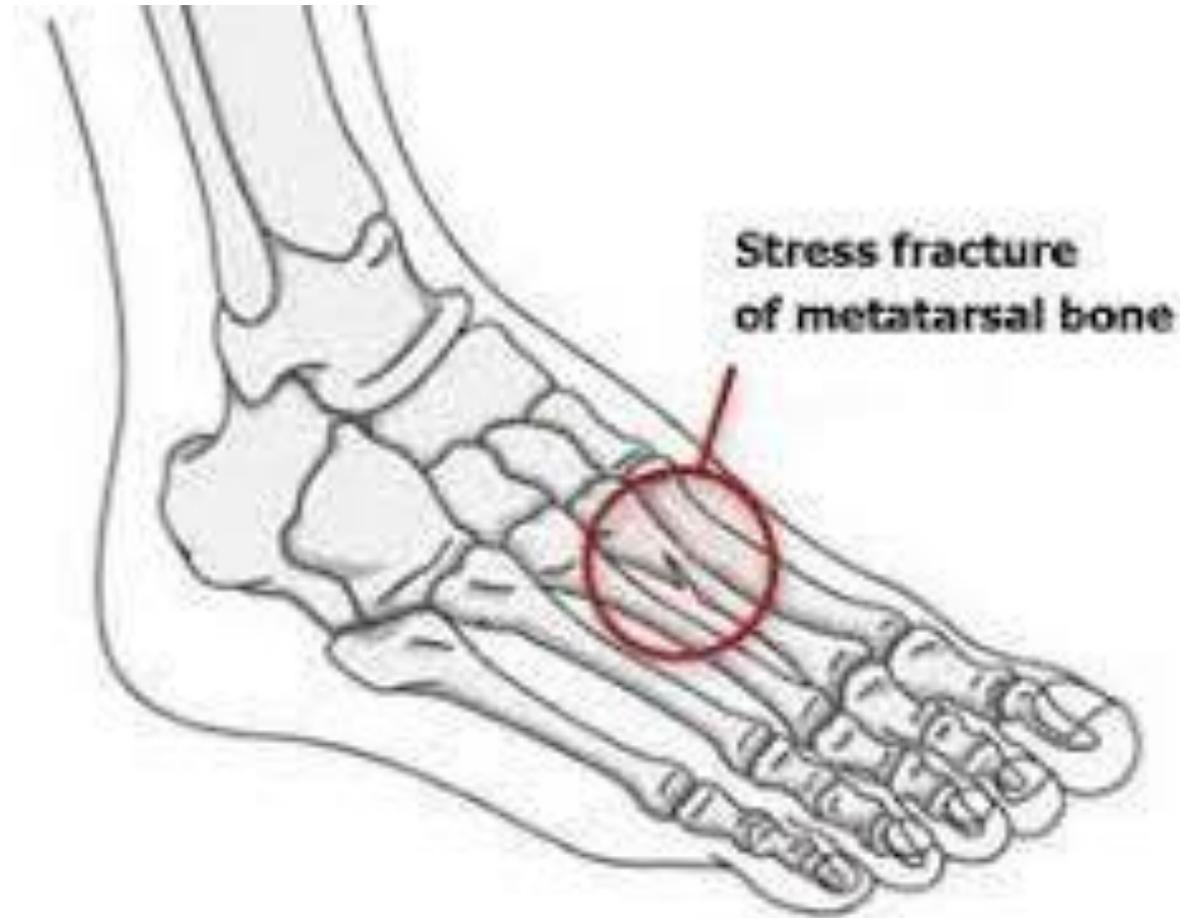

HAIRLINE OR STRESS FRACTURE



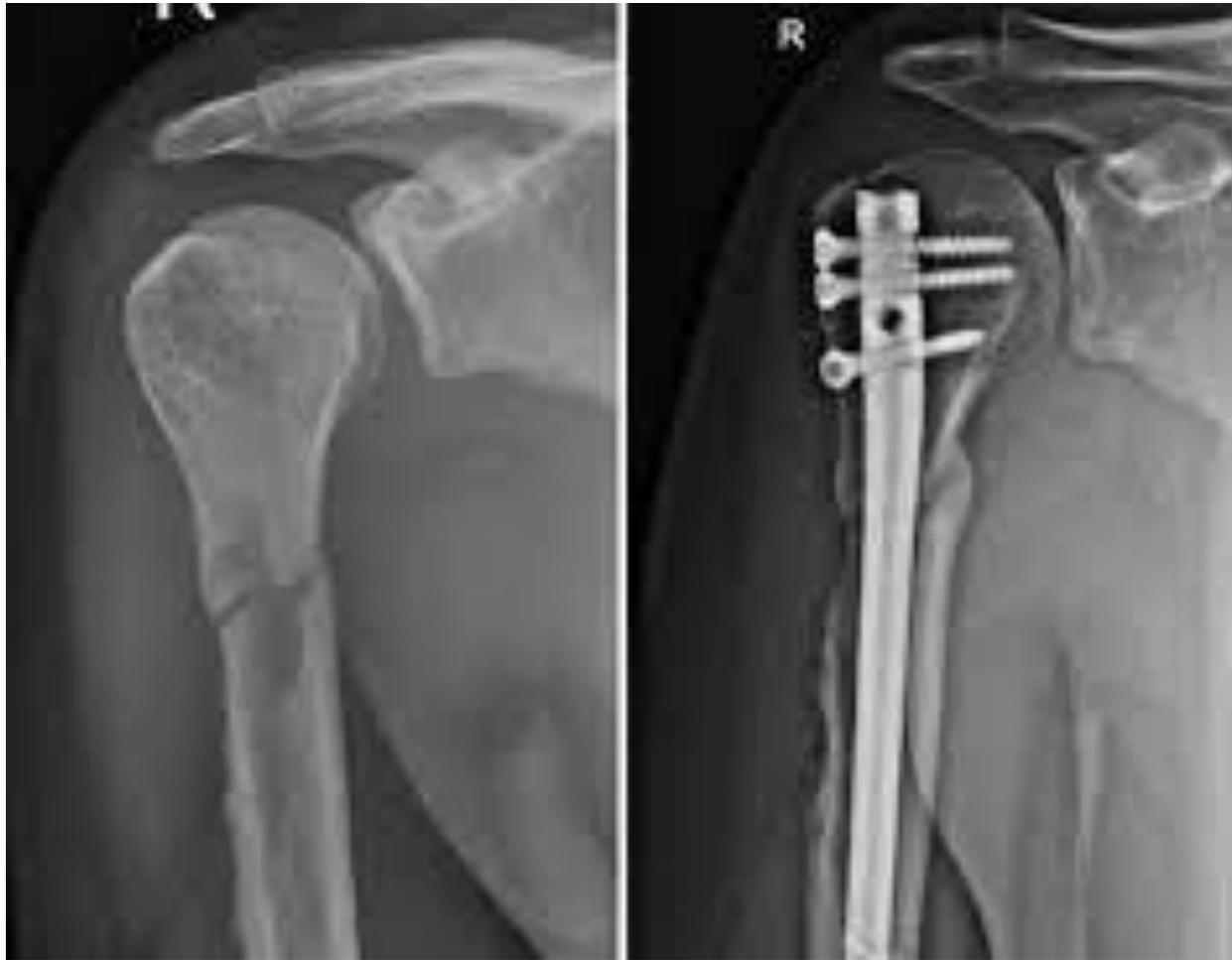

**PATHOLOGICAL
FRACTURE**



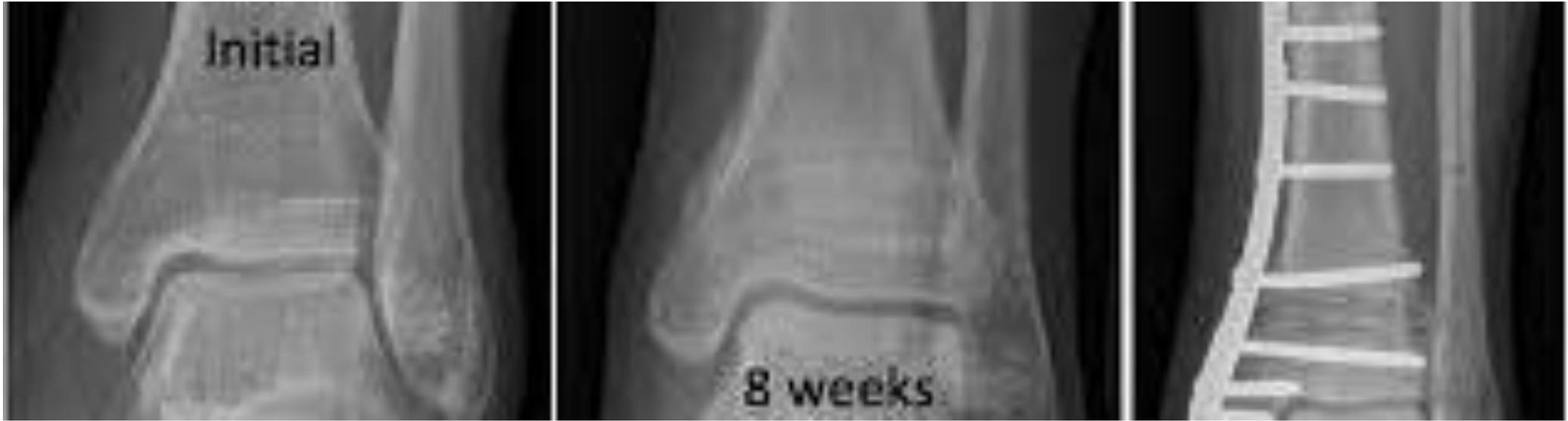

OCCULT FRACTURE



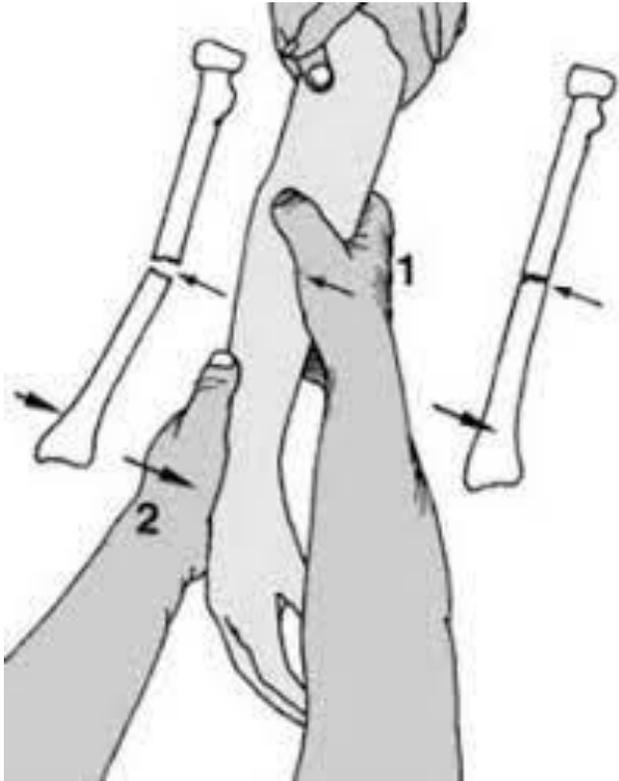

CLOSED REDUCTION



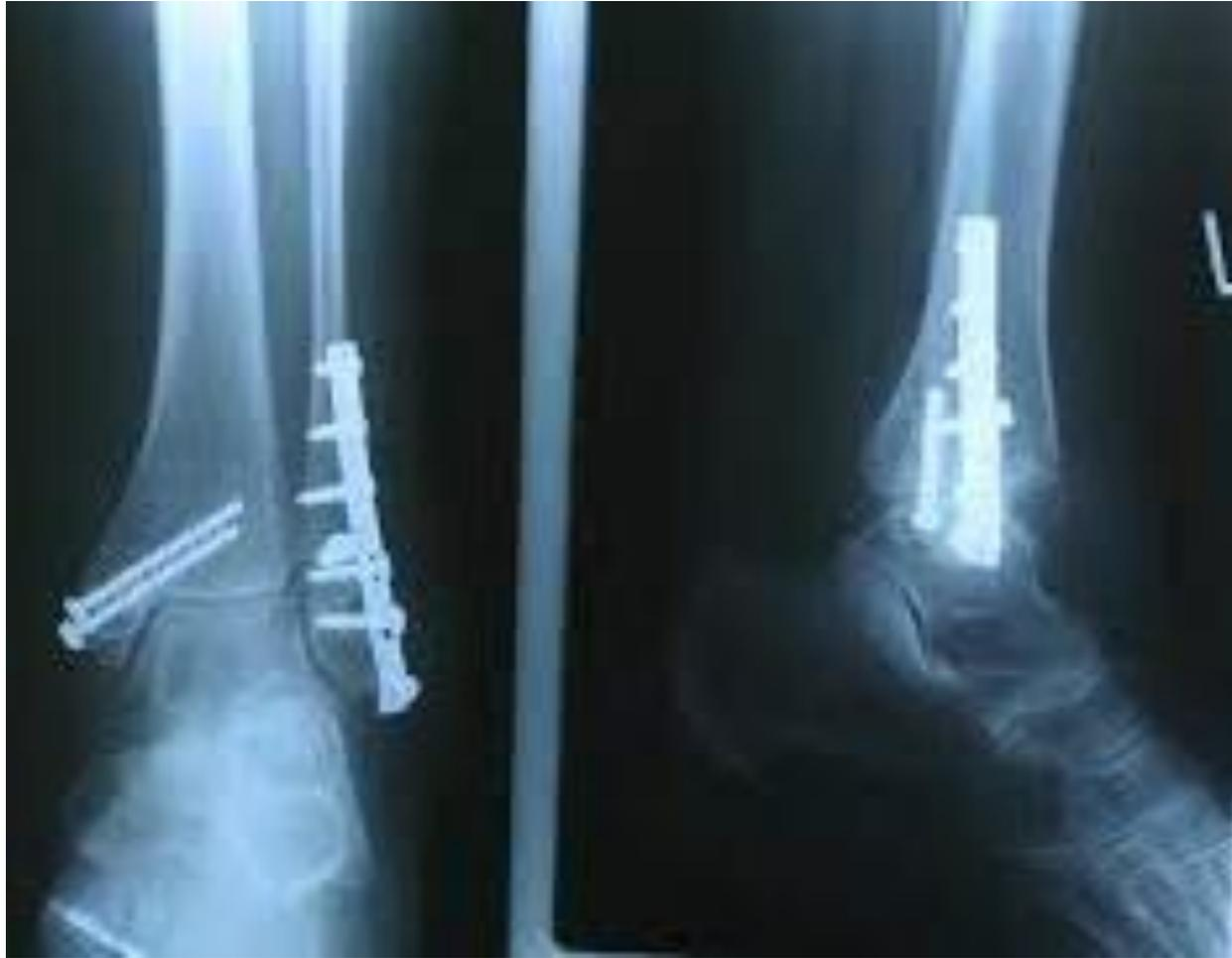

**ORIF
OPEN
REDUCTION
INTERNAL
FIXATION**

OPEN REDUCTION

A



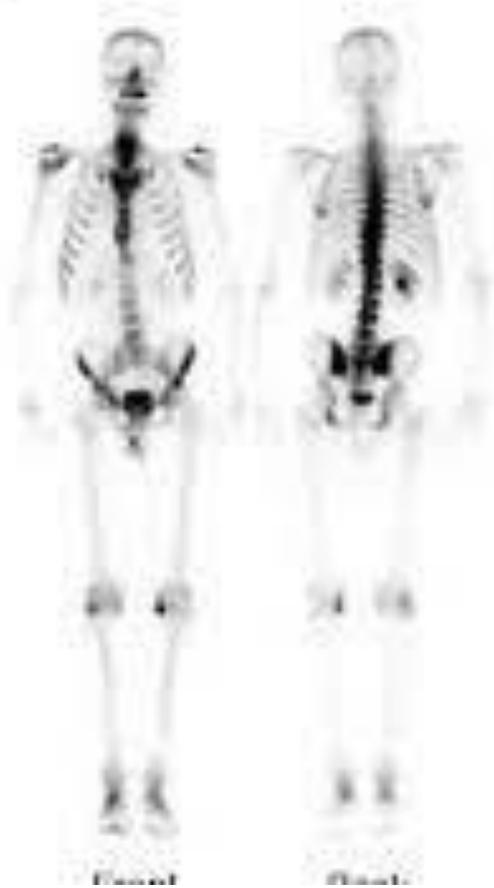

B



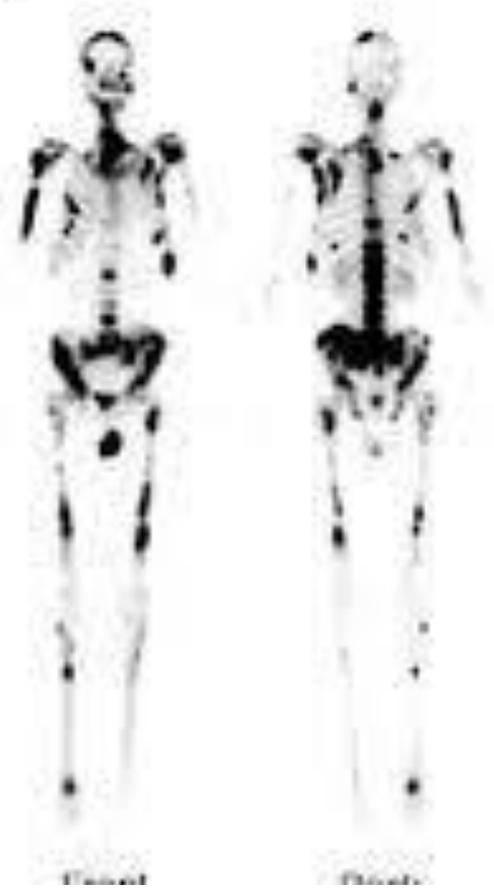

BONE SCAN



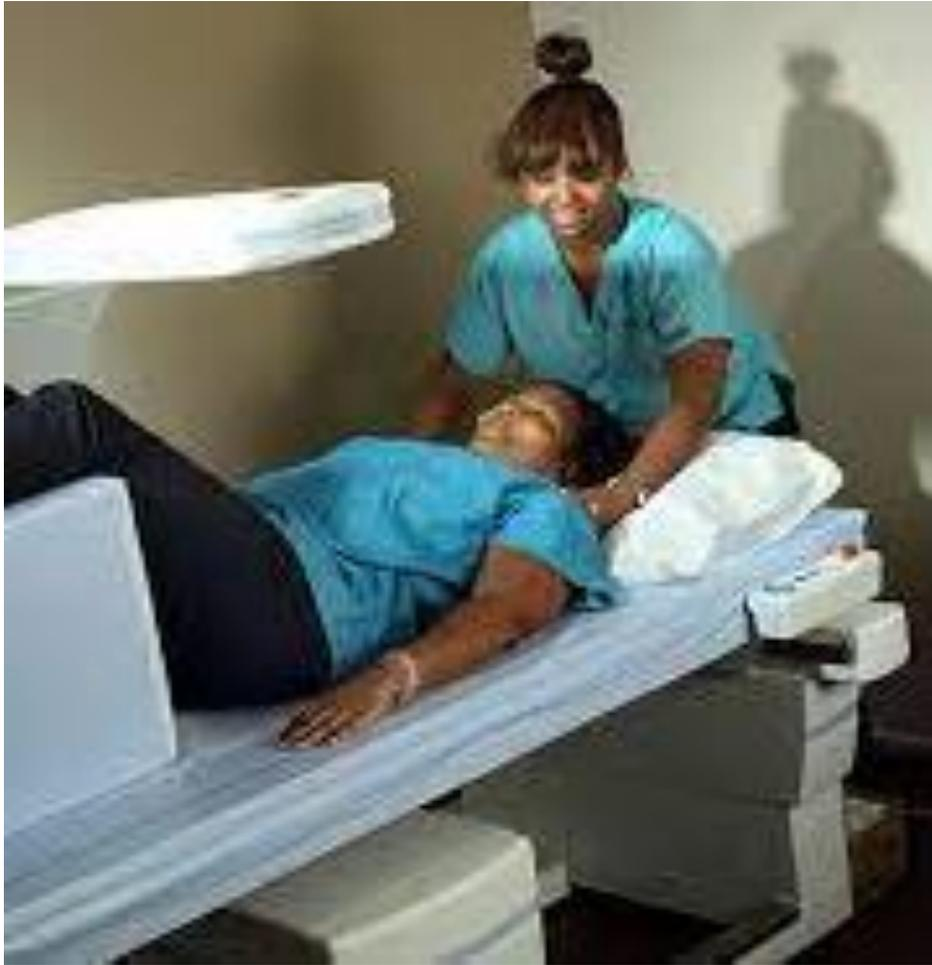

**DUAL ENERGY X-
RAY
ABSORPTIOMETRY
(DEXA)**

ABBREVIATIONS
ON PG. 189
KNOW ALL