

CHAPTER 4



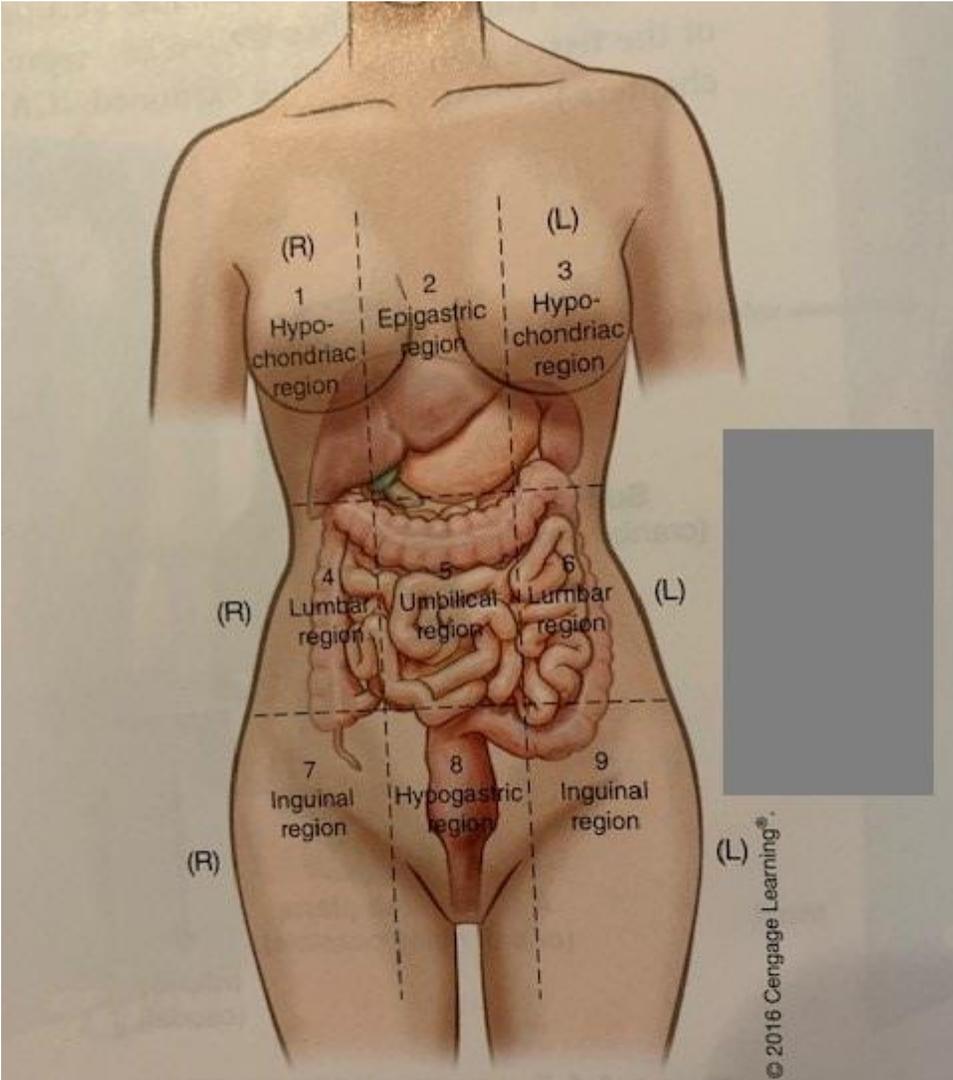

Figure 4-5 Abdominal regions

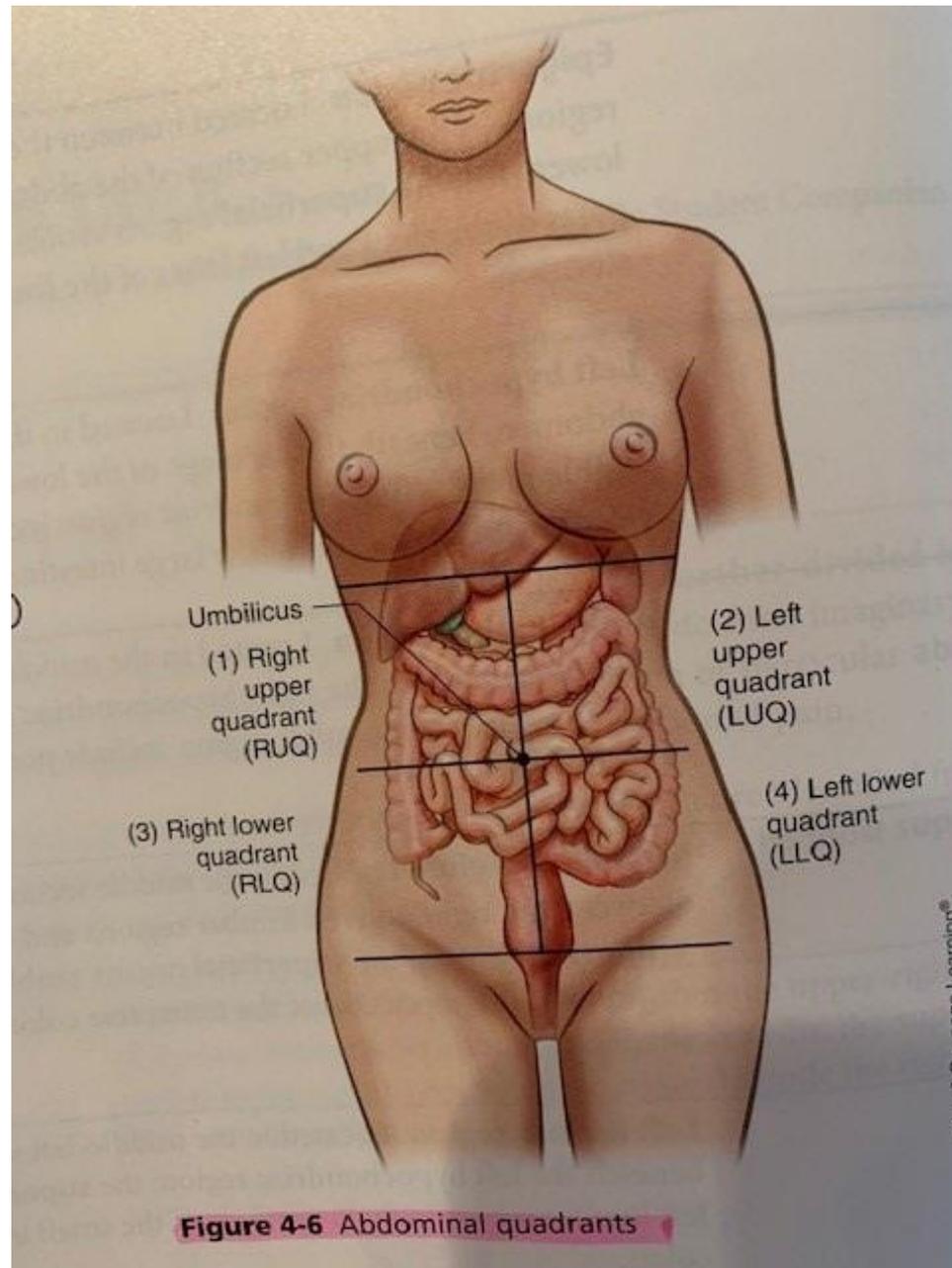

Figure 4-6 Abdominal quadrants

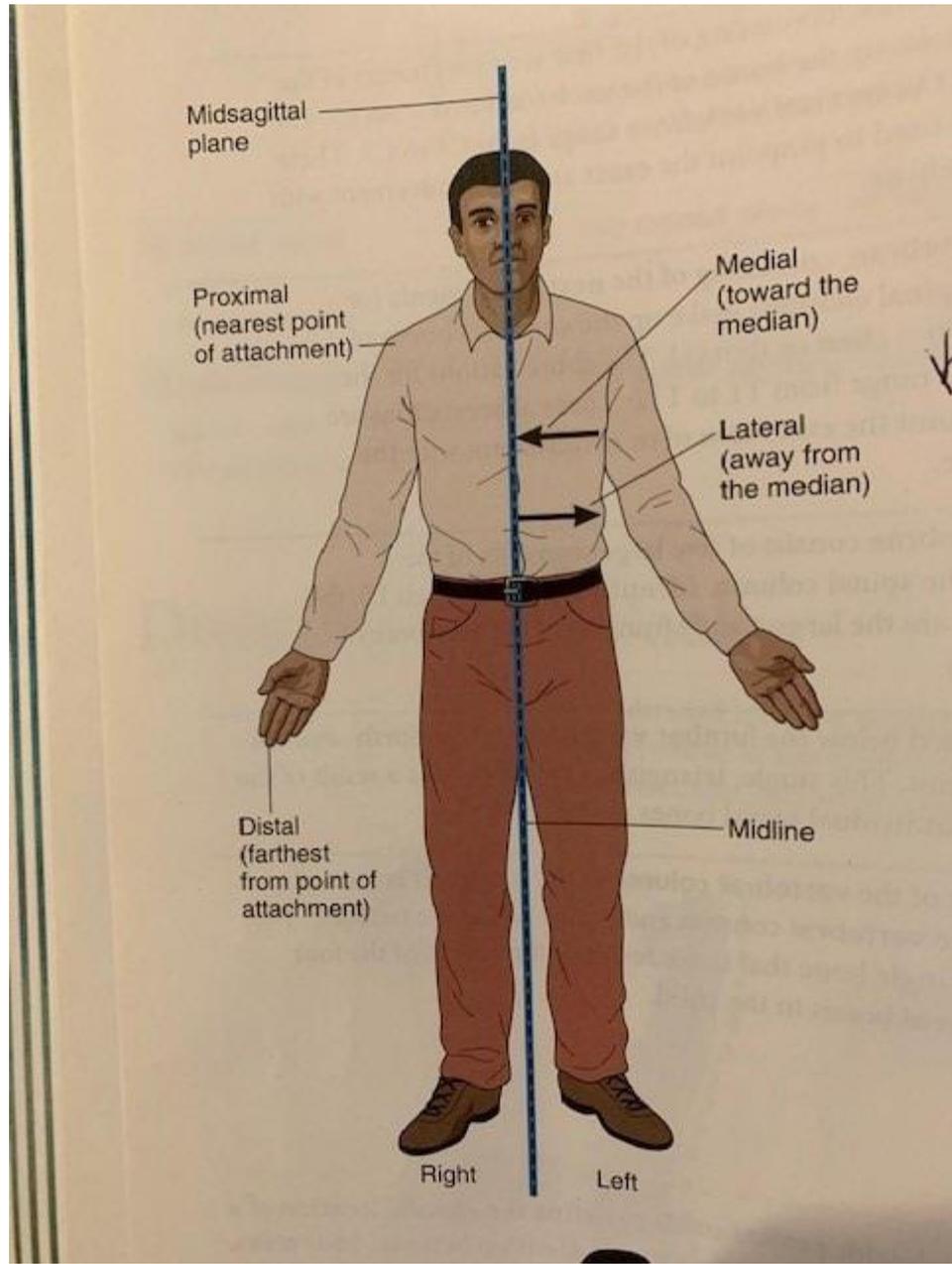

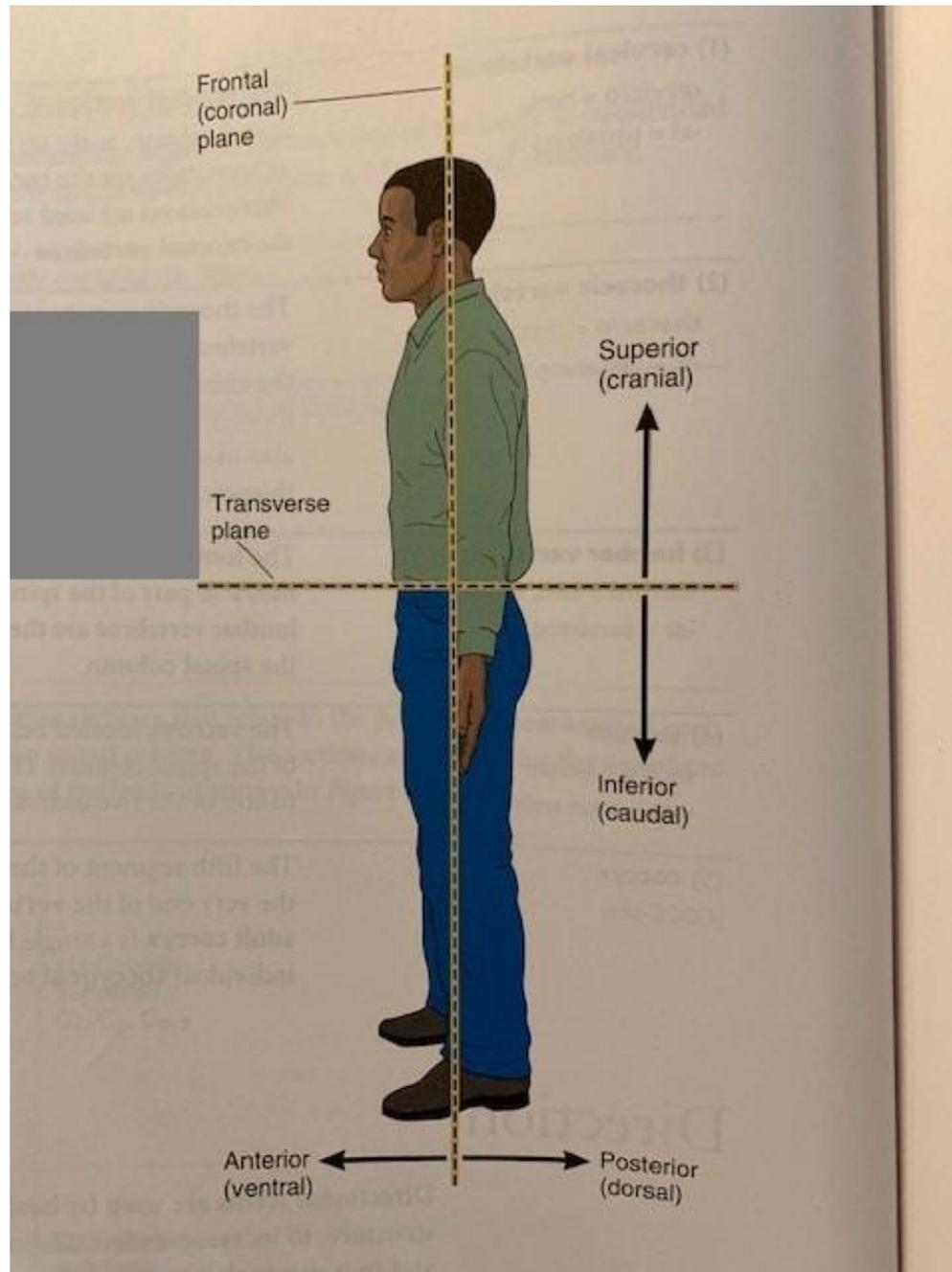

ABDOMINAL CAVITY



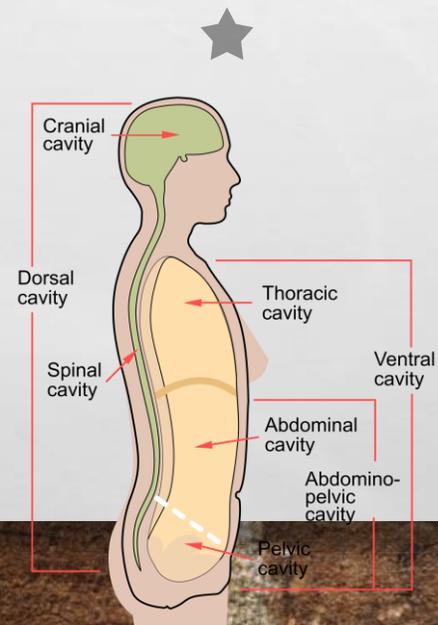

ABDOMINOPELVIC CAVITY



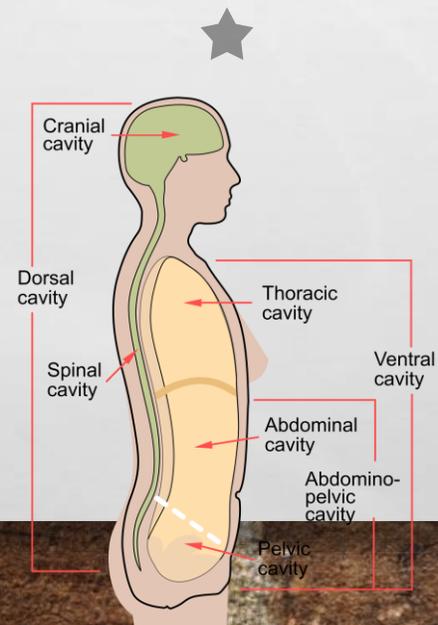

ANATOMICAL POSITION



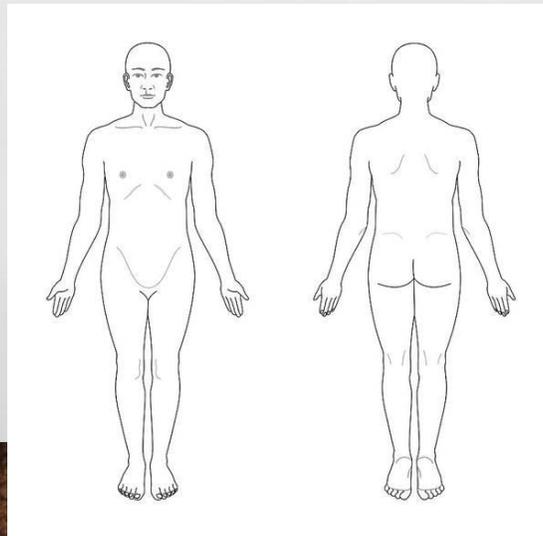

ANTERIOR



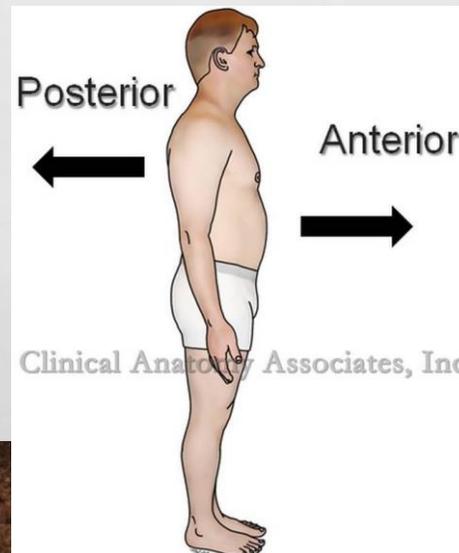

APLASIA

CAUDAL

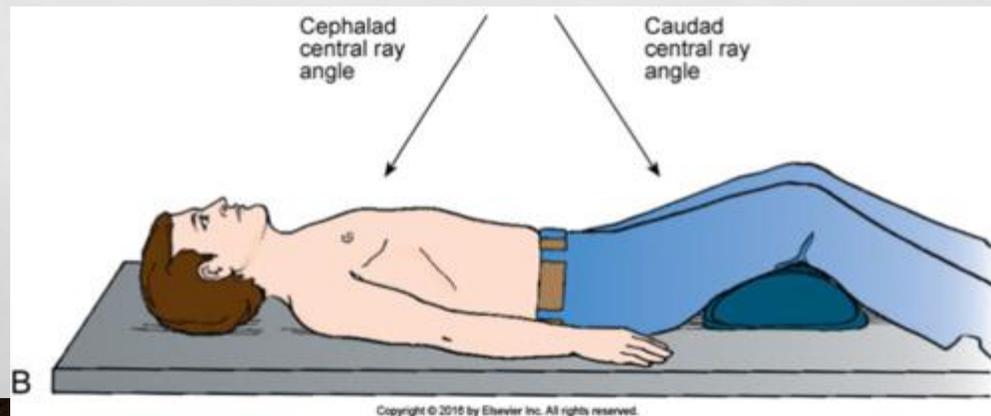

Copyright © 2016 by Elsevier Inc. All rights reserved.

CERVICAL VERTEBRAE



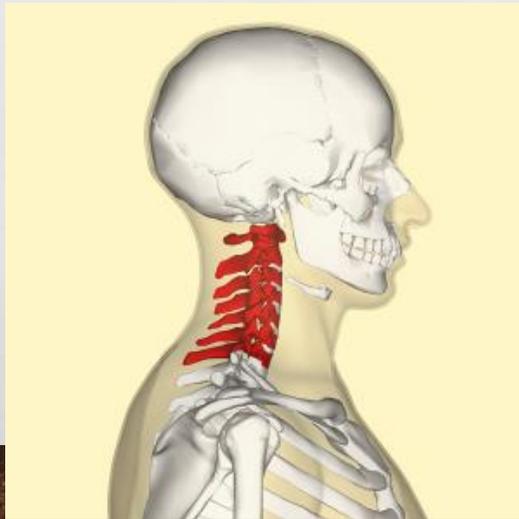

CRANIAL



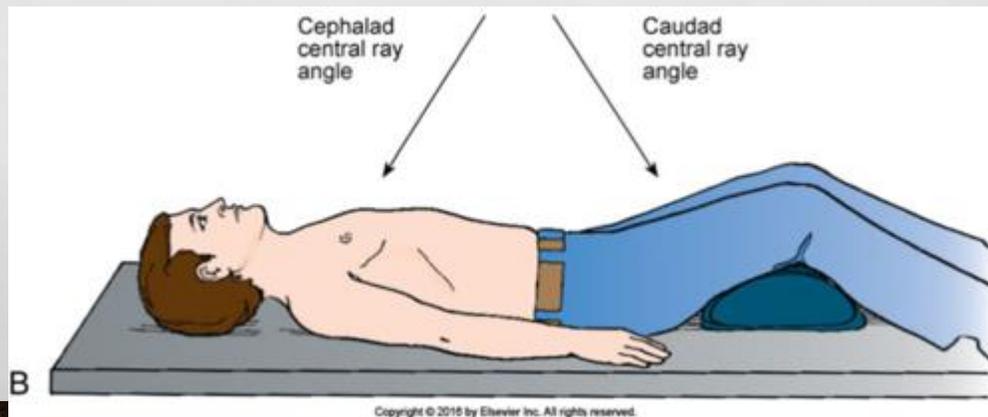

CRANIAL CAVITY



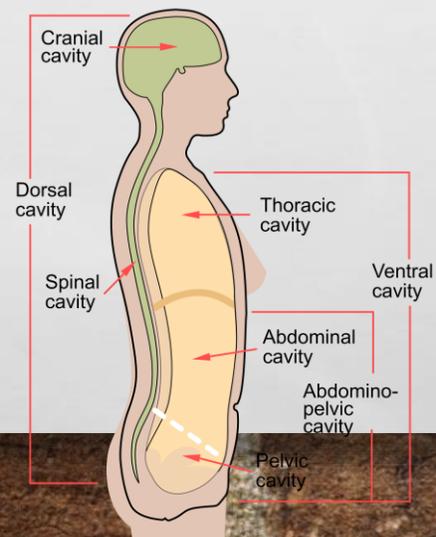

DEEP



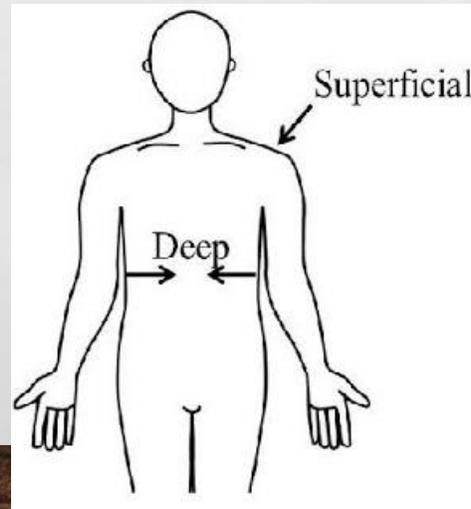

DISTAL



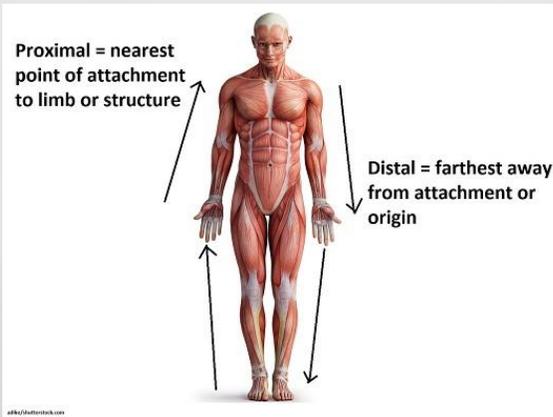

DORSAL



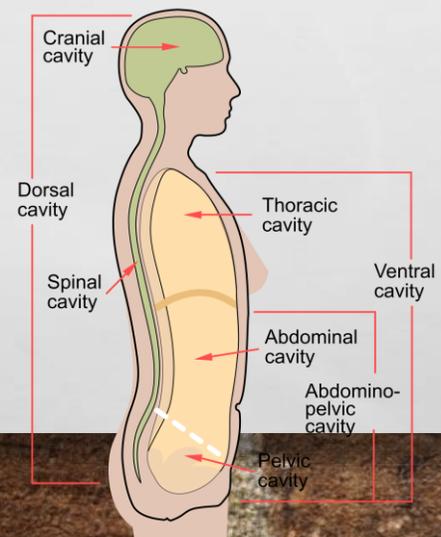

DORSUM



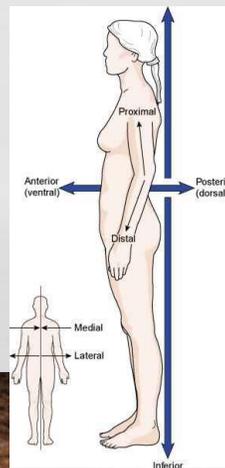

FRONTAL PLANE



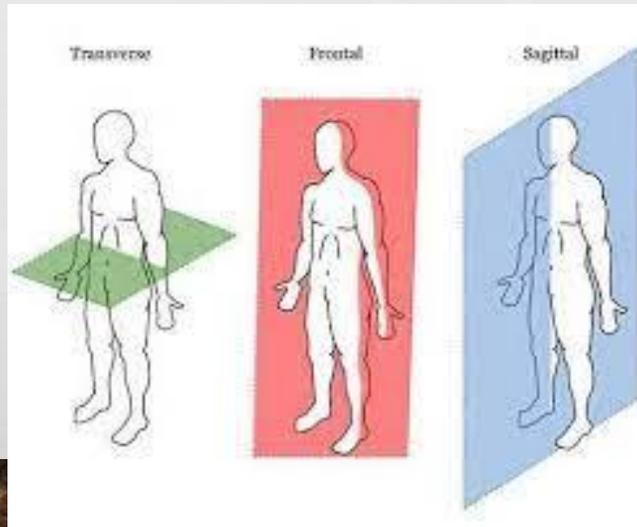

INFERIOR



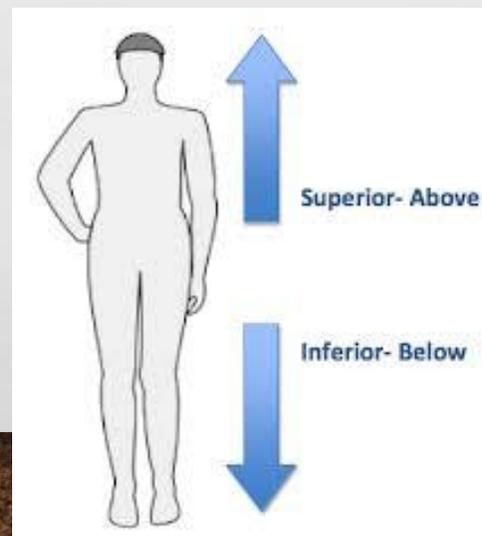

LATERAL



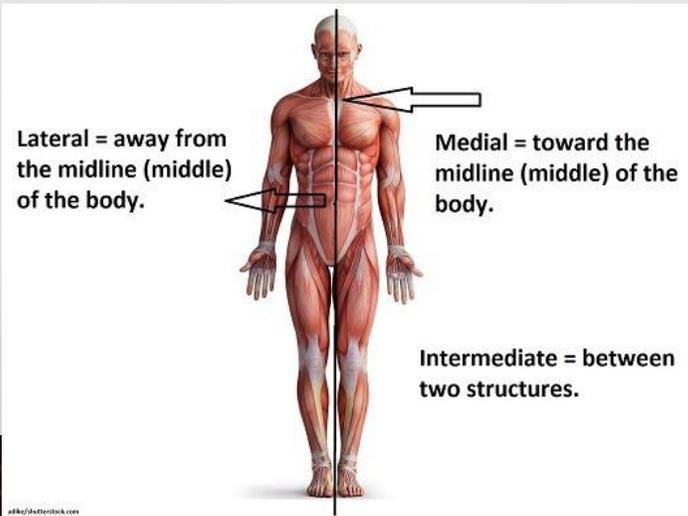

LUMBAR VERTEBRAE



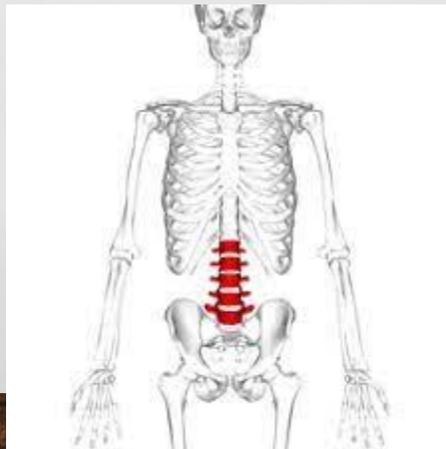

MEDIAL



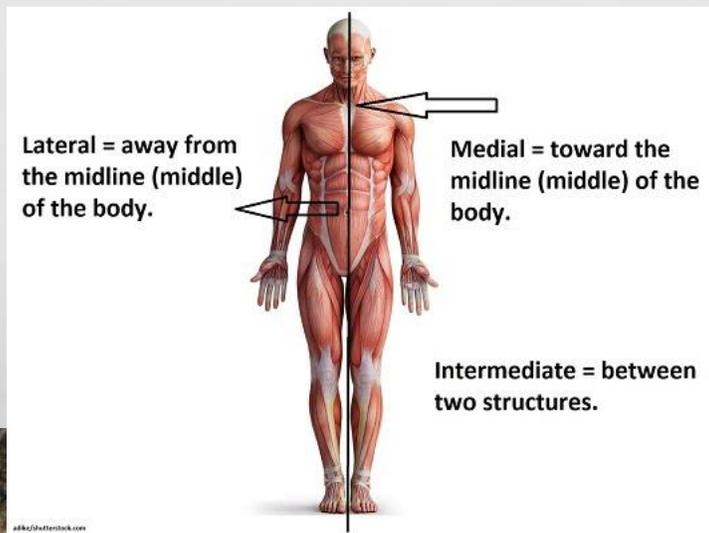

MEDIOLATERAL



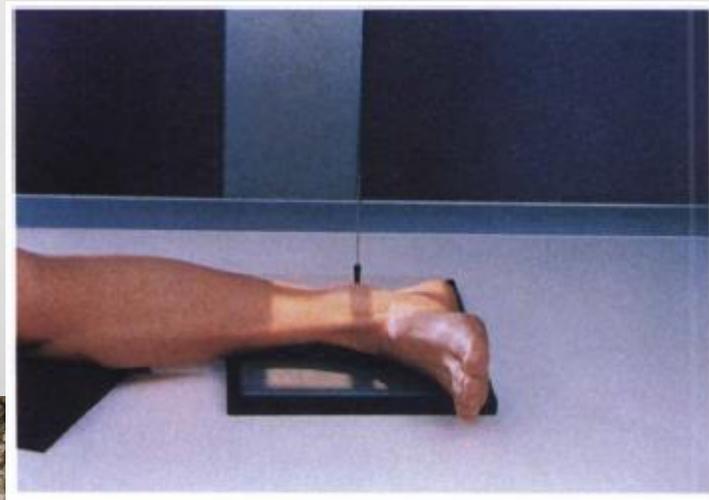

MIDLINE OF THE BODY



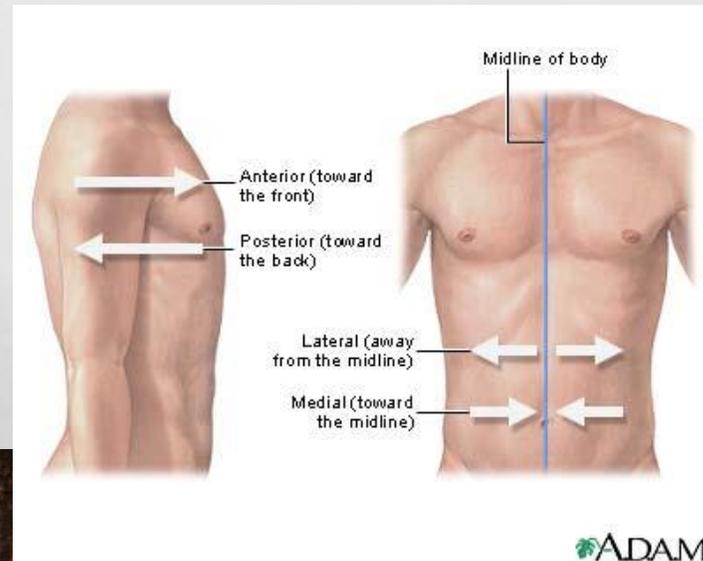

MIDSAGITTAL PLANE



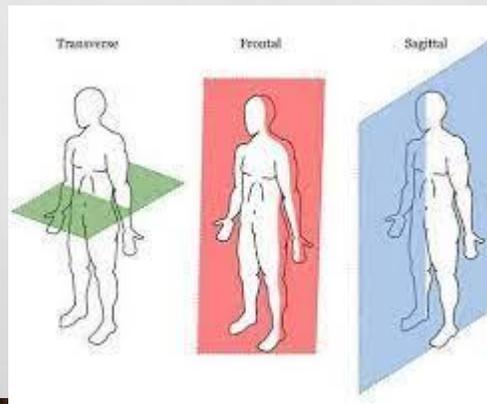

PERITONEUM



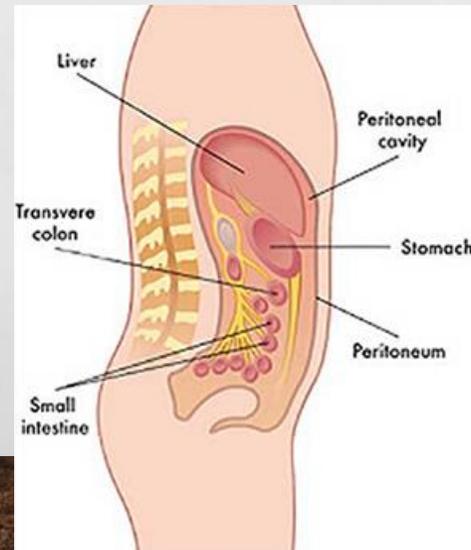

PLANE



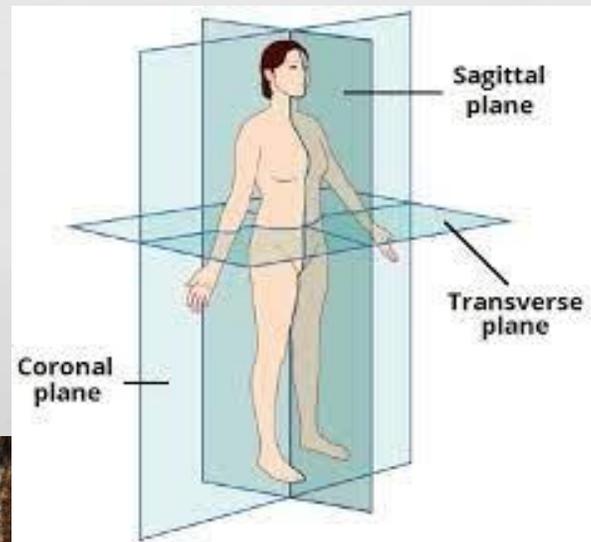

PLANTAR



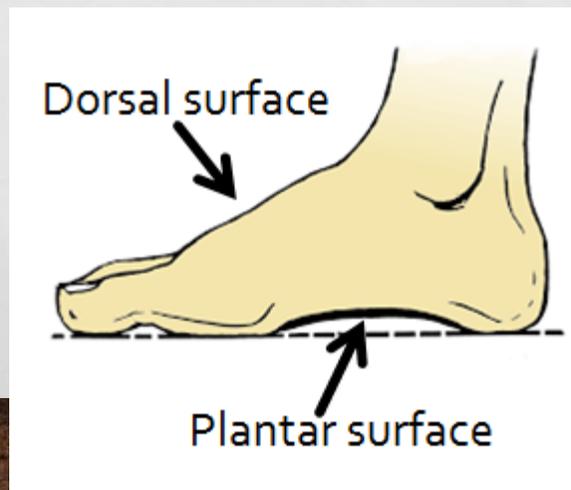

POSTERIOR



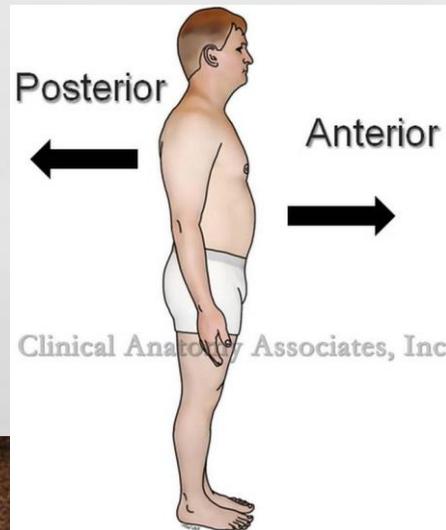

PRONATION



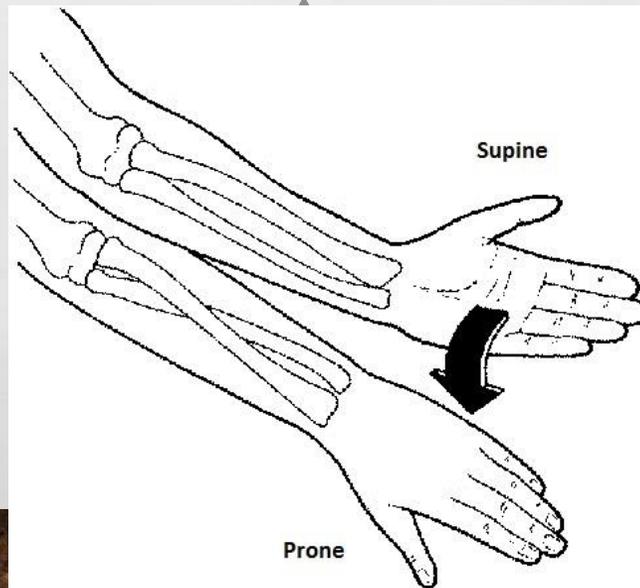

PRONE



Supine



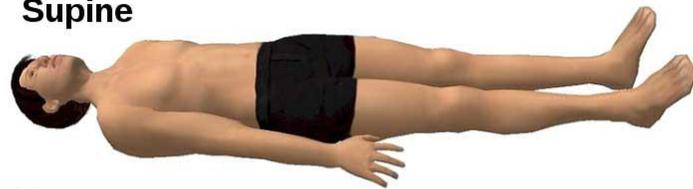

Prone



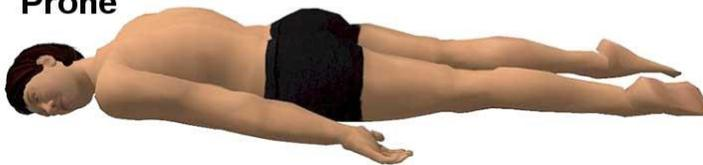

PROXIMAL



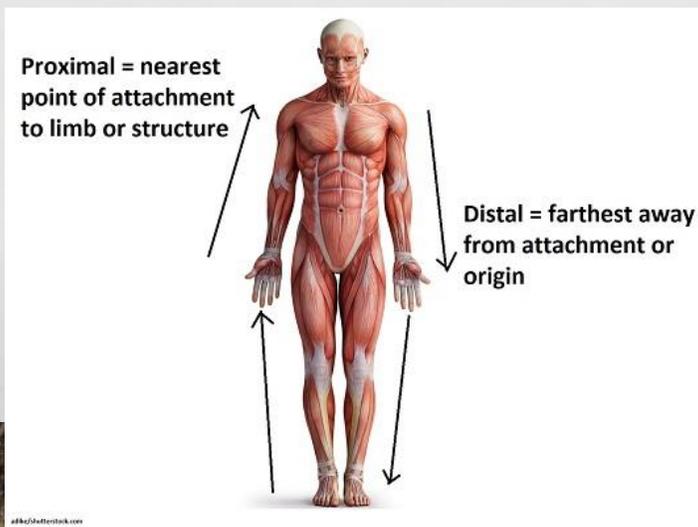

SPINAL CAVITY



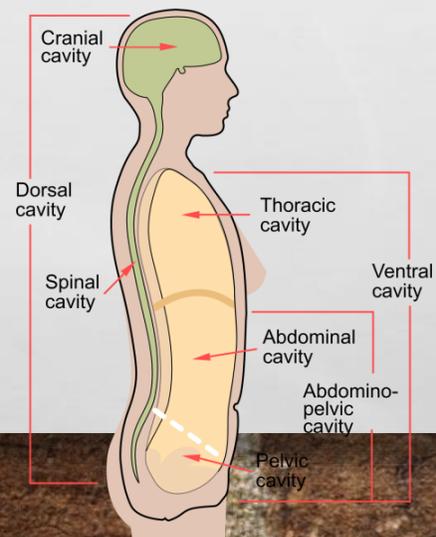

SUPERFICIAL



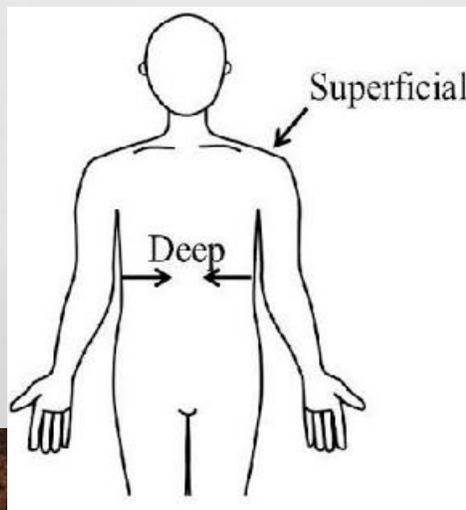

SUPERIOR



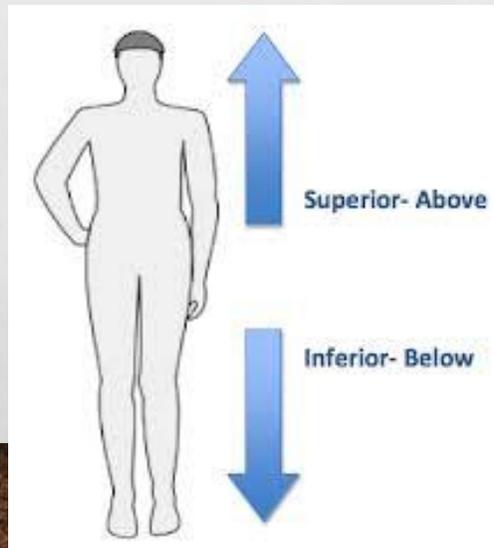

SUPINATION



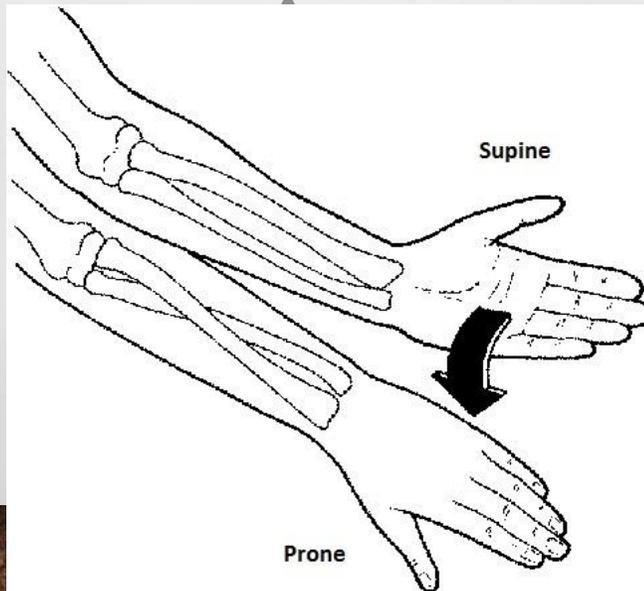

SUPINE



Supine



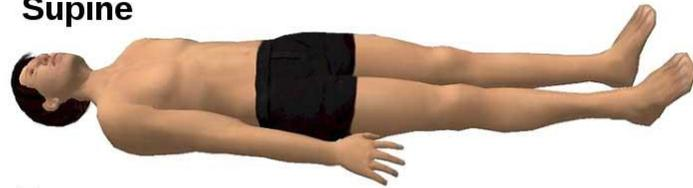

Prone



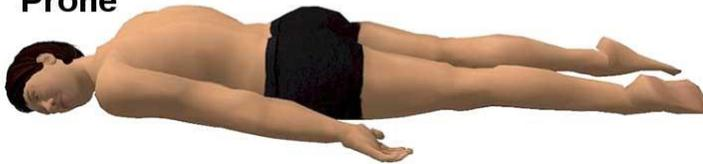

THORACIC CAVITY



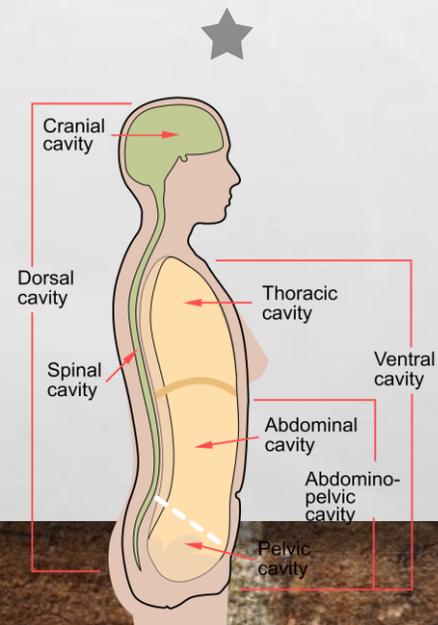

THORACIC VERTEBRAE



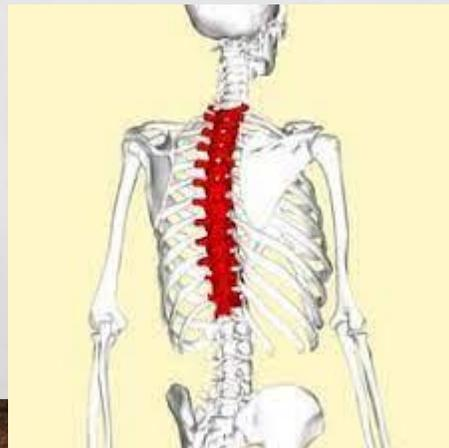

TRANSVERSE PLANE



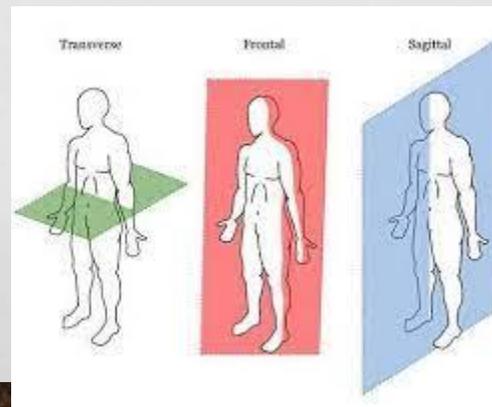

UMBILICUS



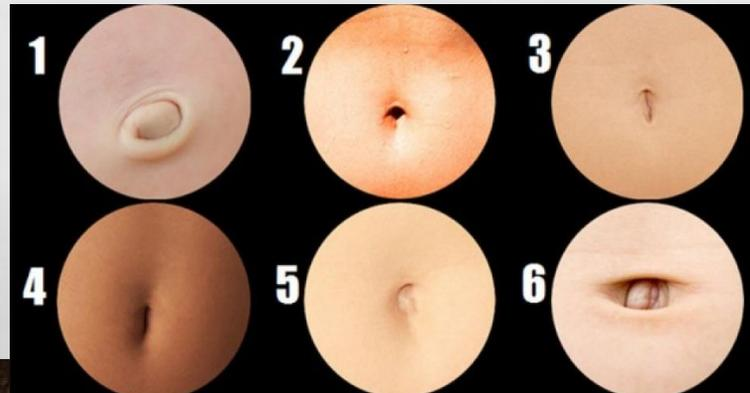

VENTRAL



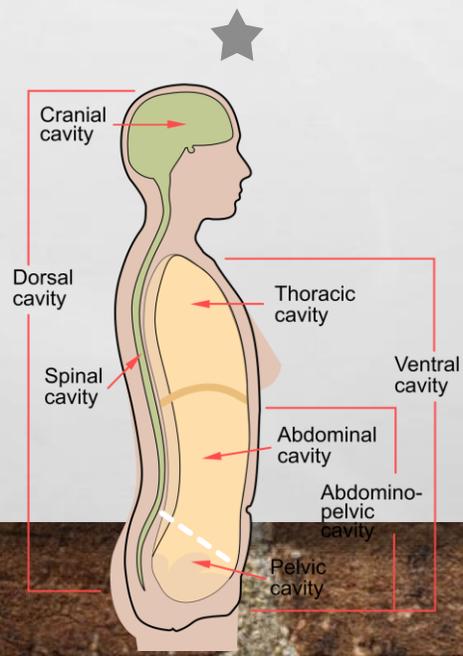

VISCERAL



ABBREVIATIONS

- **RUQ**
- **LUQ**
- **RLQ**
- **LLQ**

“

ADDITIONAL TERMS NOT IN TEXT

”

DECUBITUS



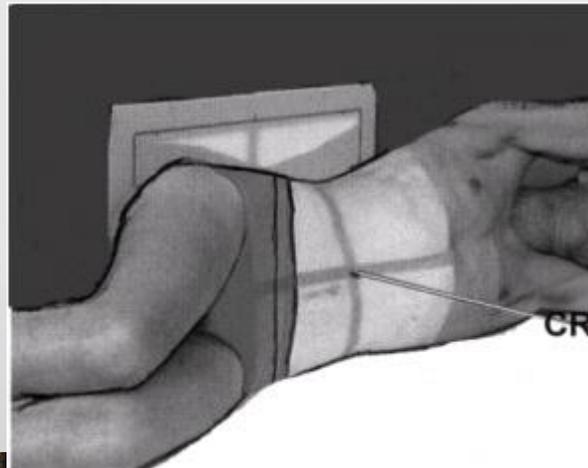

*AP abdomen left lateral decubitus position.
Image courtesy of Dr. Naveed Ahmad.*

OBLIQUE



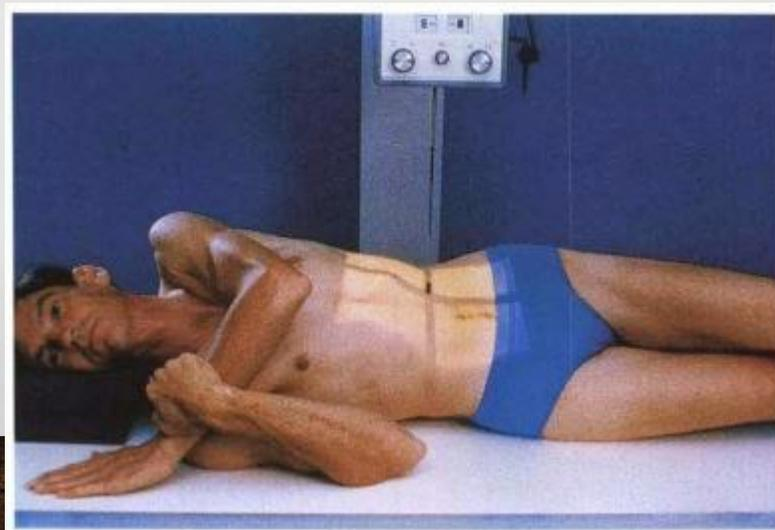

FOWLER'S

Fowler's Position

Head and torso raised between 45 and 60 degrees.



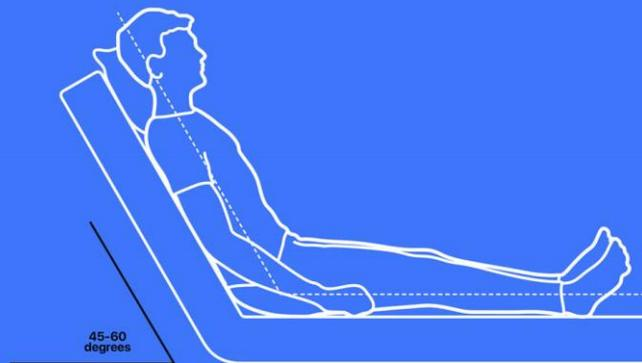

SEMI-FOWLER'S



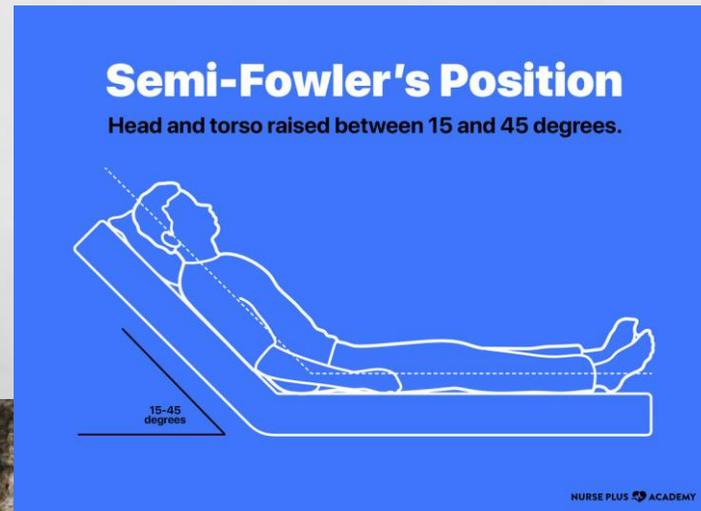

SIMS'



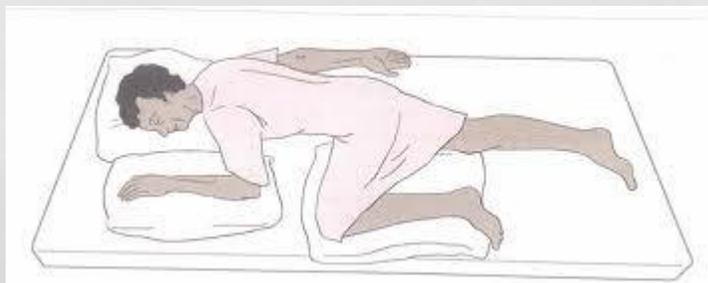

TRENDELENBURG



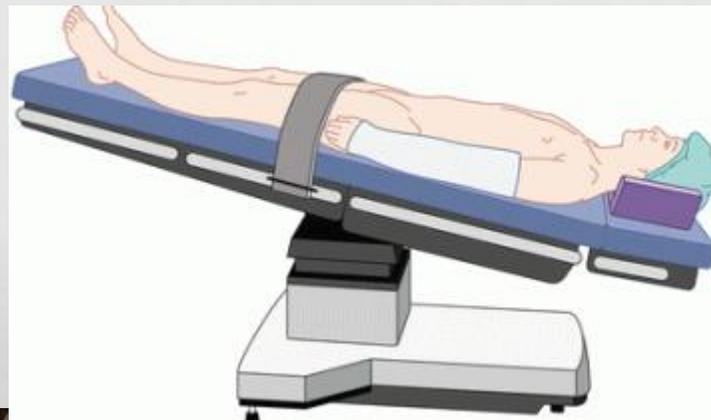

LITHOTOMY



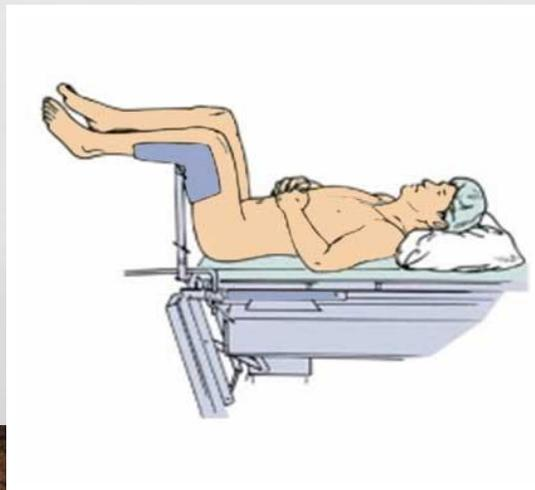

RECUMBENT



LONGITUDINAL PLANE



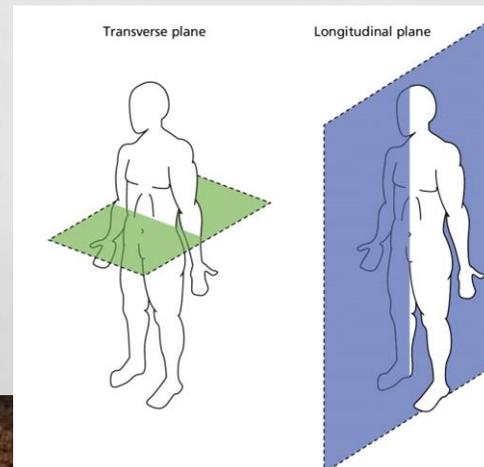

CORONAL PLANE



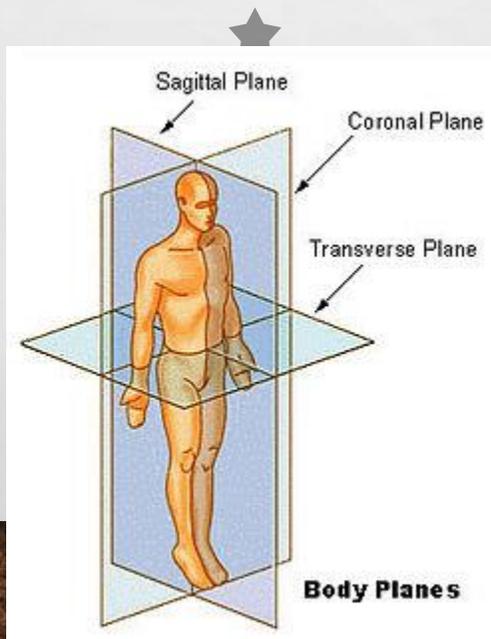

**PG. 87 & 93 HAVE
DIAGRAMS YOU CAN USE
TO TEST YOURSELF**

