

# NEUROLOGICAL DYSFUNCTION

Dr. Rexi Thomas  
Spring 2021

---

---

---

---

---

---

---

---

## Brain



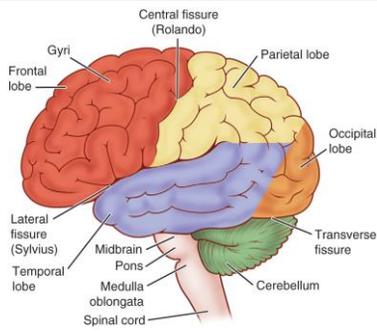

Wolters Kluwer

Copyright © 2018 Wolters Kluwer - All Rights Reserved

---

---

---

---

---

---

---

---

## Medial View of the Brain



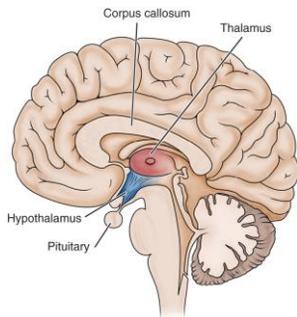

Wolters Kluwer

Copyright © 2018 Wolters Kluwer - All Rights Reserved

---

---

---

---

---

---

---

---

### Bones and Sutures of the Skull



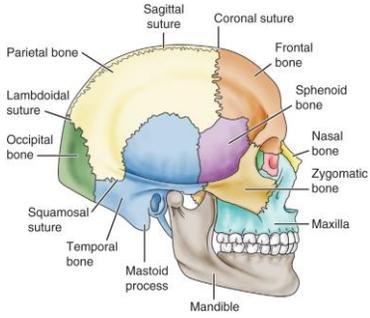

Wolters Kluwer

Copyright © 2018 Wolters Kluwer - All Rights Reserved

---

---

---

---

---

---

---

---

---

---

### Meninges and Related Structures



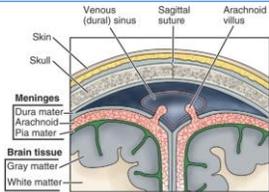

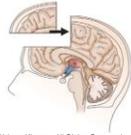

Wolters Kluwer

Copyright © 2018 Wolters Kluwer - All Rights Reserved

---

---

---

---

---

---

---

---

---

---

### Arterial Blood Supply of the Brain



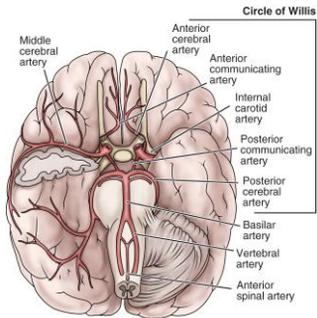

Wolters Kluwer

Copyright © 2018 Wolters Kluwer - All Rights Reserved

---

---

---

---

---

---

---

---

---

---

## Cranial Nerves



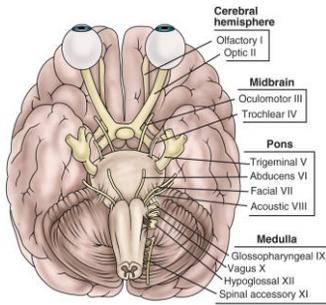

Wolters Kluwer

Copyright © 2018 Wolters Kluwer - All Rights Reserved

---

---

---

---

---

---

---

---

---

---

## Neuron



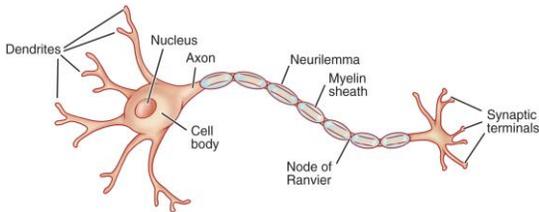

Wolters Kluwer

Copyright © 2018 Wolters Kluwer - All Rights Reserved

---

---

---

---

---

---

---

---

---

---

## Altered Level of Consciousness

- LOC
  - Confusion
  - Lethargy
  - Stupor
  - Coma
  - Akinetic mutism
  - Persistent vegetative state
  - Locked-in syndrome

---

---

---

---

---

---

---

---

---

---

### Assessment

- Verbal response and orientation
- Alertness
- Motor responses
- Respiratory status
- Eye signs
- Reflexes
- Postures



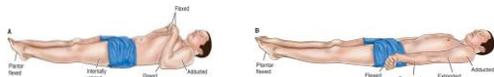

- Glasgow Coma Scale (GCS)

---

---

---

---

---

---

---

---

### Glasgow Coma Scale (GCS)

	1	2	3	4	5	6
Eye Response	Does not open	Opens in response to painful stimuli	Open in response to voice	Opens spontaneously		
Verbal Response	No sound	Incomprehensible sounds	Utters Inappropriate words	Confused	Oriented, converse normally	
Motor Response	No movement	Extension to painful stimuli-decerebrate	Abnormal flexion to painful stimuli-decorticate	Flexion/ withdrawal to painful stimuli	Localizes painful stimuli	Obeys commands

---

---

---

---

---

---

---

---

### Nursing Process- Nursing Dx

- Ineffective airway clearance
- Risk of injury
- Deficient fluid volume
- Impaired oral mucosa
- Risk for impaired skin integrity and impaired tissue integrity (cornea)
- Ineffective thermoregulation
- Impaired urinary elimination and bowel incontinence
- Disturbed sensory perception
- Interrupted family processes

---

---

---

---

---

---

---

---

### Complications

- Respiratory distress or failure
- Pneumonia
- Aspiration
- Pressure ulcer
- Deep vein thrombosis (DVT)
- Contractures

---

---

---

---

---

---

---

---

### Nursing Care

- Airway
- Protect from injury
- Skin integrity
- Fluid balance
- Absence of corneal irritation
- Thermoregulation
- Bowel & bladder
- Sensory stimulation & communication
- Family/ Support systems
- Prevent complications

---

---

---

---

---

---

---

---

### Increased Intracranial Pressure

- Monro-Kellie Hypothesis
- CCP (cerebral perfusion pressure)
- $CCP = MAP$  (mean arterial pressure) – ICP
- Normal CCP 70-100
- A CCP of less than 50 results in permanent neurologic damage



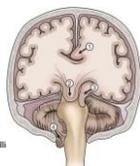

Wolters Kluwer/ Lippincott Williams

---

---

---

---

---

---

---

---

## Signs & Symptoms of ICP

- Early signs
- Late signs
- ICP monitoring
- Complications
  - Brainstem herniation
  - Cerebral edema
  - Diabetes Insipidous
  - SIADH
  - Infection




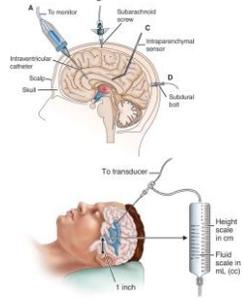

---

---

---

---

---

---

---

---

---

---

### Nursing Process: The Care of the Patient With Increased Intracranial Pressure—Diagnoses

- ❖ Ineffective airway clearance
- ❖ Ineffective breathing pattern
- ❖ Ineffective cerebral perfusion
- ❖ Deficient fluid volume related to fluid restriction
- ❖ Risk for infection related to ICP monitoring

---

---

---

---

---

---

---

---

---

---

Wolters Kluwer

Copyright © 2018 Wolters Kluwer - All Rights Reserved

### Nursing Process: The Care of the Patient With Increased Intracranial Pressure—Planning

- ❖ Major goals may include
  - Maintenance of patent airway
  - Normalization of respirations
  - Adequate cerebral tissue perfusion
  - Respirations
  - Fluid balance
  - Absence of infection
  - Absence of complications

---

---

---

---

---

---

---

---

---

---

Wolters Kluwer

Copyright © 2018 Wolters Kluwer - All Rights Reserved

## Management of ICP

- ICP monitoring
- Decrease cerebral edema
- Maintain cerebral perfusion
- CSF
- Fever
- Cerebral oxygenation
- Fluid balance
- Prevent Infection



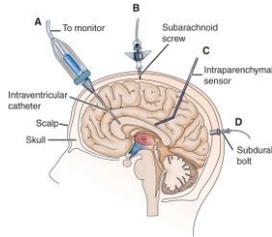

---

---

---

---

---

---

---

---

## Intracranial Surgery

- Craniotomy
- Craniectomy
- Cranioplasty
- Burr holes



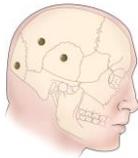

---

---

---

---

---

---

---

---

## Preoperative Care

- Diagnostic Tests
- Medications
  - Corticosteroids
  - Fluid restrictions
  - Hyperosmotic
  - Diuretics
  - Antibiotics
  - Diazepam
- Neuro assessment
- Support

---

---

---

---

---

---

---

---

### Postoperative Care

- ↓ cerebral edema
- Pain management
- Prevent seizures
- ICP monitoring
- Neuro assessment
- Cerebral perfusion
- Prevent complications
- Other assessments/ interventions

---

---

---

---

---

---

---

---

### Collaborative Problems and Potential Complications

- ❖ Increased ICP
- ❖ Bleeding and hypovolemic shock
- ❖ Fluid and electrolyte disturbances
- ❖ Infection
- ❖ CSF leak
- ❖ Seizures

---

---

---

---

---

---

---

---

### Nursing Process: The Care of the Patient Undergoing Intracranial Surgery—Planning

- ❖ Major goals may include
  - Improved tissue perfusion
  - Adequate thermoregulation
  - Normal ventilation and gas exchange
  - Ability to cope with sensory deprivation
  - Adaptation to changes in body image
  - Absence of complications

---

---

---

---

---

---

---

---

### Question

What sign or symptom is not an indication of CSF leakage?

- A. Patient complains of a salty taste in the mouth
- B. Patient complains of postnasal drip
- C. Clear fluid draining from nose
- D. Altered LOC

Wolters Kluwer

Copyright © 2018 Wolters Kluwer - All Rights Reserved

---

---

---

---

---

---

---

---

### Seizures

❖ Abnormal episodes of motor, sensory, autonomic, or psychic activity (or a combination of these) resulting from a sudden, abnormal, uncontrolled electrical discharge from cerebral neurons

❖ Classification of seizures

- Focal: originates in one hemisphere
- Generalized: occur and engage bilaterally
- Unknown: epilepsy spasms
- "Provoked" related to acute, reversible condition

Wolters Kluwer

Copyright © 2018 Wolters Kluwer - All Rights Reserved

---

---

---

---

---

---

---

---

### Seizures

#### • Etiologies

- Cerebrovascular disease
- Hypoxemia
- Fever (childhood)
- Head injury
- Hypertension
- Central nervous system infections
- Metabolic and toxic conditions
- Brain tumor
- Drug and alcohol withdrawal
- Allergies

---

---

---

---

---

---

---

---

---

### Seizure

- S/S
- Nursing care
- Diagnostics
  - CT/MRI
  - EEG
  - Labs
- Post seizure care

---

---

---

---

---

---

---

---

---

### Epilepsy

- Prevention
- Medications
  - tegretol, klonopin, zarontin, felbatol, neurontin, lamictal, keppra, trileptal, luminal, dilantin, mysolins, gabitril, topamax, depakote, zonegran
- Surgery
  
- Status epilepticus

---

---

---

---

---

---

---

---

---

### Headaches

- Primary
- Secondary
- Types
  - Migraine- prodrome, aura, headache, recovery
  - Tension
  - Cluster
  - Cranial arteritis
- Diagnostics
- Preventions
- Treatment/ Management

---

---

---

---

---

---

---

---

## Diagnostic Tests

---

- ❖ Computed tomography (CT)
- ❖ Positron emission tomography (PET)
- ❖ Single photon emission computed tomography (SPECT)
- ❖ Magnetic resonance imaging (MRI)
- ❖ Cerebral angiography
- ❖ Myelography
- ❖ Noninvasive carotid flow studies
- ❖ Transcranial Doppler
- ❖ Electroencephalography (EEG)
- ❖ Electromyography (EMG)
- ❖ Nerve conduction studies, evoked potential studies
- ❖ Lumbar puncture, Queckenstedt test, and analysis of cerebrospinal fluid

---

---

---

---

---

---

---

---