



Operative Vaginal Delivery

Click the next button to continue...



Copyright © 2019 Shelly Betancourt and Michelle Becher

All rights reserved. No part of this publication may be reproduced, distributed, or transmitted in any form or by any means, including photocopying, recording, or other electronic or mechanical methods, without the prior written permission of the publisher, except in the case of brief quotations embodied in critical reviews and certain other noncommercial uses permitted by copyright law. For permission requests, write to the publisher at the address below.

Maternal 911 Education Systems, LLC
475 West Center St.
Ithaca, MI 48847
www.maternal911.com



Maternal 911 and Maternal 911 in Action contains information designed as an educational resource to aid practitioners in providing obstetric care and the use of this information is voluntary. This information should not be considered as inclusive of all proper treatments or methods of care or as a statement of the standard of care. It is not intended to substitute for the independent professional judgement. Maternal 911 reviews the publication regularly, but may not reflect the most recent evidence.

Maternal 911 makes every effort to present accurate and reliable information. The Maternal 911 and Maternal 911 in Action are publications provided 'as is' without any warranty of accuracy, reliability or otherwise, either express or implied. Maternal 911 does not guarantee, warrant or endorse the products or services of any firm, organization or person. Neither co-founder nor any officers, directors, members, employees, participants or agents will be liable for any loss, damage or claim with respect to liabilities, including direct, special, indirect, or consequential damages, incurred in connection with this publication or reliance on the information presented.

Data from completing the modules may be used in research and publications with privacy maintained.



Course Description:

Operative vaginal birth is the use of forceps or a vacuum device to assist with a vaginal delivery. The laboring woman may or may not push during the assistance. The health care provider will learn when an operative device is used and how it will be selected. The health care provider will be aware of the risks and benefits of use and complications that may occur to mother and fetus. This education course will keep maternal and fetal safety a priority.

Approximate Time to Complete: 55 minutes



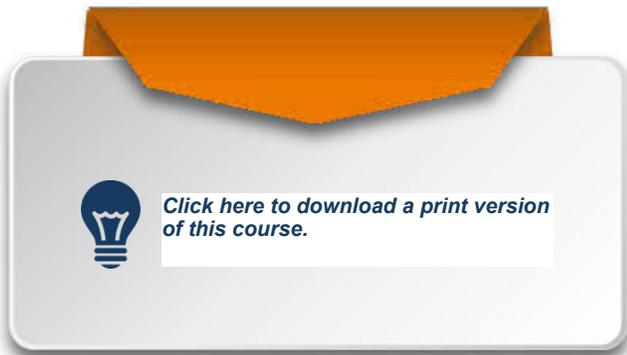

Introduction



By the end of the module, participant will be able to:

- Help the participant develop sound critical judgment in the delivery of health care in a setting when an operative vaginal birth occurs.
- Equipment and supplies needed when an operative vaginal birth occurs will be readily available
- Enable participant to develop, implement, and evaluate health care delivery in a practice setting prior to an actual event. This will allow for early recognition of an actual event.
- Enhance participant's ability to put knowledge into active health care delivery. This will allow for rapid implementation of the necessary steps needed to assist with an operative vaginal birth.
- Prepare participant to address issues and implement changes in the health care setting as necessary to ensure a safe environment. Equipment and supplies needed when an operative vaginal birth occurs will be available.

Objectives



- Introduction
 - Definition
 - Occurrence
 - Risk Factors
 - Vacuum Assisted Birth Risks - Maternal
 - Vacuum Assisted Birth Risks - Fetal
 - Forceps Assisted Birth Risks - Maternal
- Planning and Prevention
 - Planning and Prevention
- Vacuum or Forceps Use
 - Indications for Vacuum or Forceps Use
 - Informed Consent
 - Vacuum Cups
 - Types of Vacuums
 - Contraindications
 - First Steps
 - Forceps
- Management and Treatment
 - Vacuum Delivery
 - Repeat Assessment
 - Guidelines from Professional Organizations
- Complications
 - Complications



Operative Vaginal Delivery

To expedite or achieve a safe vaginal delivery, for maternal or fetal indications, an operative vaginal delivery may be considered [11].

The health care provider uses the instrument to extract the fetus, using traction, during a contraction with or without maternal pushing efforts.

The provider is not pulling the fetus but guiding with this traction to assist the woman.

- In 2017, 3.1% of all deliveries in the United States were operative vaginal births [2].
- The rate of vacuum assisted births is 2.6 percent of vaginal births and forceps deliveries 0.5 percent of vaginal births [4]. Overall, 80 percent of operative vaginal deliveries in the United States are vacuum extraction [2].
- In another review, evaluation of operative delivery rates declined from 1.6 to 0.3 percent while the cesarean rate doubled to reach 14.4 percent in the prospective study of low and middle income countries [37].
- Overall, the rates vary worldwide and are associated with local practice and availability of trained professionals [1].

- In a systematic review of randomized trials, nine percent of forceps deliveries and 14 percent of vacuum deliveries failed [14].
- There is however; suggestion that evidence-based guidelines (EBG) are inadequate or randomly applied or techniques in use of vacuum or forceps are declining in some regions [4].
- In the United States, the lowest vacuum rate is in the South, the lowest forceps rate is in the Northeast, and the highest rates for both forceps and vacuum-assisted deliveries is in the Midwest [4].

- An assessment of the pelvis is necessary to evaluate for cephalopelvic disproportion (CPD) in every pregnant woman. Instrumental vaginal delivery is contraindicated when fetal-pelvic disproportion is suspected.
 - With this exam the position or attitude of the fetal head must be assessed and fetal station.
 - This can be accomplished abdominally and with a pelvic exam.
- Variables associated with failure rates include occiput posterior (OP) presentation and macrosomia so the pelvic exam is important for decision making regarding delivery [5, 38-44].
- Other situations considered to have an association with operative vaginal delivery failure rate include:
 - Nulliparity
 - Higher station
 - Extreme molding of the fetal head
 - Maternal obesity
 - Abnormal labor progress



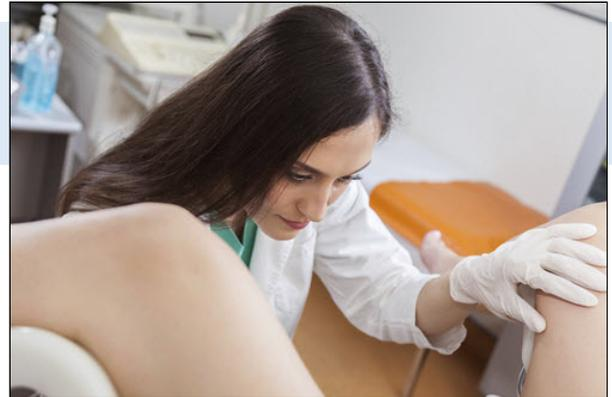

- In every situation, prior to initiation, risks and benefits related to the use of either instrument over the other for mother and fetus and risk of not using the instrument and her having a cesarean section (c/s) delivery must be considered and explained.
- The success or failure of the operative vaginal birth cannot exactly be predicted by pre-procedural risk factors [6].
- The skilled provider must select ONE instrument to facilitate a successful vaginal birth to prevent complications [6].
 - The American College of Obstetricians and Gynecologists (ACOG) recommends against performing sequential attempts at operative vaginal delivery using different instruments because of increased risk for maternal and/or fetal injury [11].



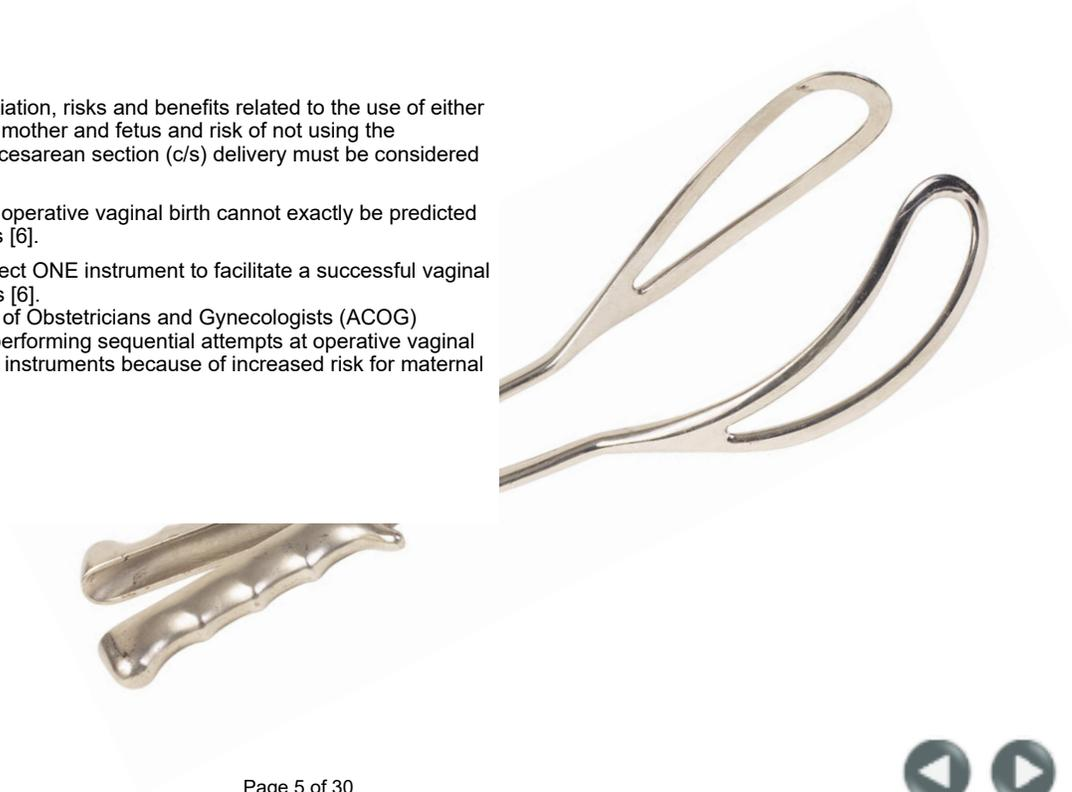

- Hematoma of the vulva and vagina, lower genital tract lacerations, urinary tract injury, and injury to the anal sphincter can occur [17-22, 45-48].
 - Hematoma and/or lacerations can be prevented by verifying the placement of the vacuum cup, ensuring the instrument does not entrap maternal soft tissue, use proper technique to prevent pop off of the cup, controlling descent of the fetal head, and controlling delivery over the perineum.
- There is increased risk of maternal trauma when the fetus is in OP position when operative vaginal delivery is performed [50-52].
 - OP position especially increases the risk for third-/fourth-degree perineal lacerations [46, 49].



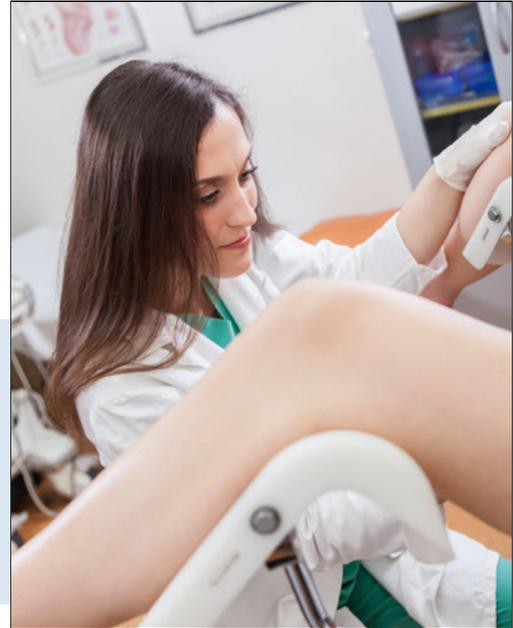

- Life-threatening complications can occur with vacuum-assisted deliveries when there is torsion or traction by the vacuum cup [53].
- Hematoma and/or lacerations can occur to the fetal scalp.
 - This can be prevented by verifying correct placement of the vacuum cup, avoiding excessive pressure or rotating motions, and monitoring traction time.
 - Some experts suggest abandoning the procedure if delivery has not occurred within 15 to 20 minutes or after three pulls. Another review indicates durations greater than 12 minutes had the strongest association with both adverse neonatal outcomes and failed operative deliveries.
- Fetal subgaleal hemorrhage, intracranial bleeding, and other cerebral injuries are a focus in studies when assisted vaginal birth (AVB) has been performed.
- Fetal lacerations, cephalohematoma, retinal hemorrhage, and rarely death can occur with use of a vacuum to assist with birth [9].
- Continued fetal evaluation following birth is necessary to monitor for symptoms associated with these conditions by monitoring for enlargement of the head circumference, hypovolemia, hyperbilirubinemia, and retinal hemorrhage [7,8].

- Forceps delivery has a higher risk of maternal injury. There is uncertainty which procedure is safer for the fetus [14].
- Higher risk of maternal genital trauma has been noted in randomized trials when comparing forceps versus vacuum extraction [14].
- Mid-forceps and rotational operations are associated with major risk factors for serious maternal trauma including bladder injury, ureteral lacerations, ureteral transections, and uterine rupture [54].
- Mid-pelvic deliveries carrier a higher risk of maternal morbidity and mortality compared to a cesarean delivery [55].
- It is important for the provider to evaluate case-by-case the risks and benefits of mid-pelvic operative delivery versus cesarean delivery.



Forceps Assisted Birth Risks - Maternal

- Fetal complications with a forceps delivery may include any of the following; skull fracture, facial nerve injury, lipid necrosis, retinal hemorrhage, subgaleal hemorrhage, intracranial hemorrhage, external ocular trauma, skin markings and lacerations, and rarely death [9, 10, 26, 36]
- Facial injuries including palsies and depressed skull fractures are more common with use of forceps than the vacuum extractor [10, 29].
 - Facial injury was five times more likely to occur with forceps than vacuum use in a meta-analysis of randomized trial review [14].

- An operative vaginal birth may be considered when the likelihood of success is present. If safety is a concern, cesarean delivery is the better option.
- The health care provider must have the appropriate training, experience, and ability to use the selected instrument.
- Appropriately skilled personnel are in attendance to provide ongoing care to the mother during the procedure and personnel should be present to provide neonatal resuscitation to the fetus following delivery.



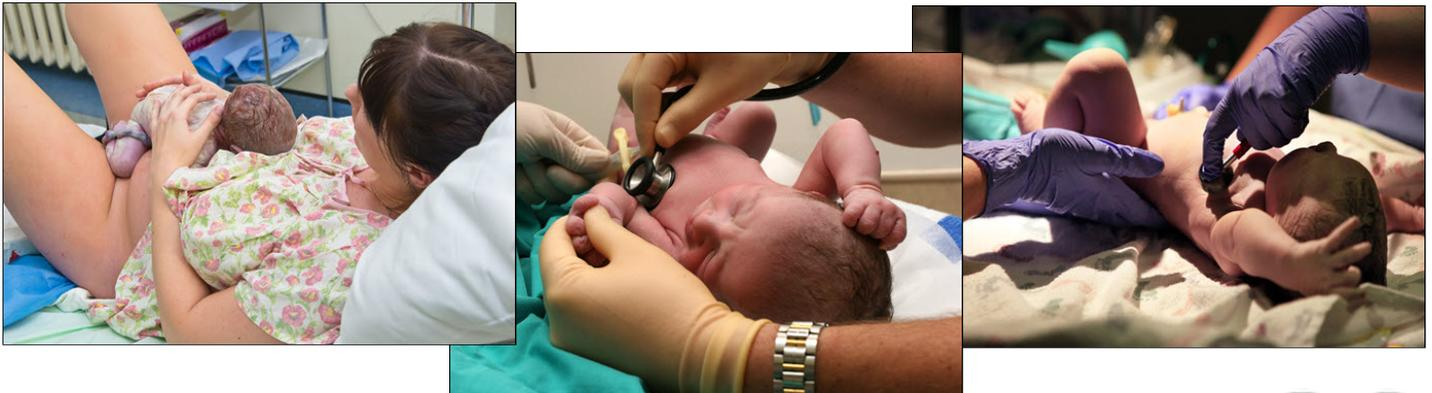

Advantages to the use of the forceps by the skilled provider [9];

- Less likely to become detached from the fetal head
- Has a higher success rate than a vacuum
- Are unlikely to detach from the fetal head
- Can be used on premature fetuses less than 34 weeks gestation
- Can be used for rotation
- With proper placement causes less trauma to the fetal head in regards to cephalohematoma, retinal hemorrhage, and does not cause bleeding from scalp sampling or fetal scale electrode (FSE) sites.

Advantages to the use of the vacuum by a skilled provider

- Easy to apply
- Less force of the fetal head
- Decreased analgesia for the woman
- Less soft tissue trauma for the woman.
- A vacuum device cannot be used to rotate the fetus so cannot be the selected instrument if this maneuver is desired.

Forceps Delivery



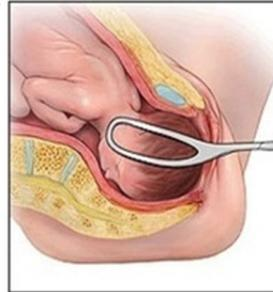

Vacuum Extraction Delivery



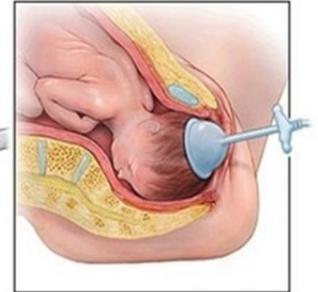

- Criteria for use of a vacuum or forceps must be well thought prior to initiation.
- ACOG practice bulletin identified indications for operative vaginal delivery; vacuum and forceps, is not absolute and c/s delivery is an appropriate option in certain situations [11].



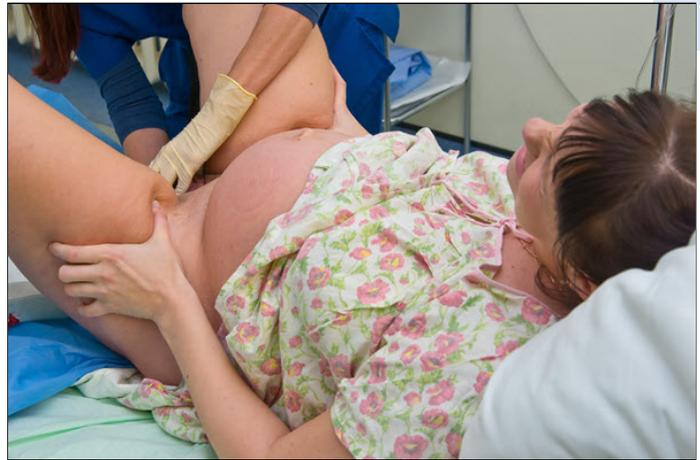

Indications for Vacuum or Forceps Use

- Nonreassuring fetal status, per fetal heart rate (FHR) tracing, that is suspicious of immediate or potential fetal compromise.
 - This may be present with a placenta abruption. Operative vaginal delivery may expedite the delivery if criteria are appropriate for vacuum or forceps use; otherwise, a c/s delivery may be more effective and safer.
- Maternal cerebral vascular disease (CVD), cardiac or neurological, or cystic lung disease where Valsalva maneuver is contraindicated.
- Inadequate progress of labor or lack of effective pushing technique by the mother.
- A prolonged second stage of labor for a nulliparous woman with epidural anesthesia is defined as no descent or rotation following > 4 hours. Prolonged second stage for a nulliparous woman without an epidural is > 3 hours [12, 56].
- A multiparous woman is considered to have a prolonged second stage of labor if no descent or rotation after > 3 hours with epidural anesthesia and without epidural anesthesia > 2 hours [12, 56].

- It is very important to have informed consent prior to using an instrument to facilitate a vaginal birth.
- This must include the risks and benefits of the instruments use and the understanding that an immediate c/s may be necessary if complications to mother and/or fetus arise.
- Following informed consent, the health care provider must perform a repeat assessment.



Vacuum-assisted Delivery

Vacuum Cups

- May be soft or rigid
- May be bell or mushroom or "M" shaped
- Sizes vary by manufacturer
- Any size may be used for late preterm or term fetus that meets criteria for vacuum assisted delivery
- Numerous trials have compared the soft versus rigid cups. A Cochran analysis of data included nine trials of 1375 women and noted the soft cups more frequently failed to achieve vaginal delivery, but caused less scalp injury than rigid cups, but no difference in terms of maternal injury [33].



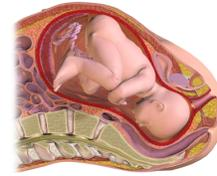

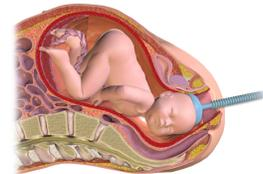

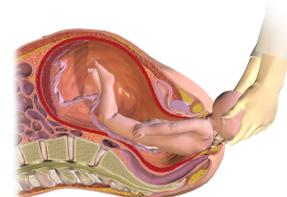

Soft Vacuum Cups

- The soft cup is more appropriate for an uncomplicated delivery.



[Click here to view images and more information on soft cup vacuums.](#)

Rigid Vacuum Cups

- Rigid vacuums are made of metal or a firm plastic, is mushroom-shaped, and vary from 40 to 60 mm in diameter.
- A suction device is attached to the cup via a peripherally located vacuum port.
- This type of cup is to be considered for a more difficult delivery such as OP, a transverse lie, and the more difficult occiput anterior (OA) deliveries [14].
- Vacuum cups can be disposable or reusable.
- This rigid device is less likely to become detached.



[Click here to view images comparing soft and rigid vacuum cup.](#)



Contraindication to Vacuum Use

- Fetal position other than vertex, brow, or face presentation
- Gestation less than 34 weeks
- Extreme prematurity increases the occurrence of intraventricular hemorrhage
- Need for fetal rotation
- Contraindication for a vaginal delivery
- Fetal conditions
- Bleeding disorders including;
 - Hemophilia
 - Alloimmune thrombocytopenia
 - von Willebrand's disease
 - Demineralization disorder
 - Osteogenesis imperfecta
- Fetal scalp electrode (FSE) sampling or numerous attempts to place a FSE may increase the risk of fetal cephalohematoma or bleeding from the sites.
- Unknown fetal position
- Suspected fetal-pelvic disproportion

Contraindication to Forceps Use

- Contraindication for a vaginal delivery
- Fetal conditions
- Bleeding disorders including;
 - Hemophilia
 - Alloimmune thrombocytopenia
 - von Willebrand's disease
 - Demineralization disorder
 - Osteogenesis imperfecta
- Fetal scalp sampling or numerous attempts to place a FSE may increase the risk of fetal cephalohematoma or bleeding from the sites.
- Extreme fetal prematurity
- Unknown fetal position
- Suspected fetal-pelvic disproportion

- Forceps may be considered for rotation of the fetal head when in a cephalic presentation or used to assist in the delivery of the after coming head during a breech delivery.
- Forceps are not to be applied if the cervix is not completely dilated or the fetal presenting part is not engaged [11, 34].

Outlet Forceps

Low Forceps



Click each type of forceps to learn more.

Midforceps

The type and placement of forceps will be determined based on maternal and fetal factors.

Correct placement is important to prevent both maternal and fetal injury.



Click the titles on the right to view additional images.

Types of Forceps

Placement of Forceps 1

Placement of Forceps 2



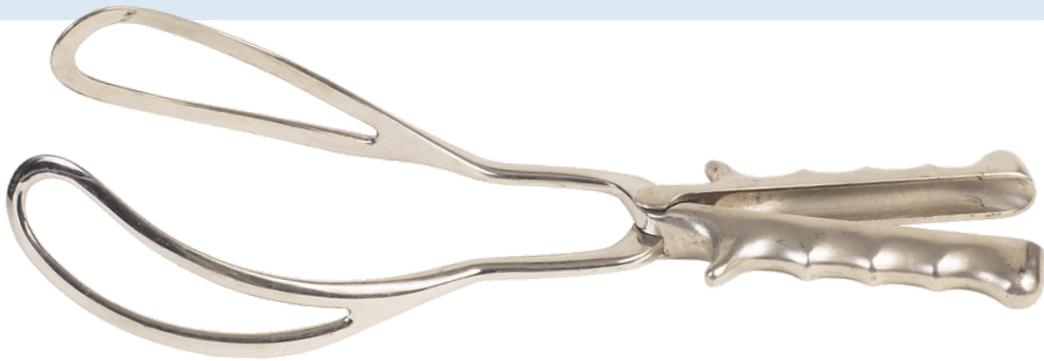

- The type of forceps selected will be based upon
- The size and shape of the fetal head
- Size and shape of the maternal pelvis
- The indication for forceps to facilitate delivery
- Provider preference and experience
- To reduce the risk of lacerations to the fetus, confirmation of appropriate application is necessary prior to applying traction.
- To reduce maternal risk of lacerations, the forceps are removed when expulsion of the fetal head is assured but before the widest diameter of the fetal head passes the vaginal introitus.



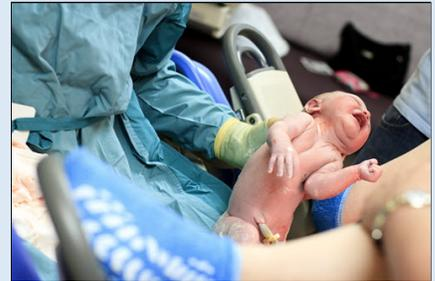

- Forceps used for traction requires the provider to use steady movement following the birth canal limiting any rocking motion [13].
- Traction will occur with maternal pushing efforts and relaxed between contractions [13].
- Forceps may be used when rotation of the fetus is needed.
- Rotation of the fetus is associated with higher risk of complications for the fetus and woman when compared to use for traction.
- Progress should be noticed with the first two pulls and delivery by the third or fourth pull [15].
 - Forceps should be abandoned if descent does not occur in this time frame.
 - Some experts suggest abandoning the procedure if delivery has not occurred within 15 to 20 minutes or after three pulls [13].

Typical steps for vacuum extraction



- Some vacuum extractor pressures are elicited by the provider.
- Other vacuum extractors require the provider to hand off the tubing to a nurse and he/she will connect this to a hand held pump.
- The provider will tell the nurse when to increase the suction pressure.
- This is initiated at the beginning of a contraction and traction is applied as the contraction builds.
- Traction is maintained throughout the contraction.
- The nurse will indicate when the suction gauge has reached the appropriate level to assist with the delivery.
- The provider will begin using traction with maternal pushing efforts to facilitate birth.
- The procedure should be abandoned if delivery does not occur within 3 pulls or 15 to 20 minutes [13].

Repeat Assessment

- The woman's bladder should be emptied to prevent injury during instrumentation use. If she cannot empty the bladder on her own a straight catheter may be used.
 - If a catheter is used it is not left in place as this contributes to injury of her urinary tract.
- A digital pelvic exam is performed to assess that the cervix is completely dilated.
- Evaluation that the fetus is engaged in the vertex presentation and is at an appropriate station is absolutely necessary.
 - Criteria to be considered is a large fetus, extreme molding or caput, extension of the fetal head, asynclitic fetal presentation, and maternal pelvic deformities or CPD which can make assessment of this difficult.
 - Ultrasound evaluation may help with this assessment but if not available, palpation of the maternal abdomen should demonstrate no more than one-fifth of the fetal head is palpable if appropriately engaged [13].
- Careful use of vacuum extractor or forceps is an acceptable consideration for a macrosomic fetus by a trained provider [11].
- The labor pattern identifies an adequate contraction pattern and the membranes are ruptured. If there is any uncertainty regarding fetal presentation an intrapartum ultrasound should be performed.
 - Prophylactic antibiotics are not indicated [57].
 - Routine episiotomy are not performed.
- Evaluation that appropriate anesthesia has been provided to the mother.
 - If necessary, a vacuum extraction delivery may be performed without anesthesia.
- Ensure the ability to perform a c/s is available if complications occur.

In review

- ACOG committee opinion discusses the increased incidence of intracranial injury when vacuum, forceps, and c/s occur in combination [11].
- ACOG recommends avoiding another attempt using a different instrument related to potential for fetal and/or maternal injury including but not limited to third and fourth degree perineal lacerations and postpartum hemorrhage [11,16].



Complications to AVB are dependent on:

- Maternal parity
- Position/placement of the forceps or vacuum
- Fetal station
- Head position at the time of application
- Provider experience

- Maternal complications associated with the use of forceps or vacuum at the time of delivery include:
 - Increase in pain
 - Continued perineal pain for 24 hours following delivery
 - Lower genital tract lacerations including third and fourth degree lacerations
 - Cervical lacerations
 - Vulvar and/or vaginal hematomas
 - Urinary incontinence or retention
 - Anal incontinence
 - Anemia related to blood loss [17-23]
- Rectal injury is greater for AVB when the fetus is in the OP position compared to OA [23].
- Readmission to the hospital is greater due to complications following AVB [17-23].
- Maternal complications in the postpartum period and beyond include [24]
 - Pelvic floor dysfunction
 - Pelvic organ prolapsed
 - Urine and/or fecal incontinence
 - Fistulas



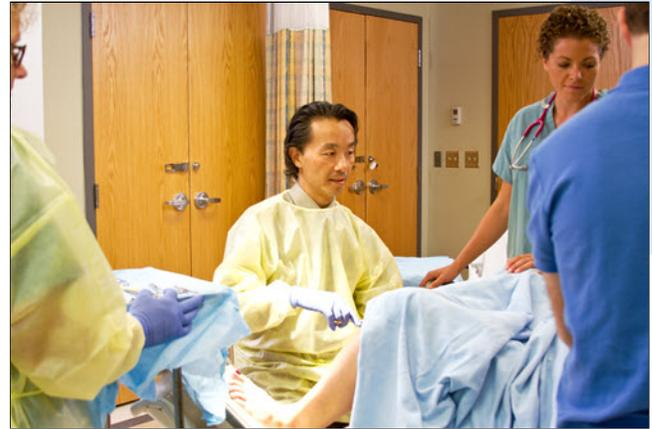

Fetal complications associated with AVB vary with the method used.

- Intracranial hemorrhage increases with operative vaginal delivery [25].
- Rotation or movement of the vacuum cup can cause
 - Scalp abrasions
 - Lacerations
 - Cephalohematoma
 - Subgaleal hematoma
 - Intracranial hemorrhage
 - Retinal hemorrhage
 - Hyperbilirubinemia
 - Skull fracture (26, 27, & 28)
- Shoulder dystocia is more common with vacuum assisted deliveries which are associated with higher occurrence rates of brachial plexus injury [25, 29, 35].
- A prospective study found complications following a vacuum assisted birth presented within the first 10 hours of life; therefore, stressing the importance of communicating the method of delivery to the neonatal care provider [30].

adural
orrhage

- Fetal complications associated with the use of forceps include:
- Injury to the skin causing lacerations
- Forceps markings or bruising
- External ocular injury/trauma
- Intracranial hemorrhage
- Subgaleal hematomas
- Hyperbilirubinemia
- Retinal hemorrhage
- Nerve injury
- Skull fracture
- Death [10, 31, 32, 36]
- Long term effects of vacuum or forceps use on the fetus does not demonstrate a difference in child development [24].



Fetal Complications







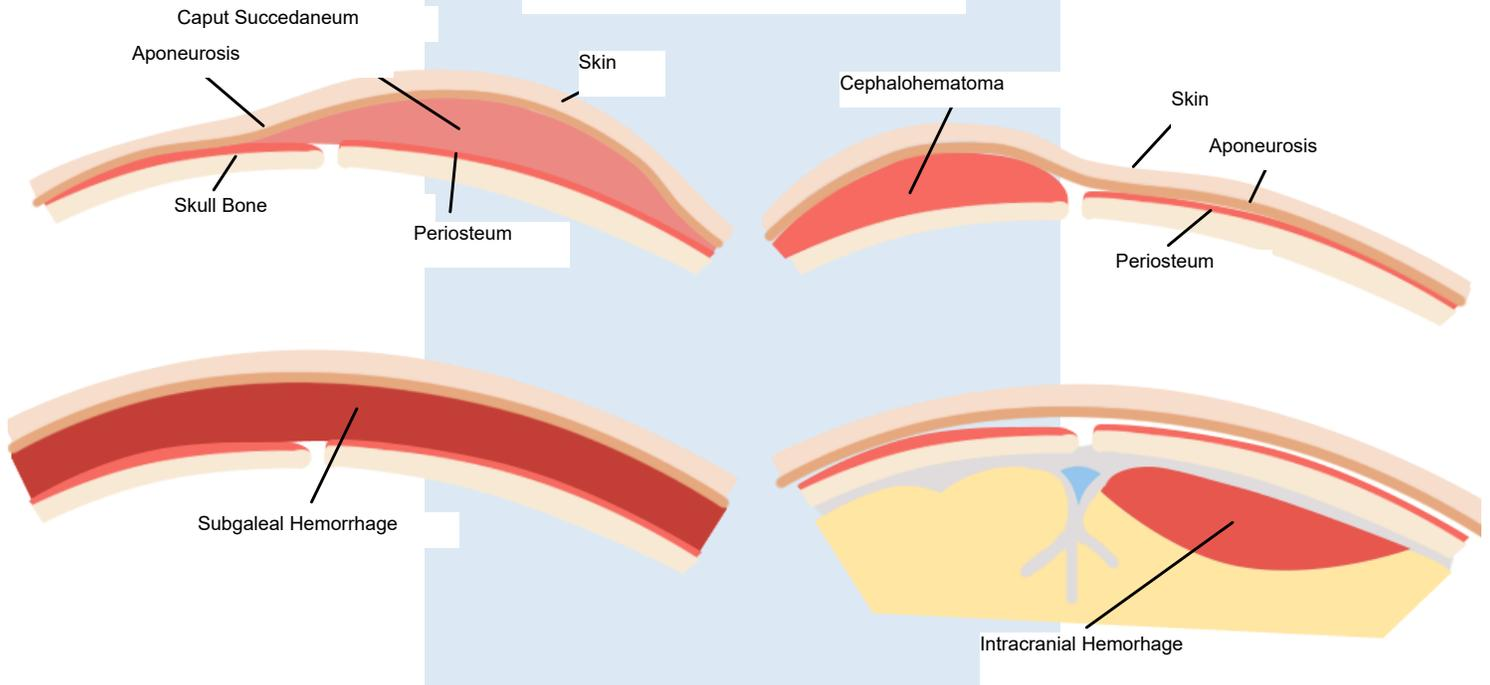

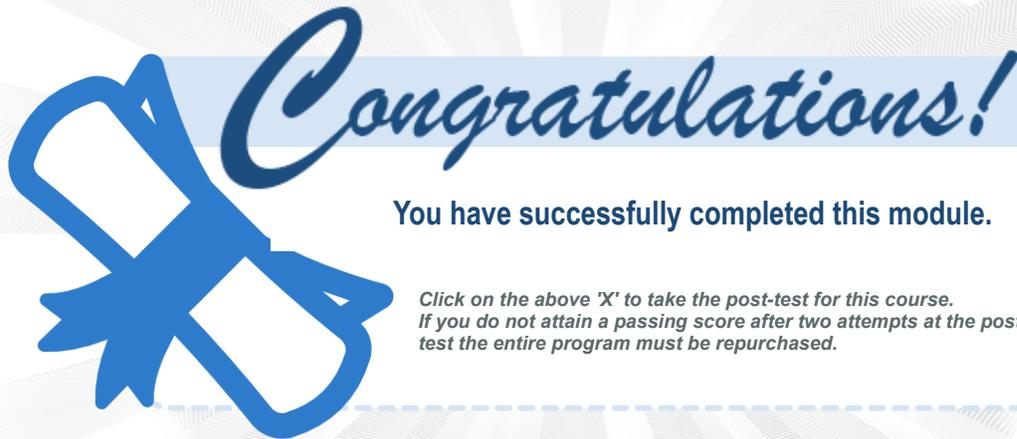

You have successfully completed this module.

*Click on the above 'X' to take the post-test for this course.
If you do not attain a passing score after two attempts at the post-test the entire program must be repurchased.*



After increasing nearly every year since 1990, the IOL rate for singleton births declined in 2011 and 2012.

Induction of labor, by gestational age: United States, 1990–2012.



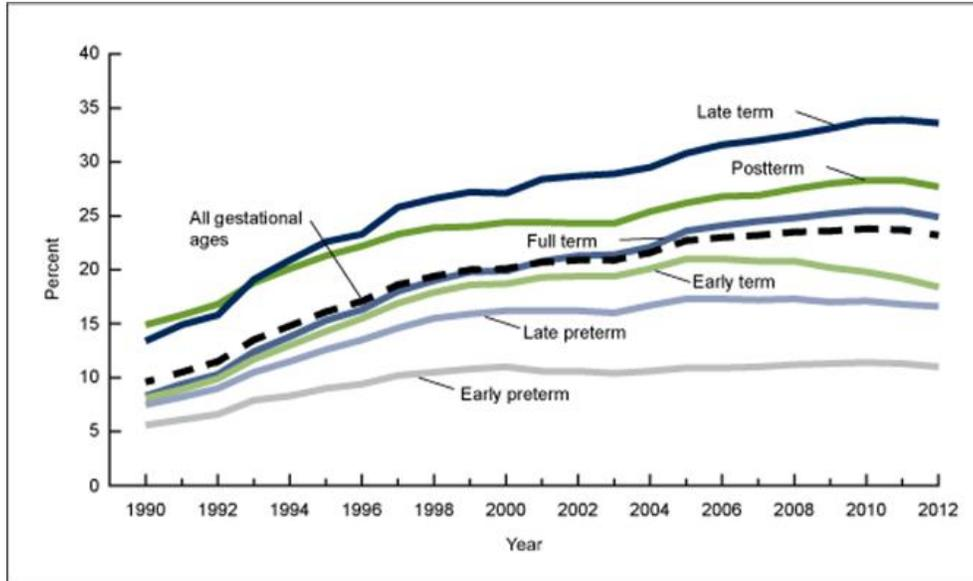

NOTES: Singletons only. Early preterm is less than 34 weeks of gestation; late preterm is 34–36 weeks; early term is 37–38 weeks; full term is 39–40 weeks; late term is 41 weeks; post term is 42 weeks or more.
SOURCE: CDC/NCHS, National Vital Statistics System

Figure 2. Induction of labor at each gestational week 34–38: United States, _2006–2012.



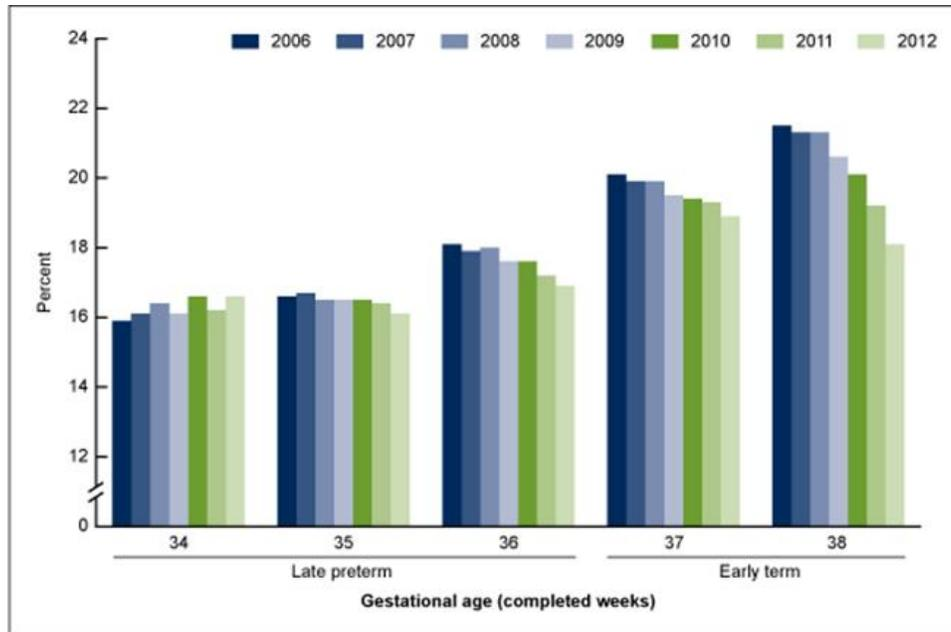

NOTES: Singletons only. Thirty-four, 35, and 36 weeks are late preterm; 37 and 38 weeks are early term.
SOURCE: CDC/NCHS, National Vital Statistics System

  MATERNAL911

  **Roll-Over the red boxes to learn more about the features on each page.**

References

1. Merriam AA, Ananth CV, Wright JD, et al. Trends in operative vaginal delivery, 2005-2013: a population-based study. *BJOG* 2017; 124:1365.
2. Martin JA, Hamilton BE, Osterman MJK, Driscoll AK, Drake P. Births: Final Data for 2017. *Natl Vital Stat Rep.* 2018;67(8):1.
3. Ameh CA, Weeks AD. The role of instrumental vaginal delivery in low resource settings. *BJOG* 2009; 116 Suppl 1:22.
4. Clark SL, Belfort MA, Hankins GD, Meyers JA, Houser FM; Variation in the rates of operative delivery in the United States. *Am J Obstet Gynecol.* 2007;196(6):526.e1.
5. Murphy DJ, Liebling RE, Verity L, Swingler R, Patel R, Early maternal and neonatal morbidity associated with operative delivery in second stage of labour: a cohort study. *Lancet.* 2001;358(9289):1203.
6. Palatnik A, Grobman WA, Hellendag MG, et al. Predictors of Failed Operative Vaginal Delivery in a Contemporary Obstetric Cohort. *Obstet Gynecol* 2016; 127:501.
7. Vacca A. Vacuum-assisted delivery. *OBG Manag* 2004; Suppl:S1.
8. Watts P, Maguire S, Kwok T, Talabani B, Mann M, Wiener J, et al. Newborn retinal hemorrhages: a systematic review. *J AAPOS* 2013.
9. Gei AF, Belfort MA. Forceps-assisted vaginal delivery. *Obstet Gynecol Clin North Am* 1999; 26:345.
10. Dupuis O, Silveira R, Dupont C, Mottolese C, Kahn P, Dittmar A, et al. Comparison of "instrument-associated" and "spontaneous" obstetric depressed skull fractures in a cohort of 68 neonates. *Am J Obstet Gynecol* 2005;192(1):165-70.
11. Committee on Practice Bulletins Obstetrics. ACOG Practice Bulletin No. 154 Summary: Operative Vaginal Delivery. *Obstet Gynecol* 2015; 126:1118. Reaffirmed 2018.
12. Spong, C.Y., Berghella, V., Wenstrom, K.D, et al. Preventing the first cesarean delivery: summary of a joint Eunice Kennedy Shriver National Institute of Child Health and Human Development, Society for Maternal-Fetal Health, and American College of Obstetricians and Gynecologists Workshop. *Obstet Gynecol* 2012; 120:1181.
13. Edozien, L.C. Towards safe practice in instrumental vaginal delivery. *Best Pract Res Clin Obstet Gynaecol*, 2007; 21:639.
14. O'Mahony, E., Hickey, C., Moran, M. Outcomes of instrumental forceps-assisted vaginal delivery. *Gynaecol Database, Cochrane Database, Cochrane* 2016; CD010155.

Links

Title

Link