Post-PTCA ECG

Nicky Heartbreaker



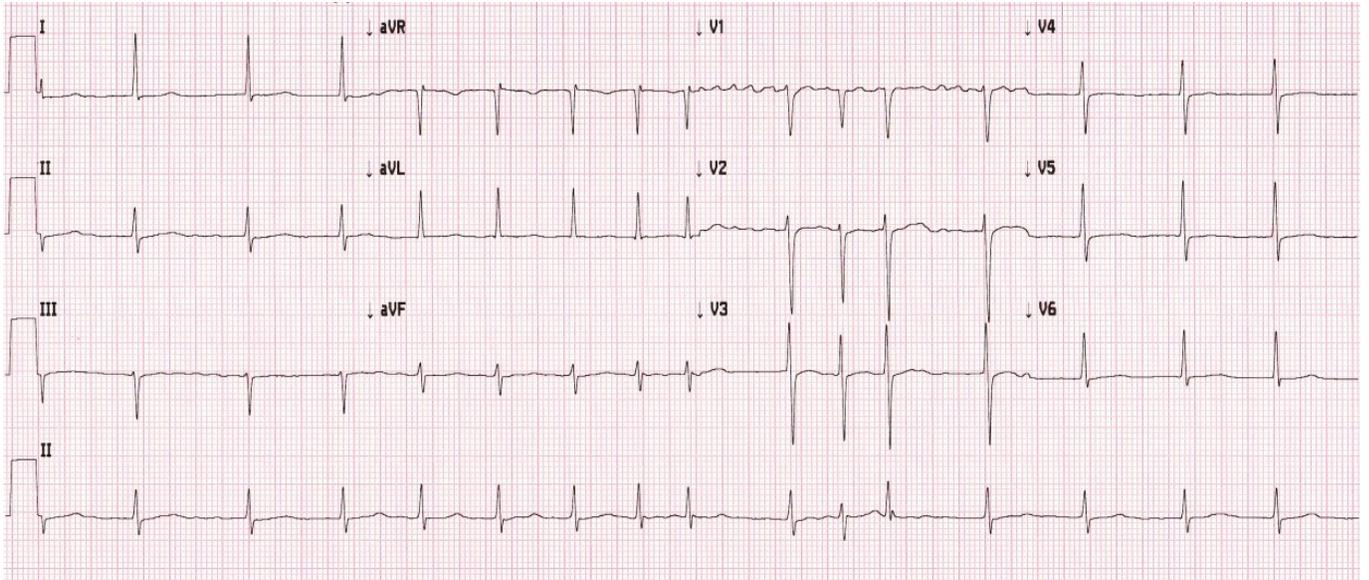

Heart Rate: **150**

Rhythm Regular or **Irregular** (R-R Intervals):

P Wave (upright, inverted, **absent**, 1 to each QRS?)

PR Interval: **none**

QRS Interval: **0.08**

QT Interval: **0.24**

ST Segment (elevated, depressed, or **flat**)

Interpretation: **Atrial fibrillation**