ECG Interpretation Build Your Study Guide

Rhythm	Identification & Characteristics	Causes / Treatment	Nursing Responsibility	Important Notes
				
				
				
				

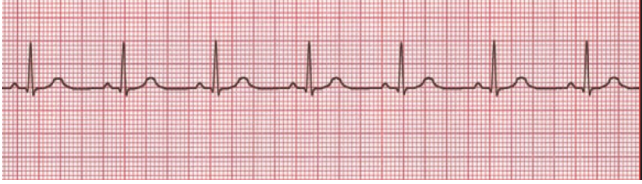

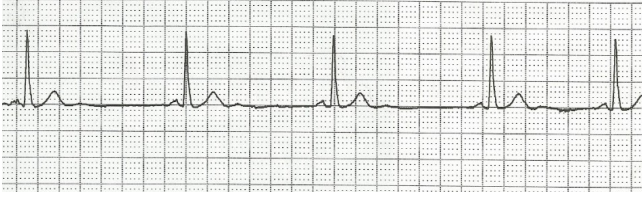

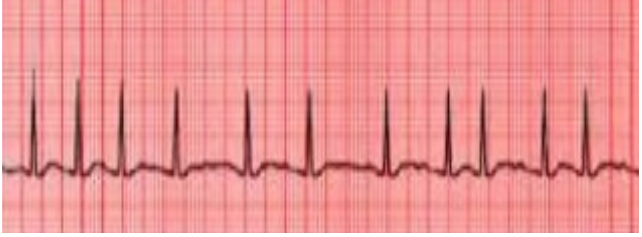

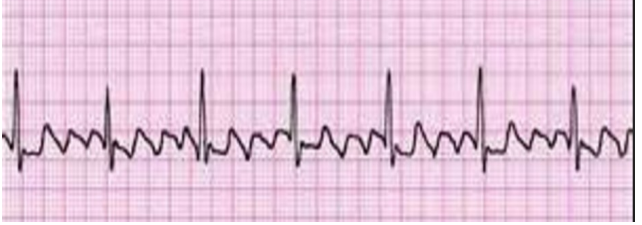

Rhythm	Identification &	Causes / Treatment	Nursing	Important Notes
--------	------------------	--------------------	---------	-----------------

	Characteristics		Responsibility	
				
				
				
				

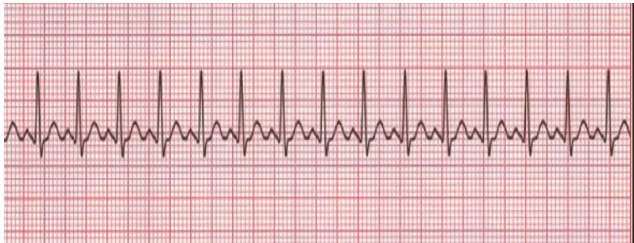

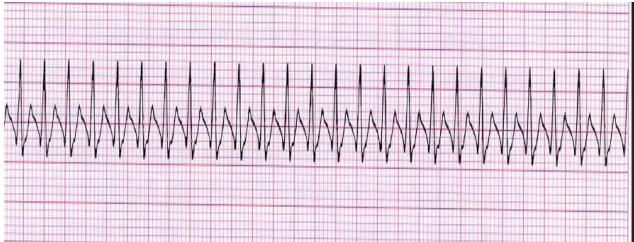

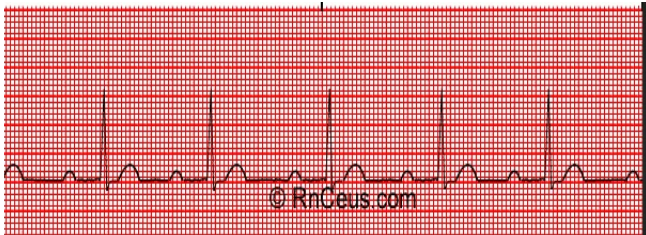

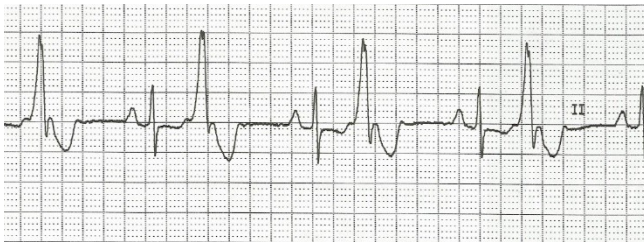

Rhythm	Identification &	Causes / Treatment	Nursing	Important Notes
--------	------------------	--------------------	---------	-----------------

	Characteristics		Responsibility	
				
				
				
				

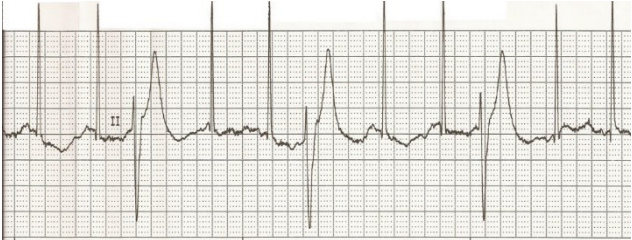

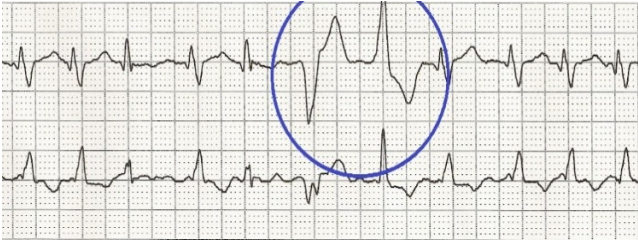

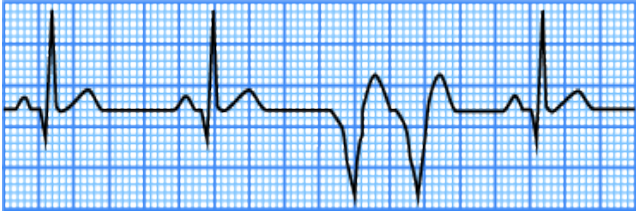

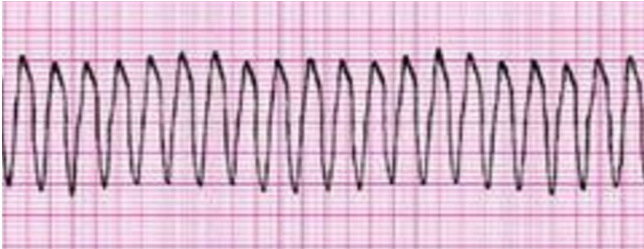

Rhythm	Identification & Characteristics	Causes / Treatment	Nursing Responsibility	Important Notes
				
				
				
				

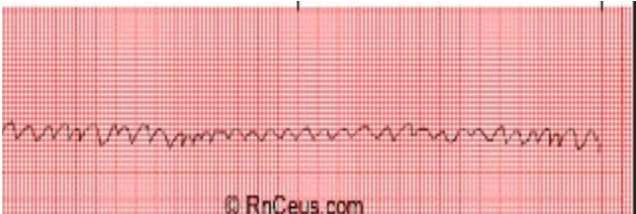

Rhythm	Identification & Characteristics	Causes / Treatment	Nursing Responsibility	Important Notes
--------	----------------------------------	--------------------	------------------------	-----------------

				
				
				



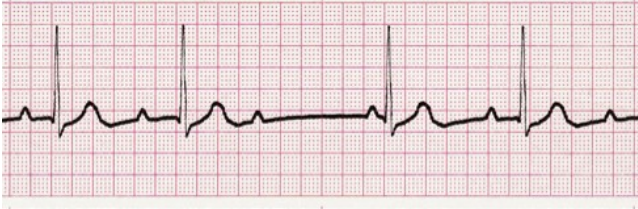

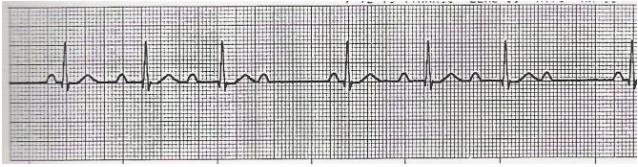

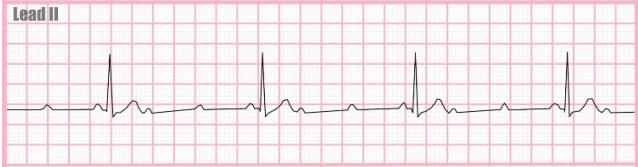

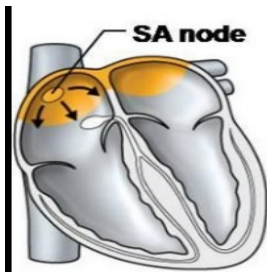

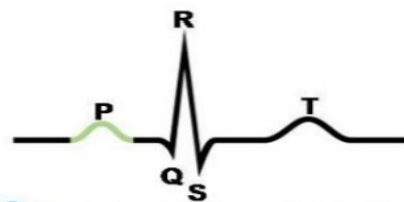

① Atrial depolarization, initiated by the SA node, causes the P wave.



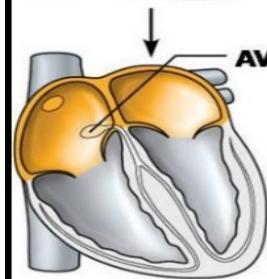

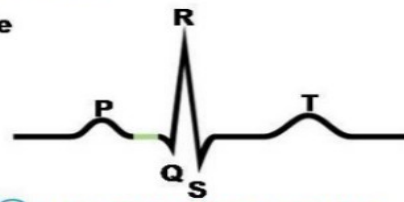

② With atrial depolarization complete, the impulse is delayed at the AV node.



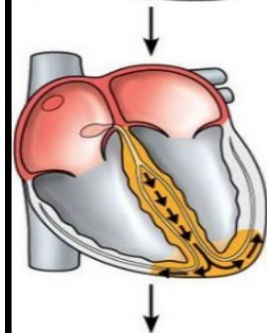

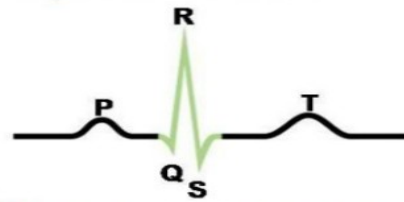

③ Ventricular depolarization begins at apex, causing the QRS complex. Atrial repolarization occurs.



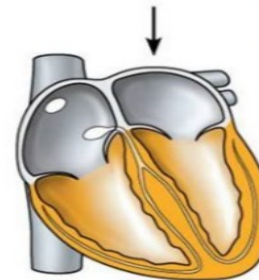

Depolarization Repolarization



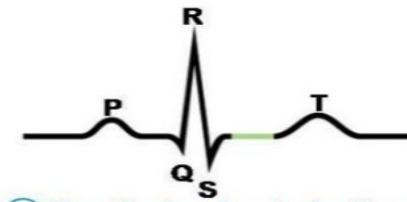

④ Ventricular depolarization is complete.



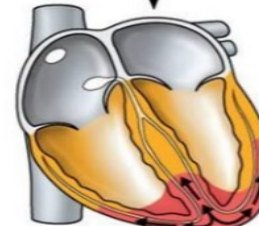

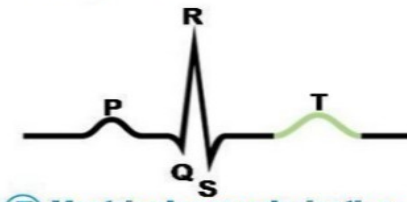

⑤ Ventricular repolarization begins at apex, causing the T wave.



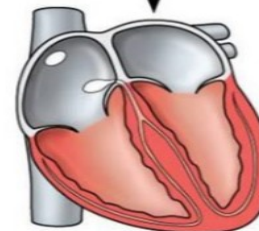

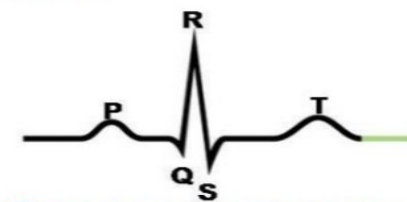

⑥ Ventricular repolarization is complete.