

Module Report

Tutorial: Engage Adult Medical Surgical RN

Module: Critical Neurologic Dysfunction



Individual Name: **Amanda Benson**

Institution: **Margaret H Rollins SON at Beebe Medical Center**

Program Type: **Diploma**

Overview Of Most Recent Use

	Date	Time Use	Score
LESSON	3/10/2025	15 min 12 sec	N/A
Client Chart Activity	N/A	N/A	N/A

Lesson Information:

Lesson - History

Total Time Use: 1 hr 42 min			
	Date/Time (ET)	Time Use	EHR Status
Lesson	3/10/2025 11:27:25 AM	15 min 12 sec	N/A
Lesson	3/10/2025 11:11:12 AM	1 hr 26 min 34 sec	N/A

Instructor feedback can be viewed by accessing the link on the online version of this report. If your instructor has enabled the EHR Expert Chart, you may view the example in the enclosed page



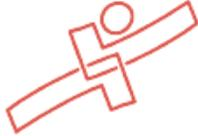

Expert Chart Lane Miller

This expert chart is intended to assist in evaluating student performance in documentation for this activity. Only the tabs and tables of the chart that warrant entries are included.

Lane Miller (Male)	DOB: 73 years old	Attending: Xia Chung, MD
MRN: 9758564	Height: --	Code Status: Full Code
Allergies: none	Weight: --	Comments: none

SBAR

Communication	
Who is giving SBAR information?	Tommie Weir RN
Who is receiving SBAR information?	Xia Chung, MD

SBAR	
S – Situation	I am calling about Lane Miller who was admitted through the ED for a traumatic brain injury from falling out of a tree. The CT scan reports a subarachnoid hemorrhage with a left temporal bone skull fracture.
B – Background	The CT scan taken on admission reports a subarachnoid hemorrhage with a left temporal bone skull fracture. Another CT scan is scheduled in 5 1/2 hr.
A – Assessment	Since admission to the ICU, they have become more difficult to awaken, opens eyes only to pain. They are confused and need frequent reorienting. Pupils are still equal and reactive. No other neuro deficits are noted at this time. Their latest vital signs are: Temperature 99.1, HR 87 NSR, BP 152/98, RR 24, O ₂ sat 96% on RA. They report their headache pain is increasing, now 5/10. They were medicated with 650 mg of acetaminophen 25 min ago.
R – Recommendation	Can we call for another CT scan now?

Copyright ©2022 Assessment Technologies Institute, L.L.C. All rights reserved. This resource is copyright protected material of ATI and is provided for use solely under license by ATI. Copying, distributing, or posting this material on the Internet or social media is strictly prohibited. Posting on institution LMS requires ATI's prior written permission.